

# Vitiligo













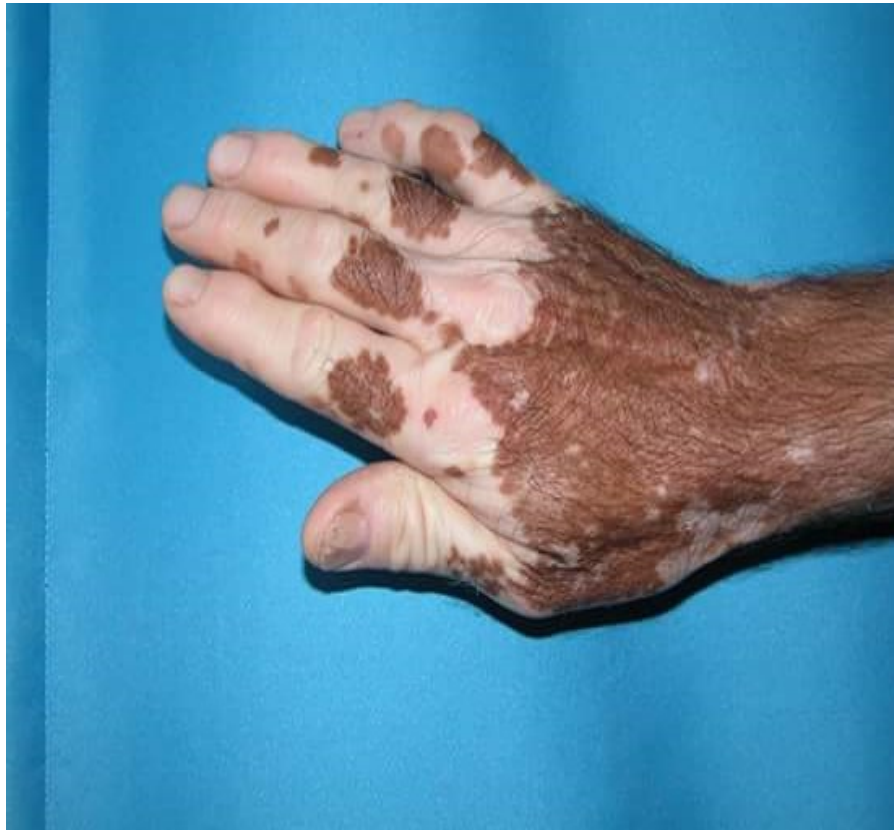

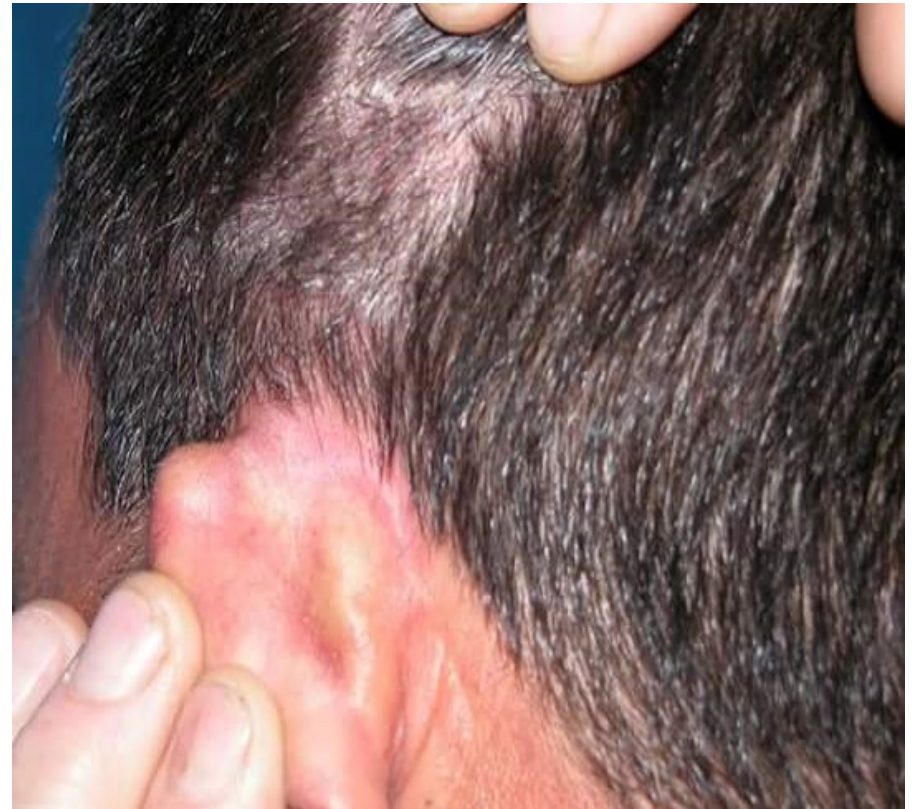

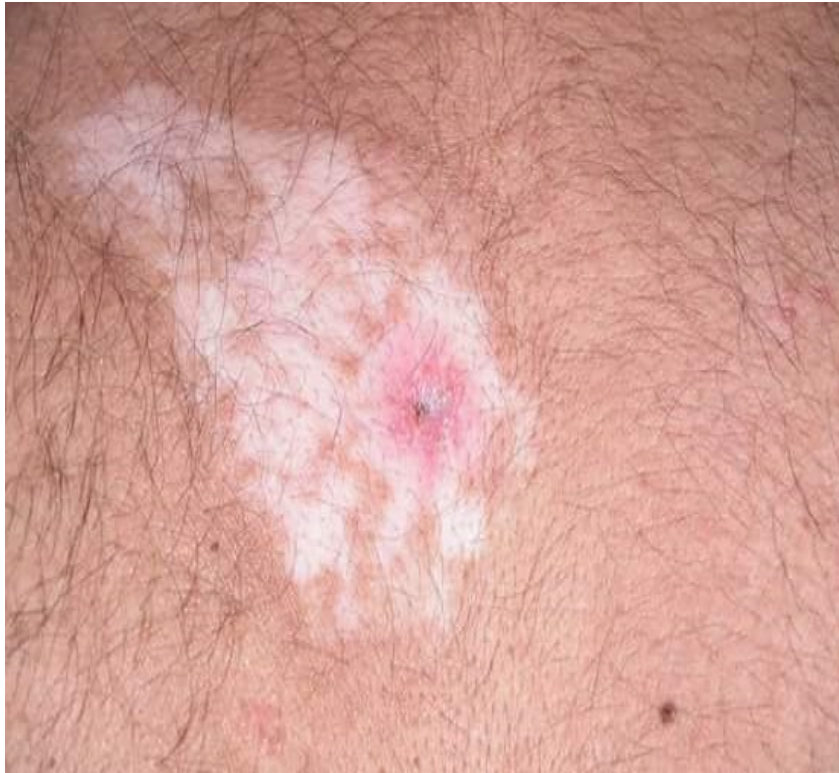

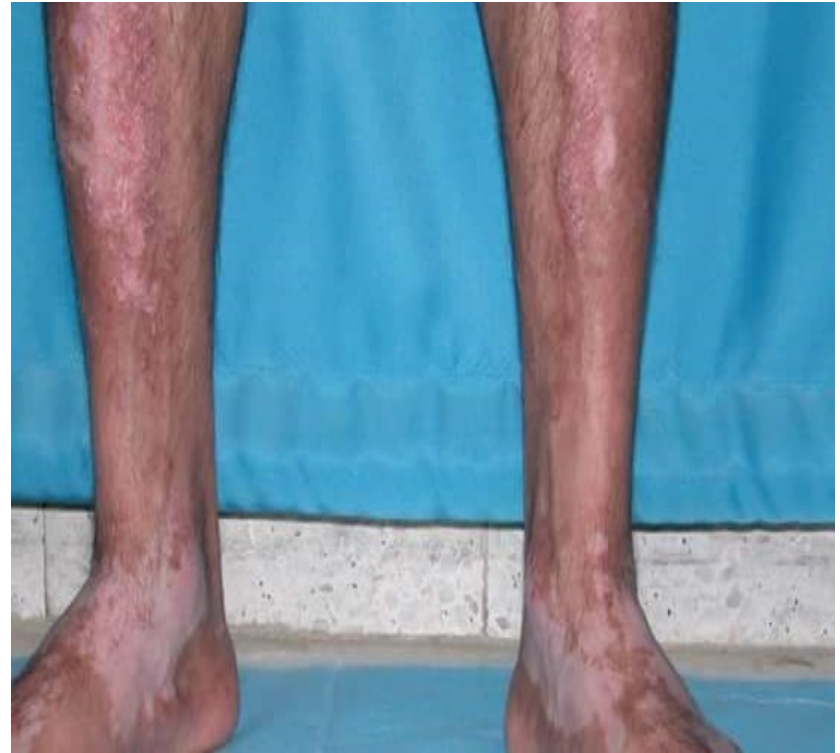

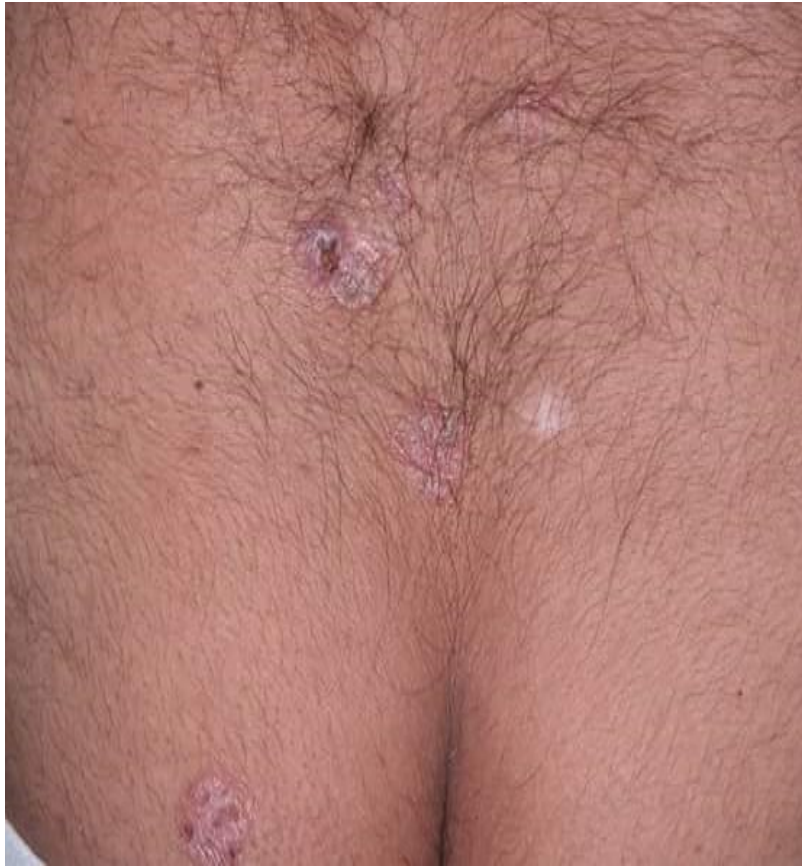

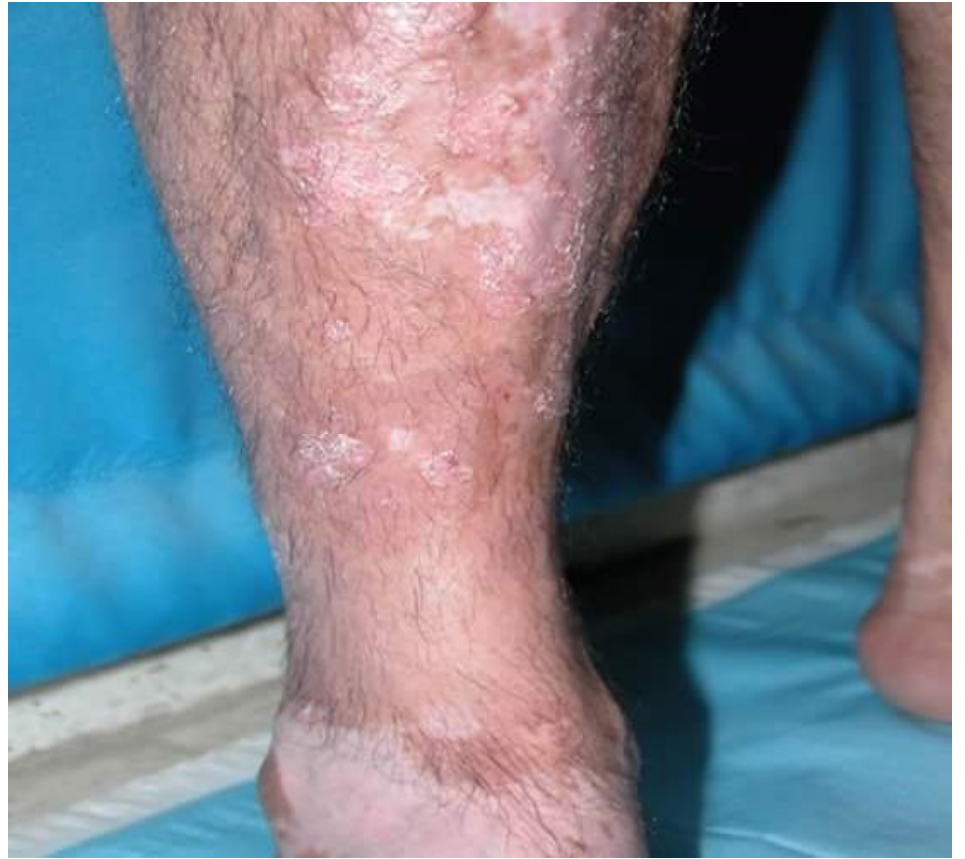

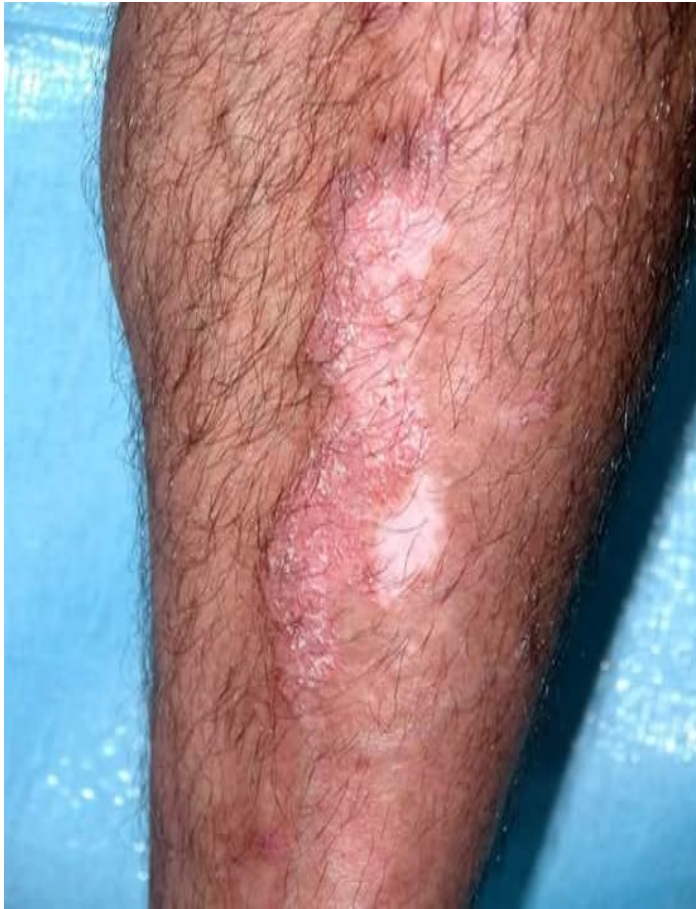

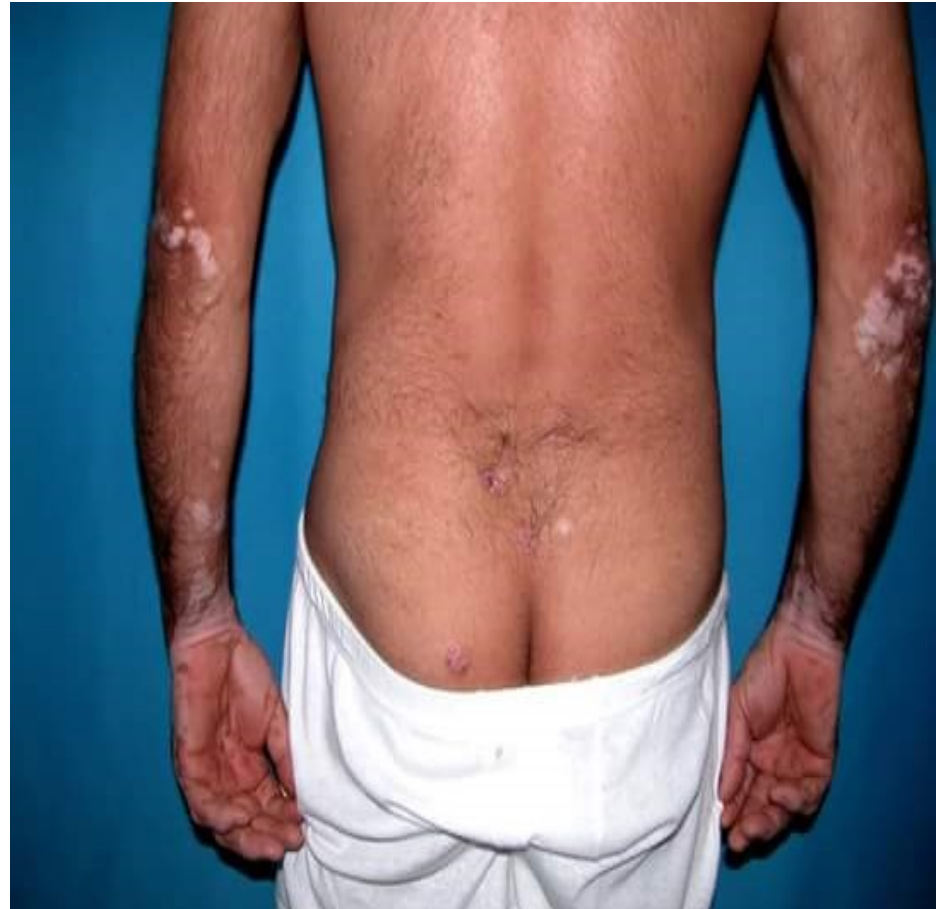

# PLEVA









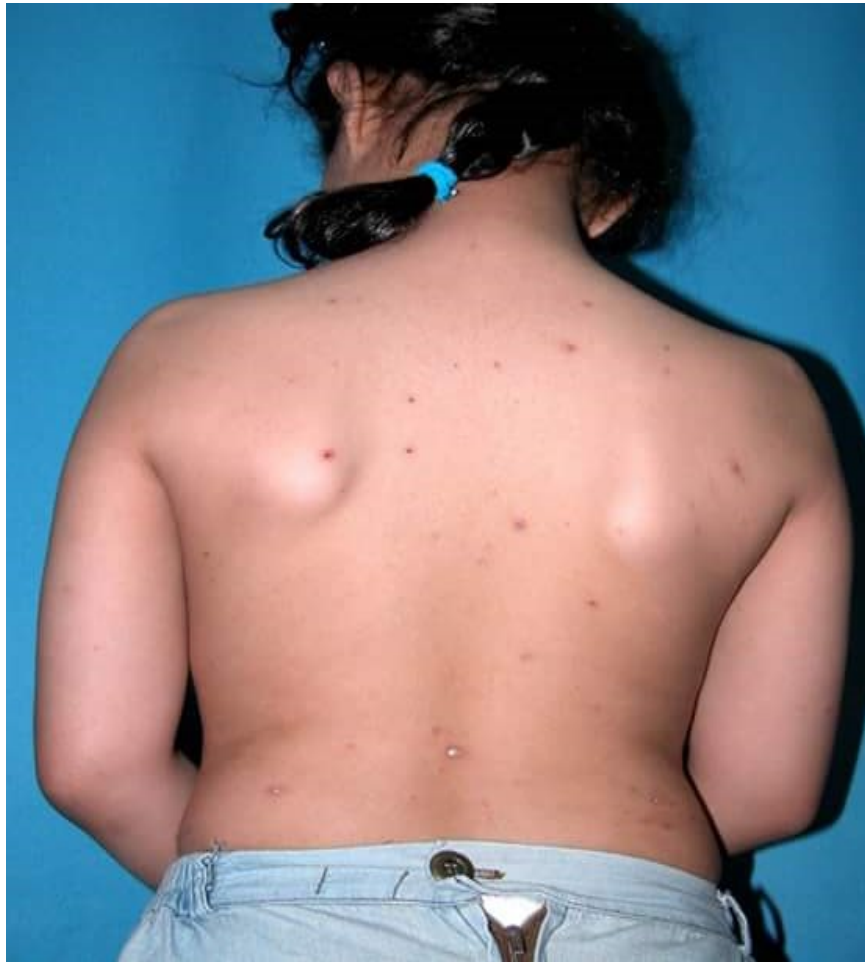

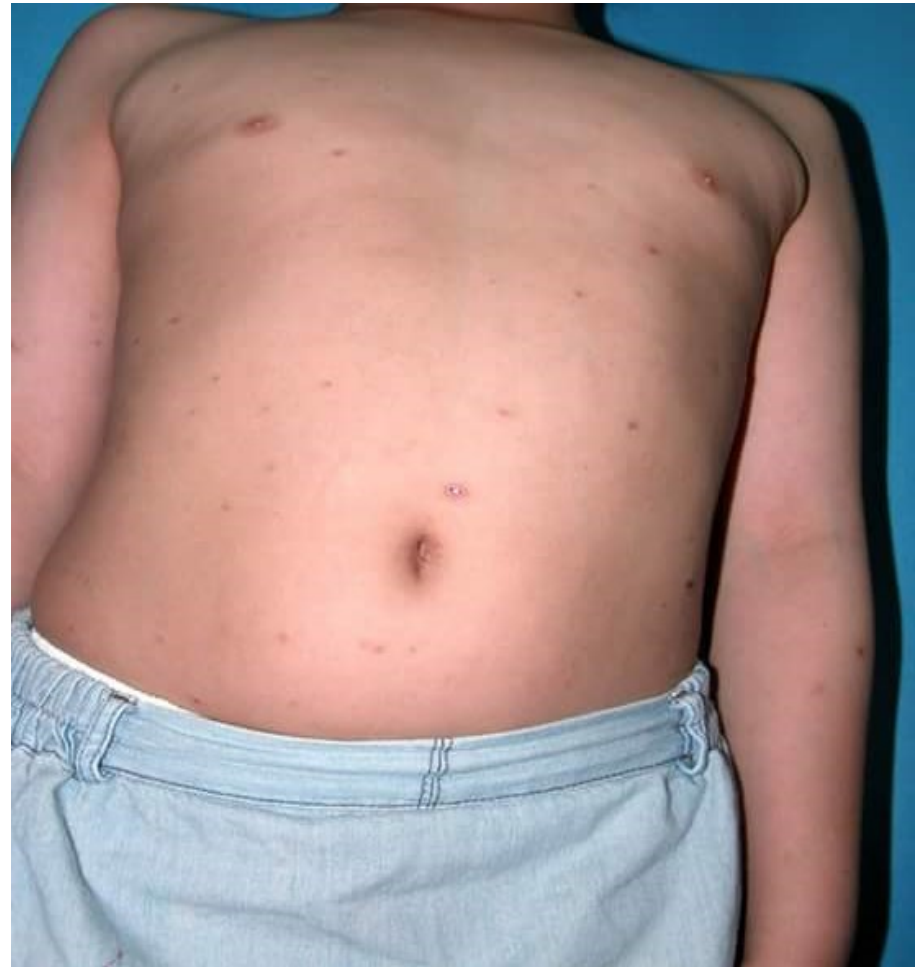

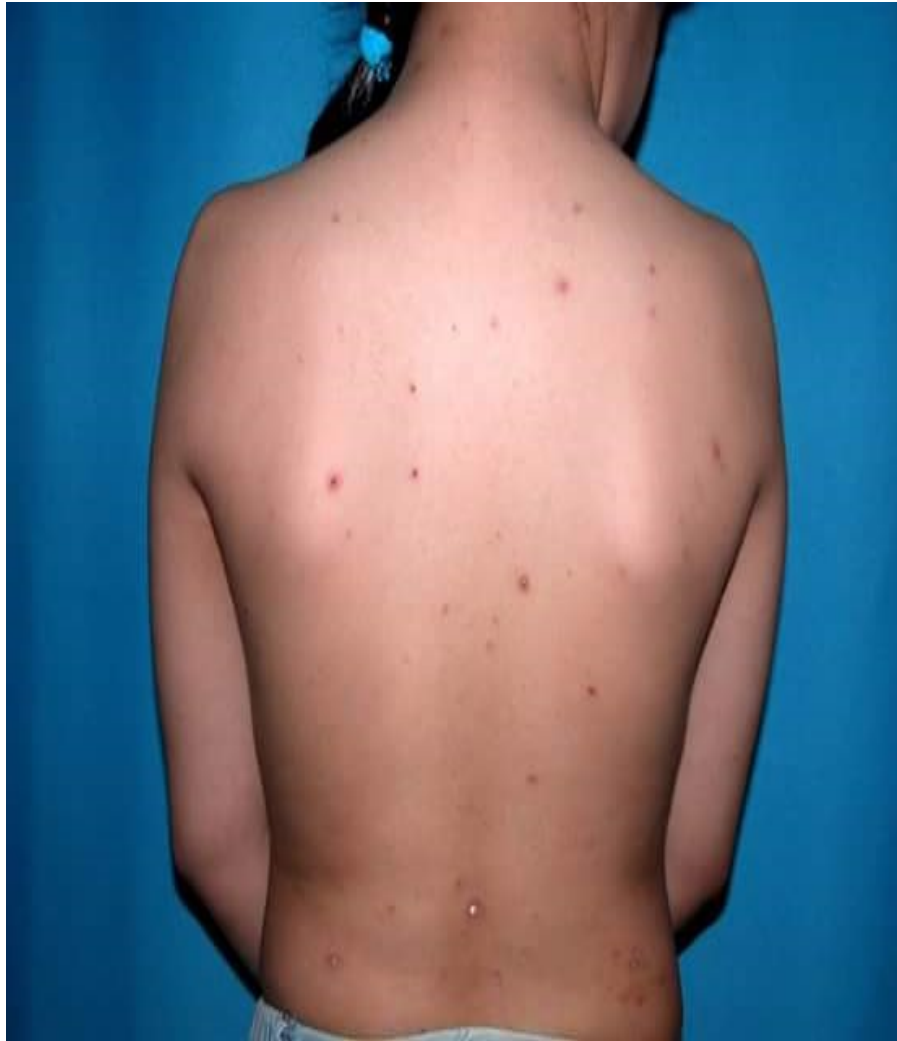

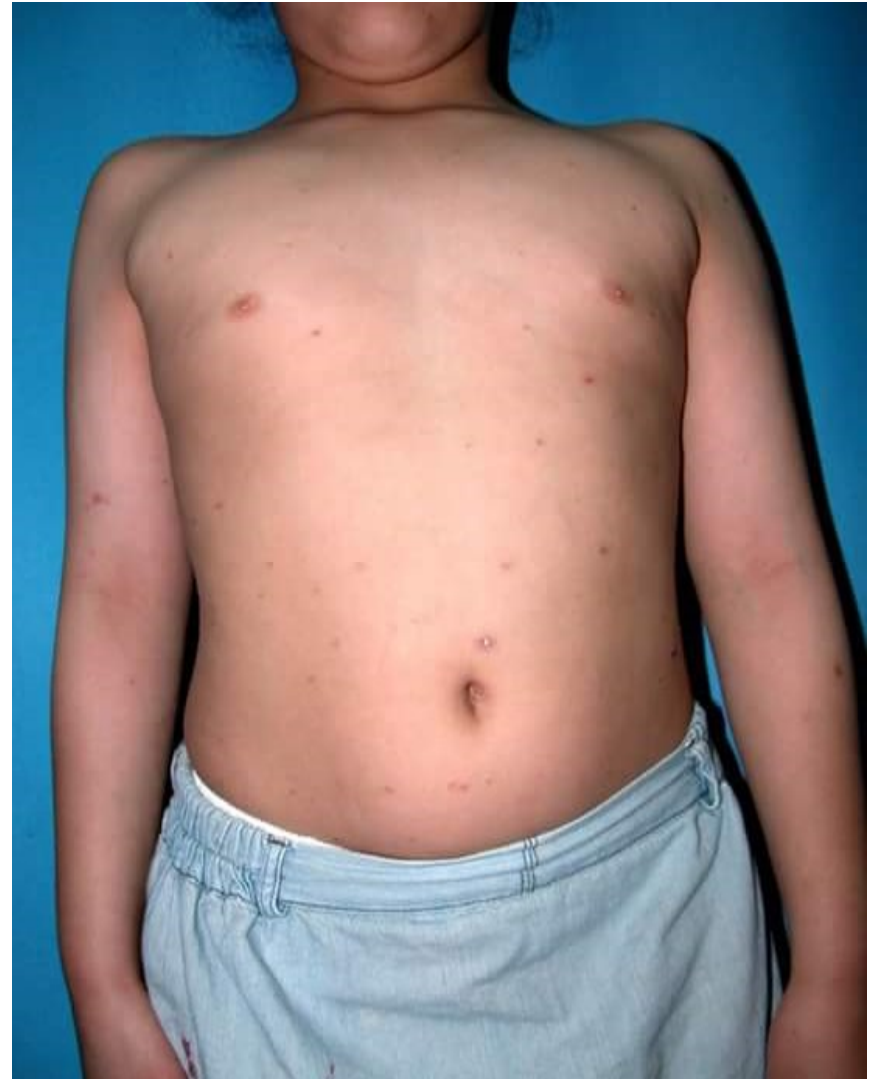

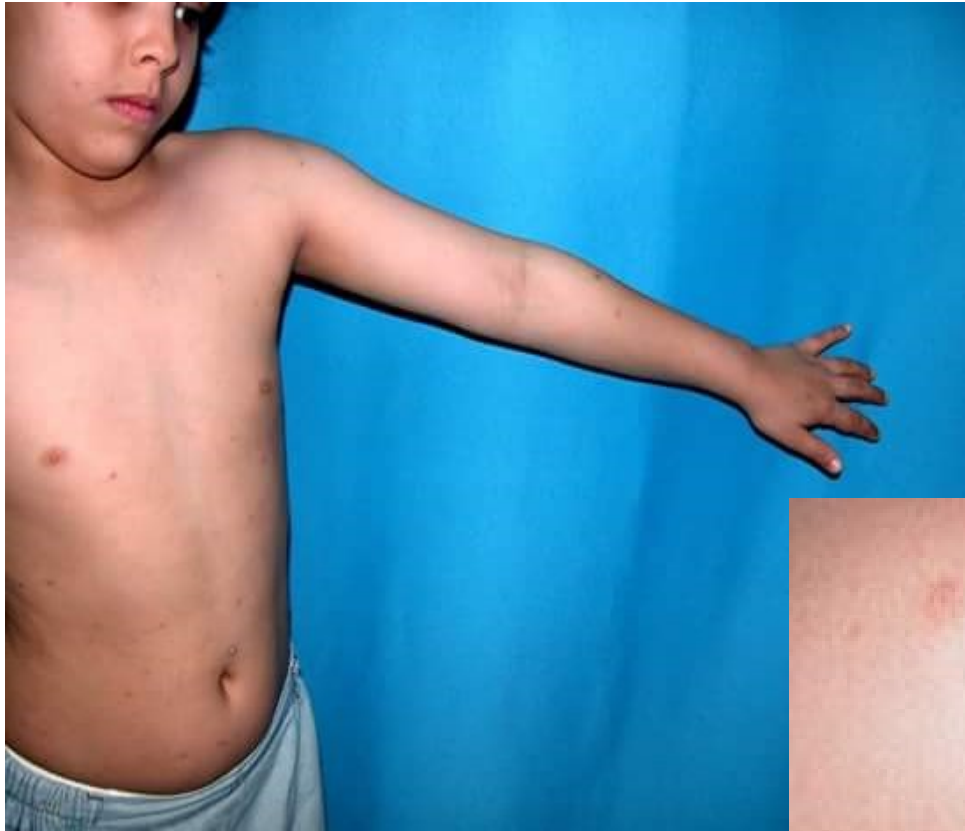

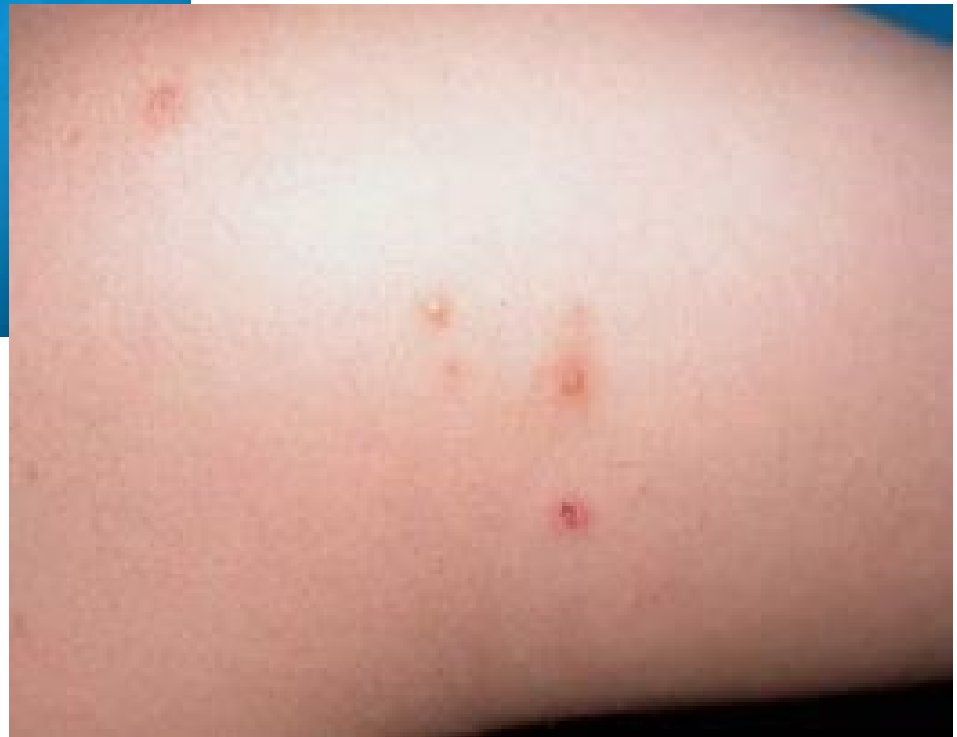

# Superficial form of erythema annulare



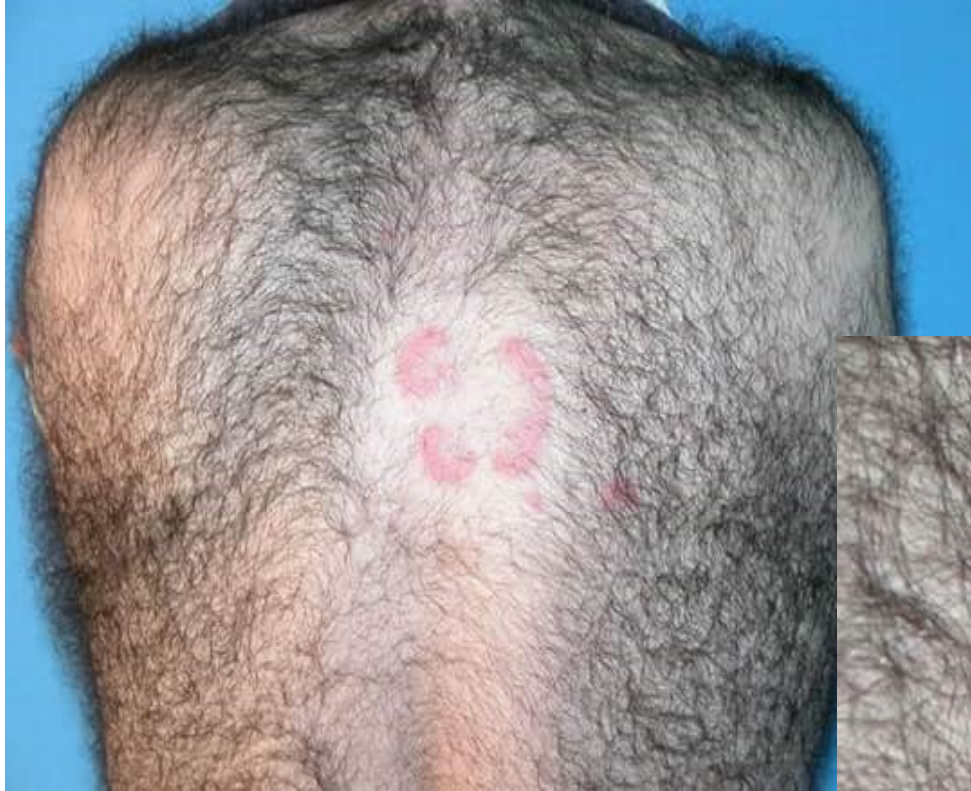

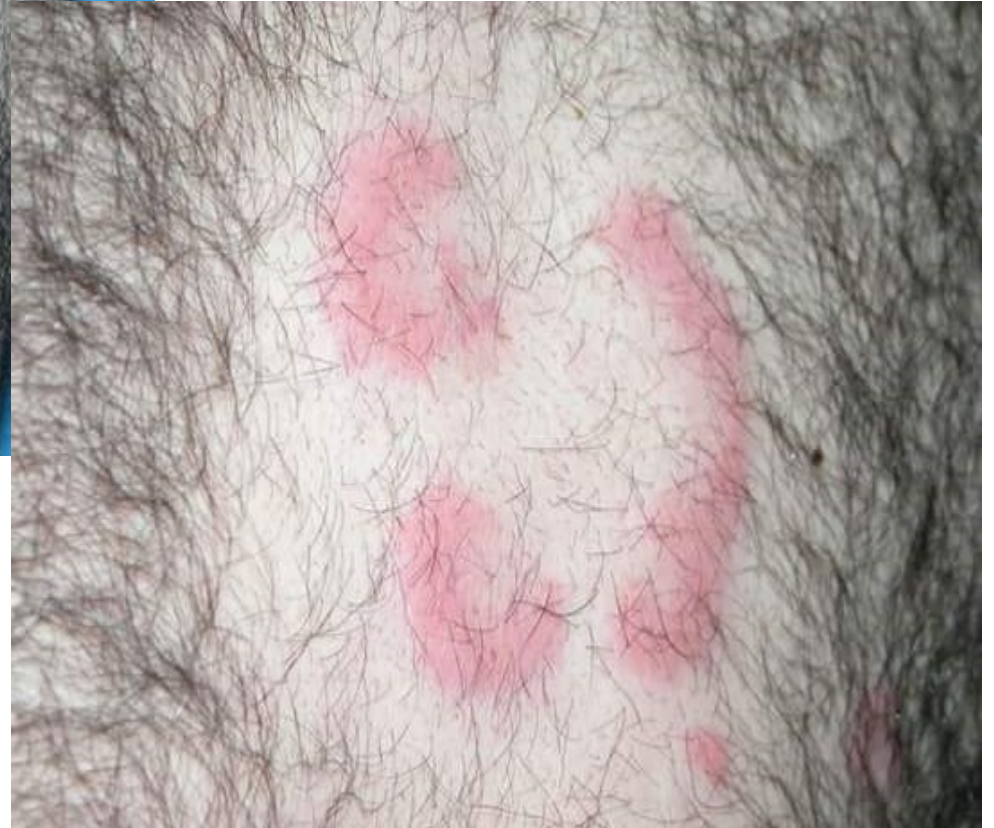

# Purpura annulare telagectoid







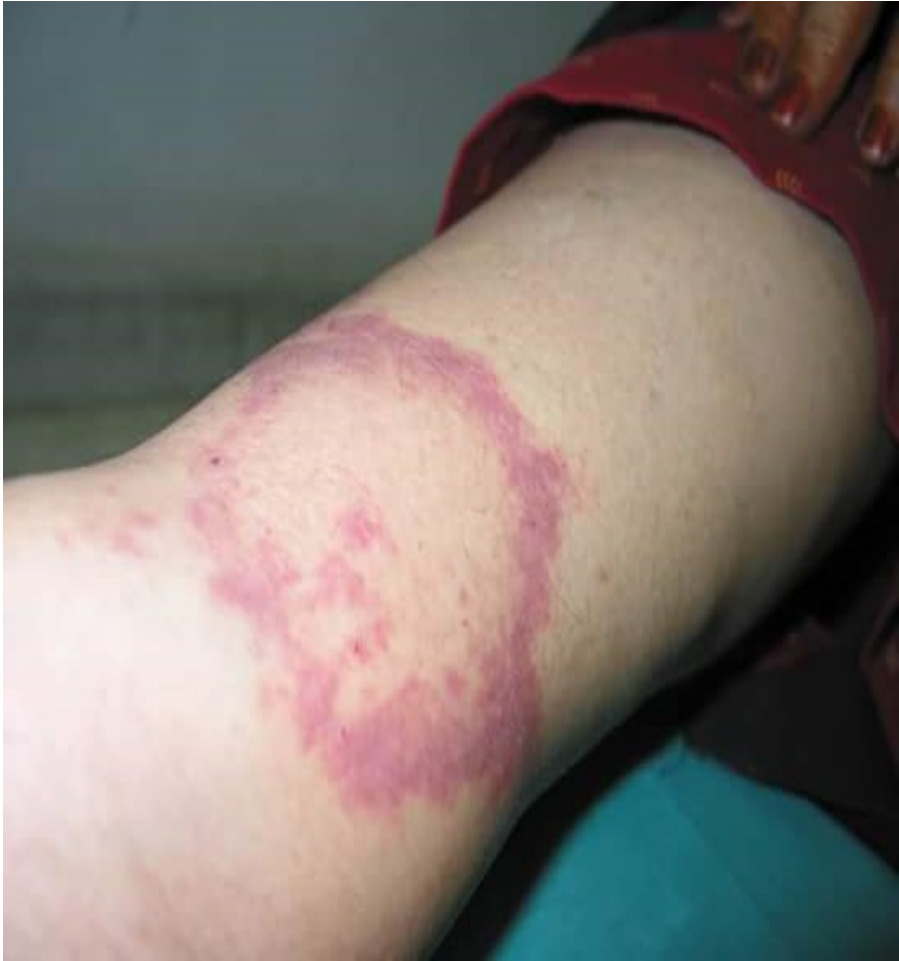

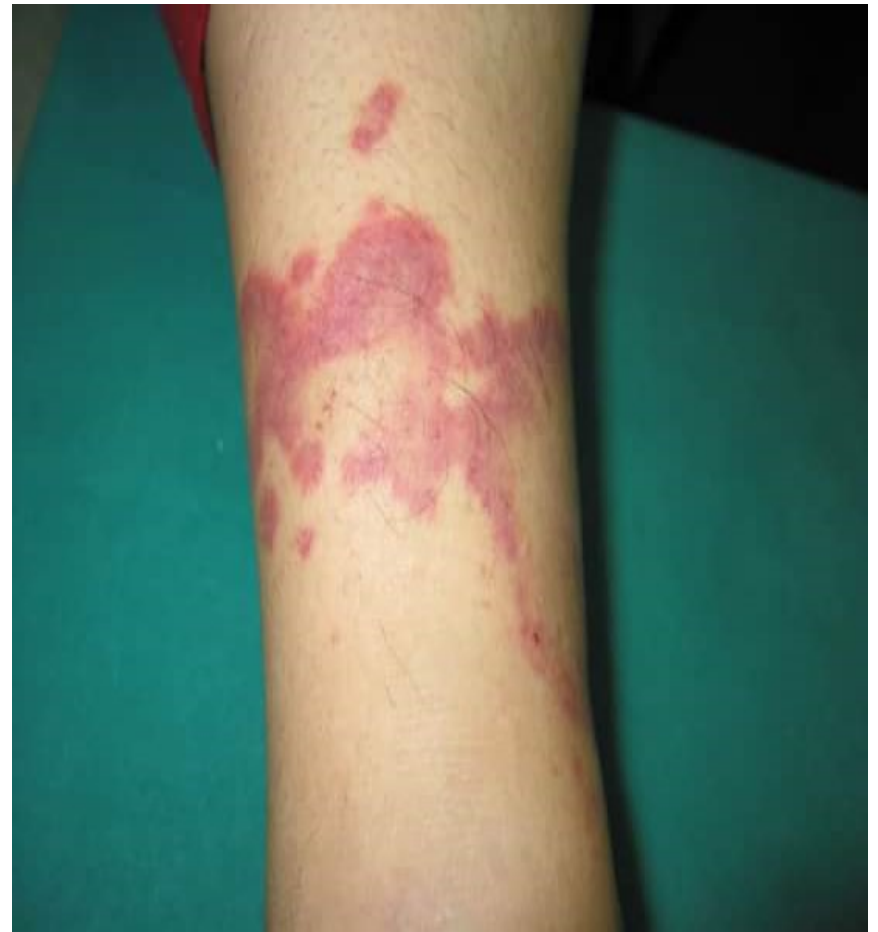

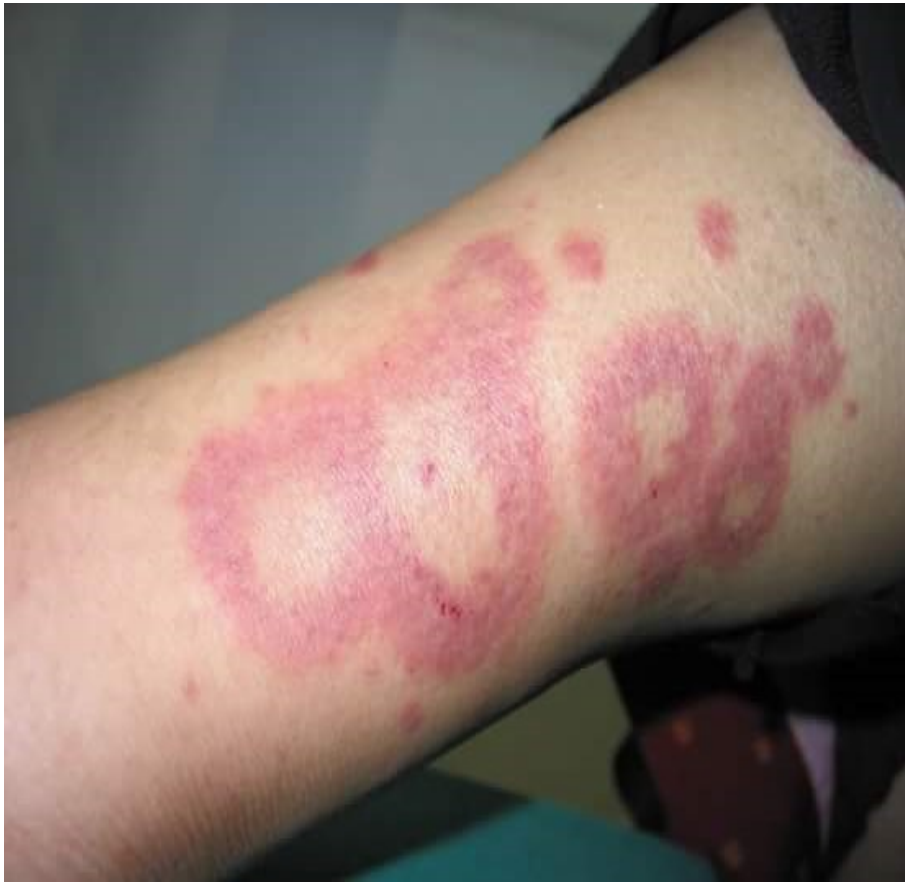

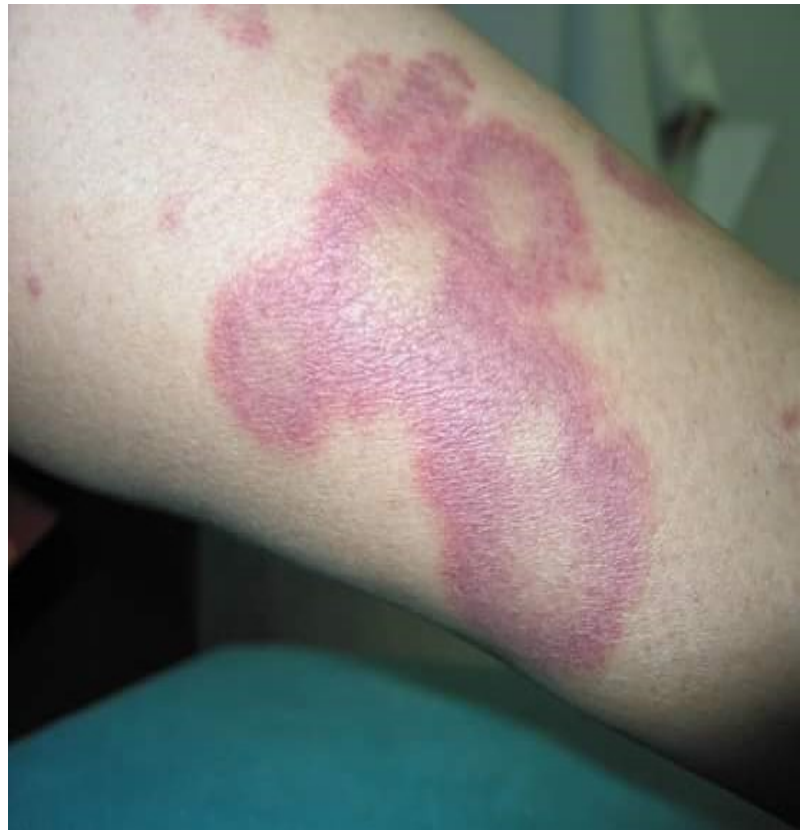

# Sweet's syndrome



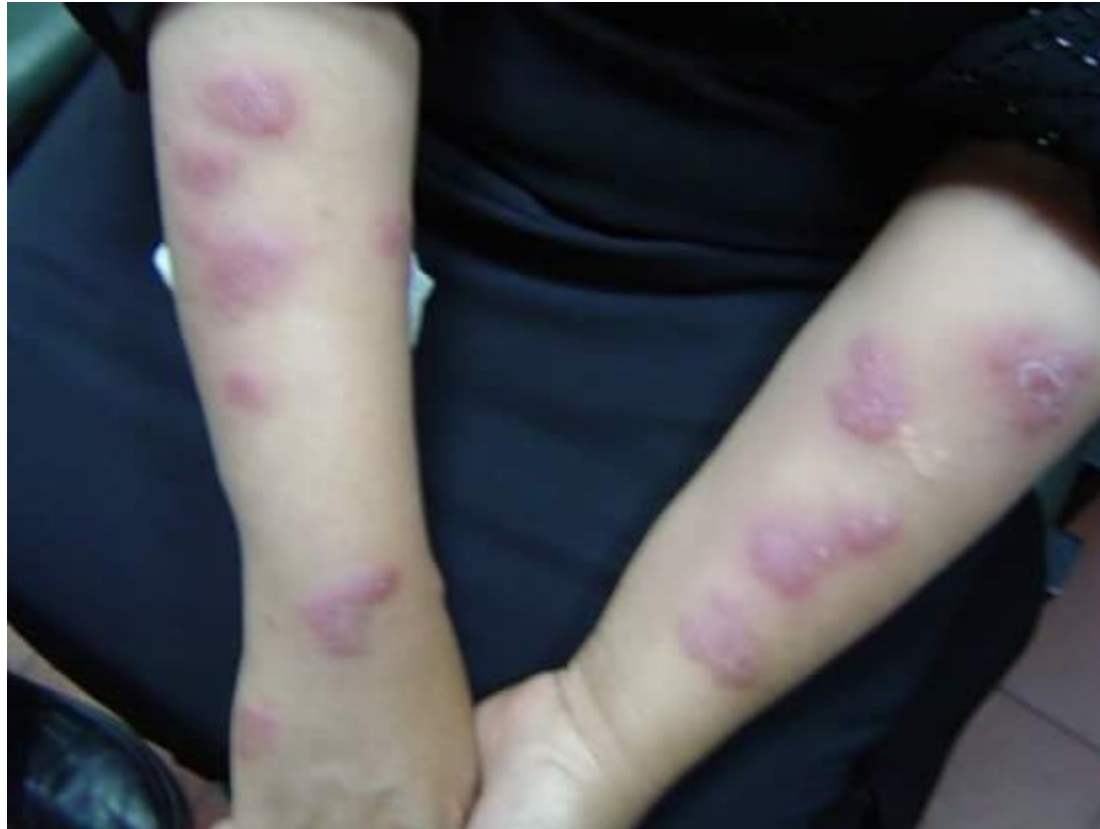

# Lymphocytoma cutis



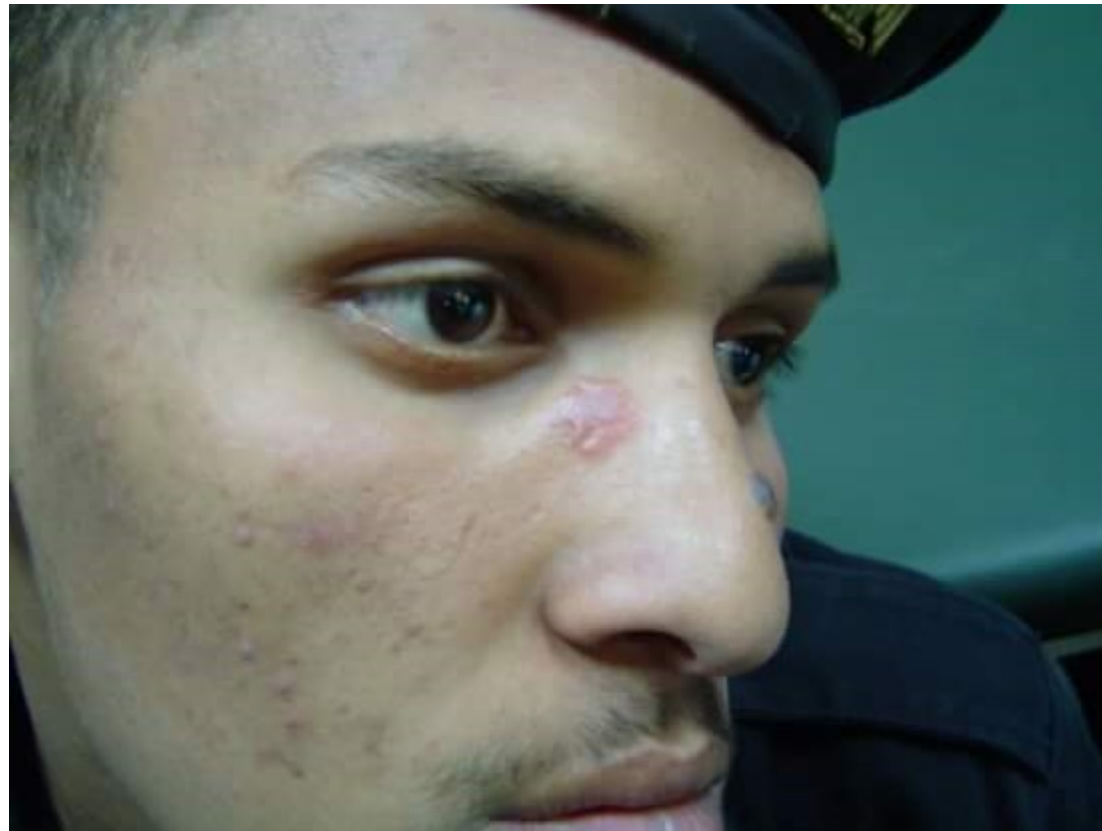

# Well's disease

- A 63 y old female complained from annular oedematous erythematous indurated plaques affects the upper limbs & lower limb of 4 weeks duration ,lesion is hot . No systemic affection or other manifestation .pathology is pathognomonic.
- What is your D D ?





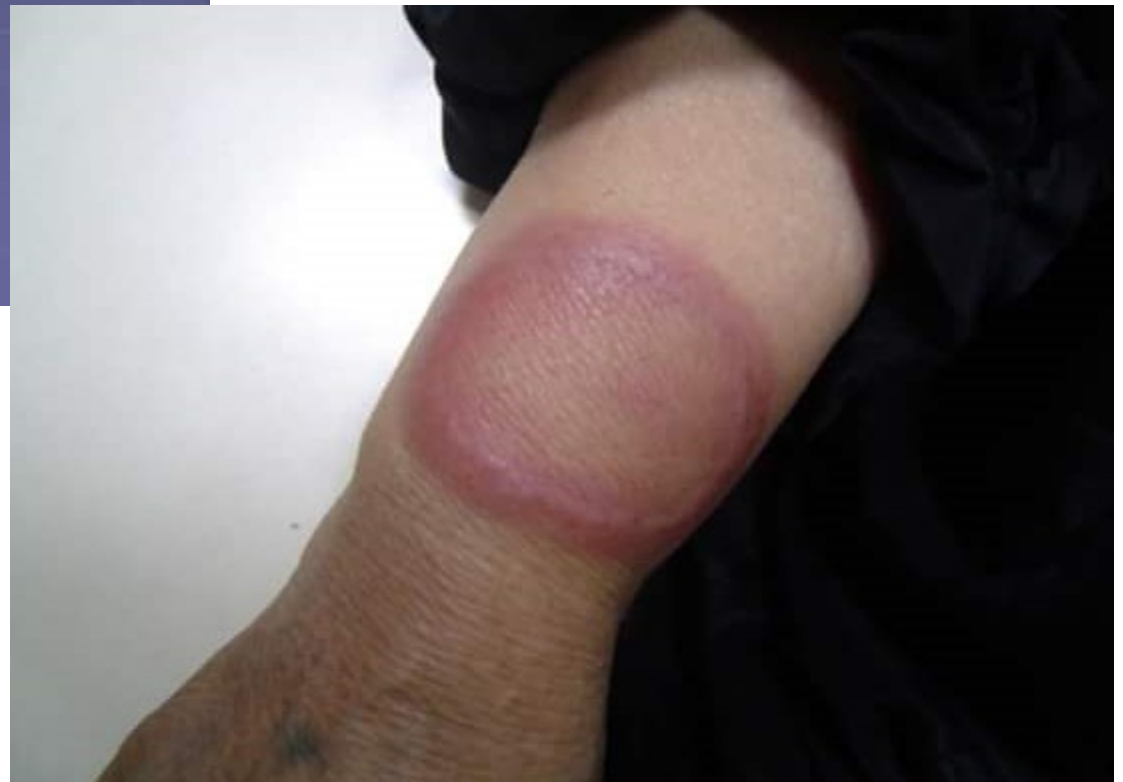

## Allergic cutaneous vasculitis (necrotizing vasculitis)





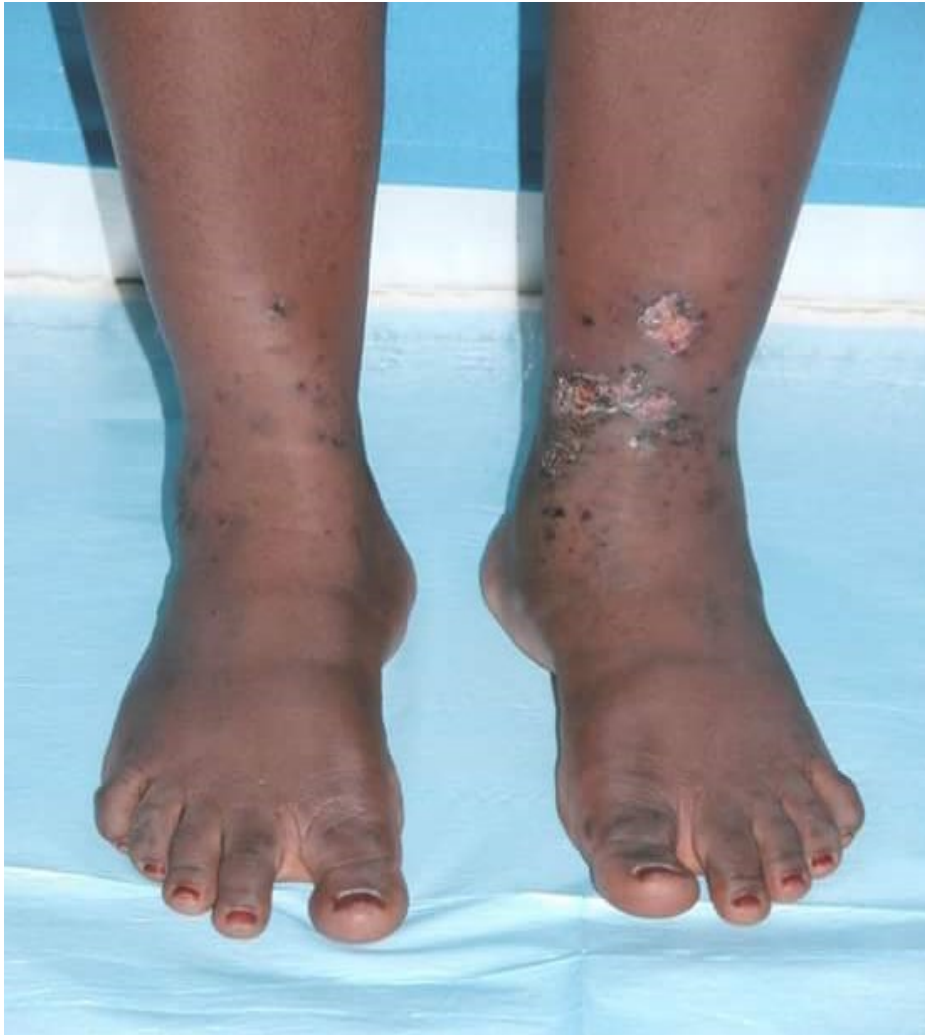

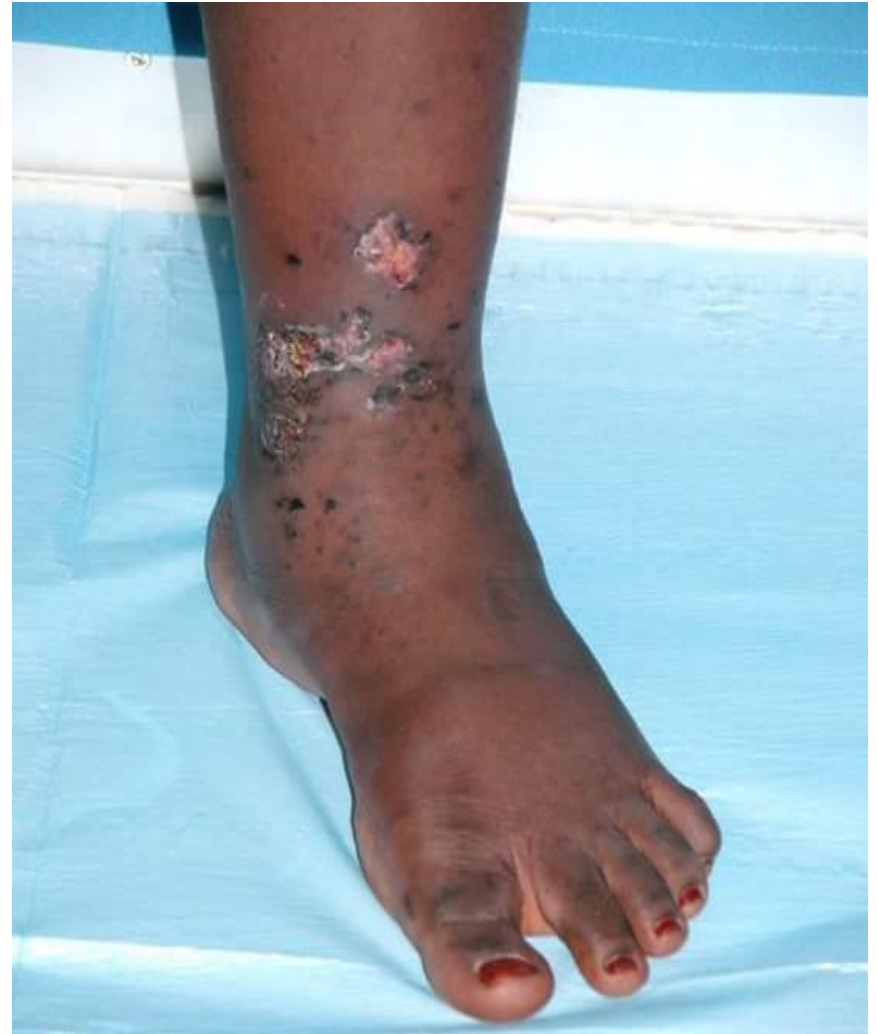

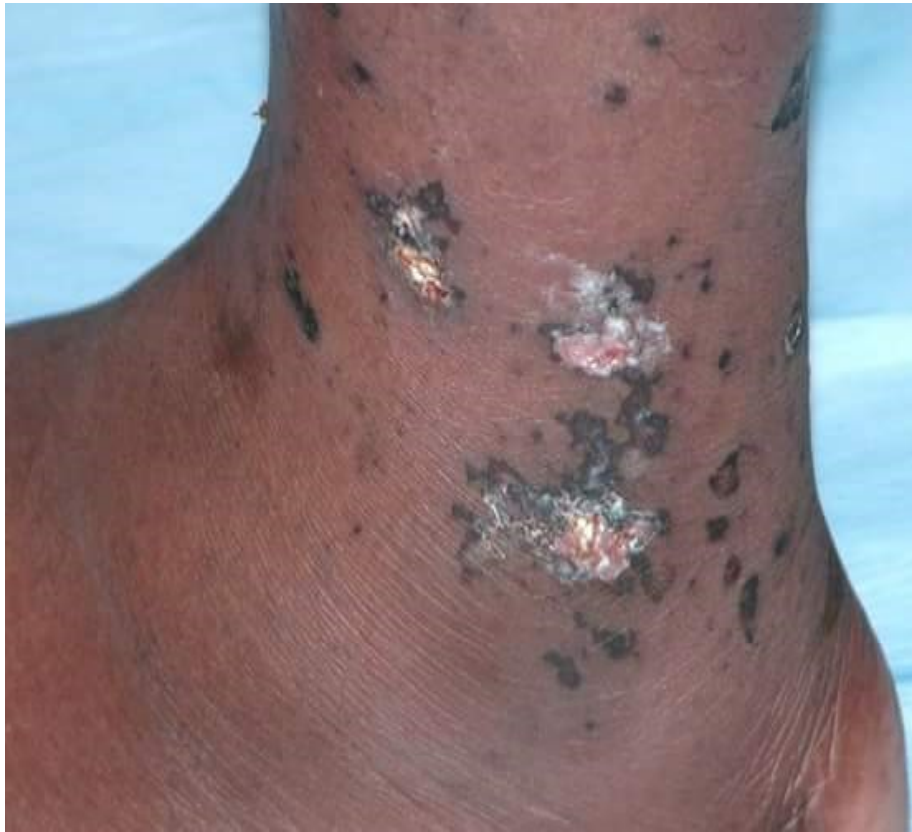

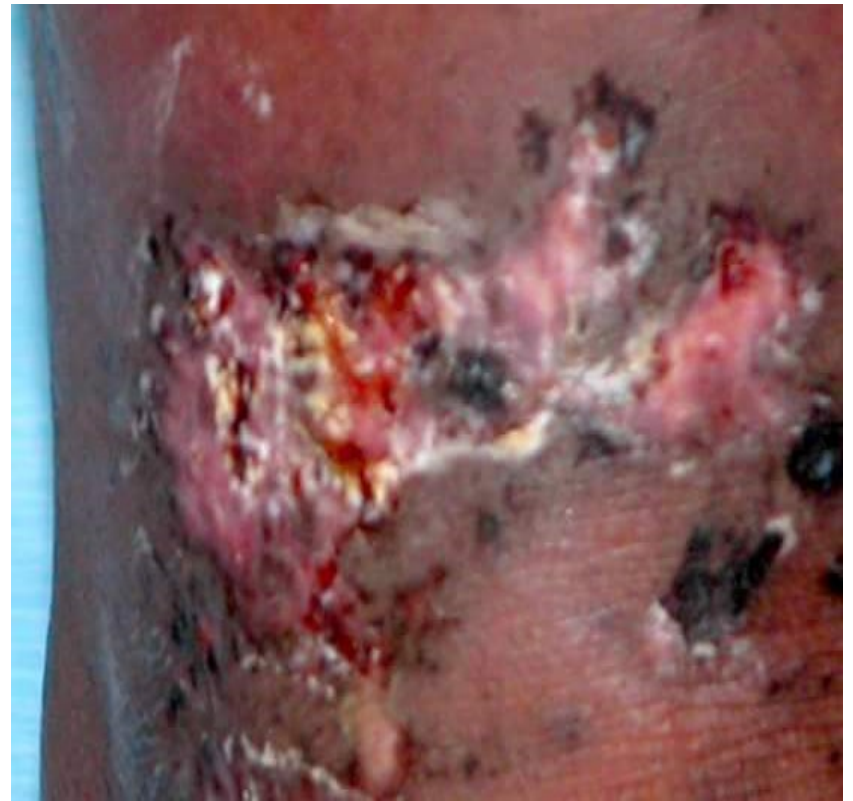

## Allergic cutaneous vasculitis (necrotizing vasculitis)







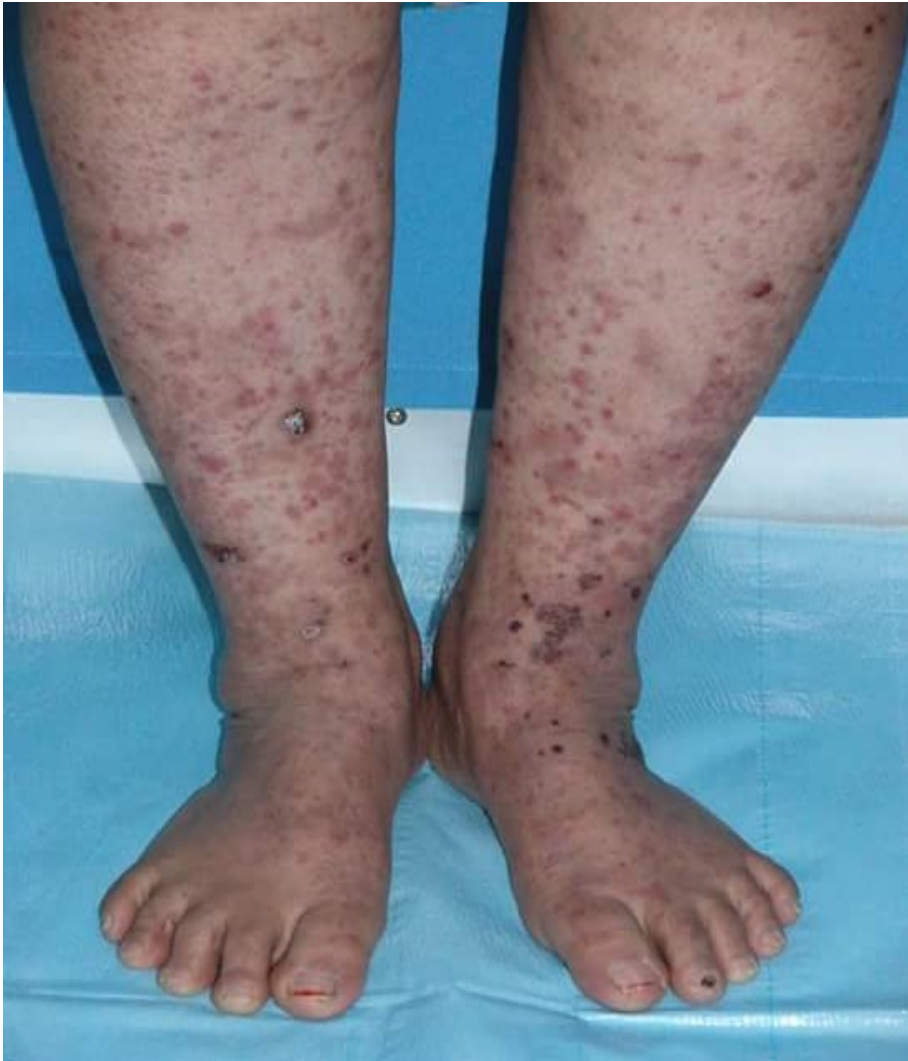

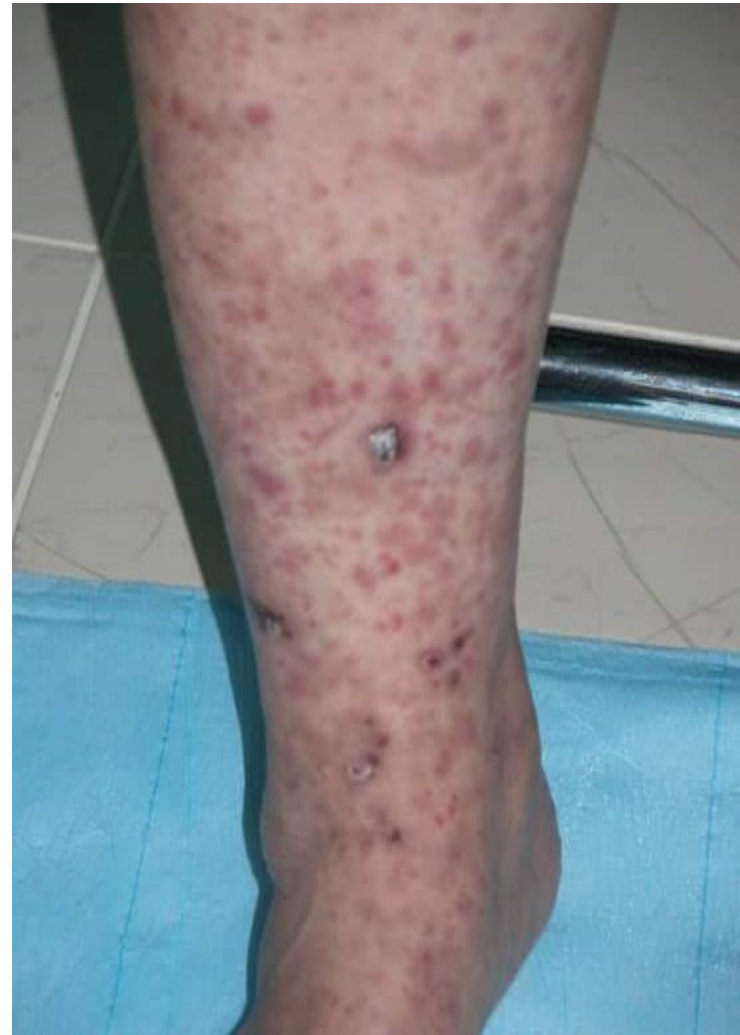

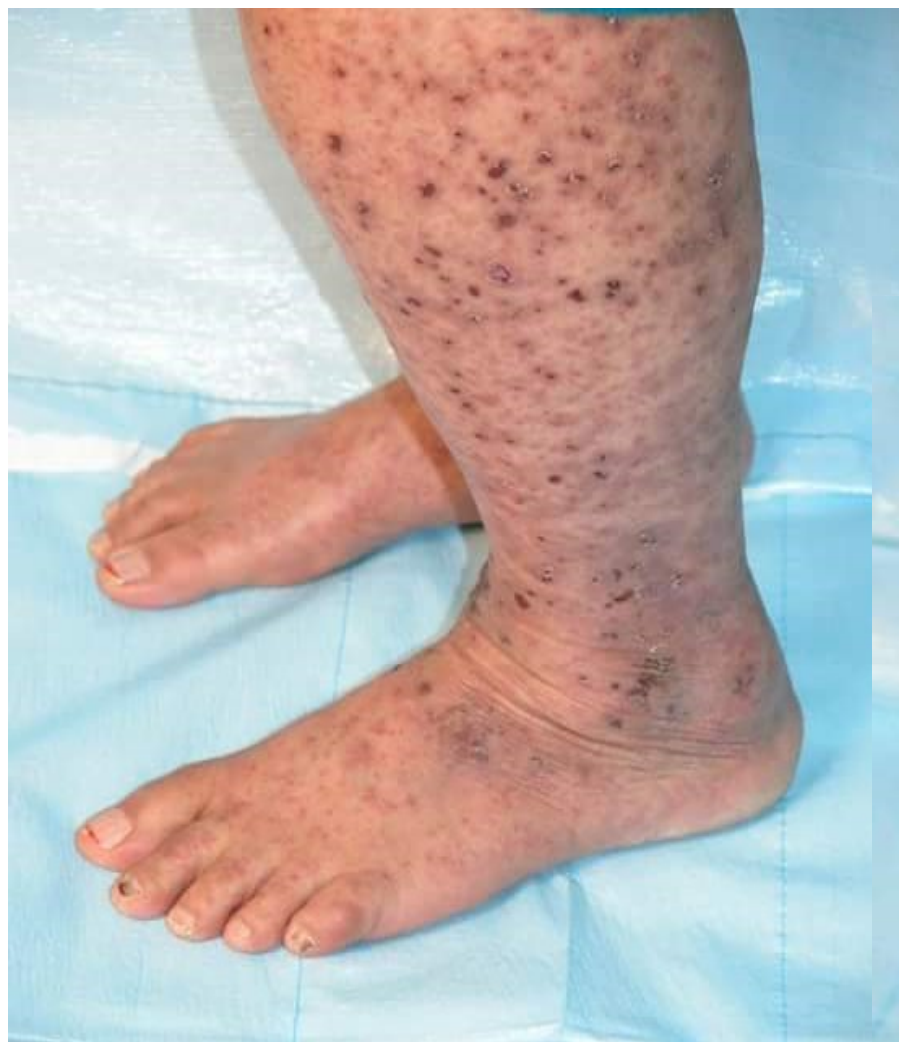

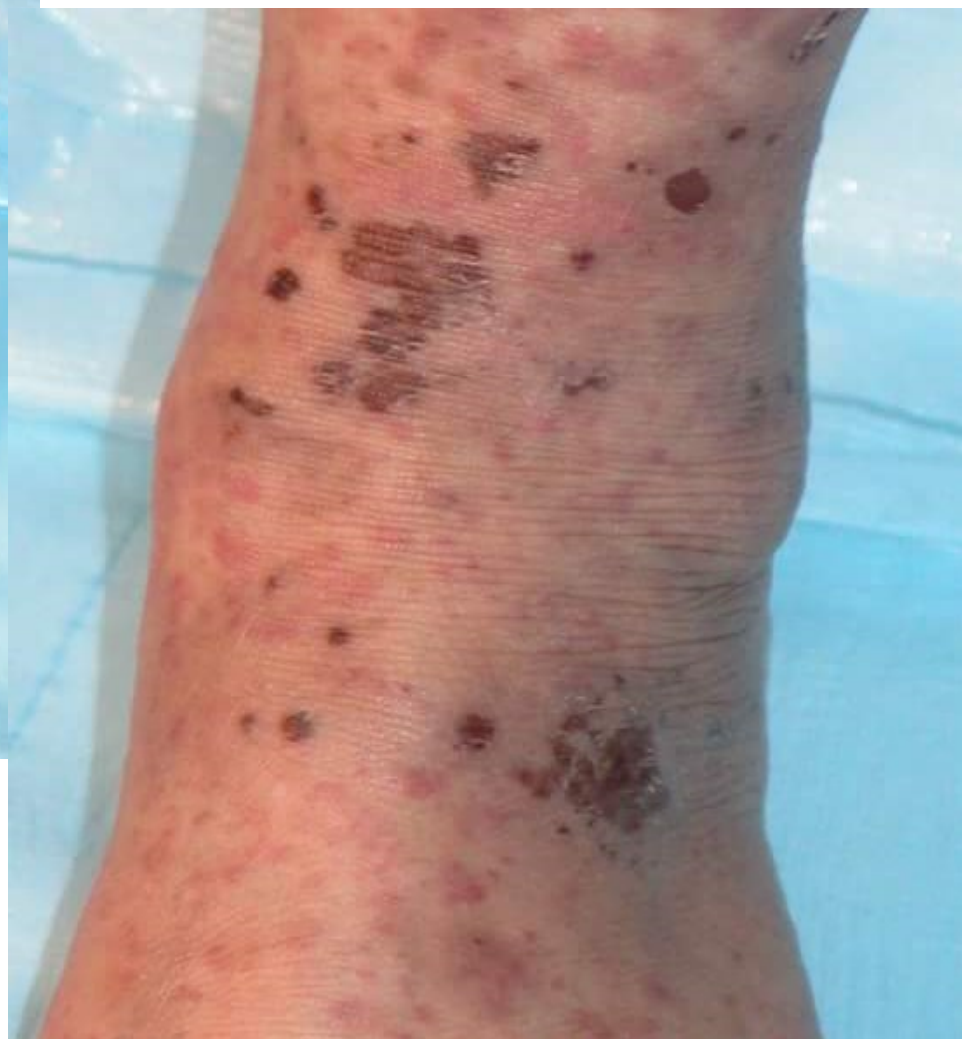

# Molluscum contagiosum



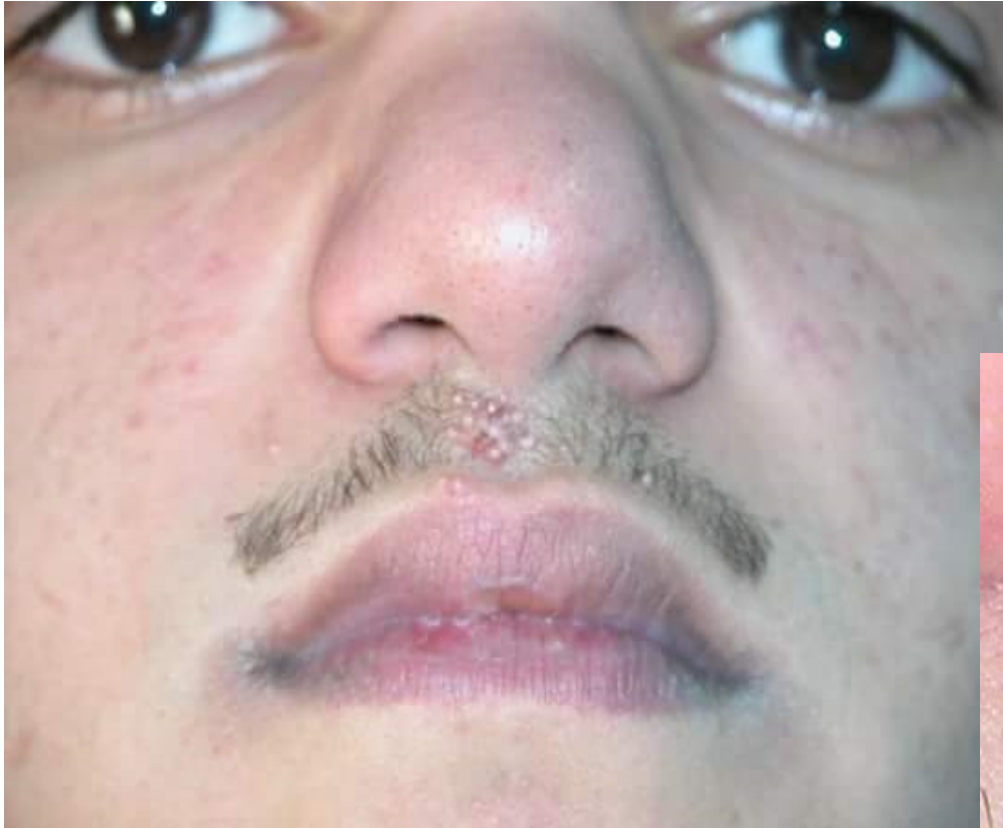

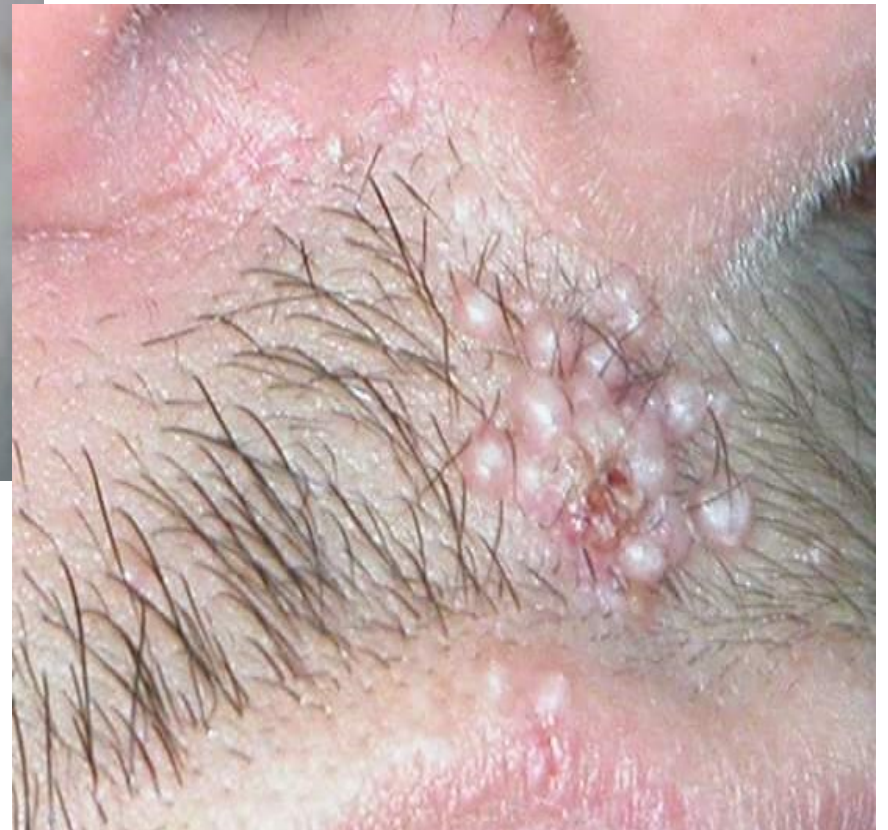

## Tinea imbricata

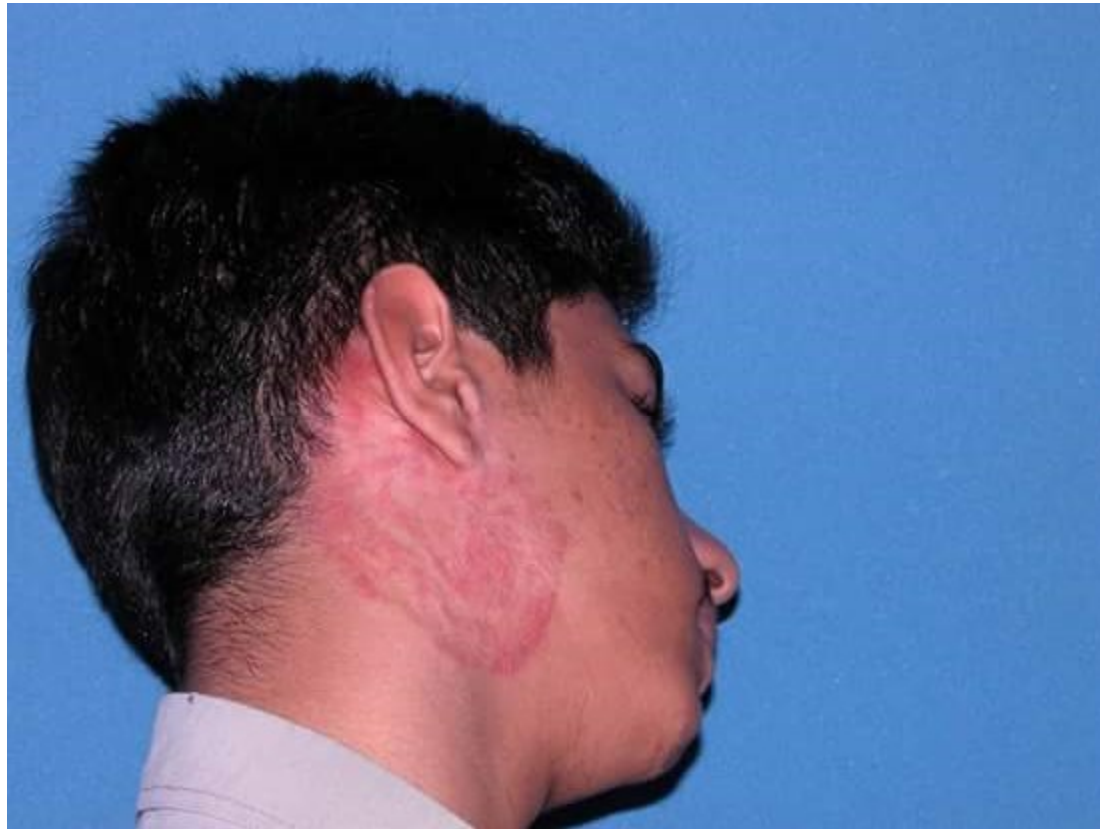

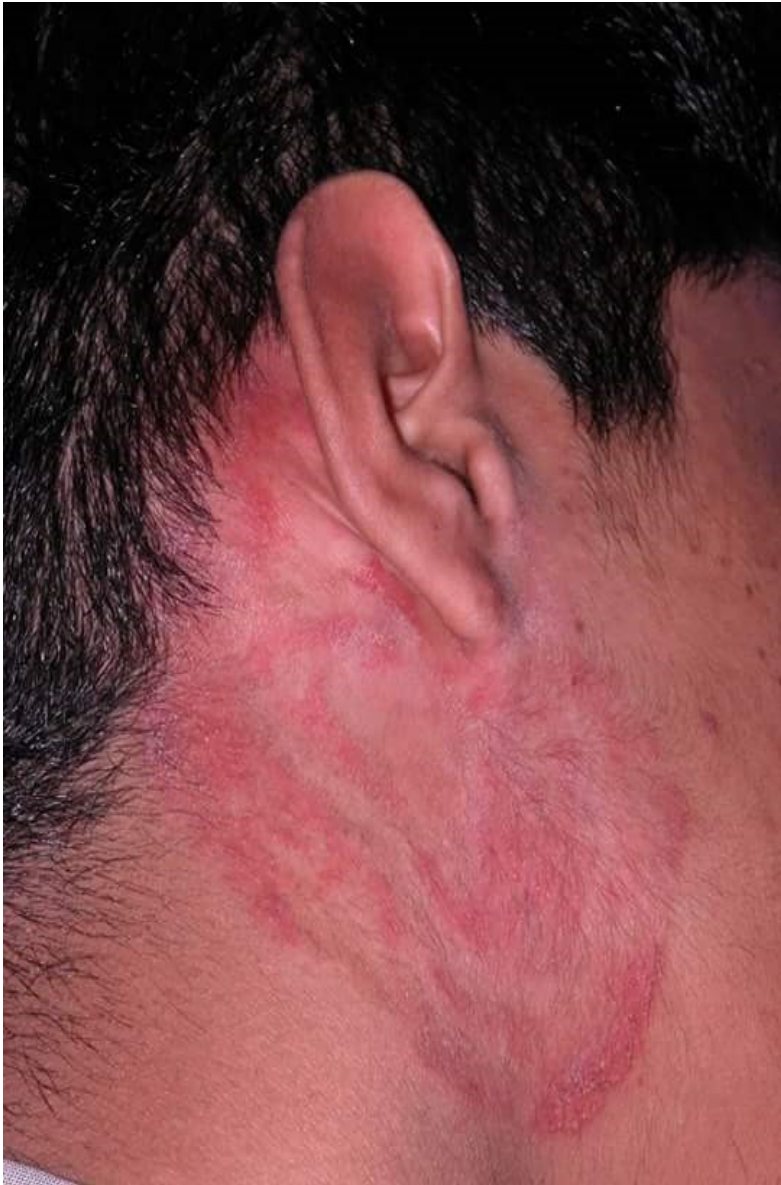

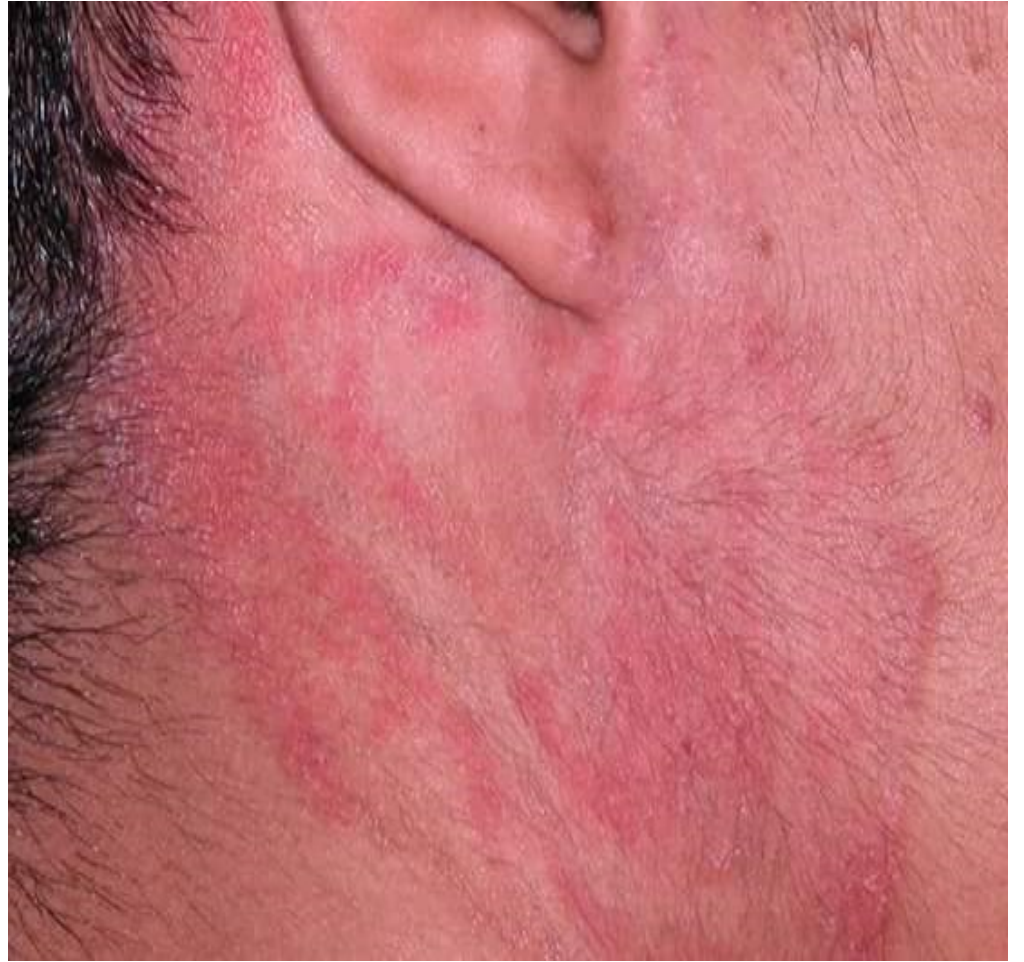

# Histoid leprosy









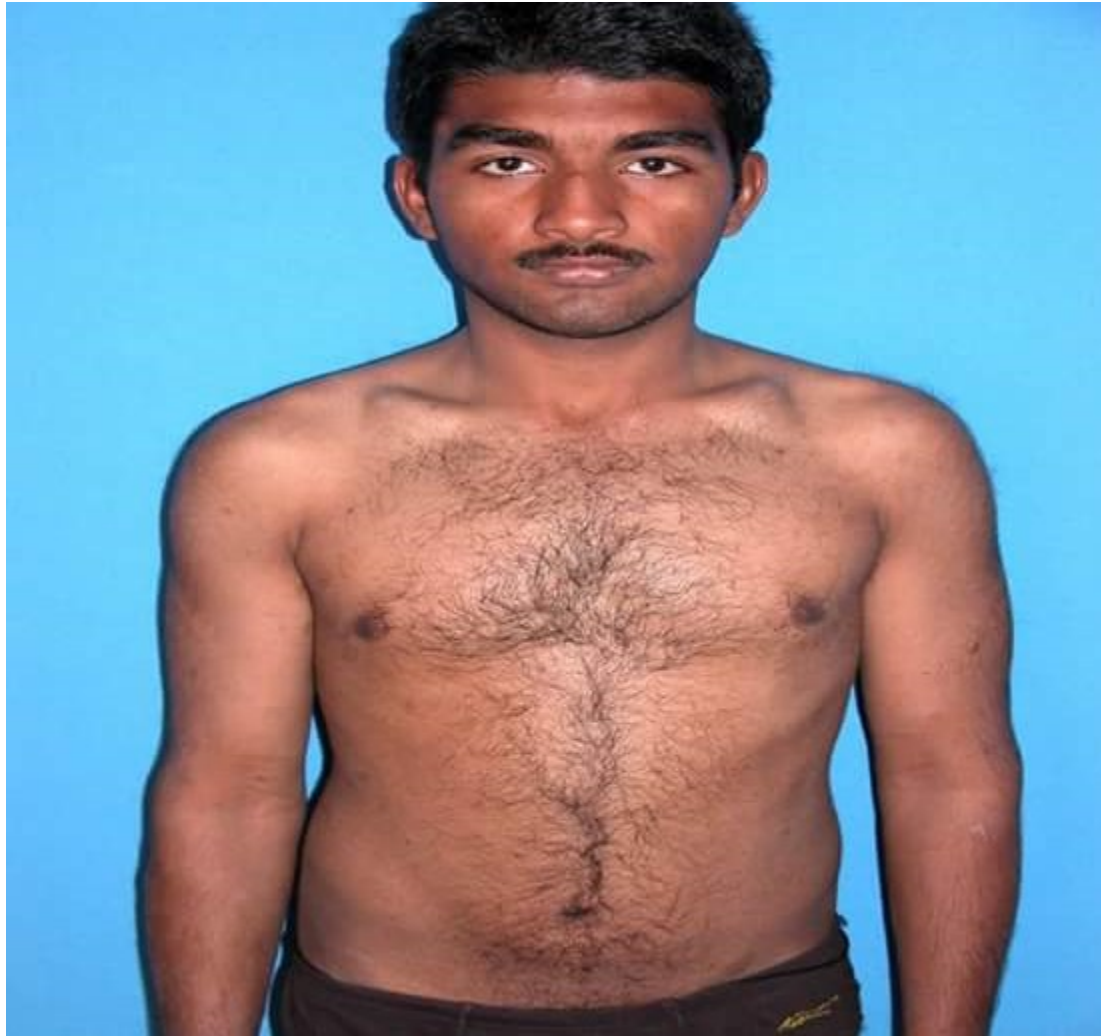

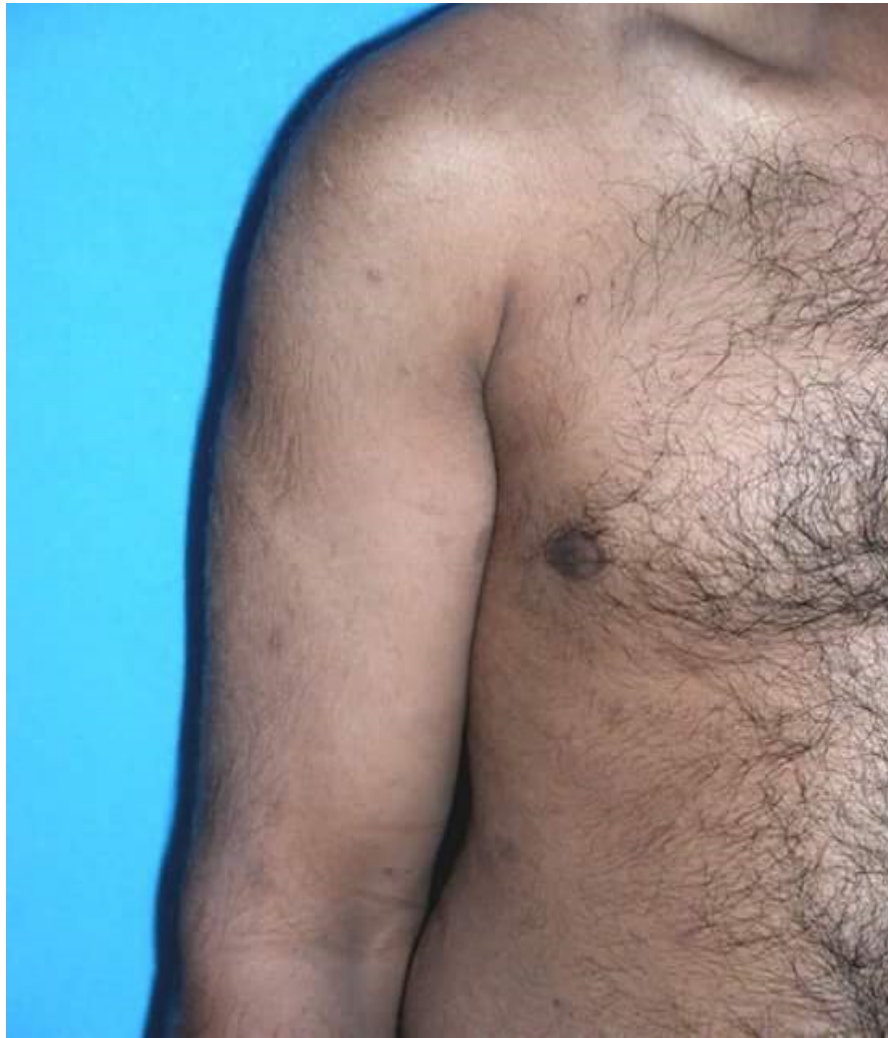

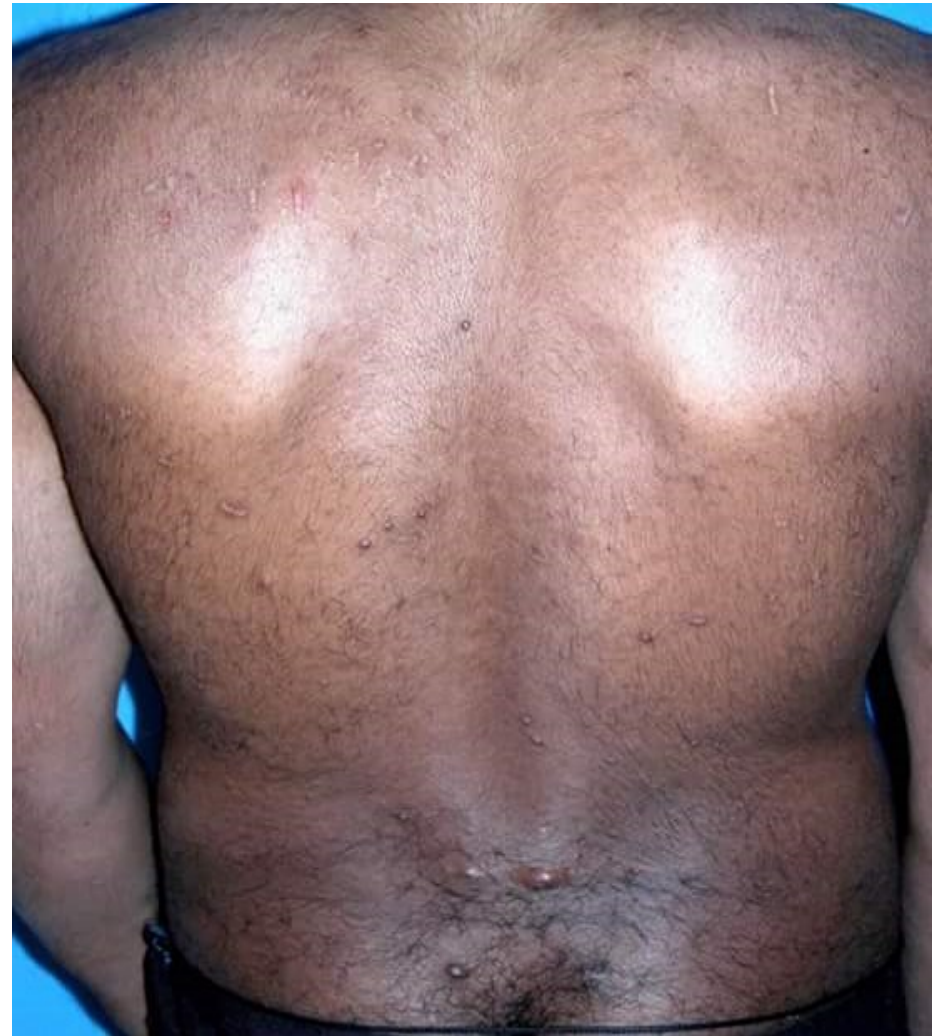

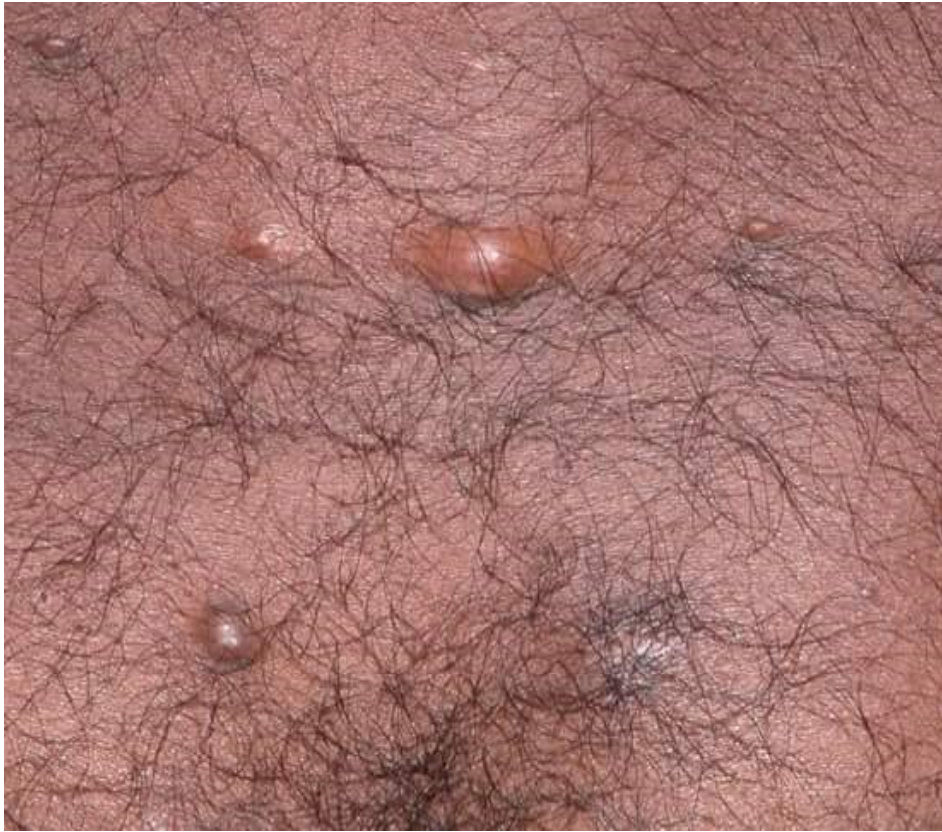

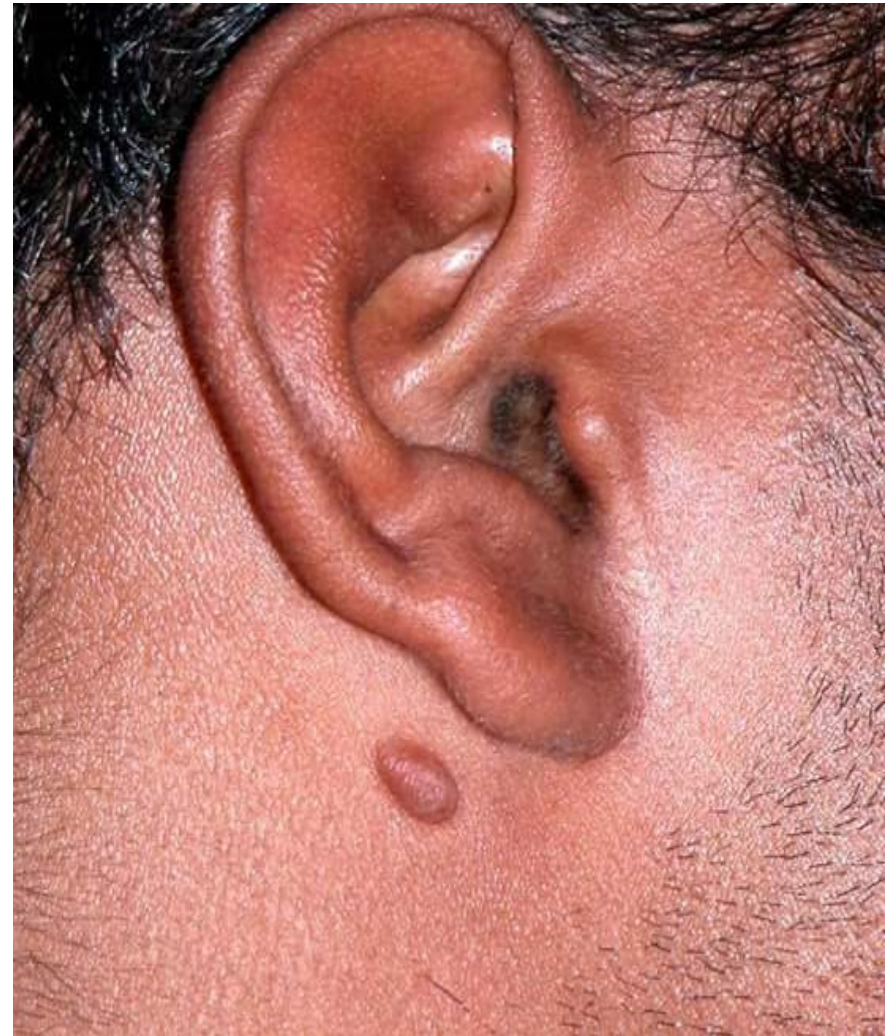

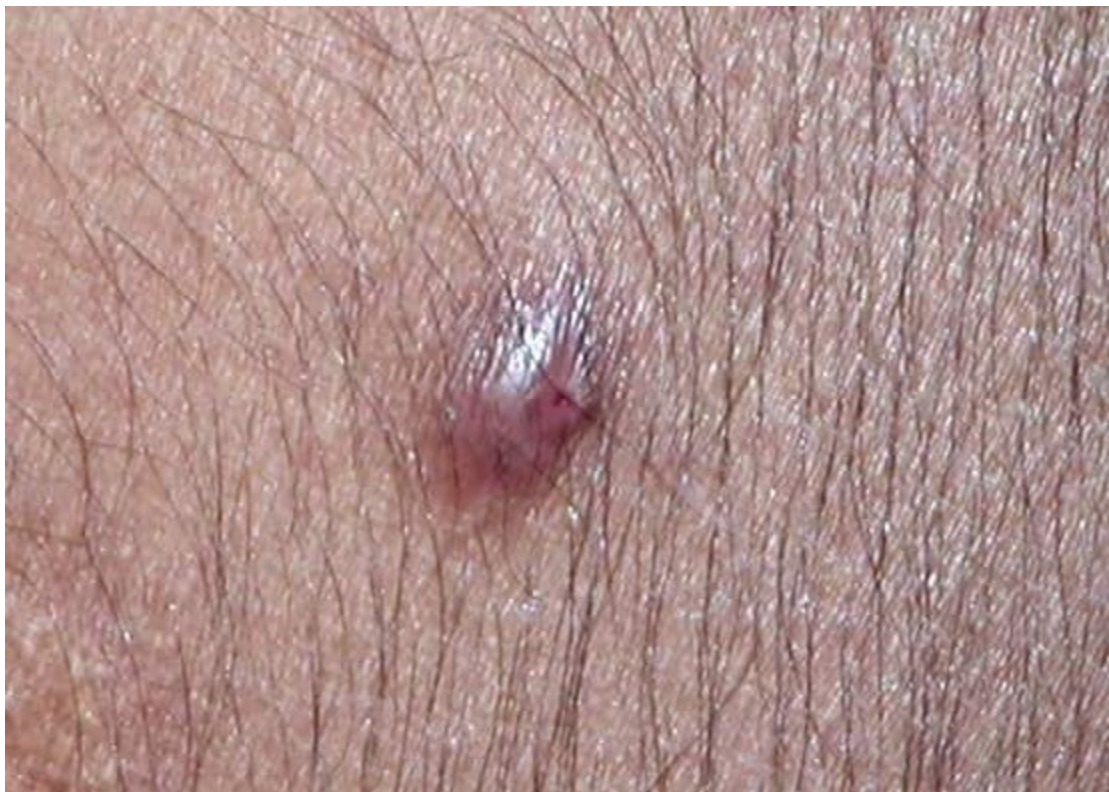

# Darier's disease



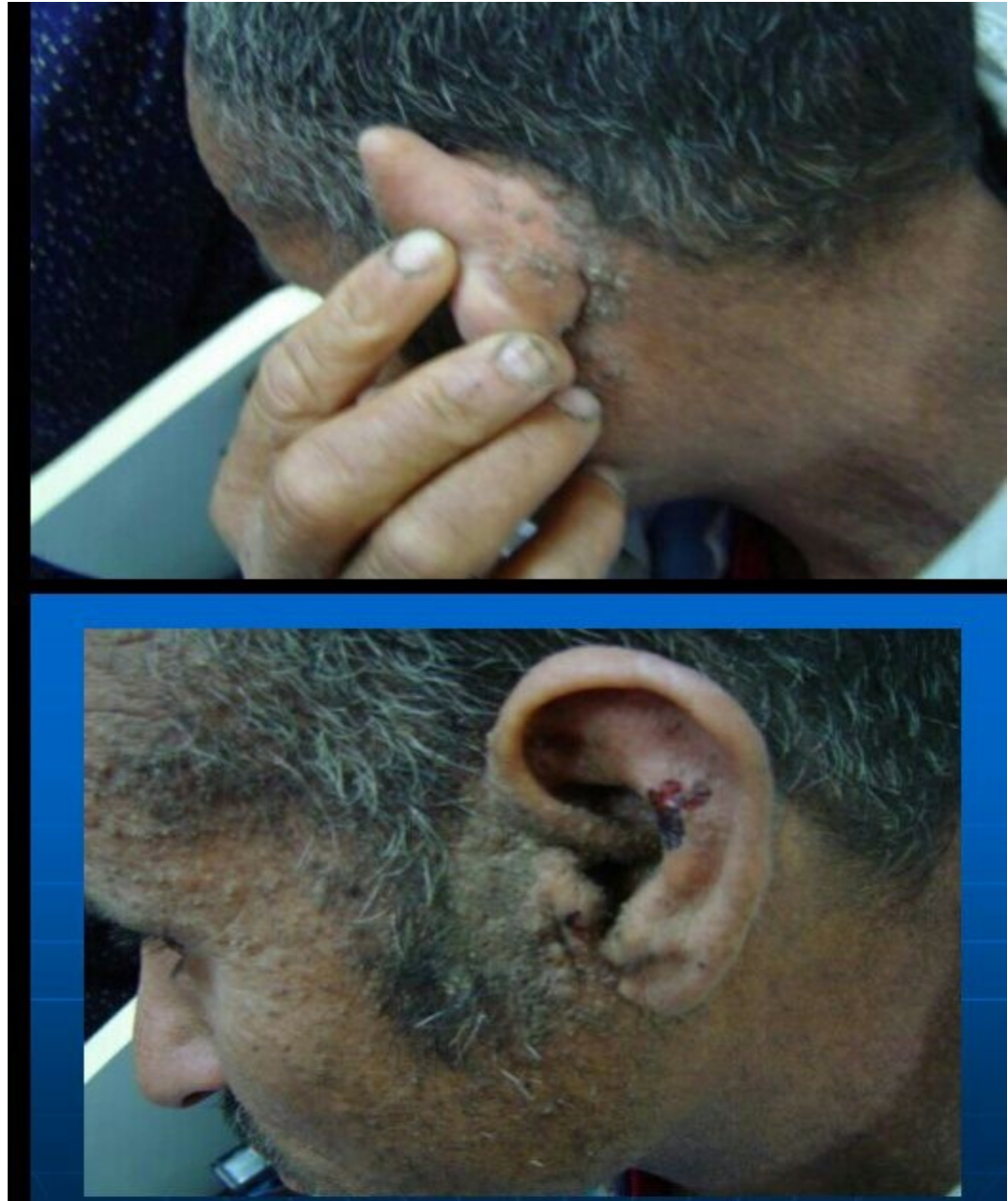

# Porokeratosis

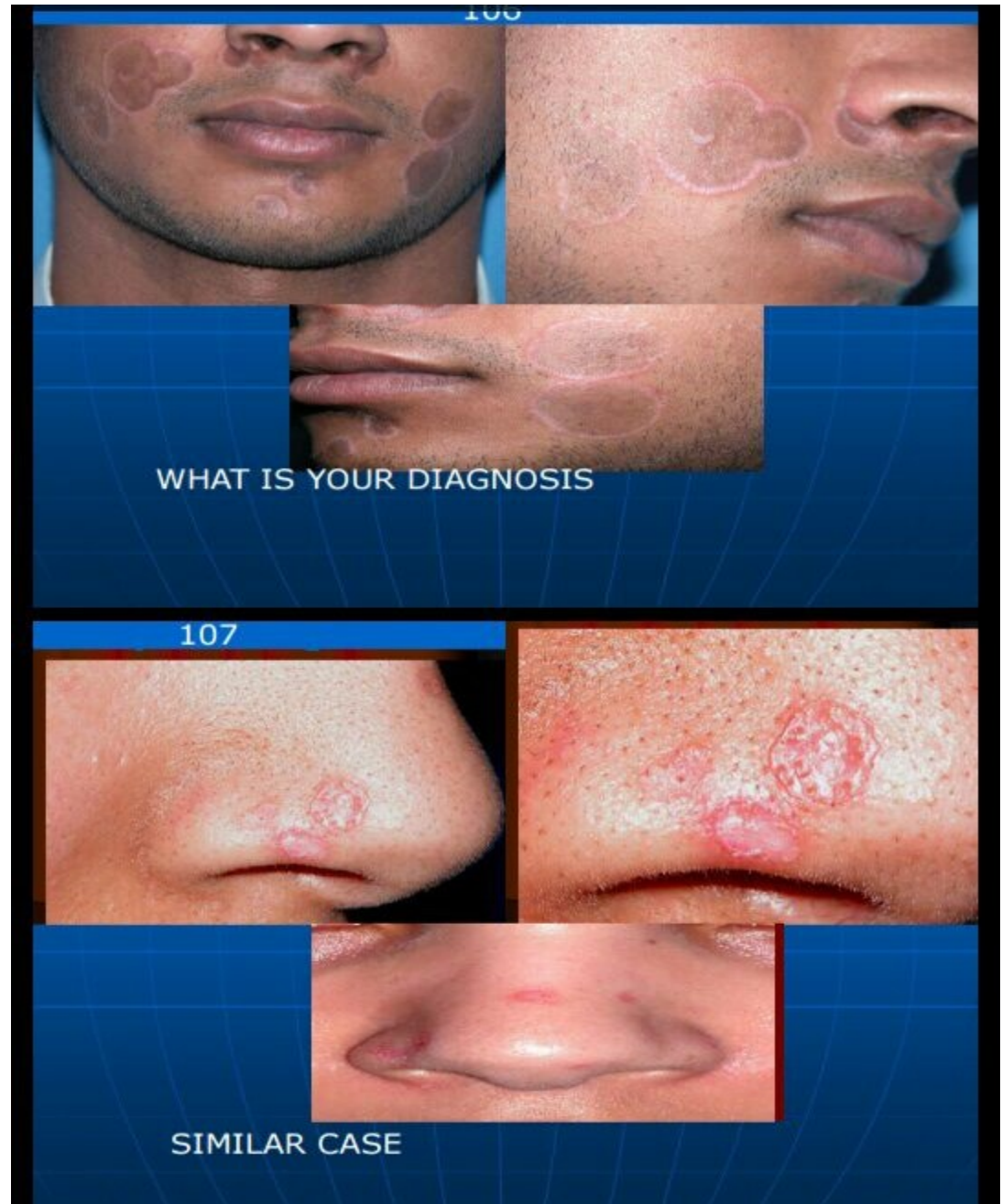

# Tuberous sclerosis





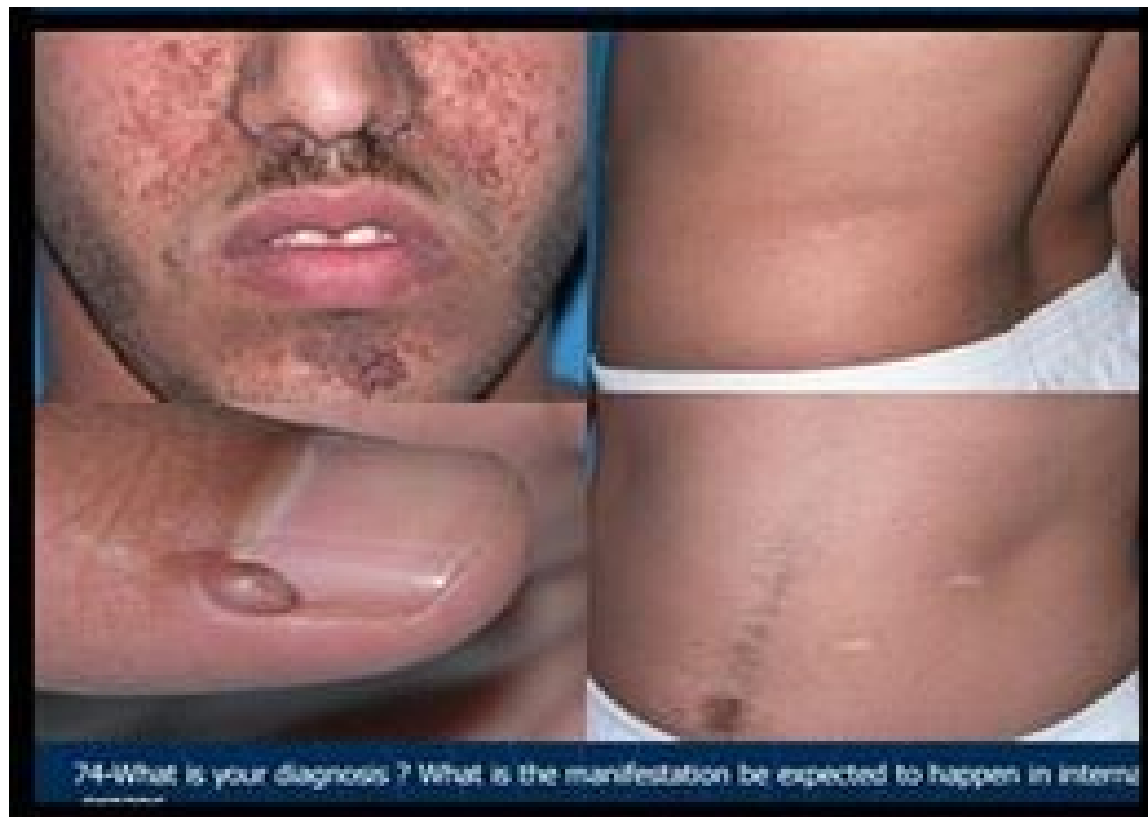

# Borderline leprosy







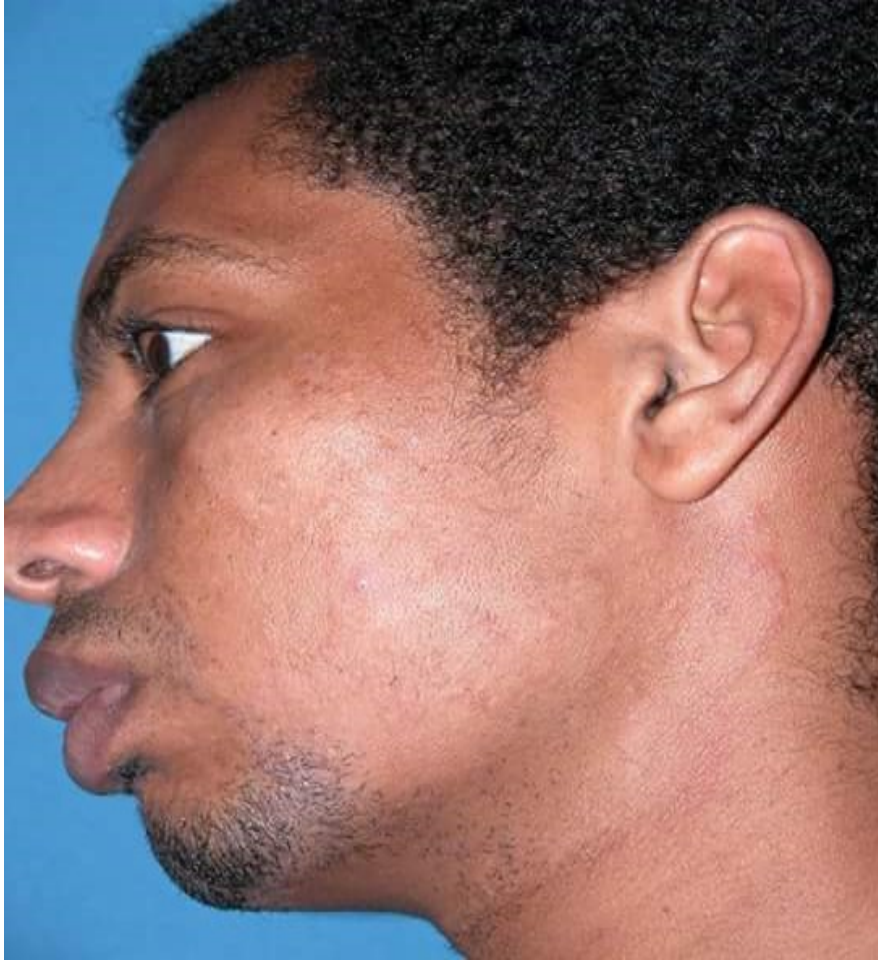

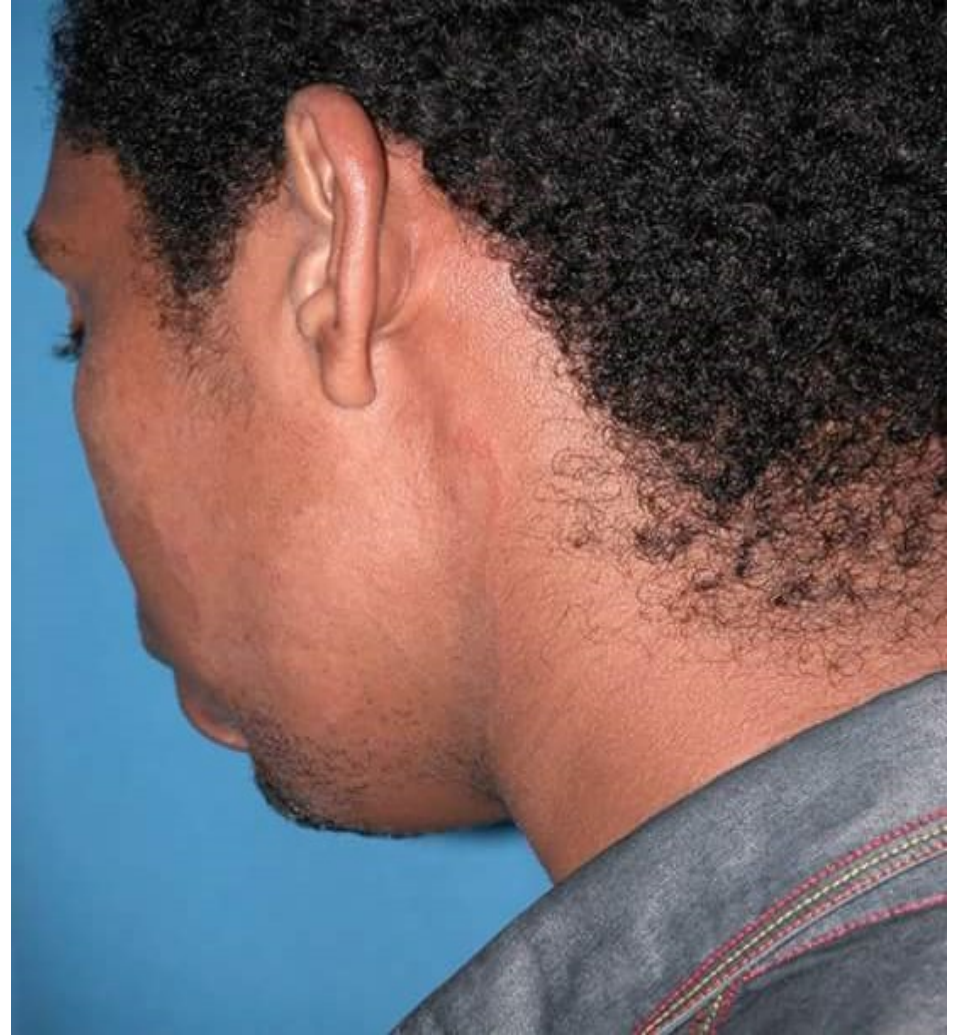

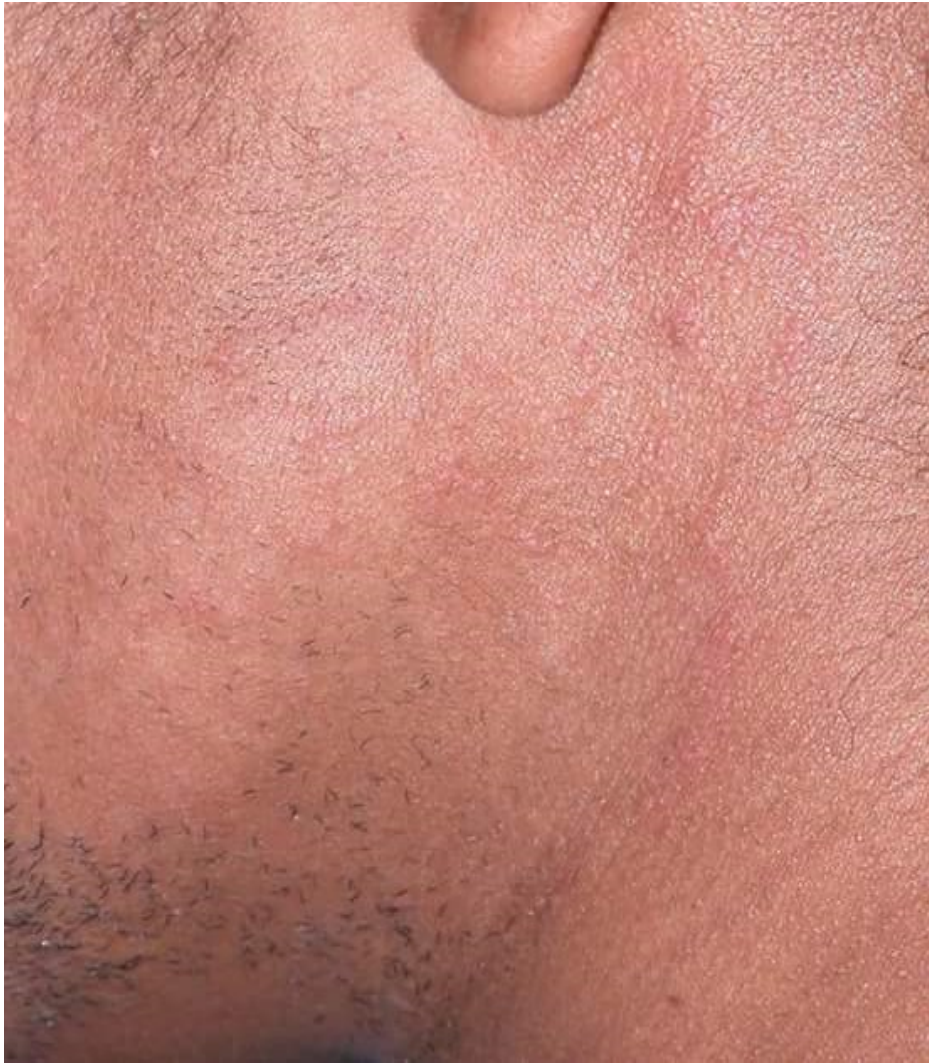

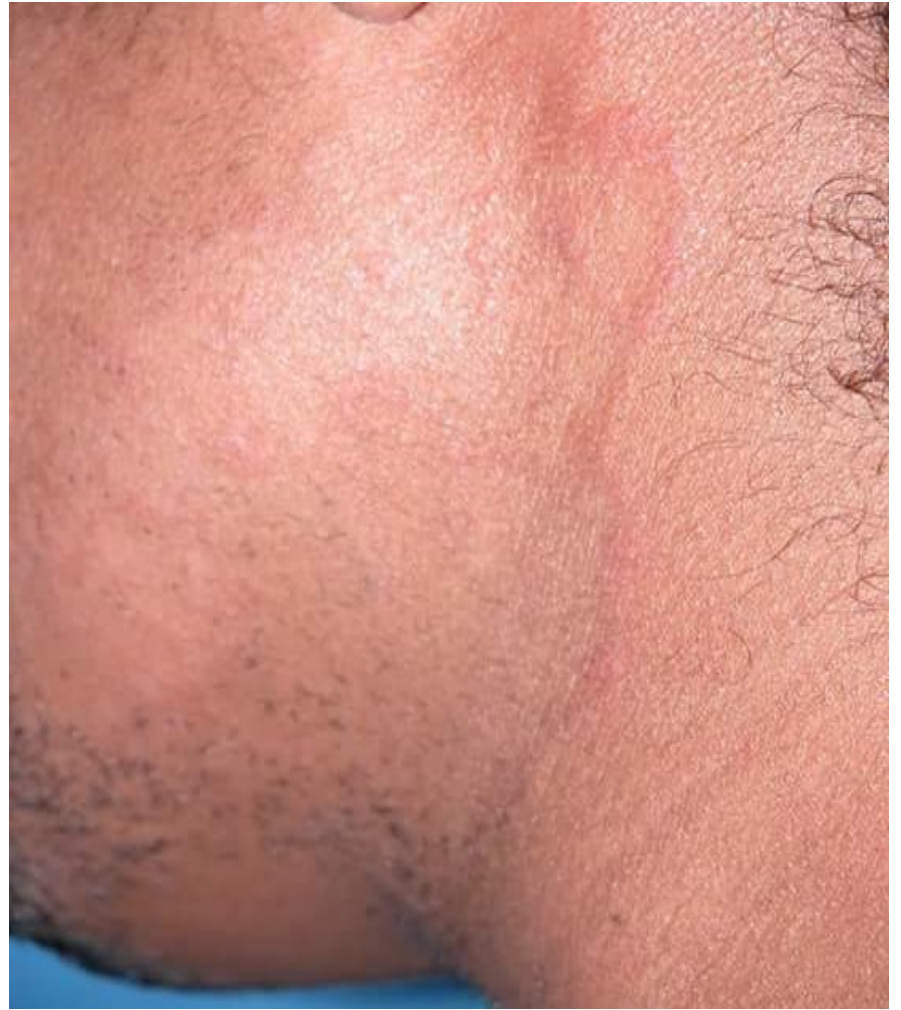

# Molluscum contagiosum



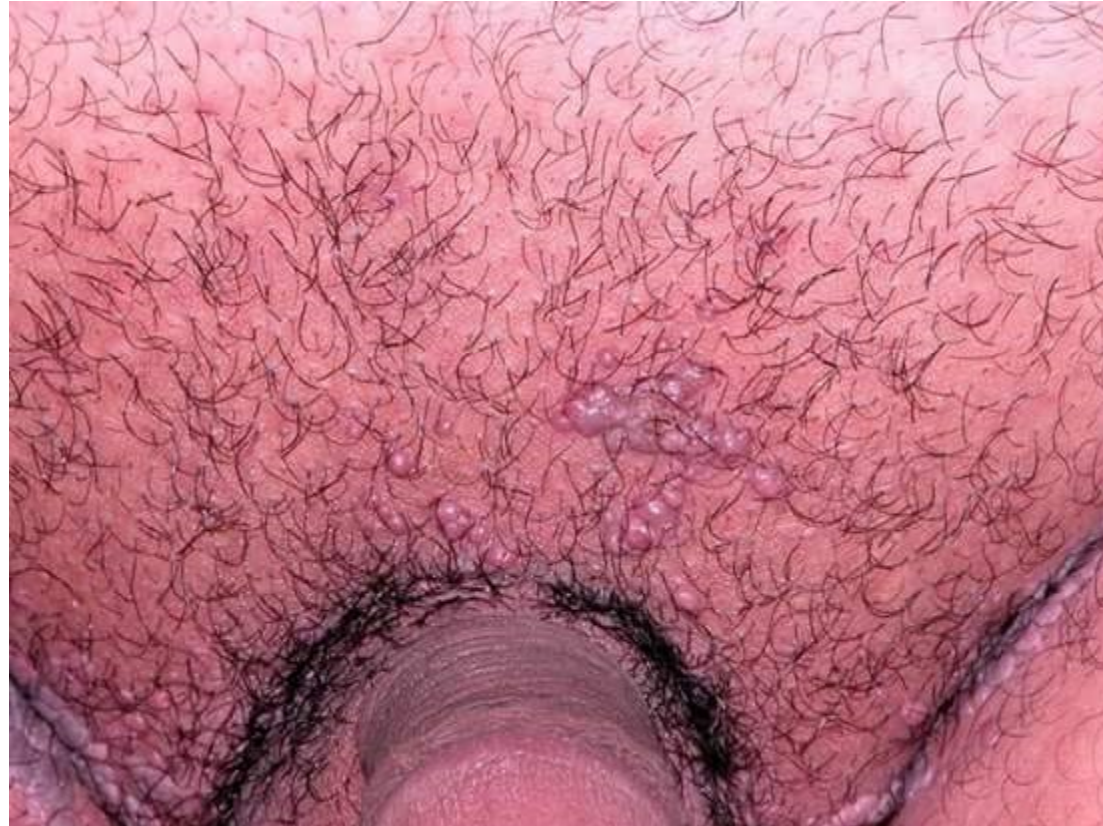

wart





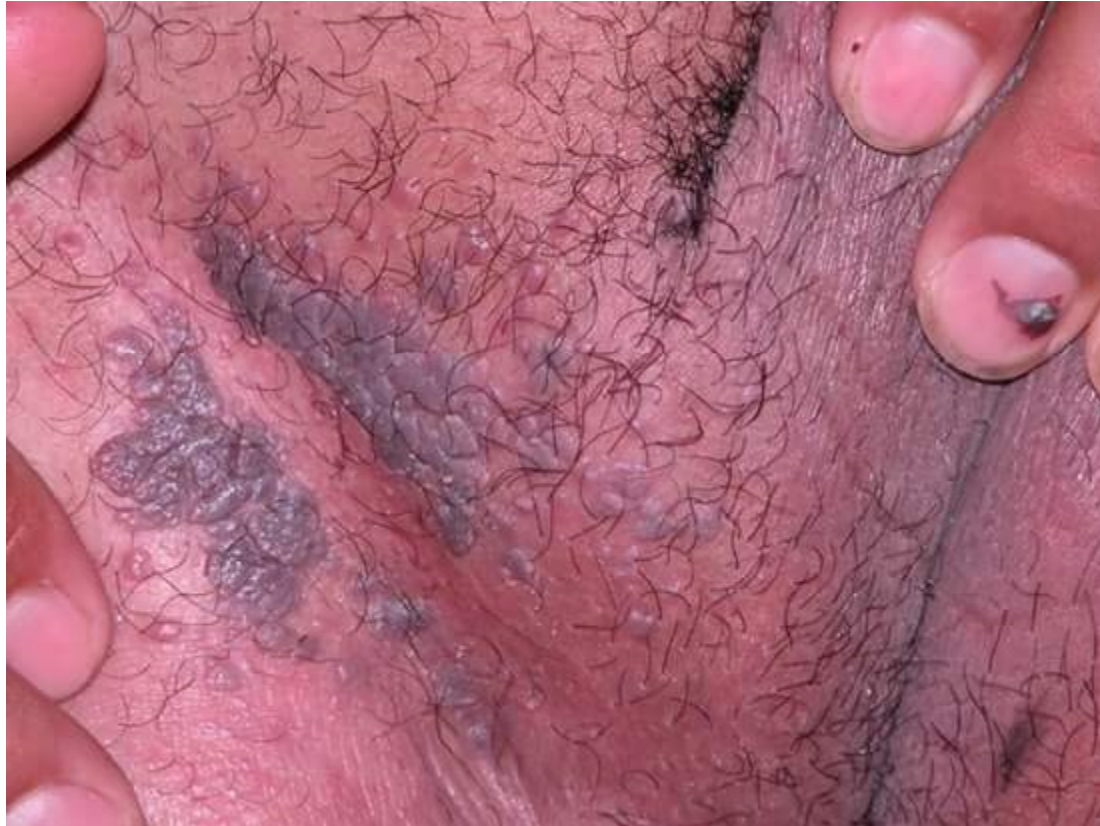

# Sporotrichosis





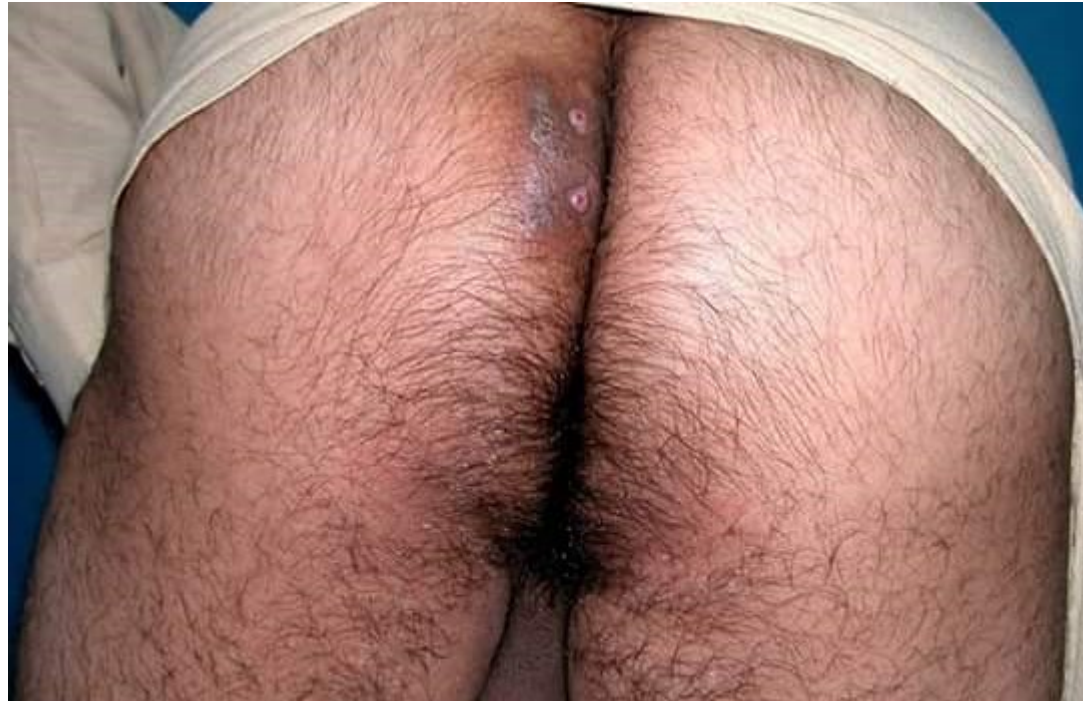

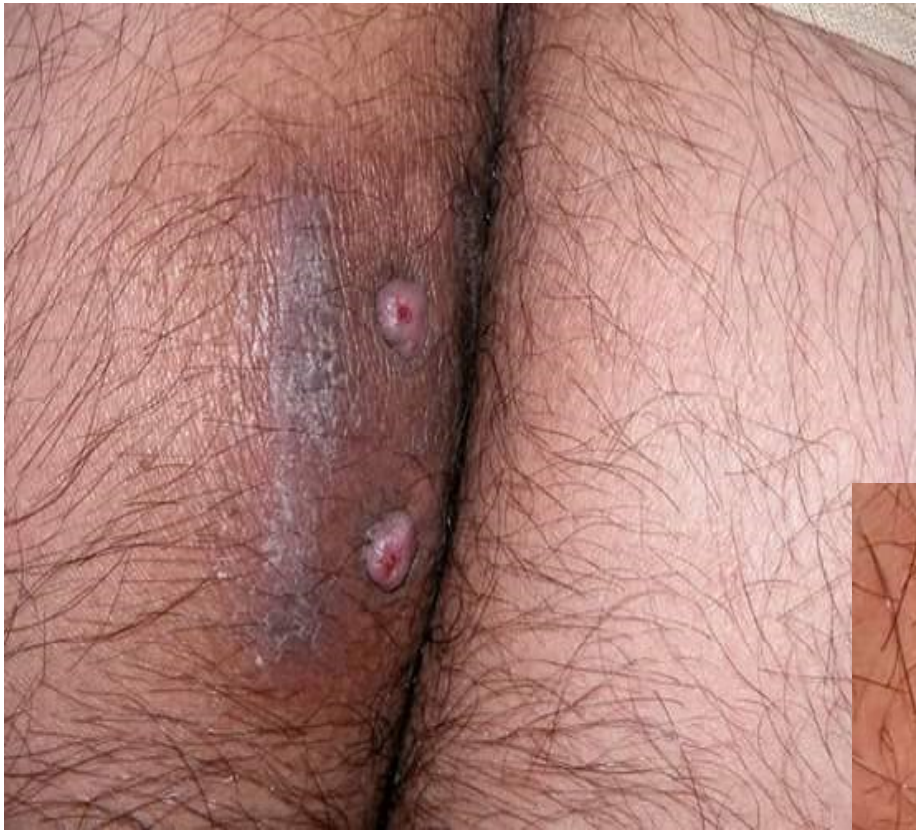

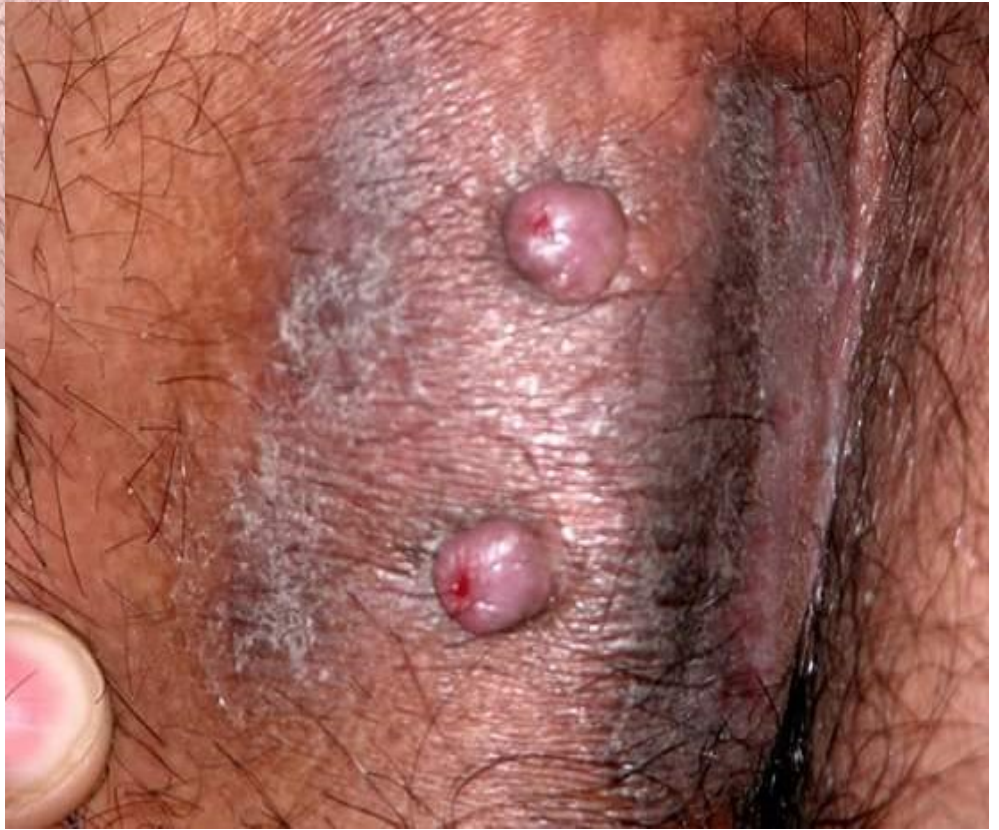

# Tuberculoid leprosy









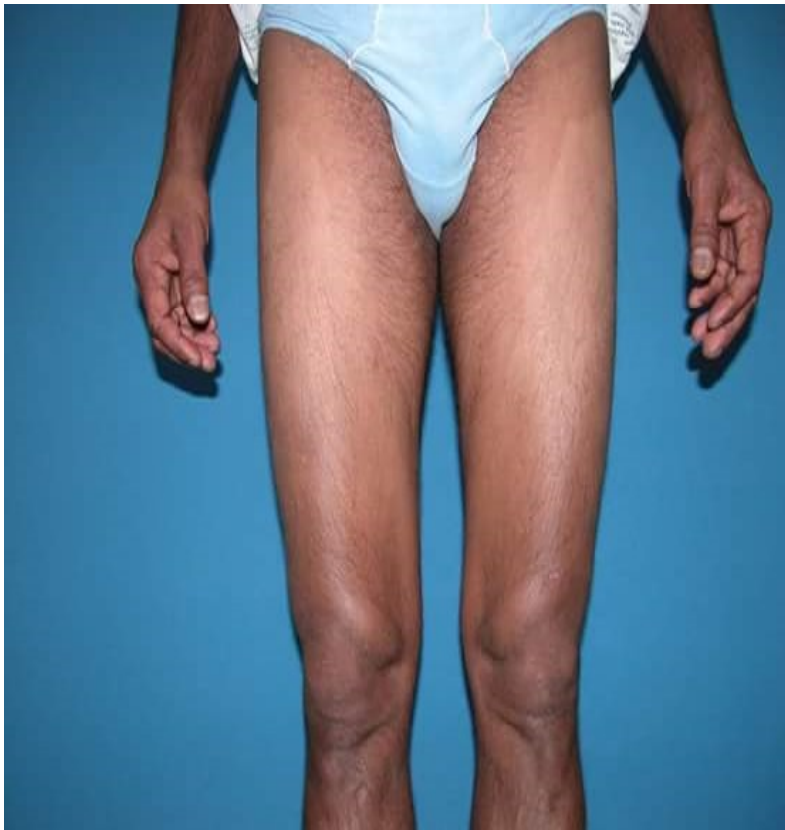

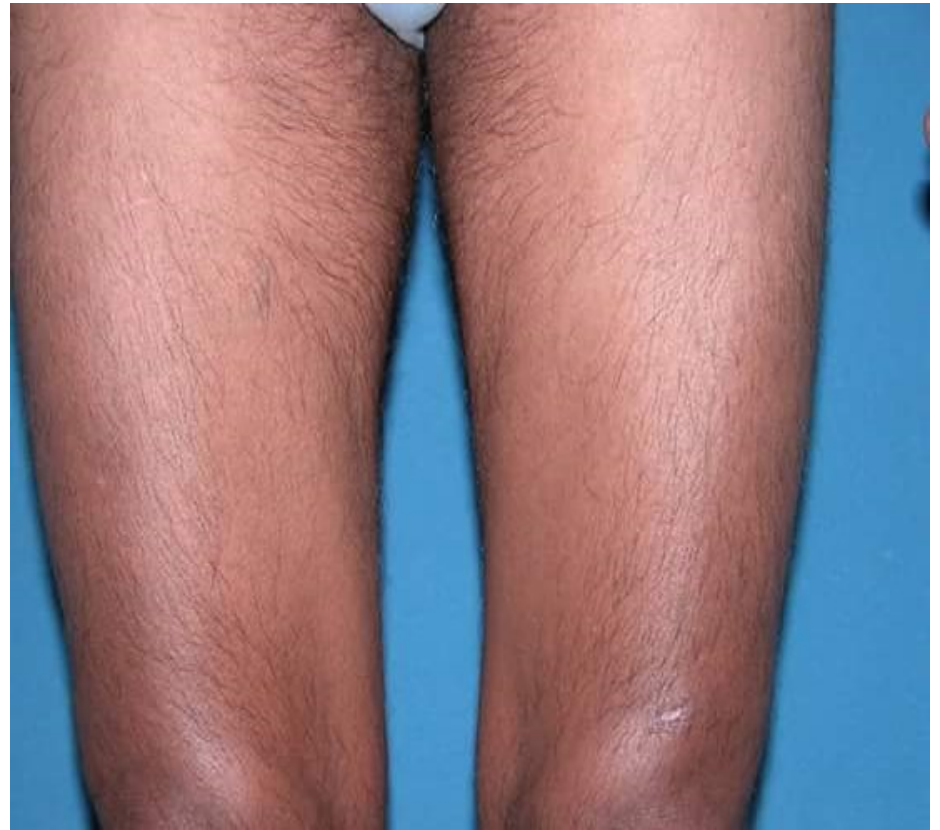

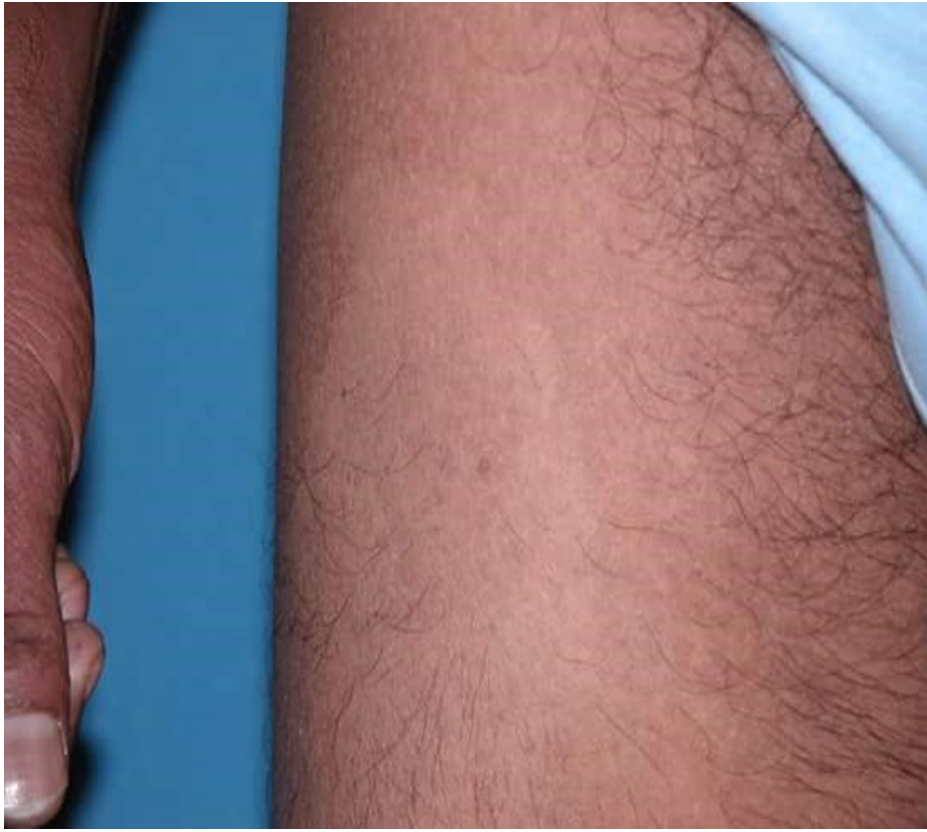

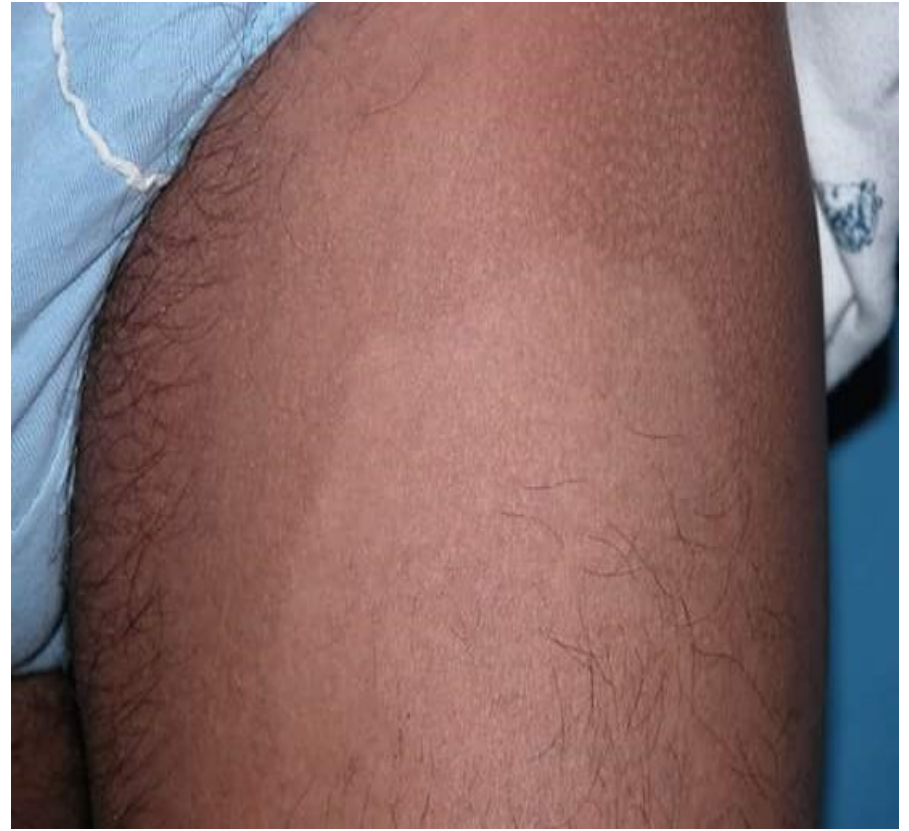

# Erythrasma





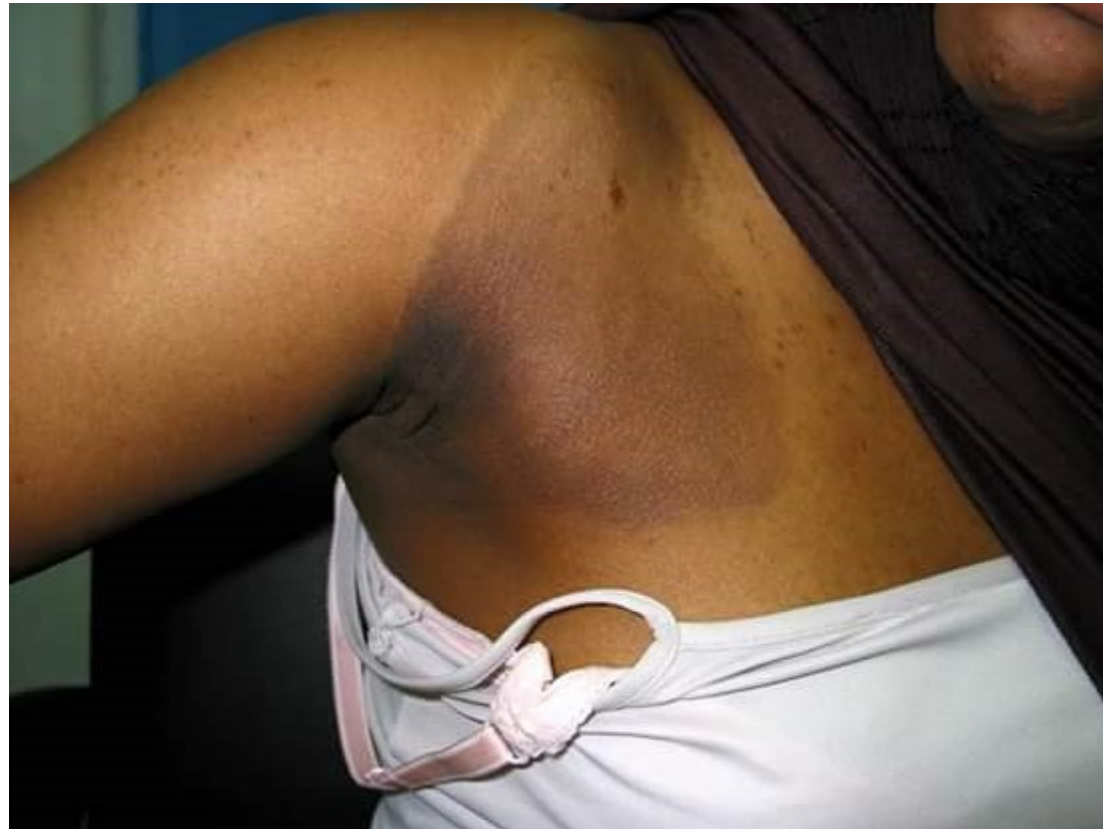

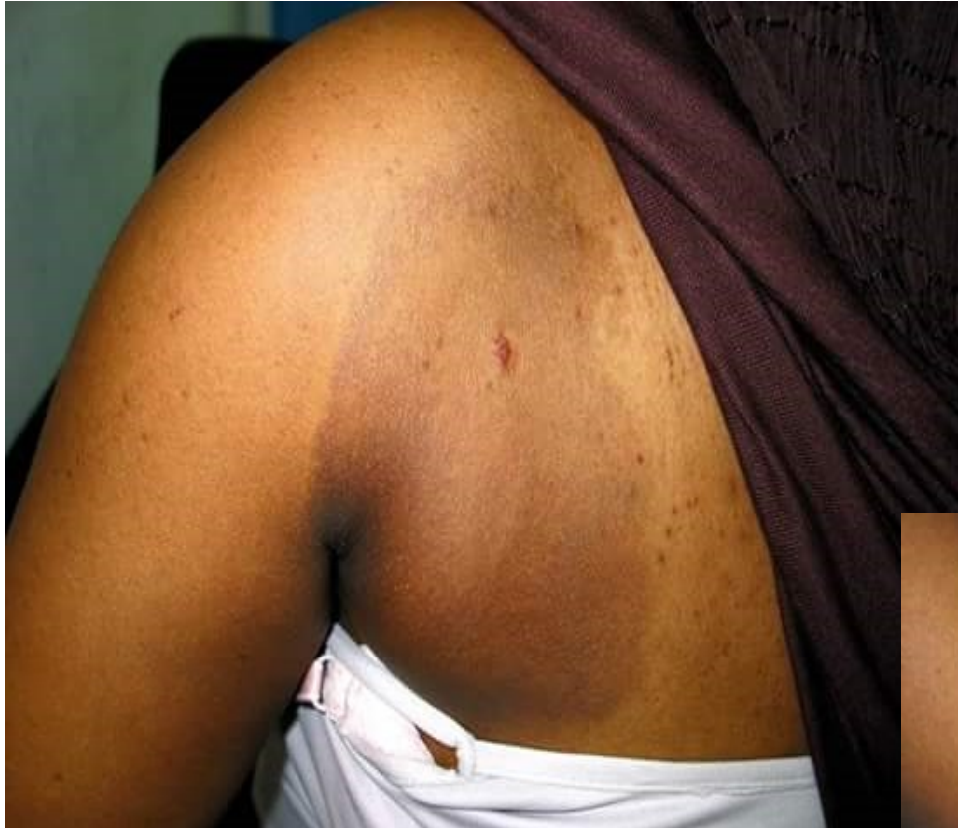

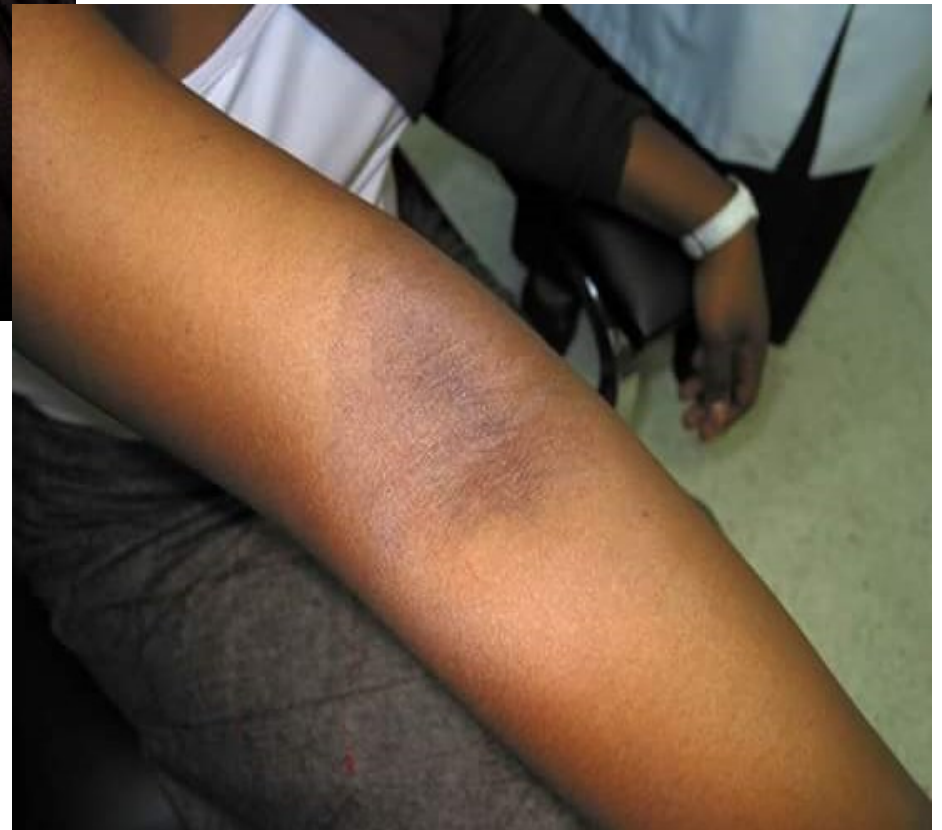

# leishmaniasis







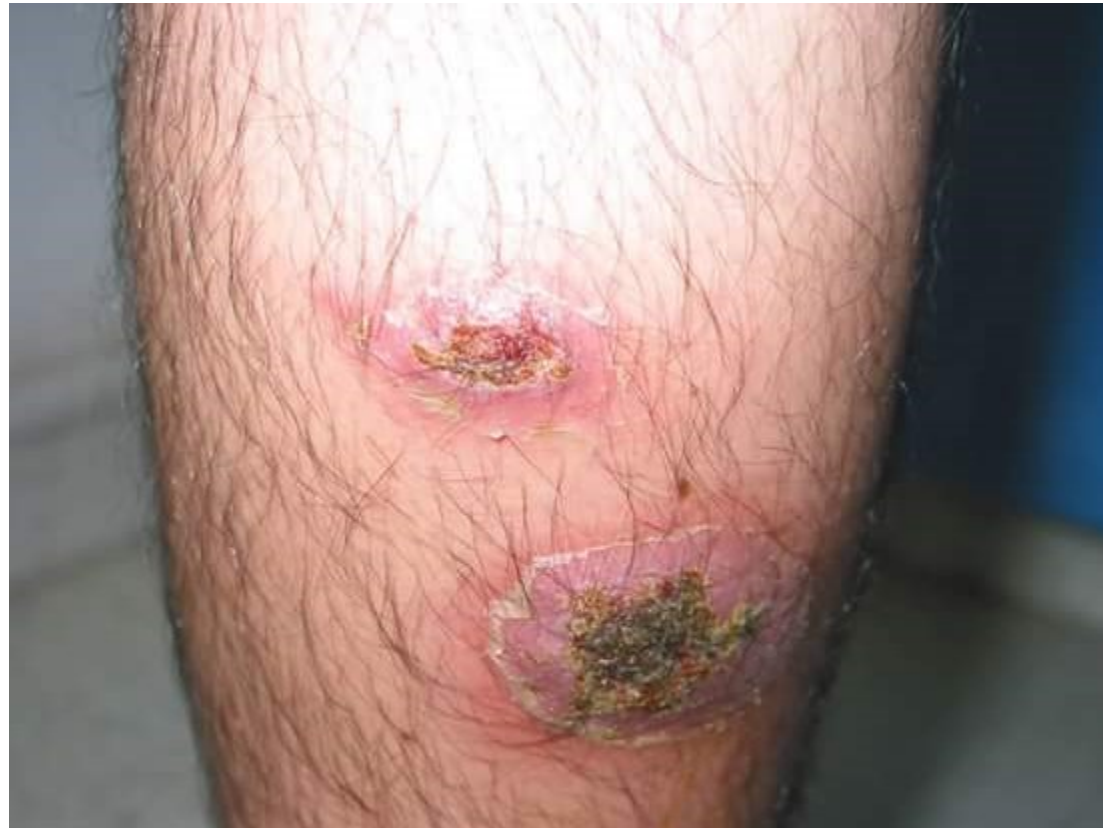

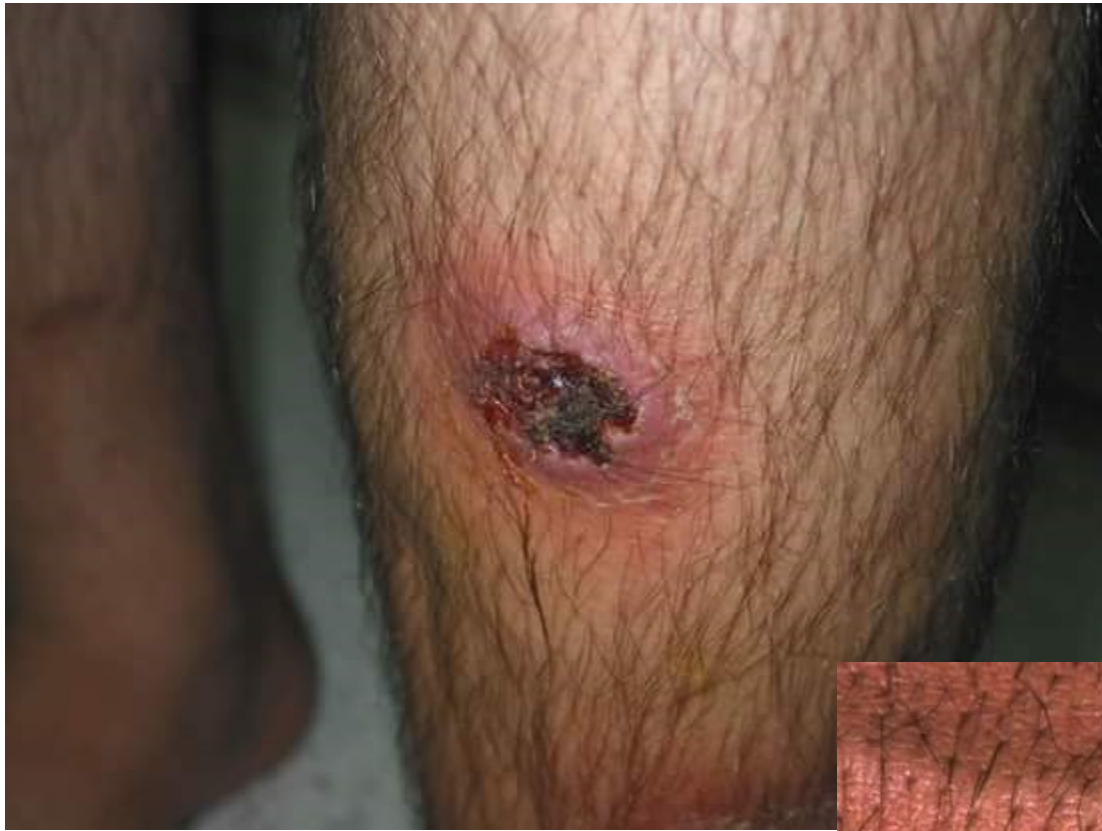

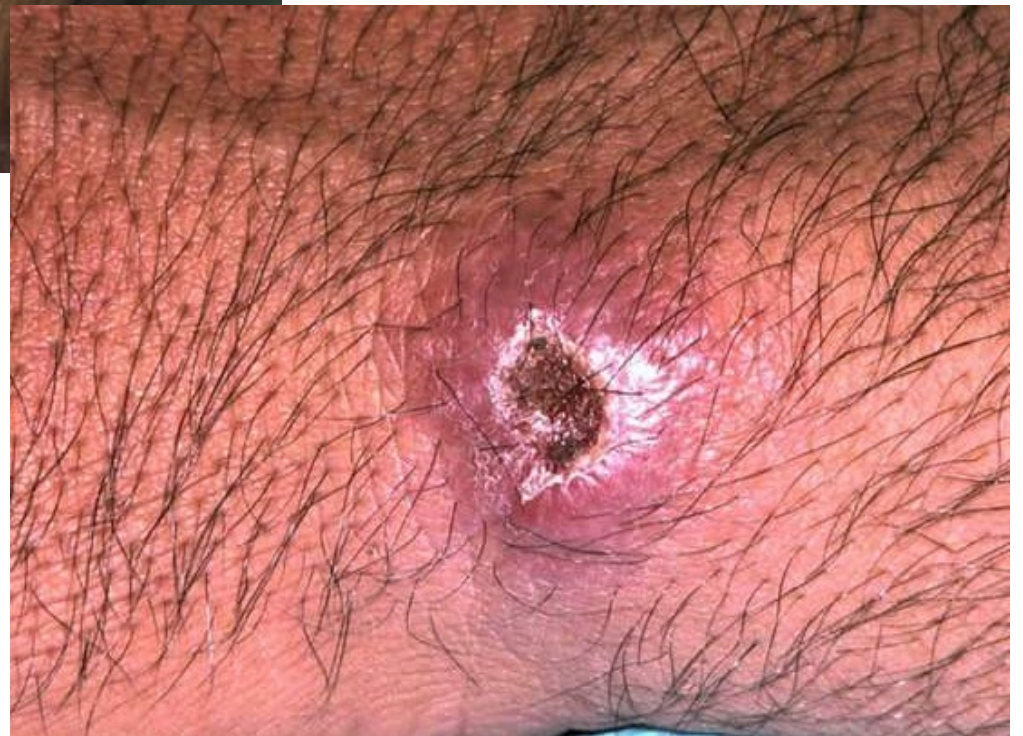

## Lepromatous leprosy







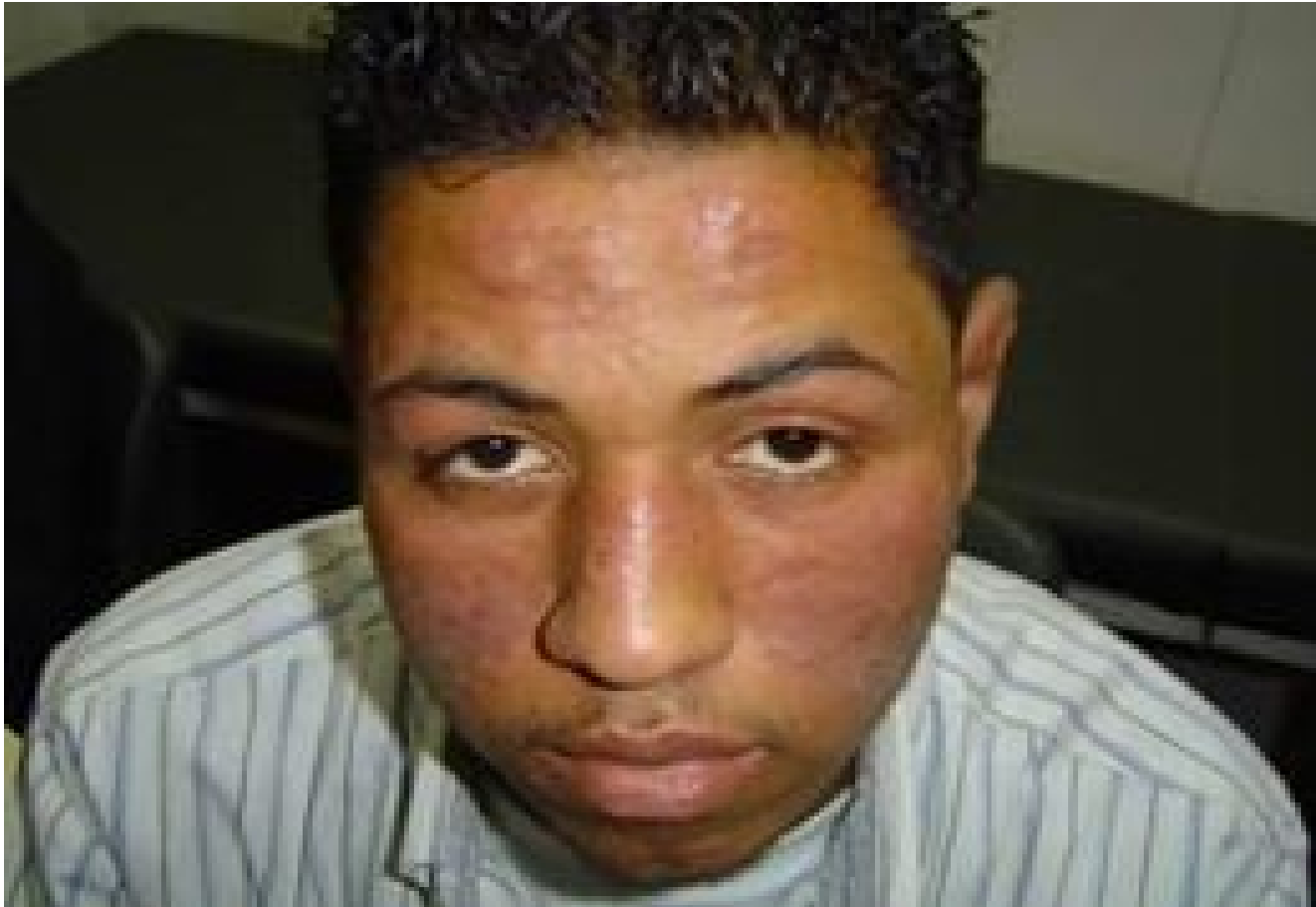

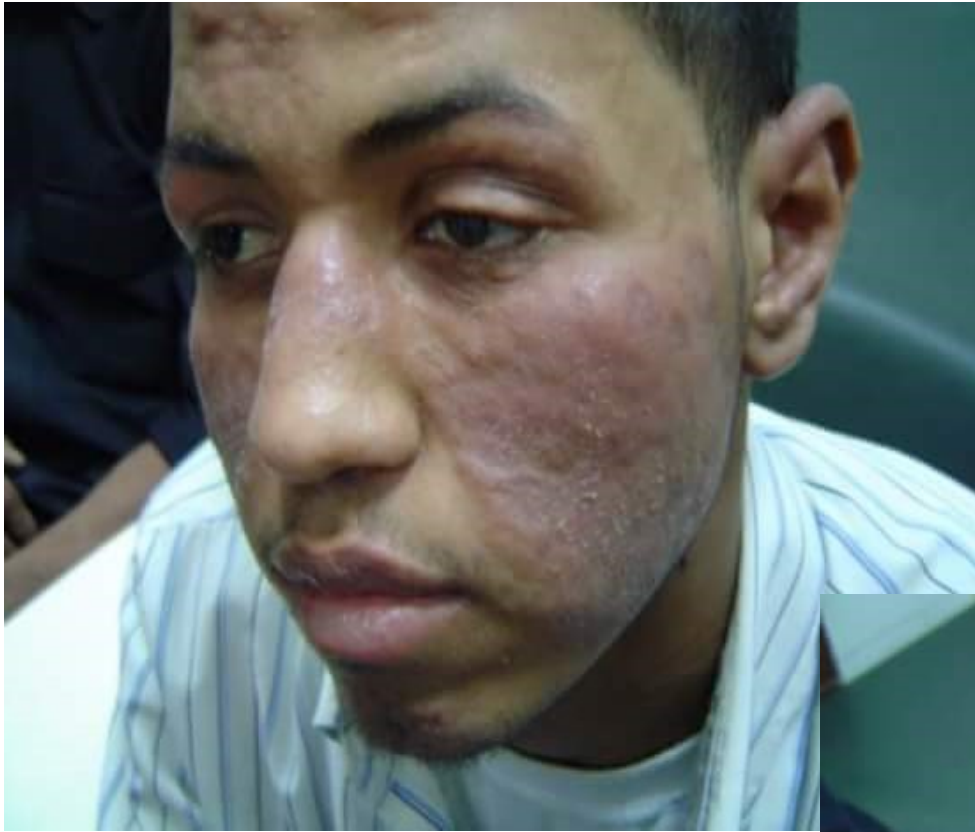

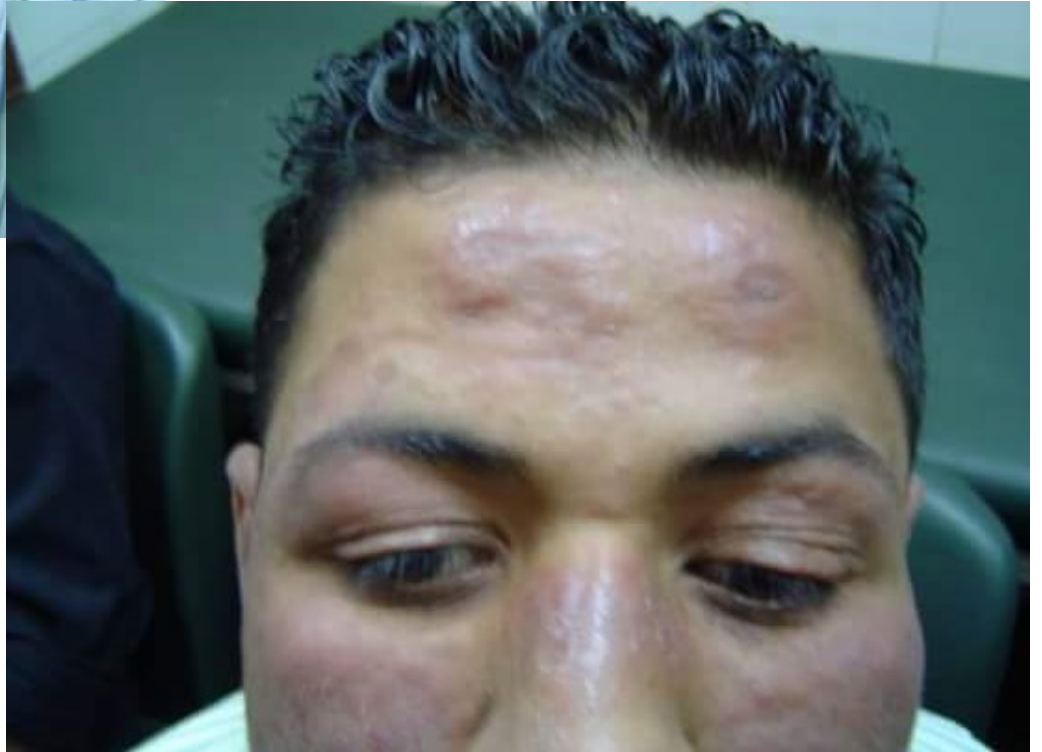

# Tinea corporis





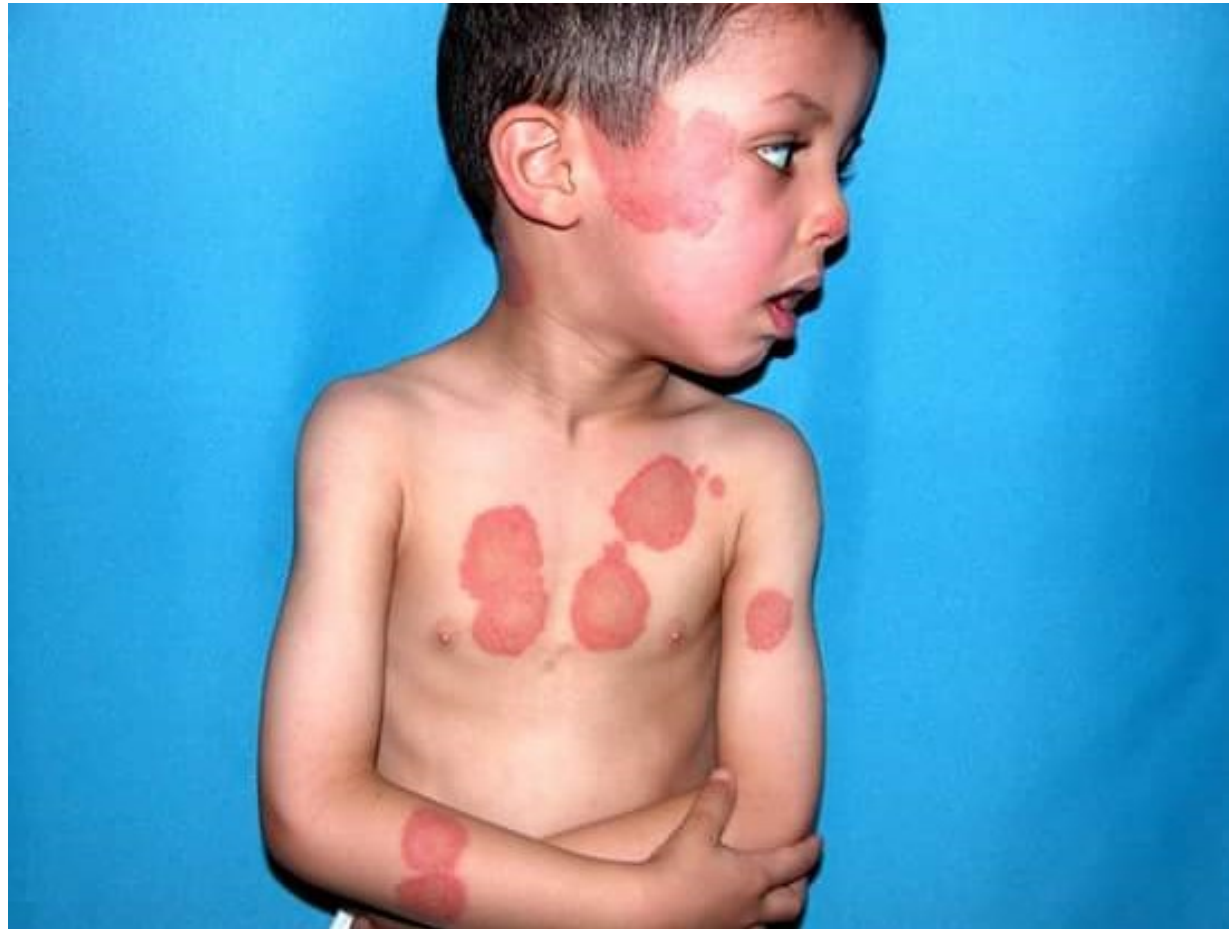

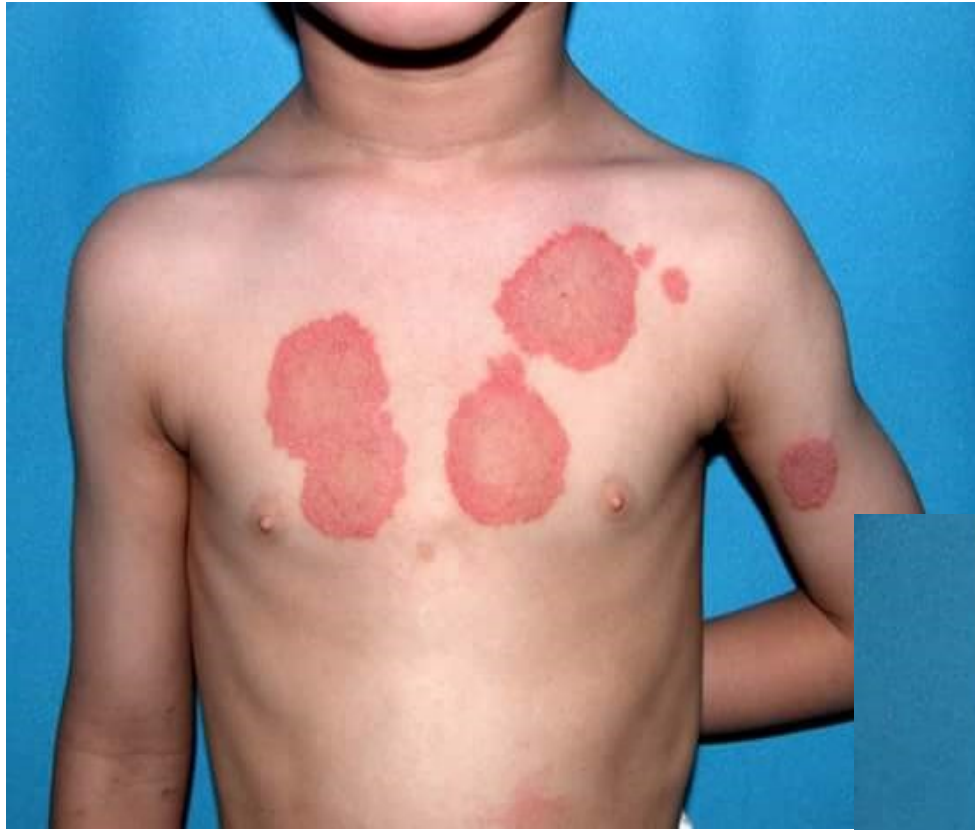

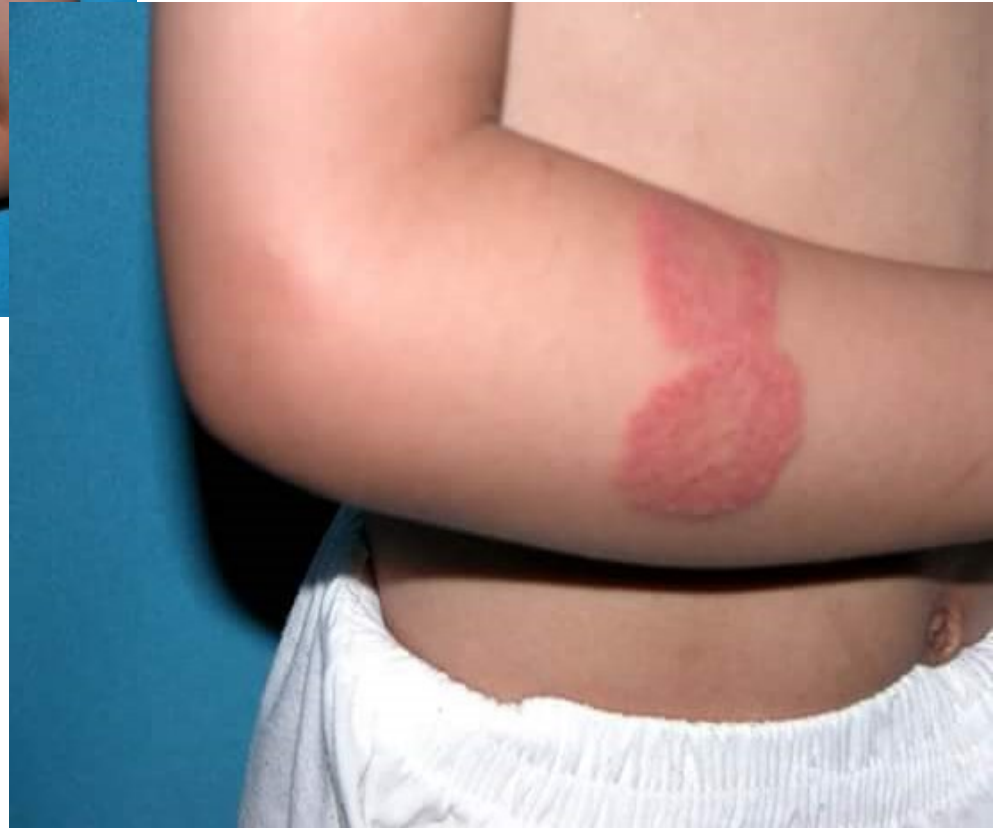

# chondrodermatitis







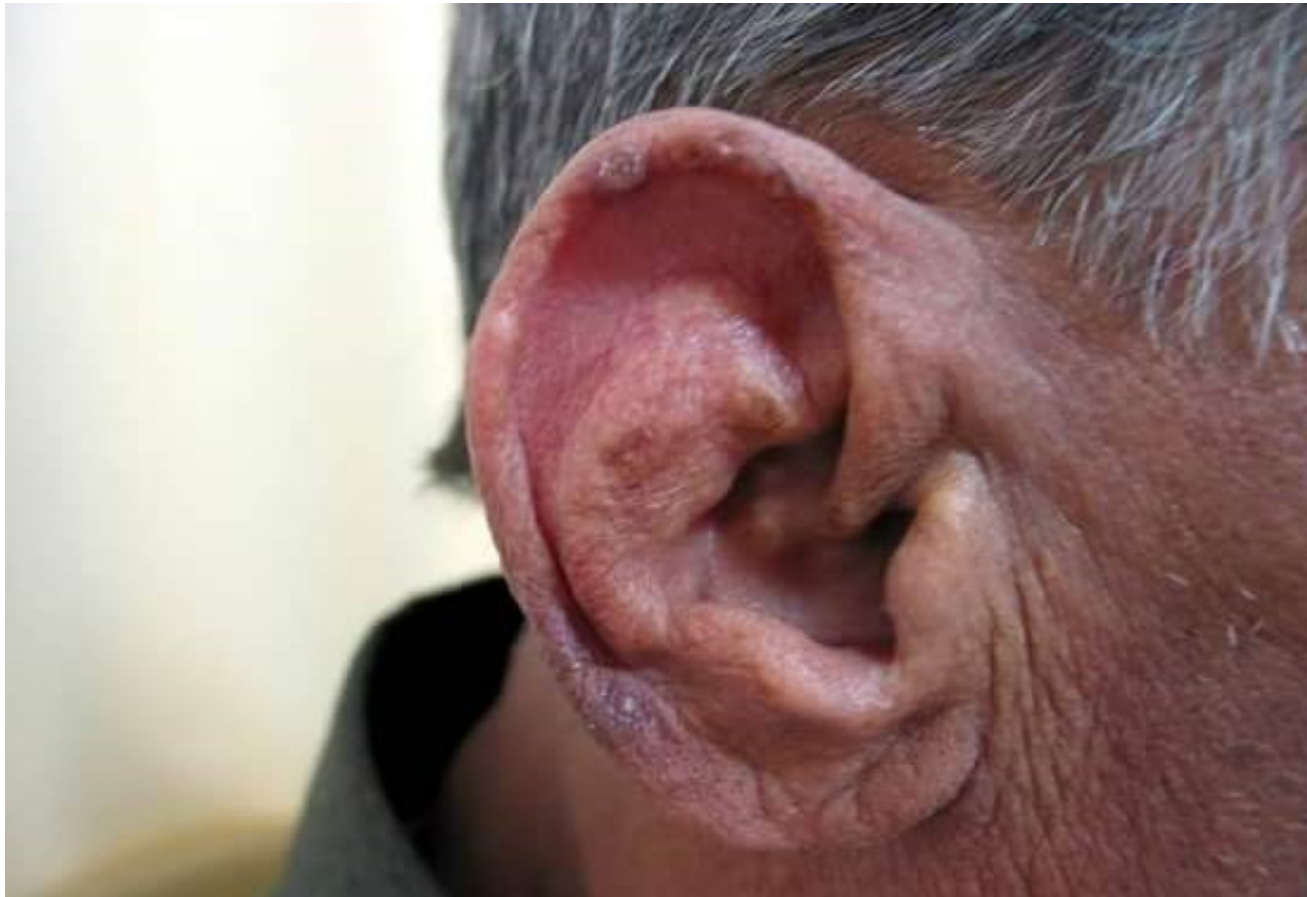

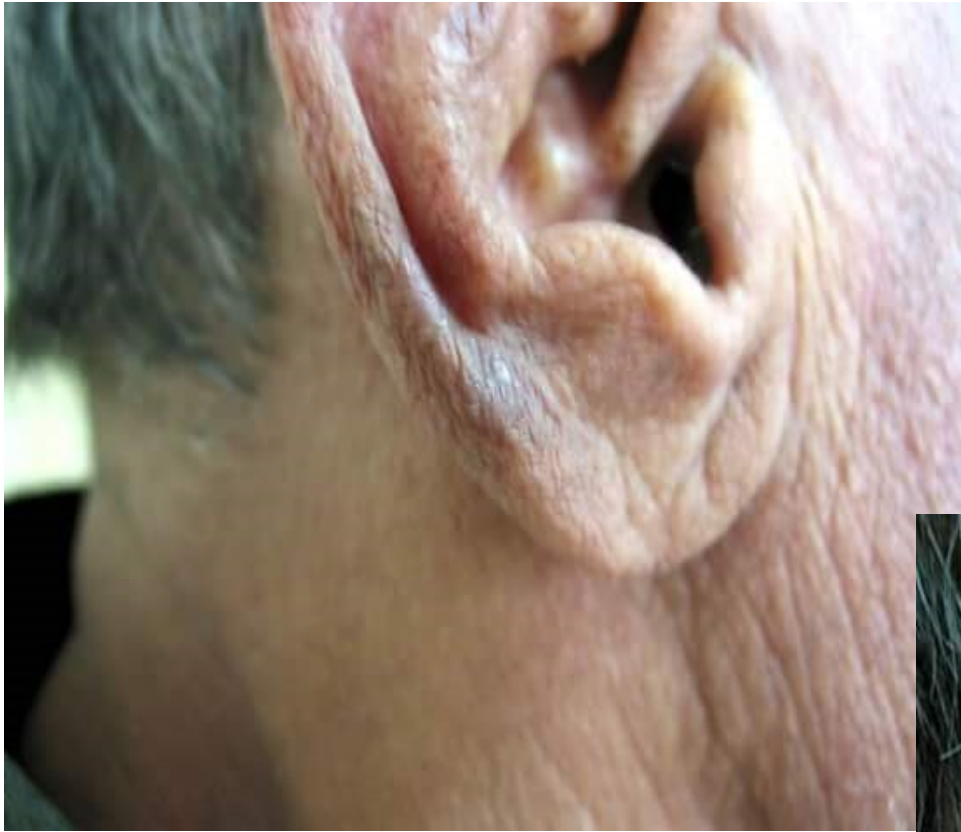

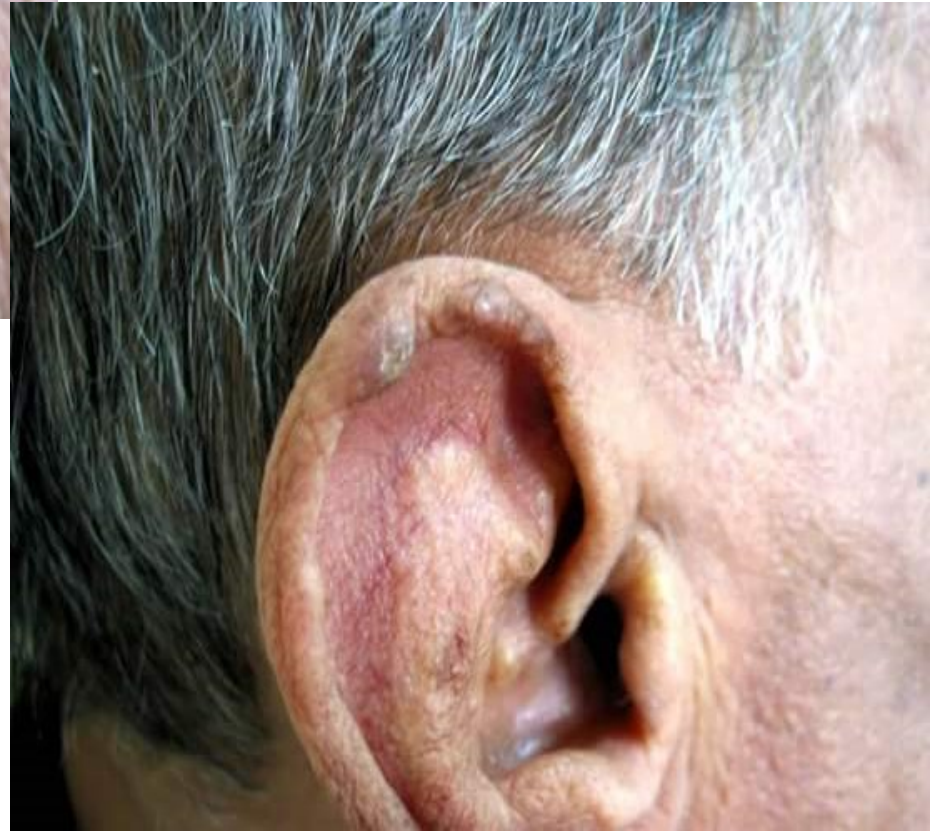

# Tuberculoid leprosy



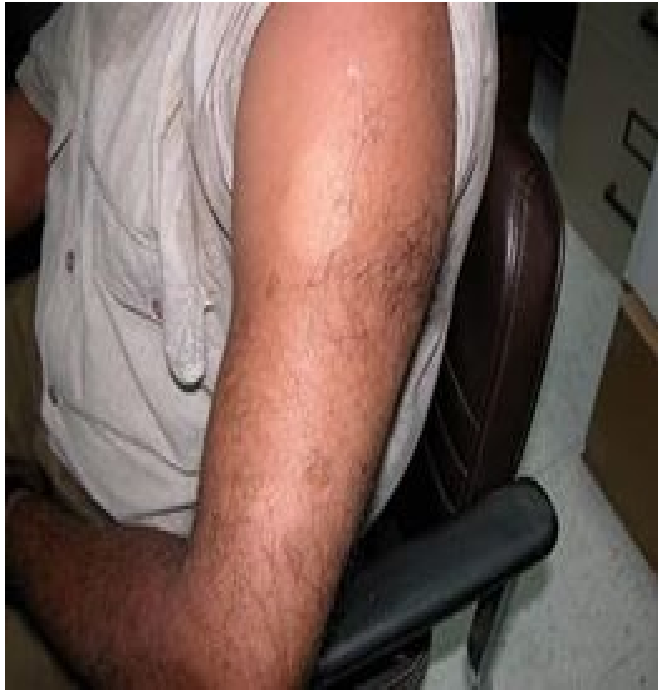

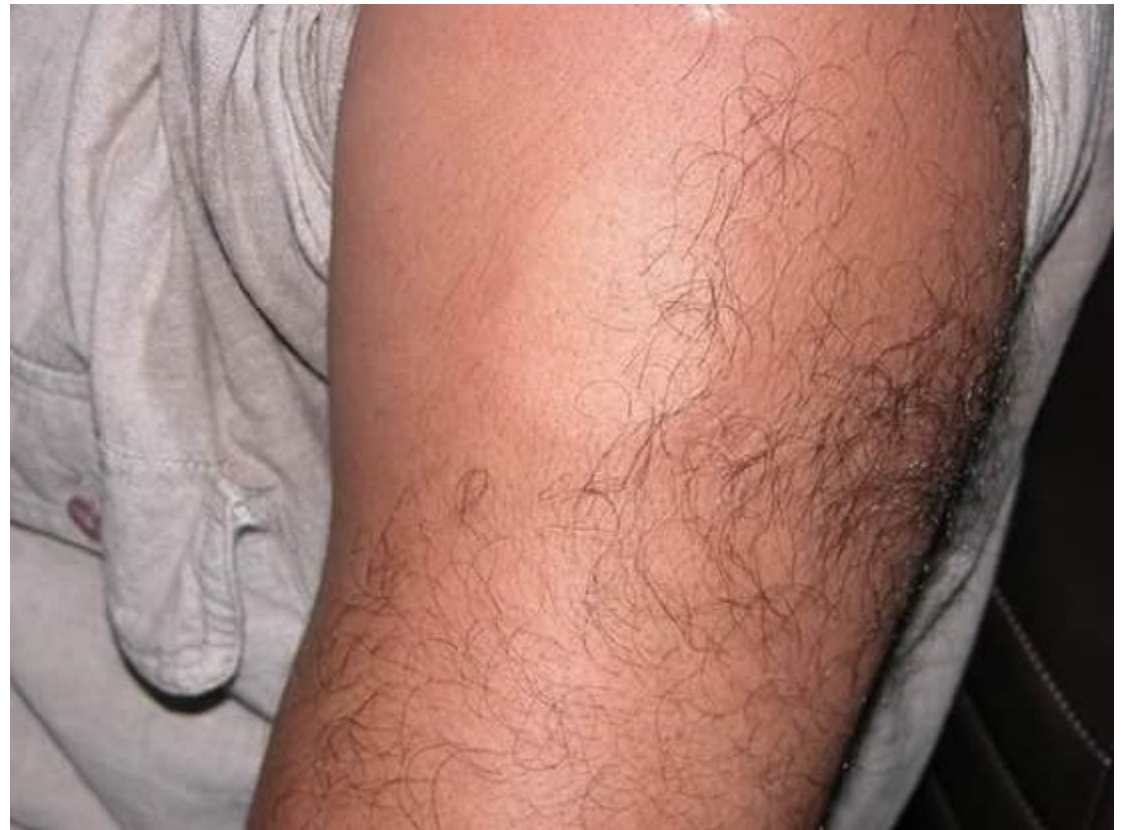

## Lepromatous leprosy









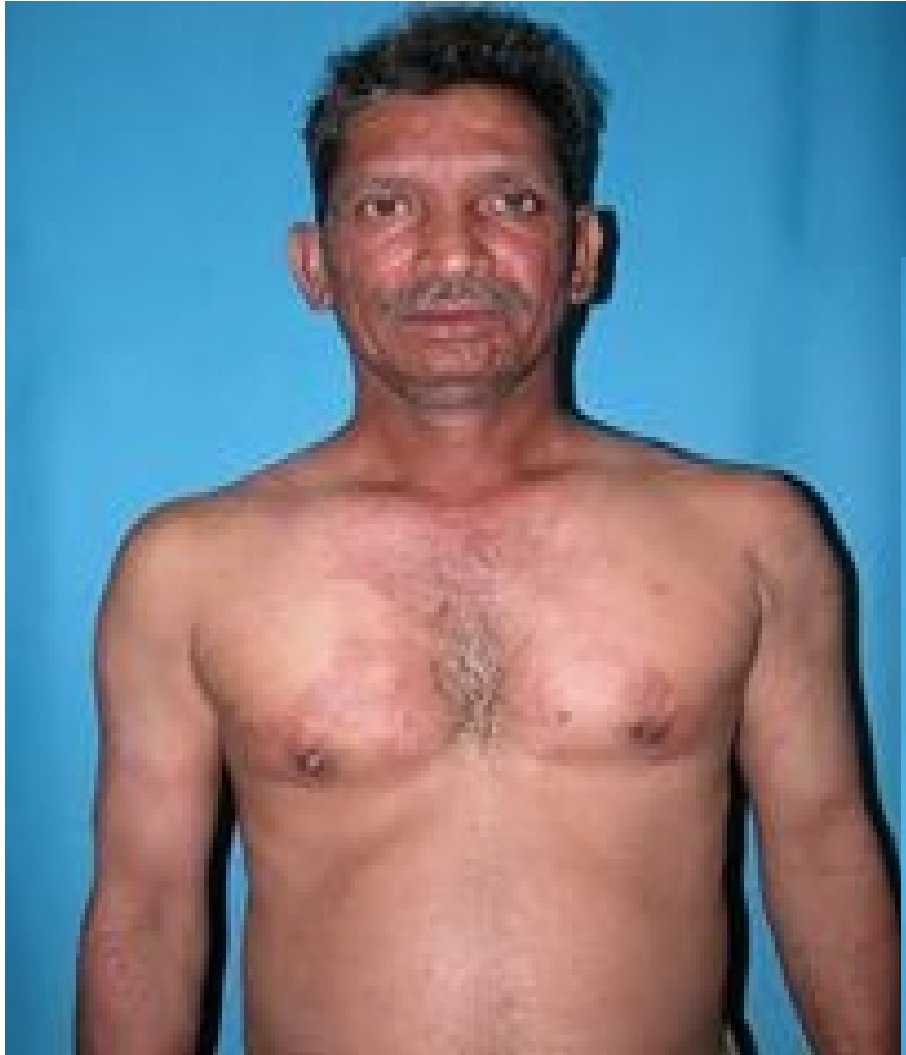

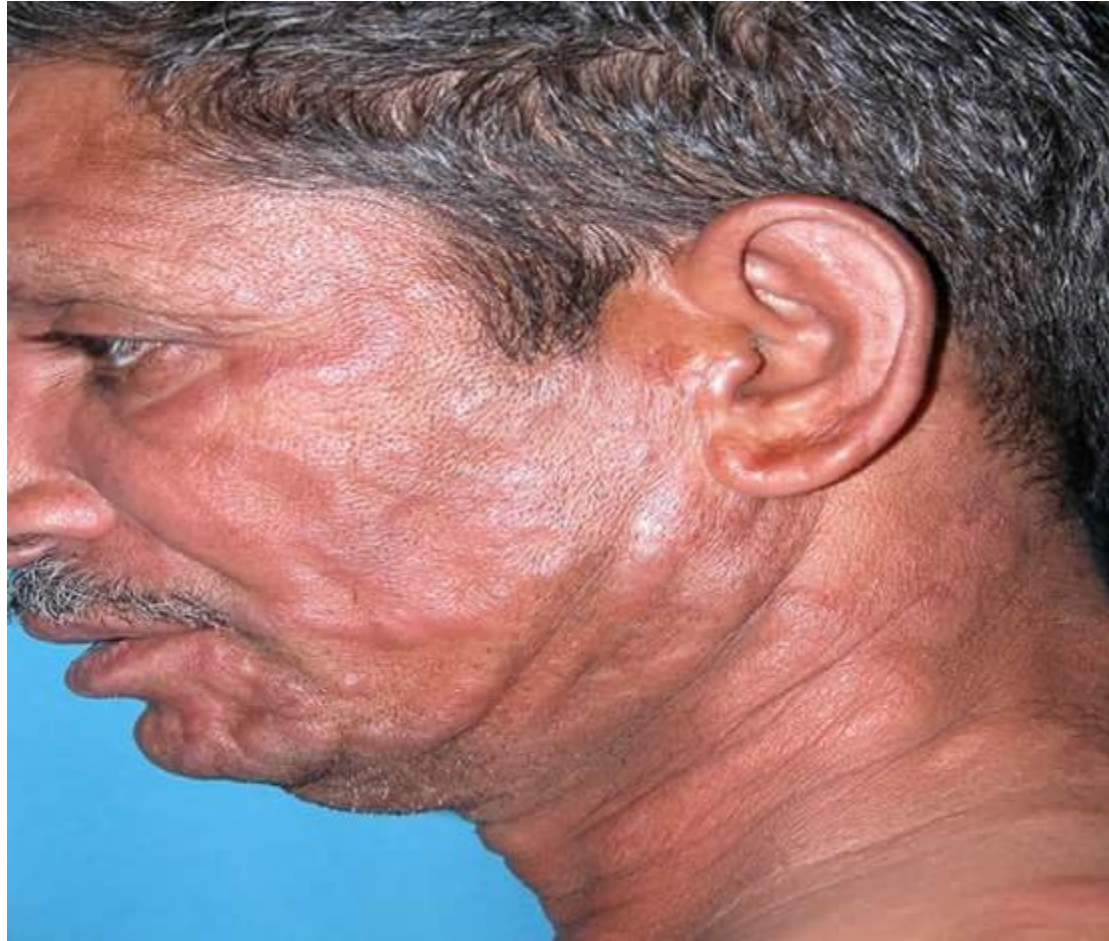

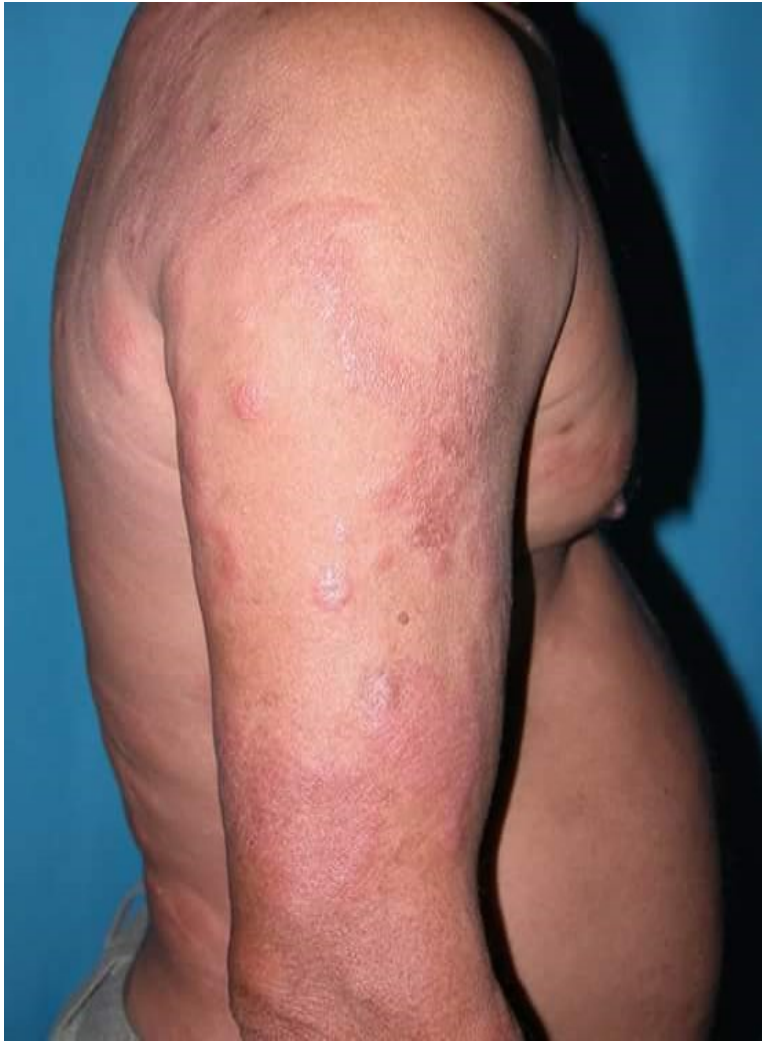

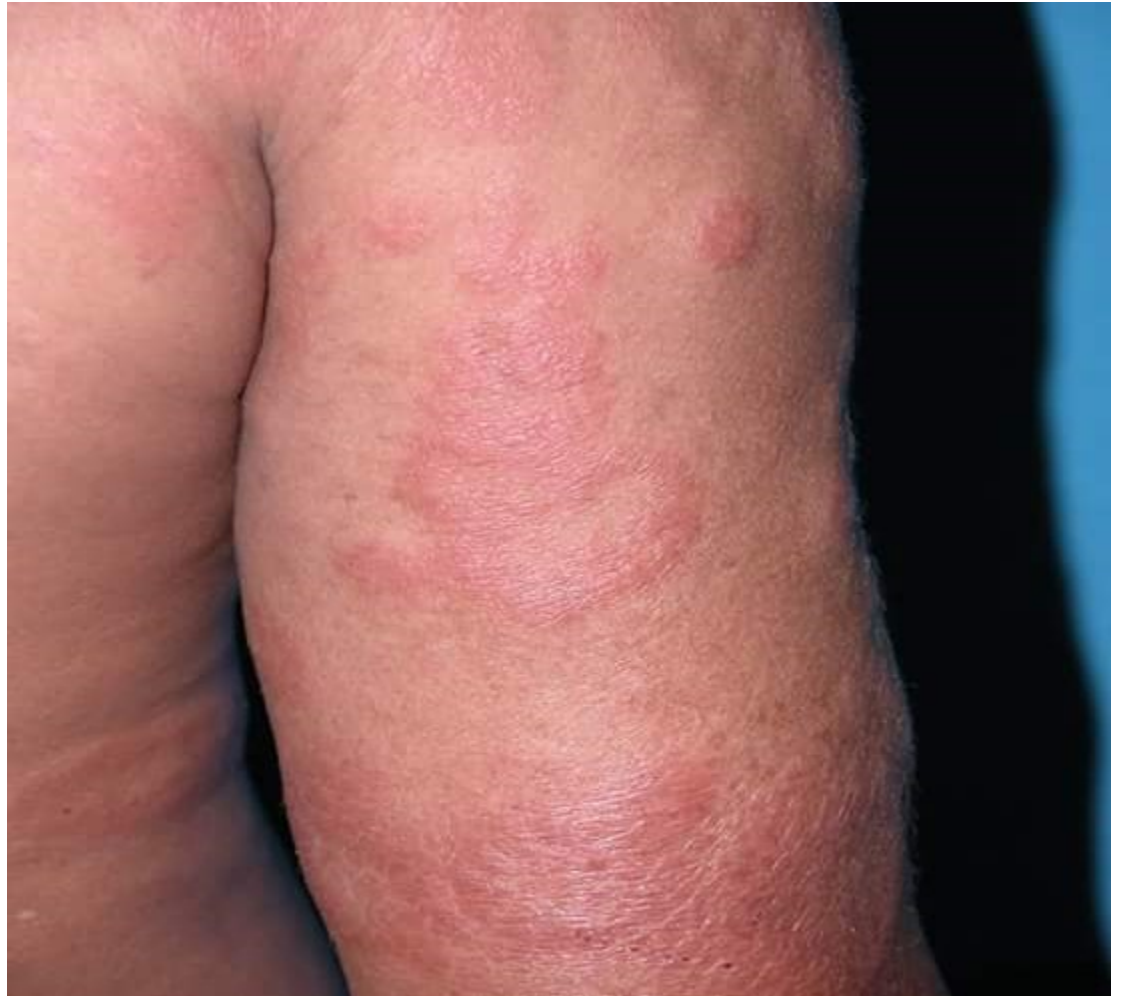

# Leprosy









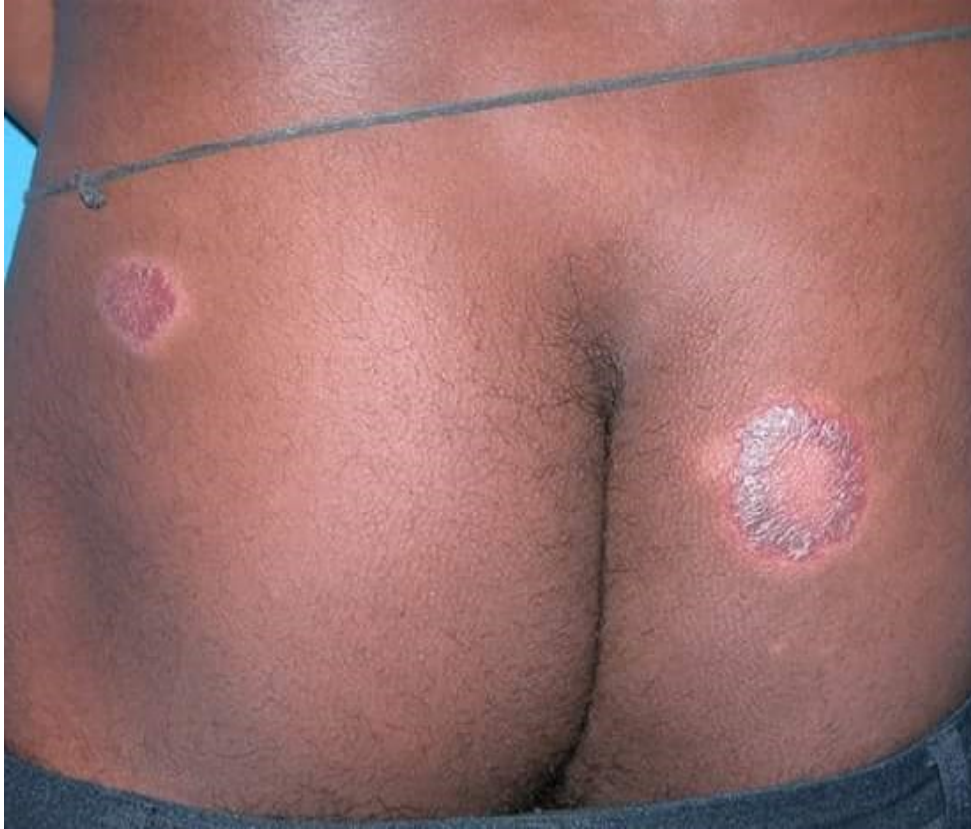

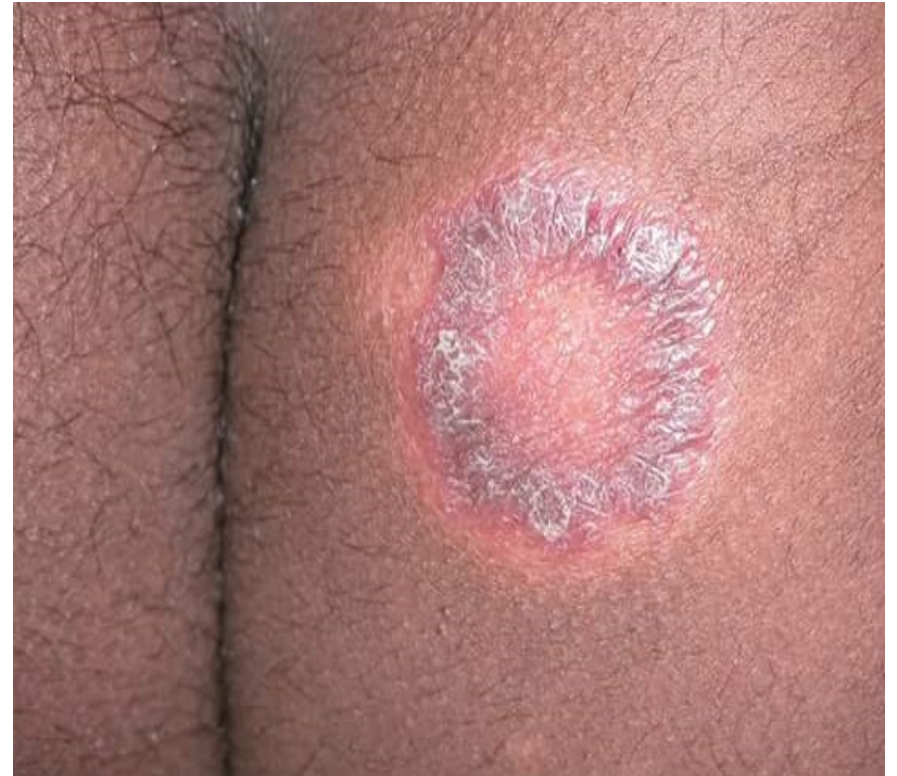

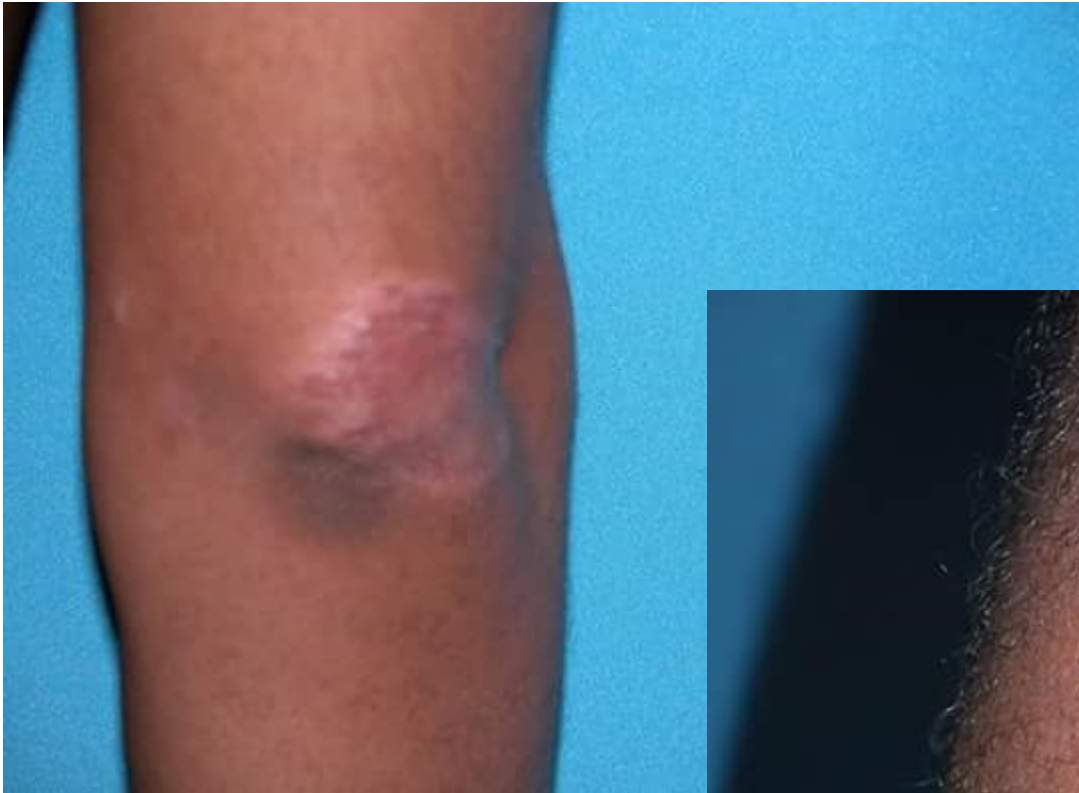

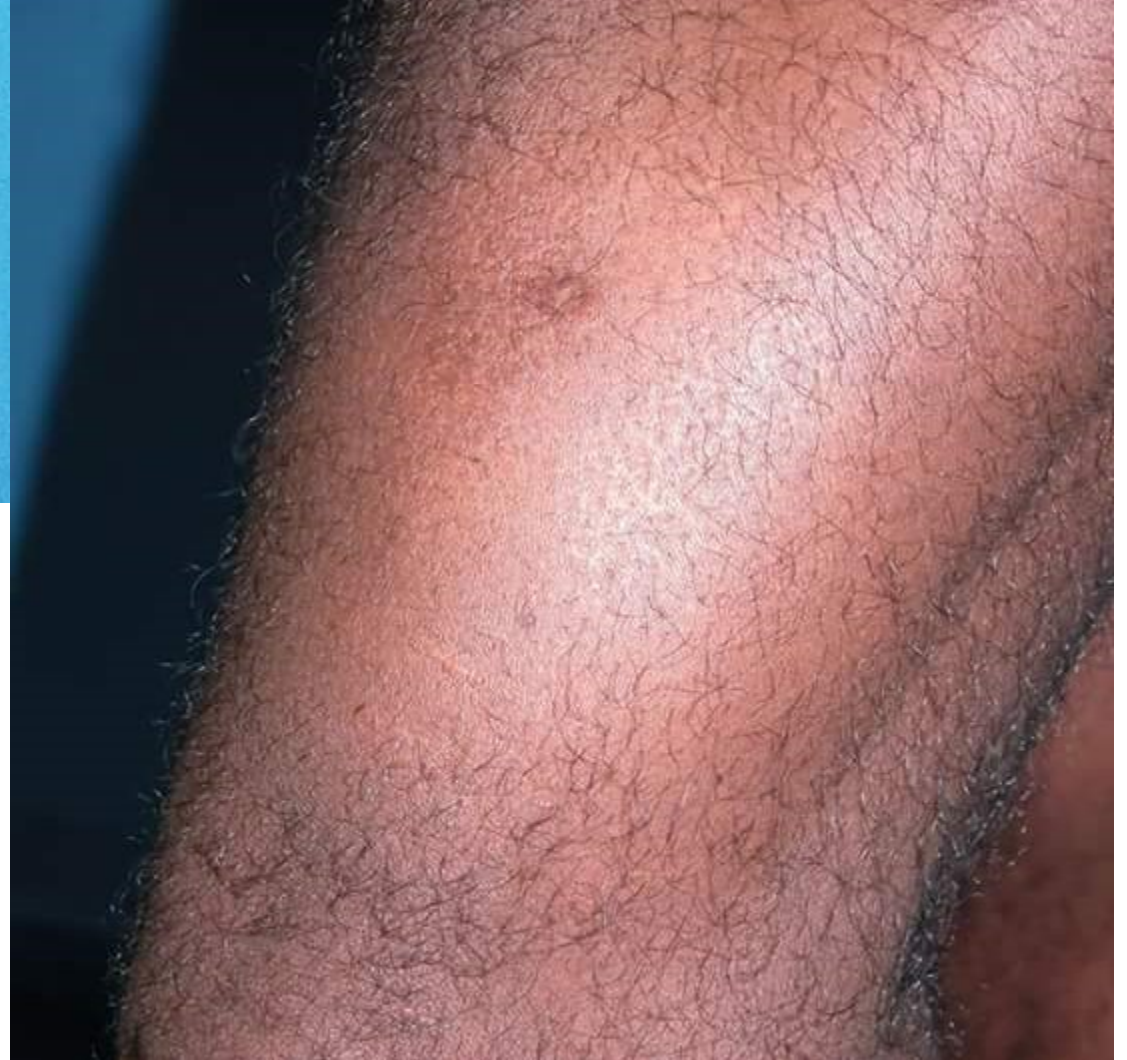

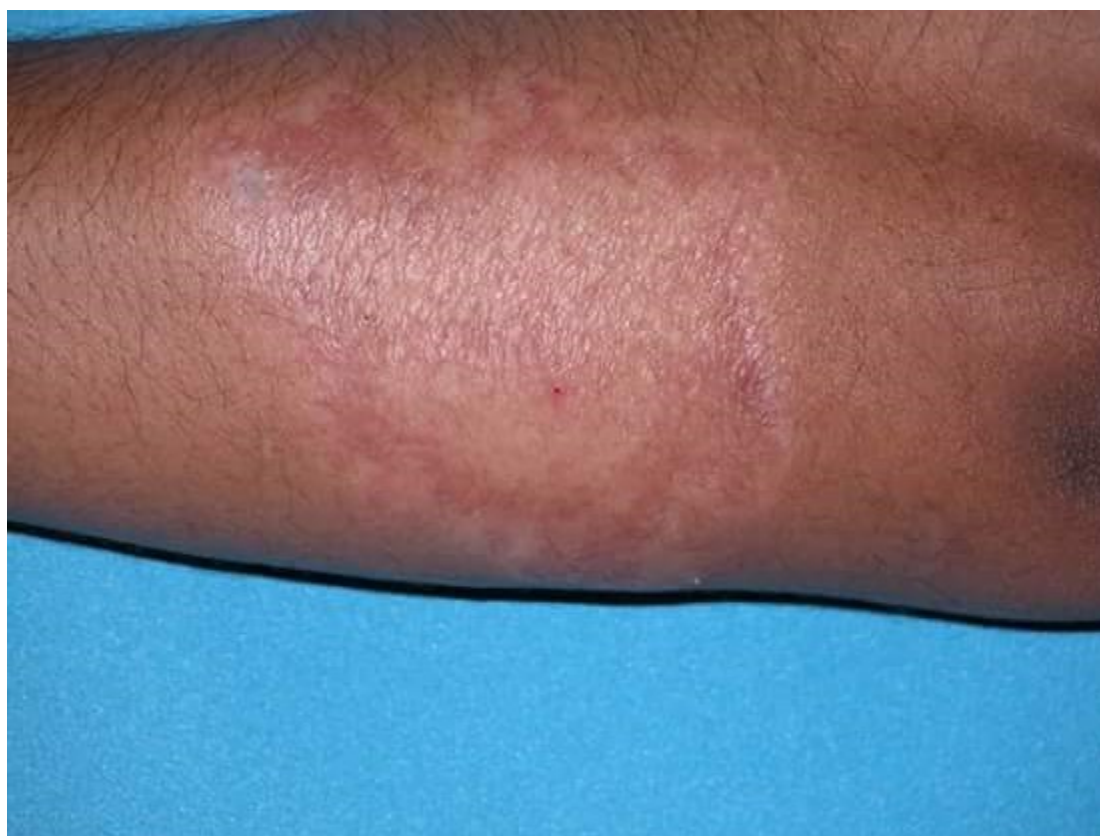

# Lichen planus





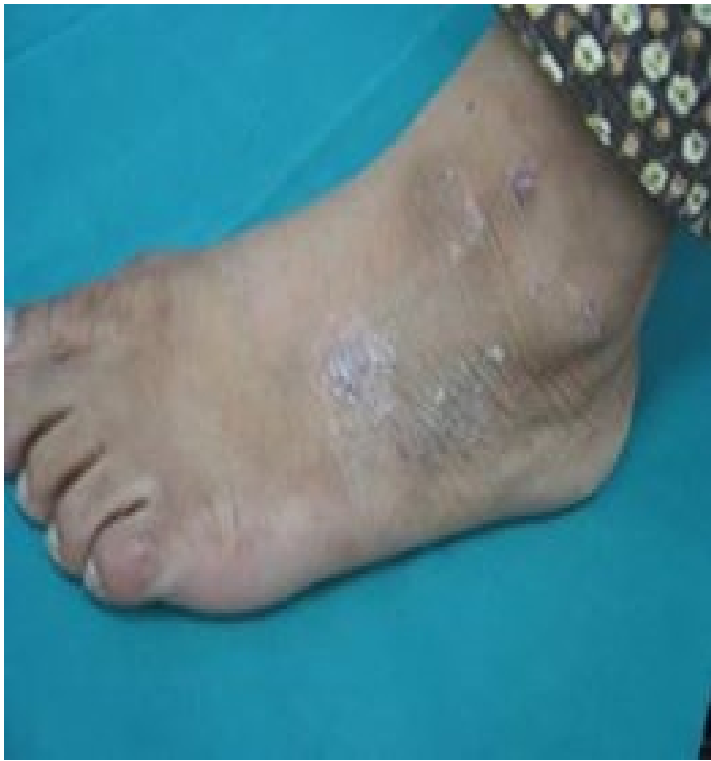

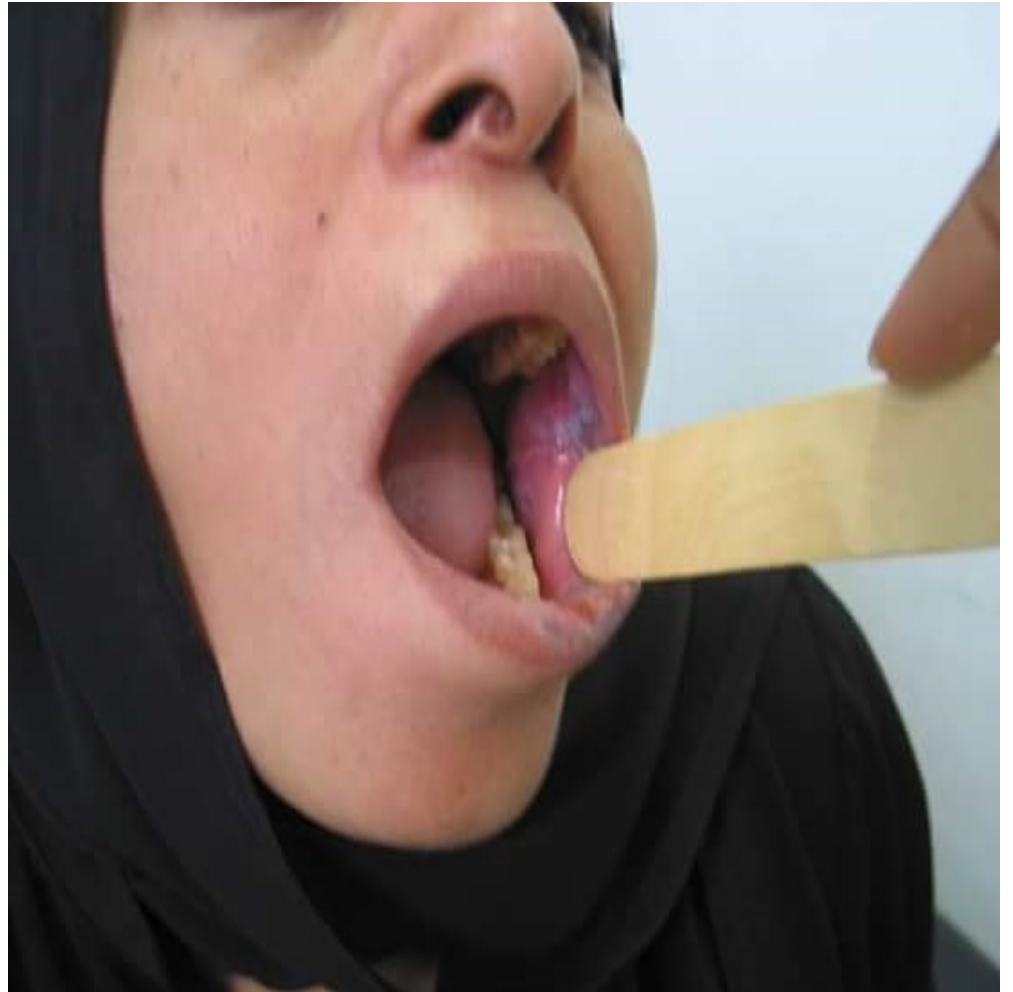

# Lichen planus





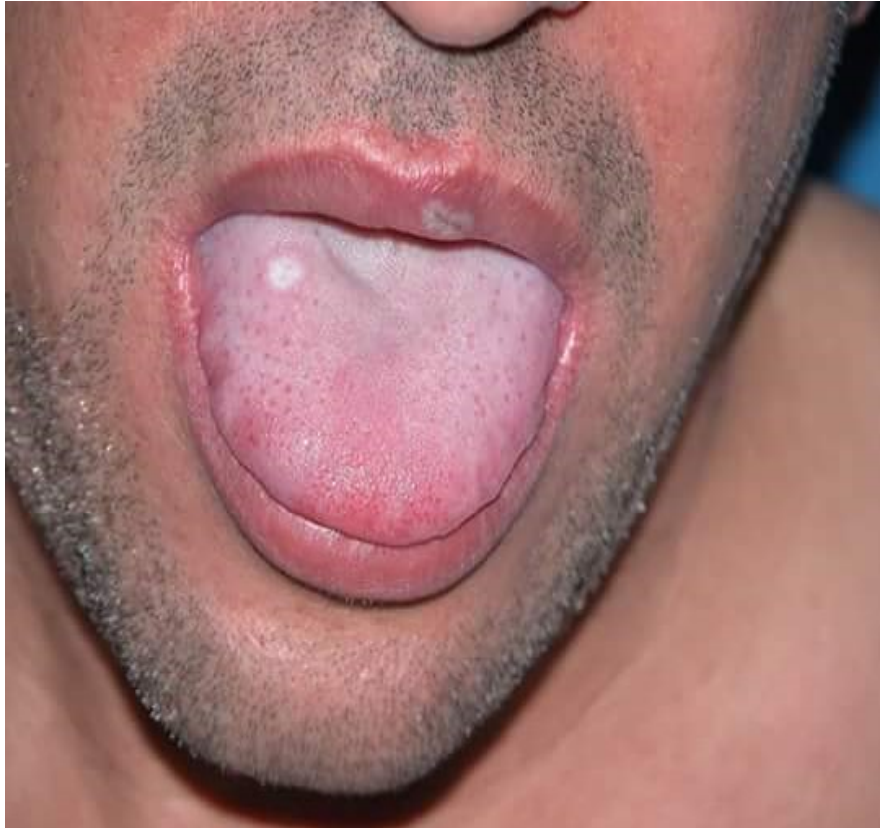

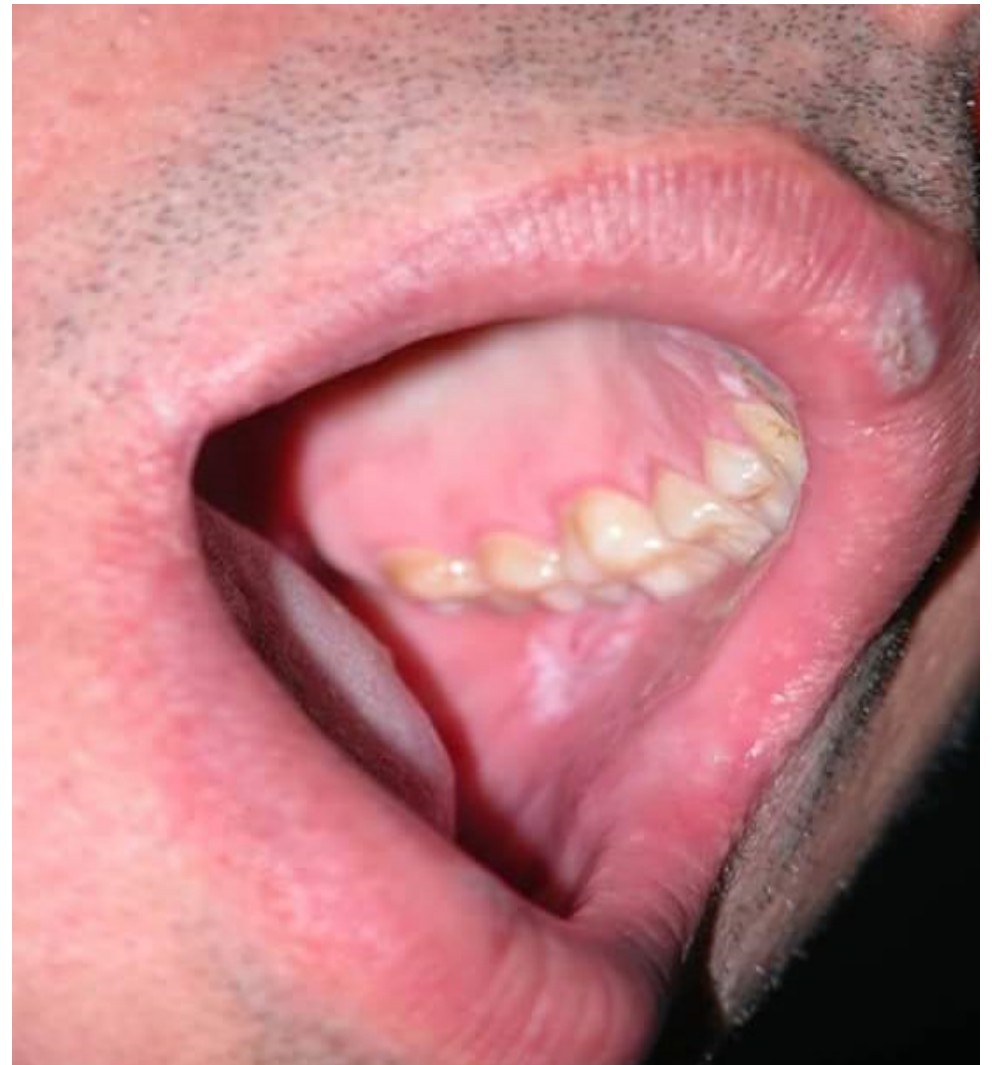

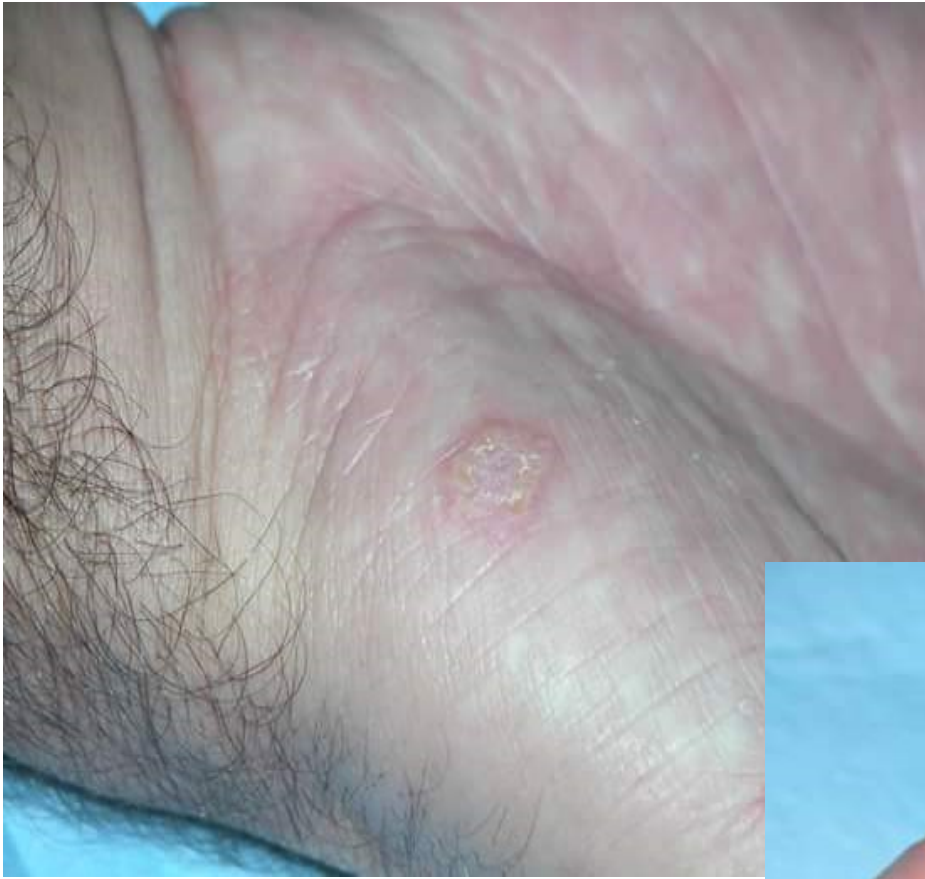

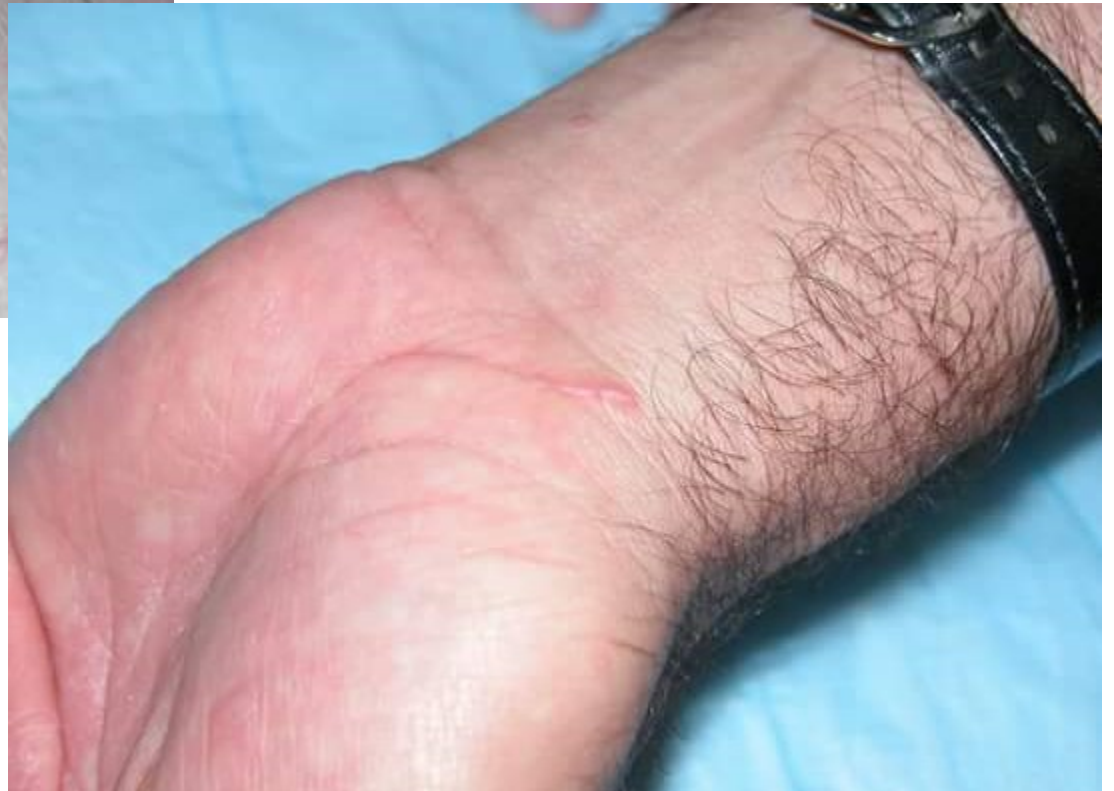

# Annular lichen





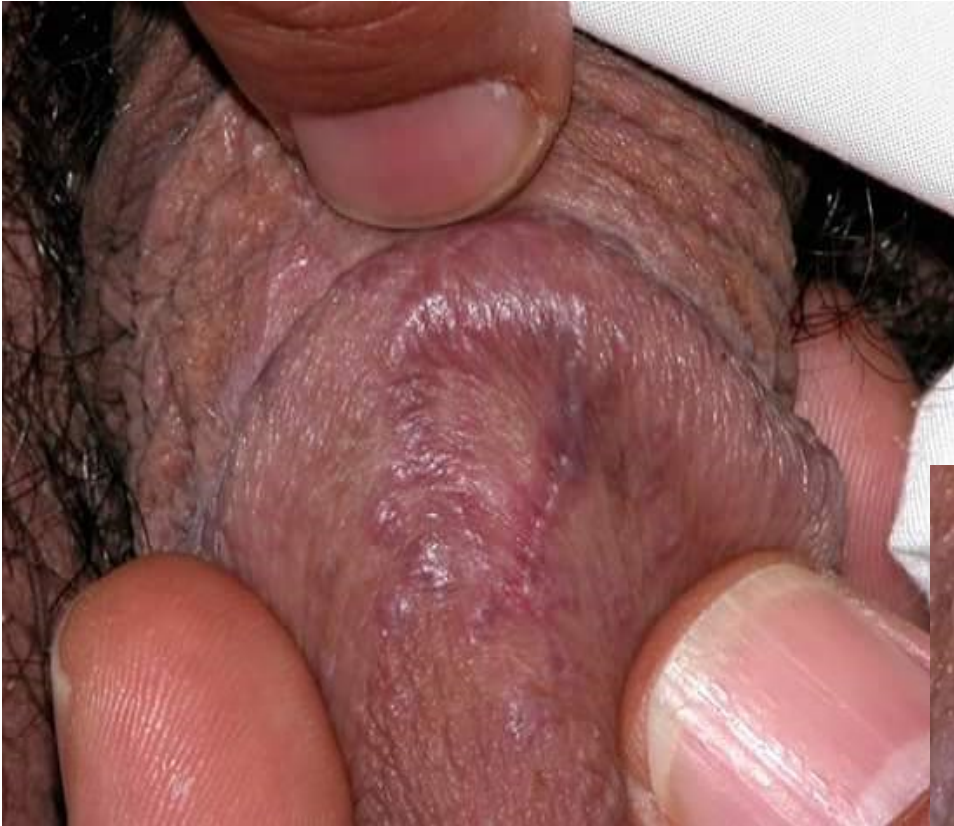

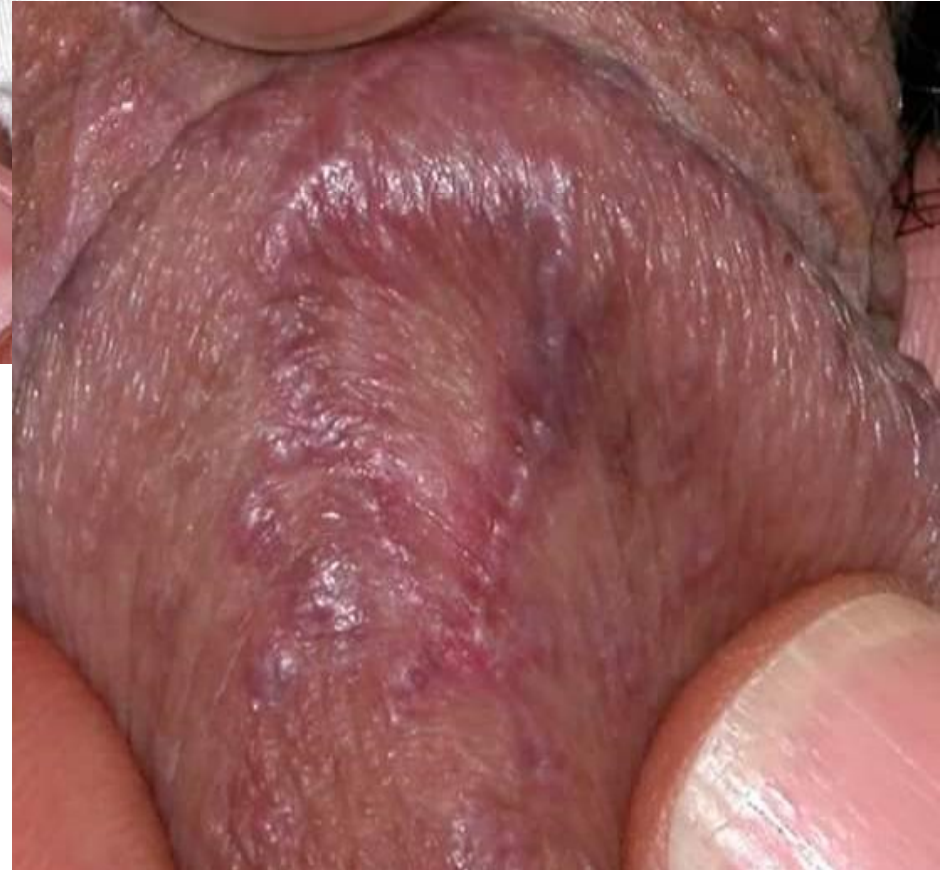

# Psoriasis





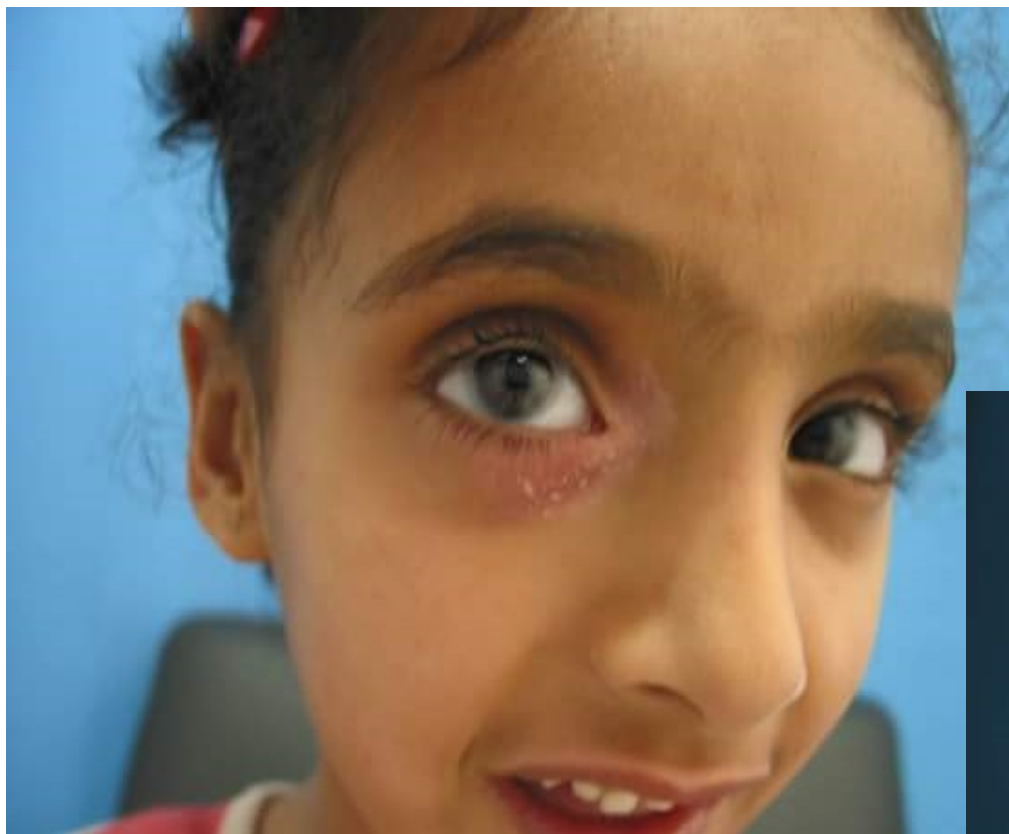

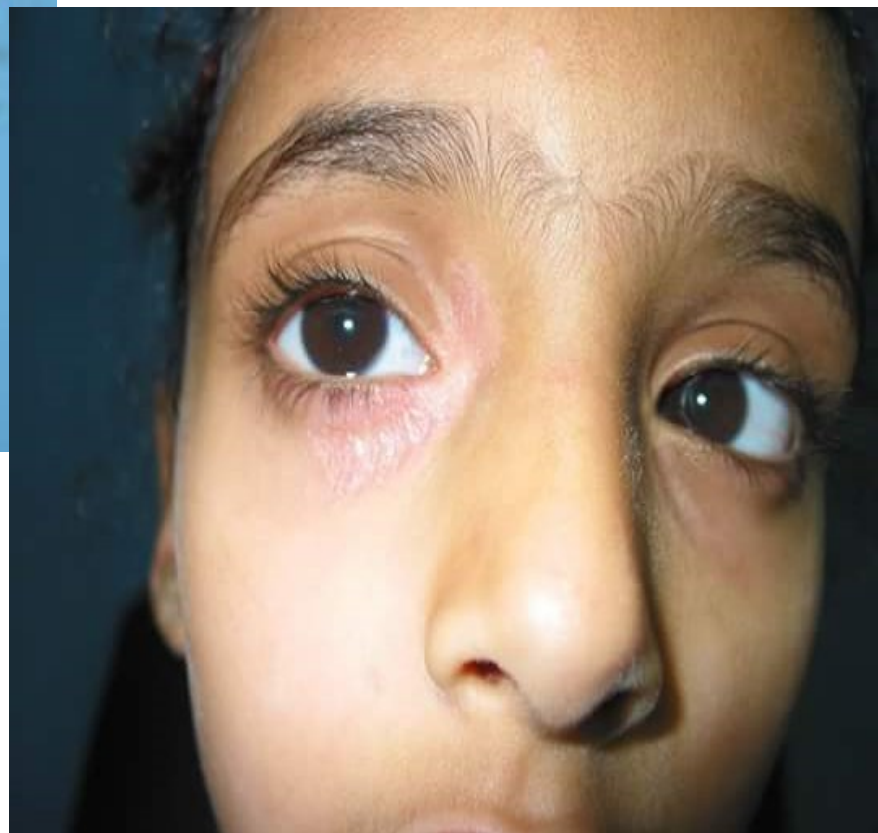

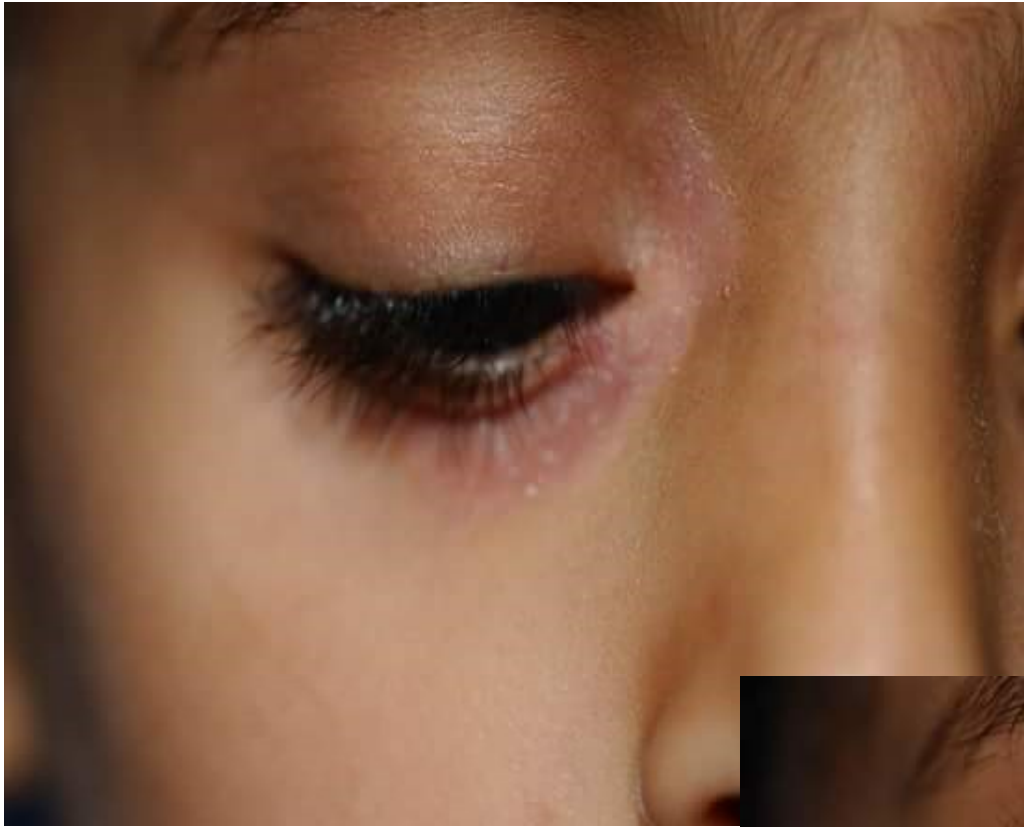

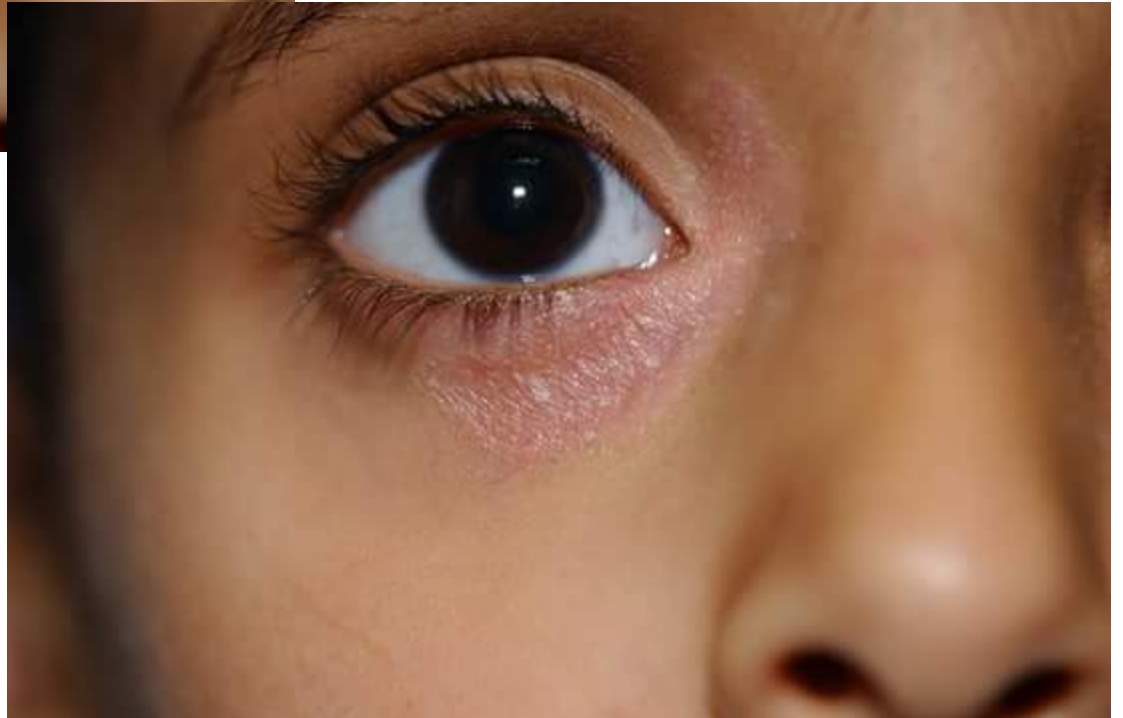

psoriasis







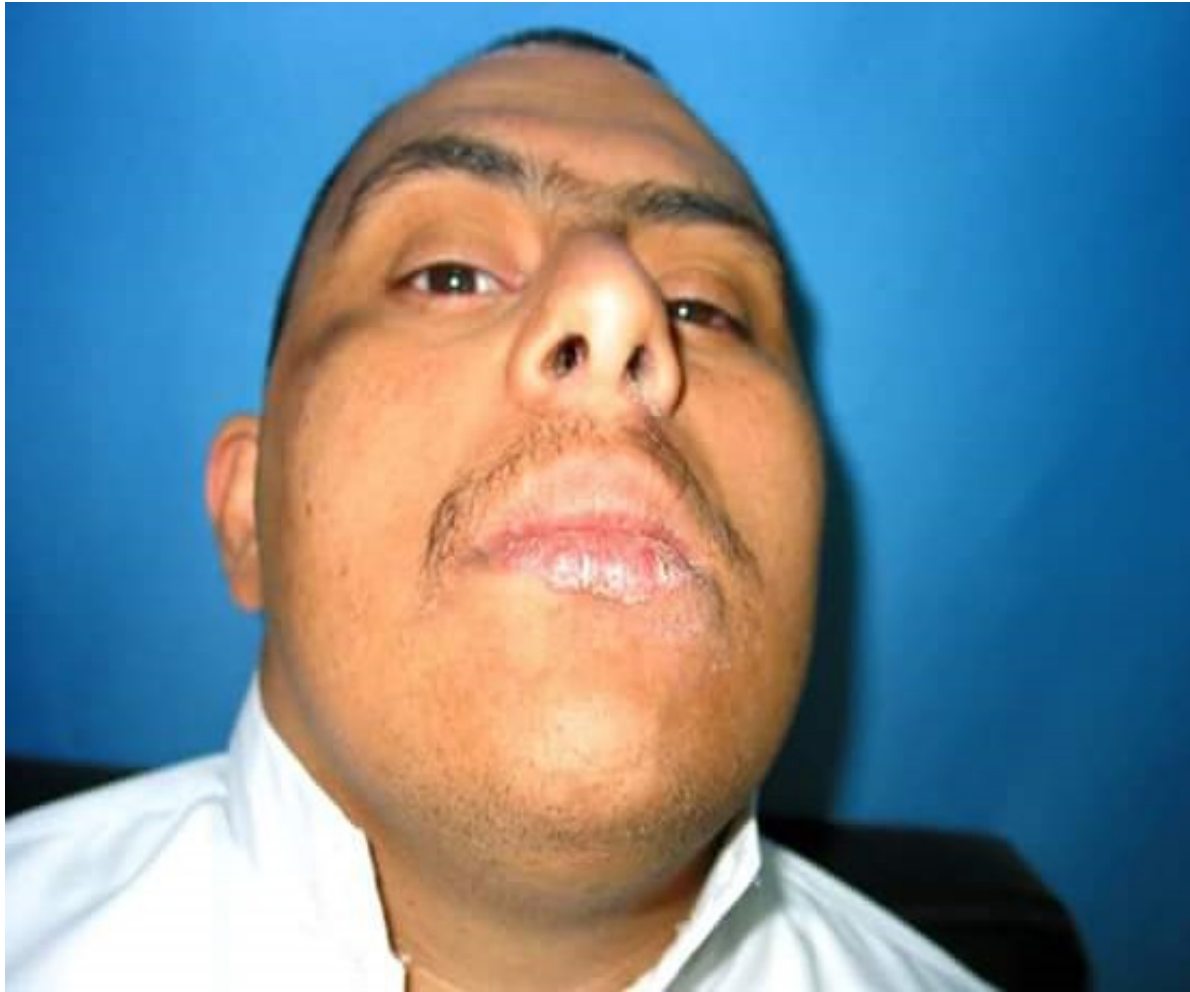

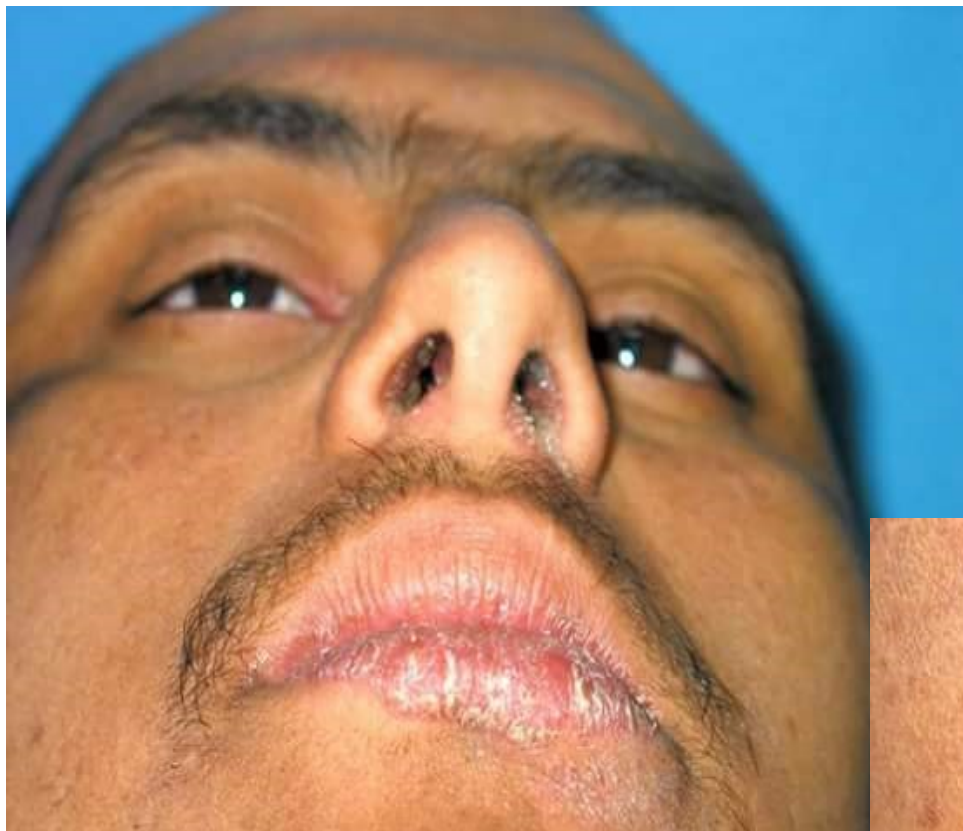

Geographic  
tongue



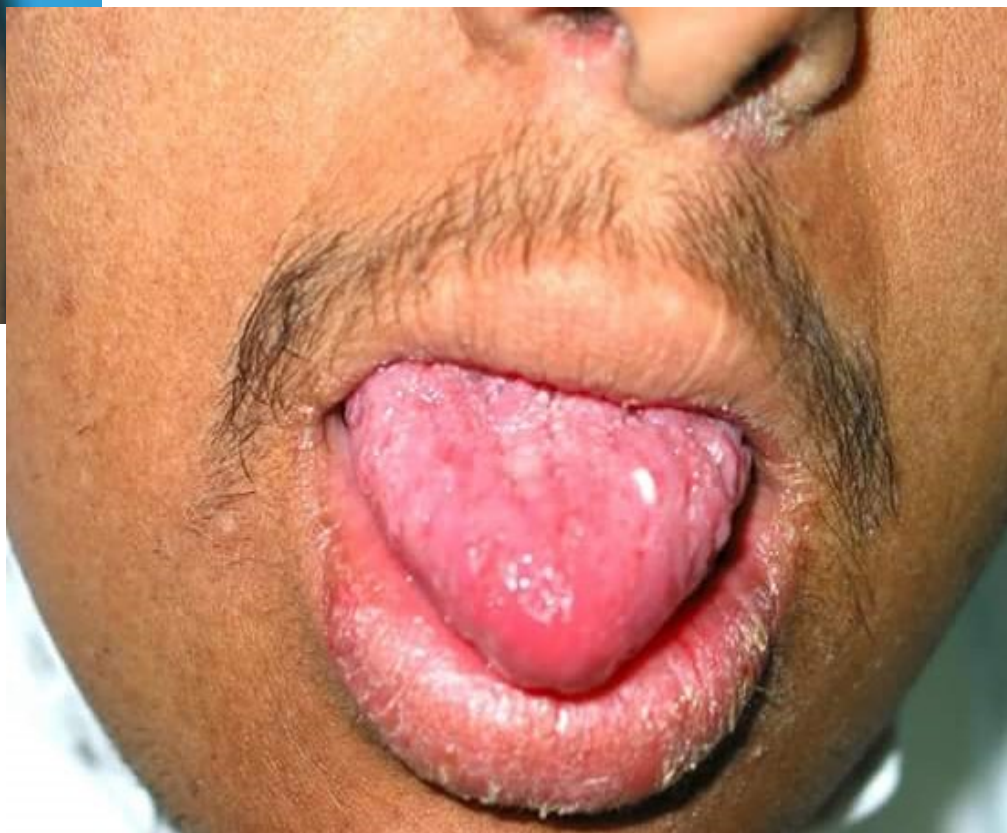

# Lichen planus







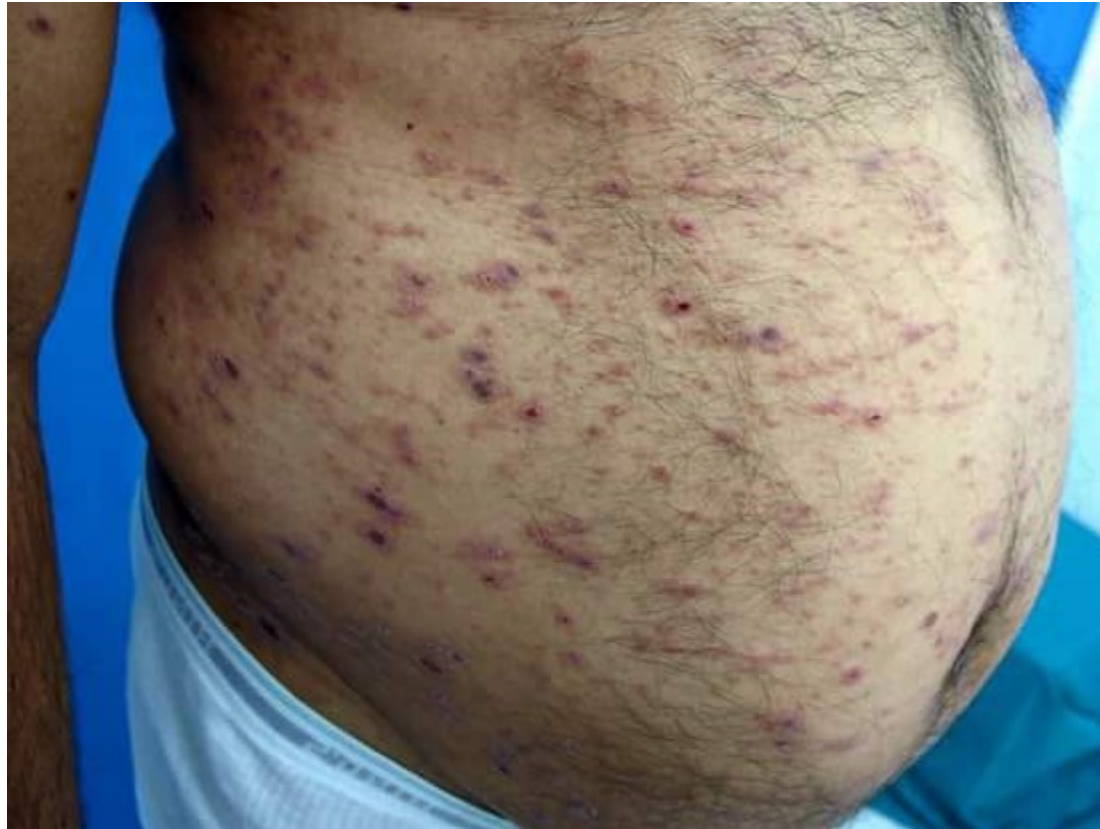

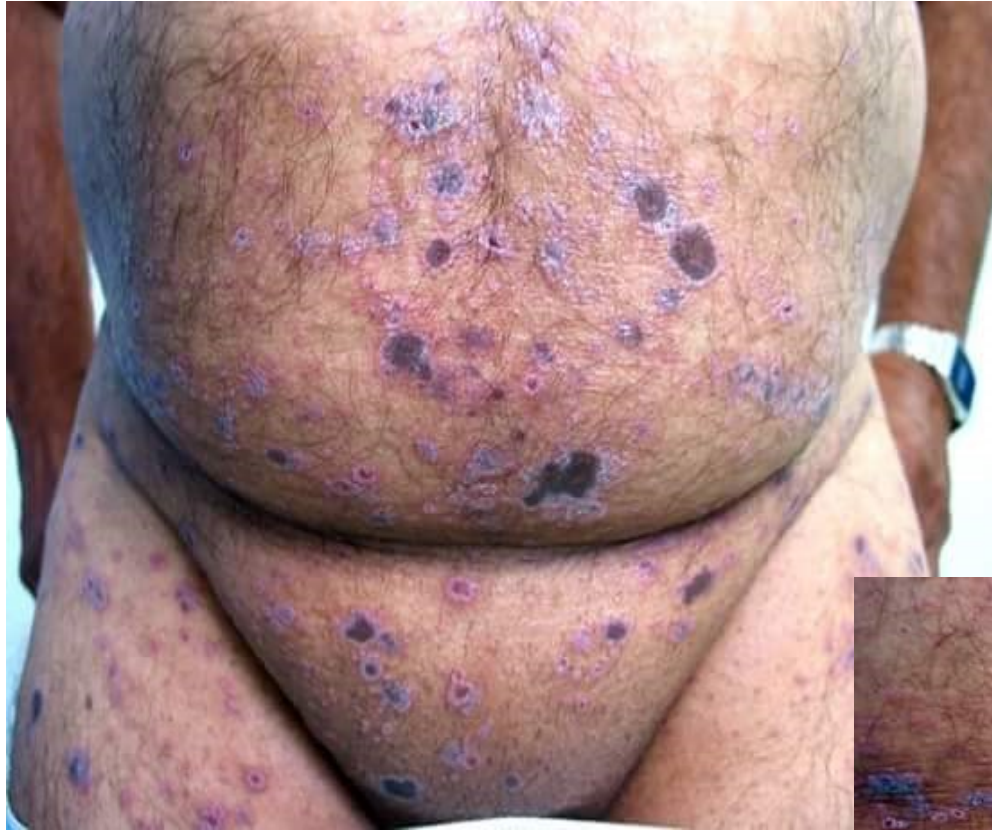

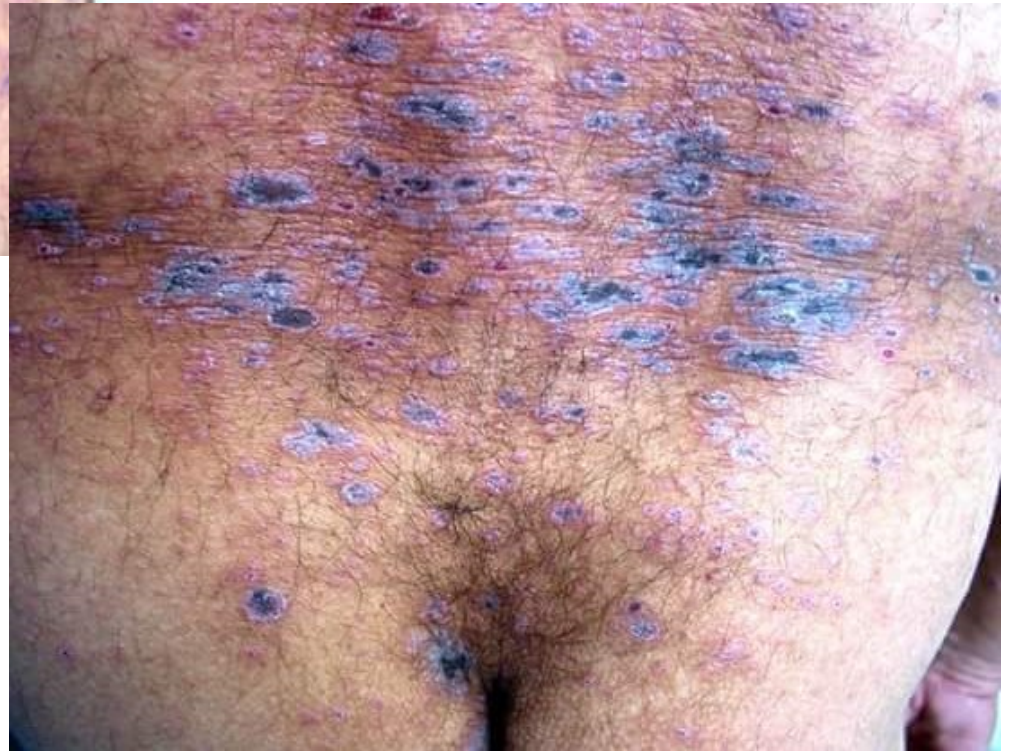

ILVEN



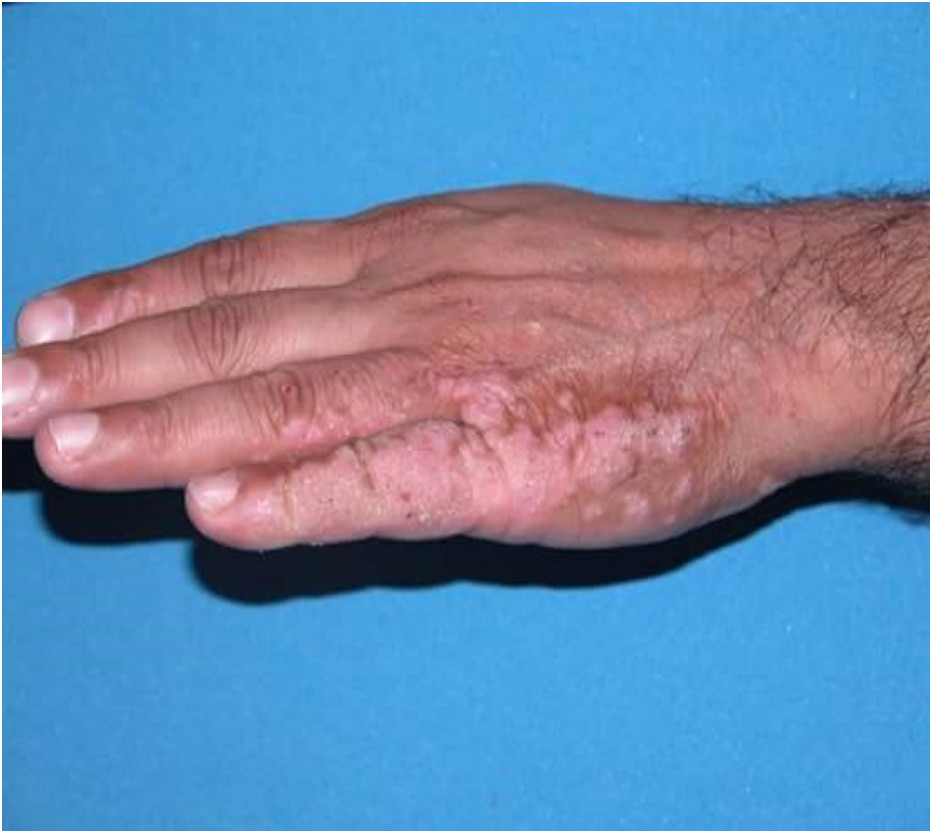

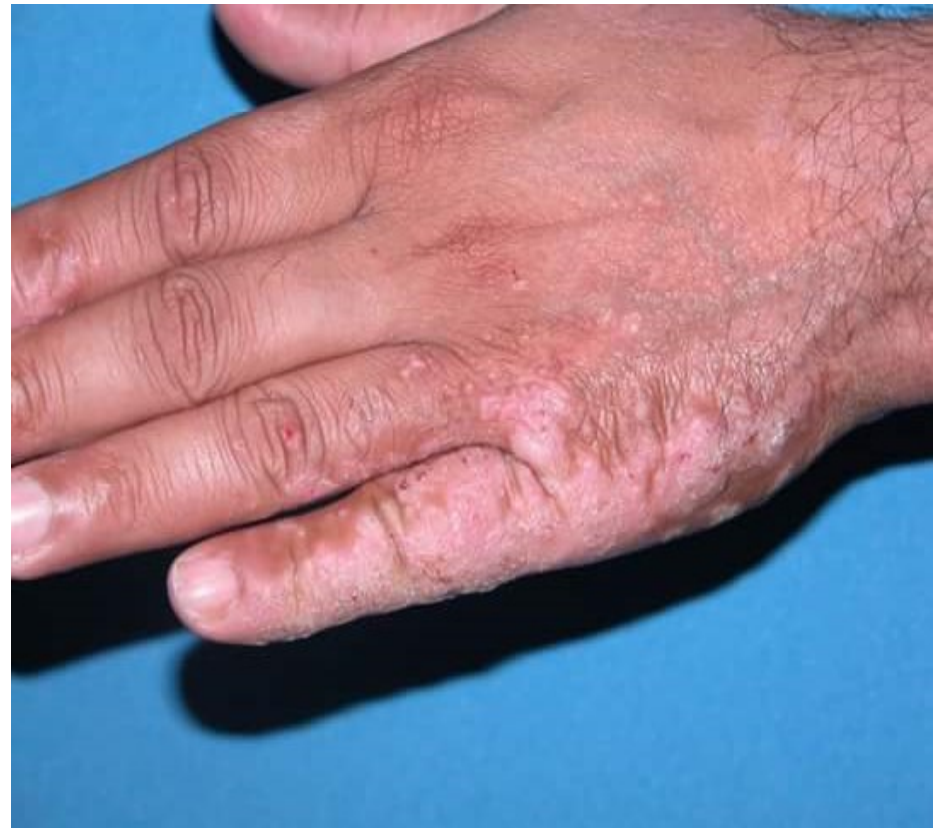

# Lichen planus





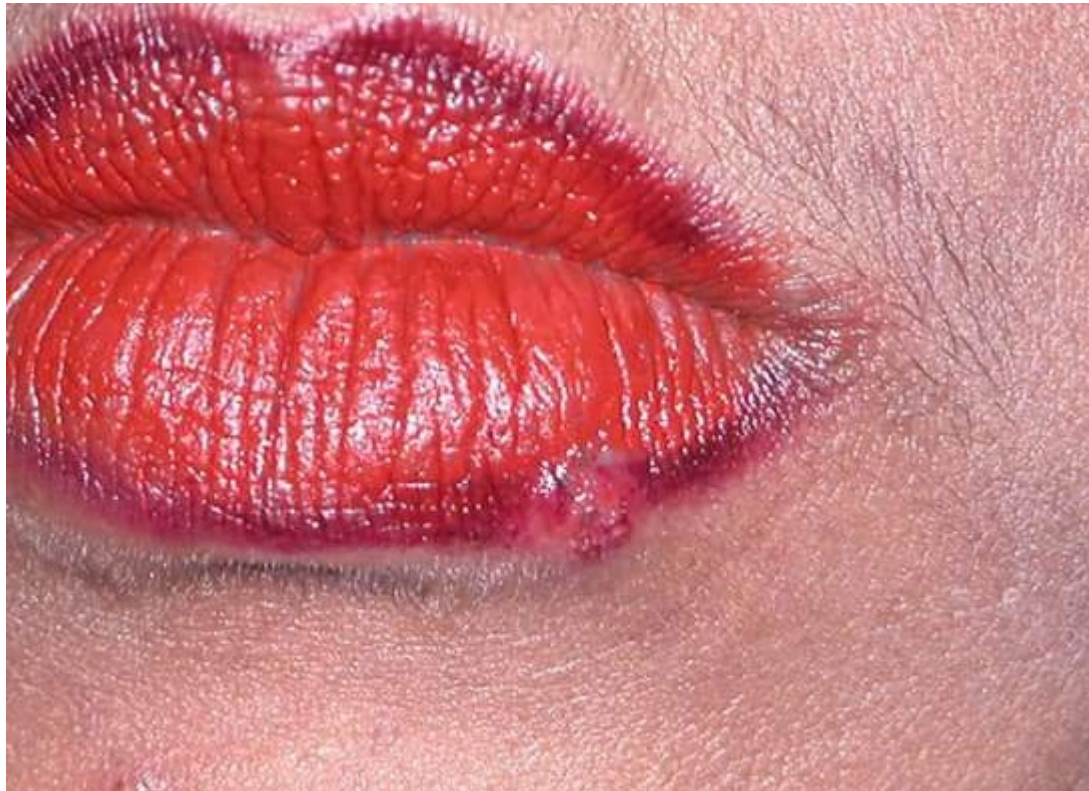

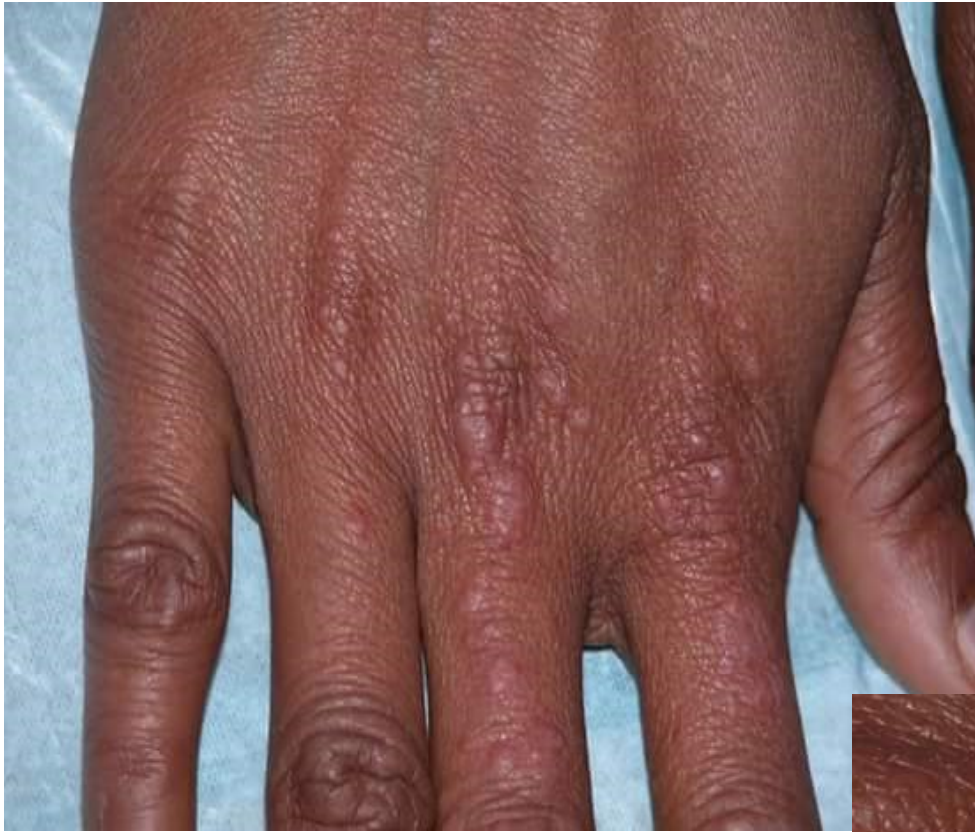

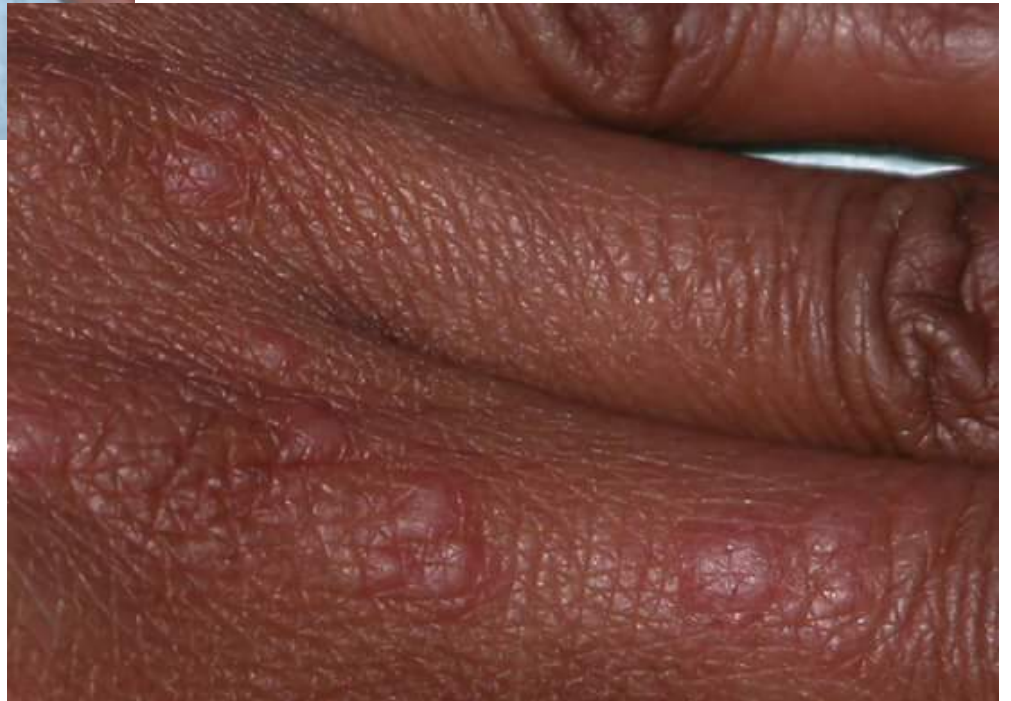

# Zosteriform lichen planus



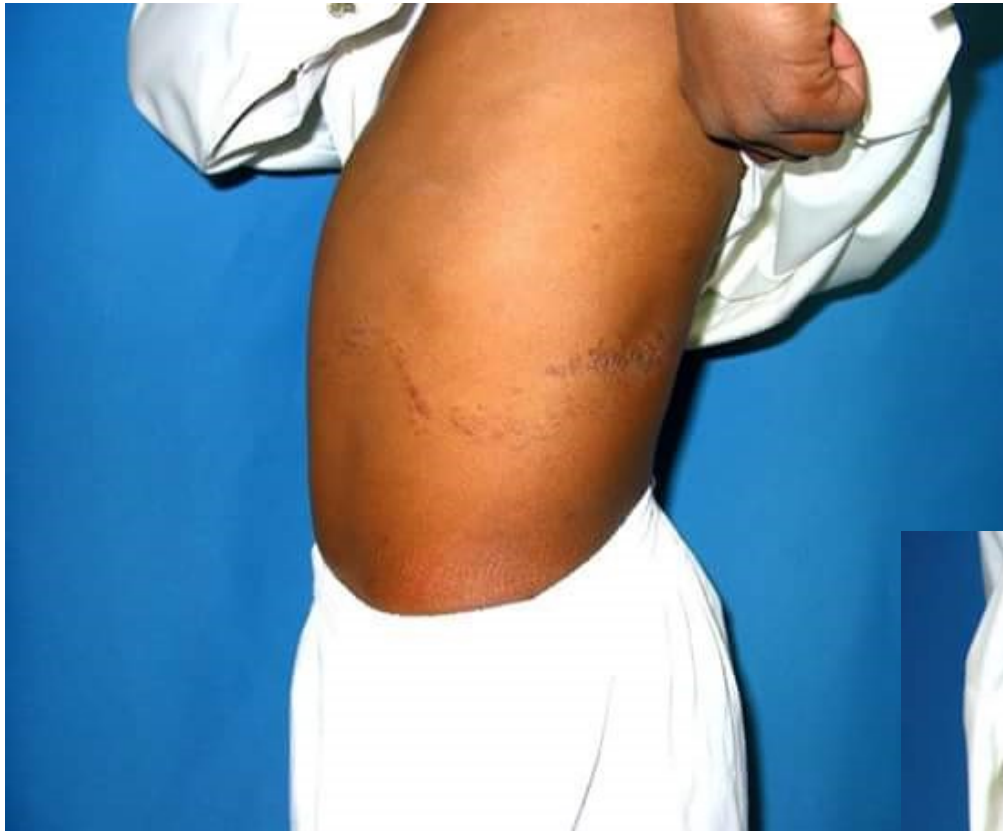

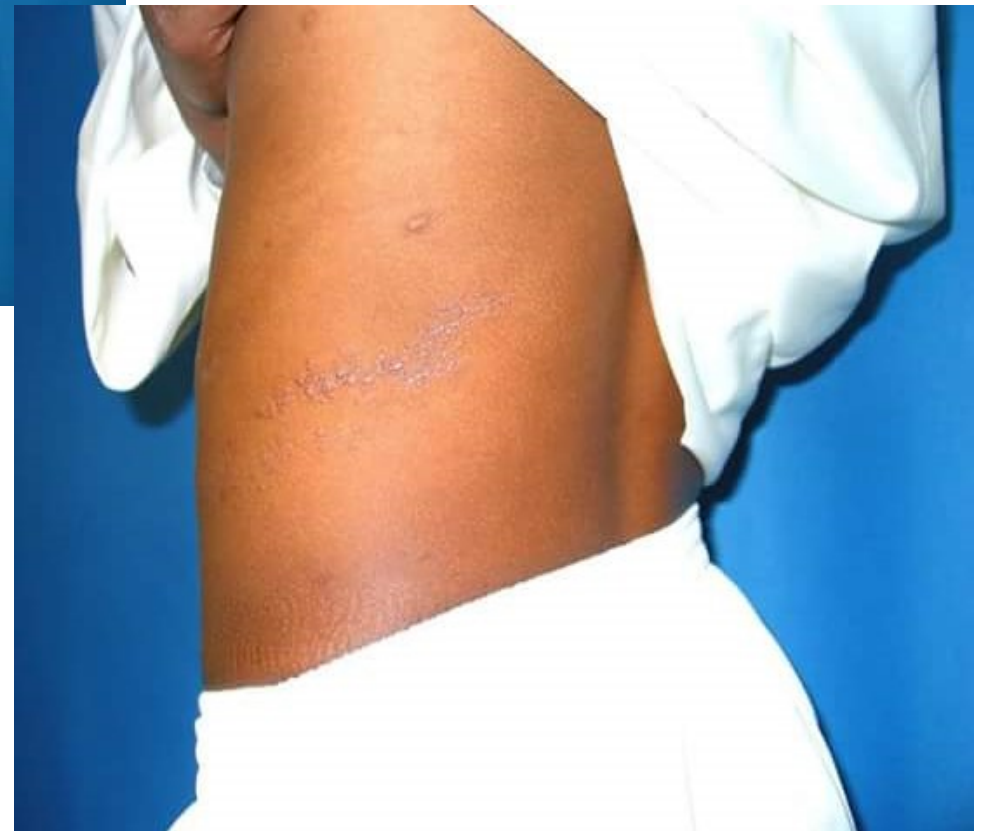

## Psoriasis with kobner







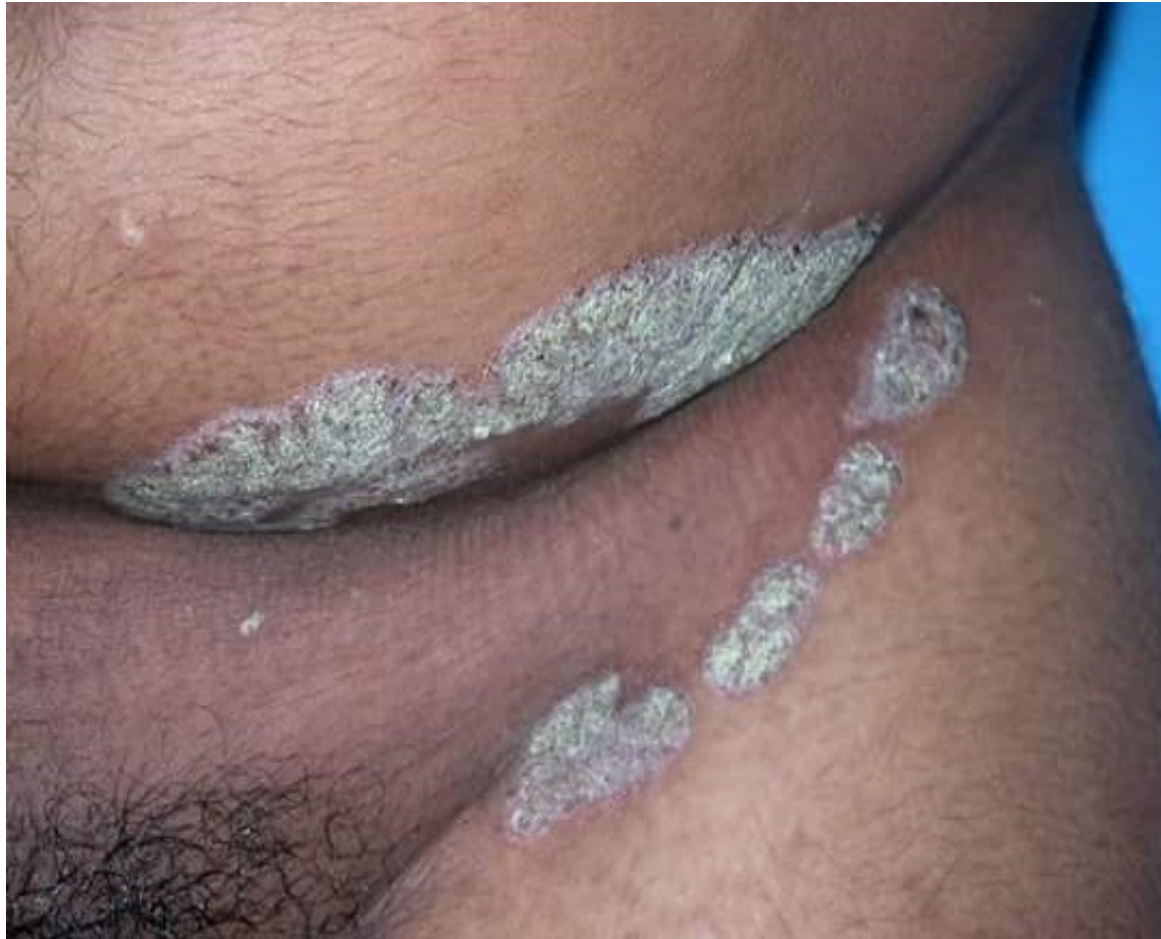

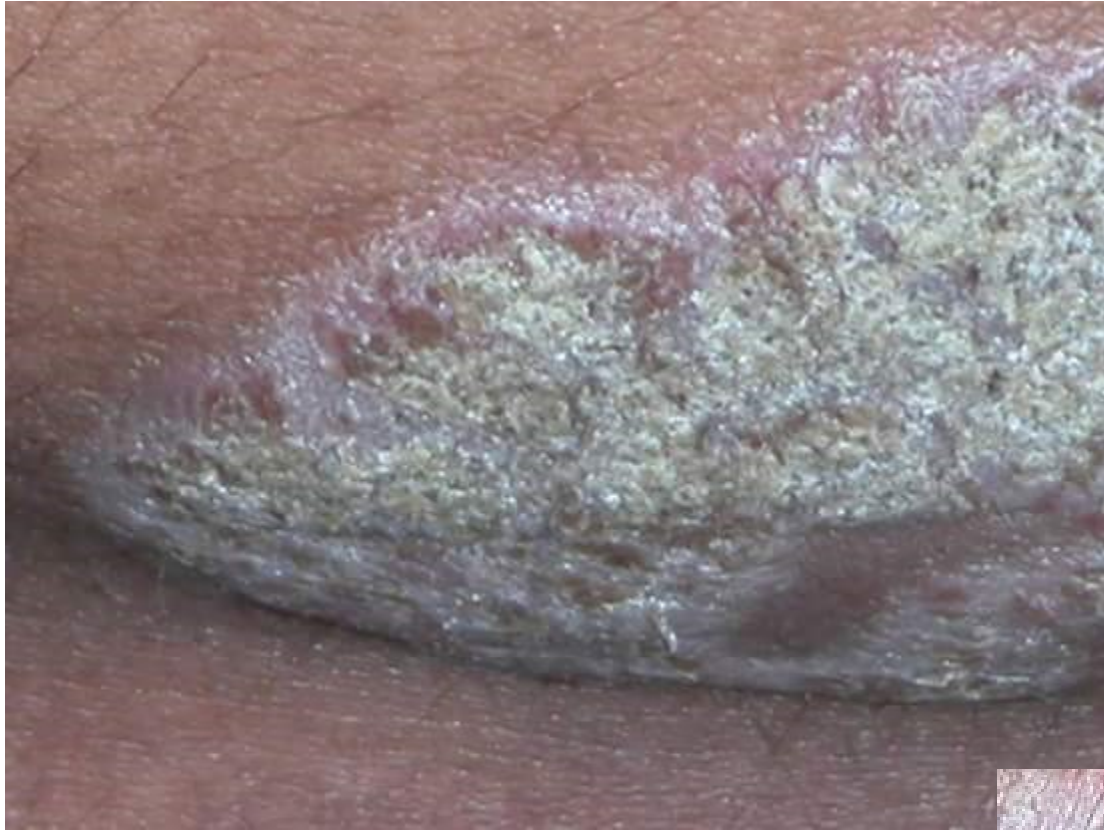

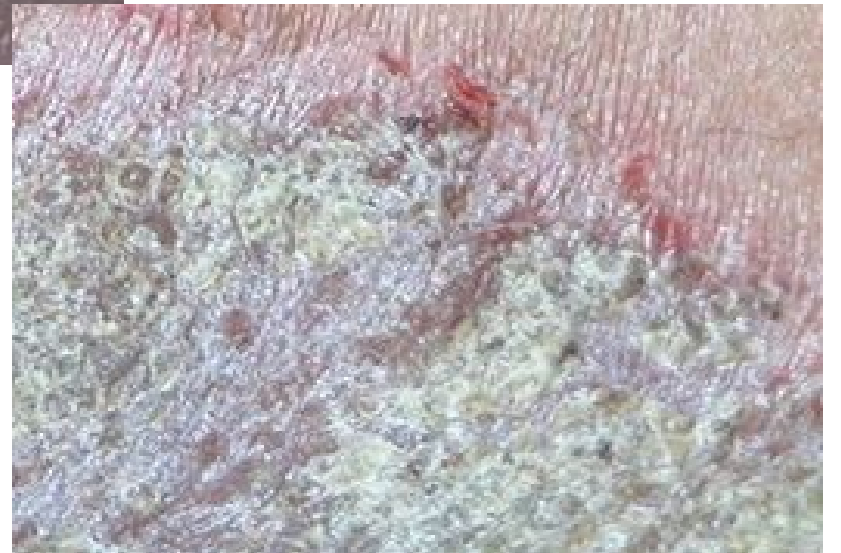

# Psoriasis



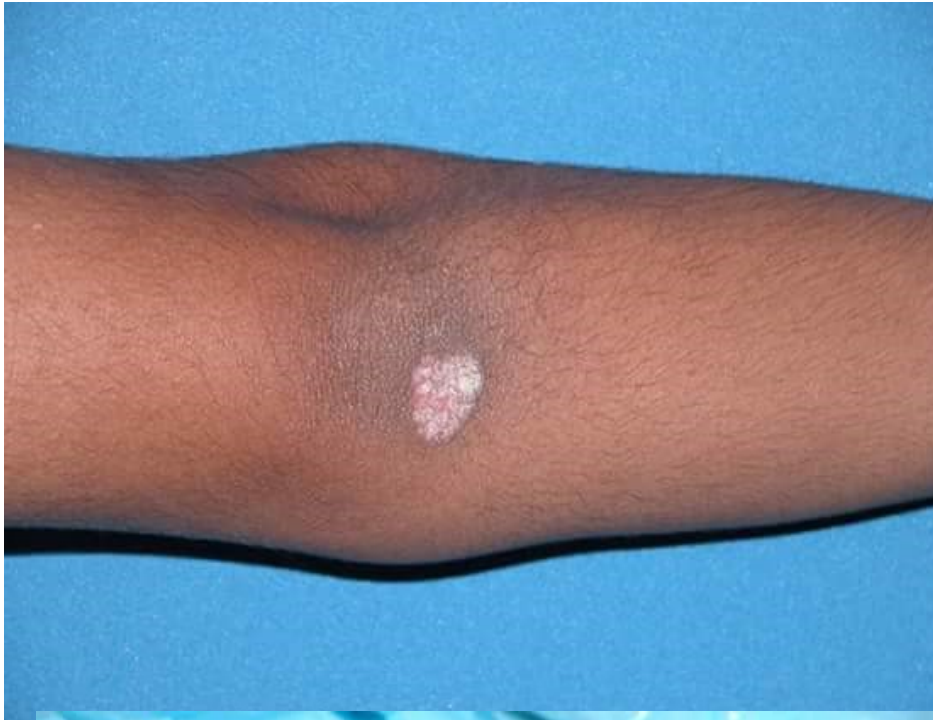

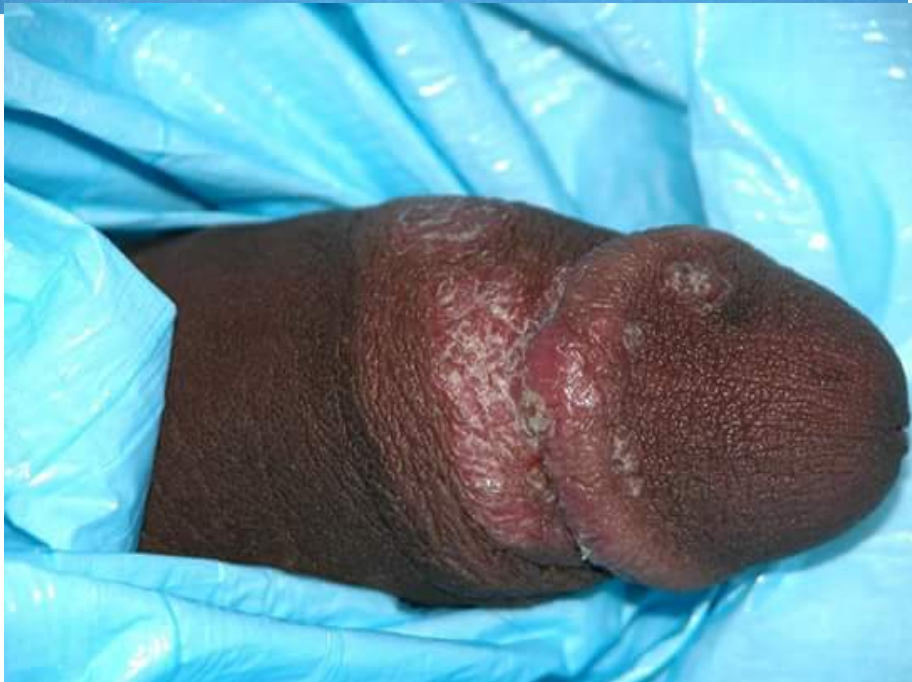

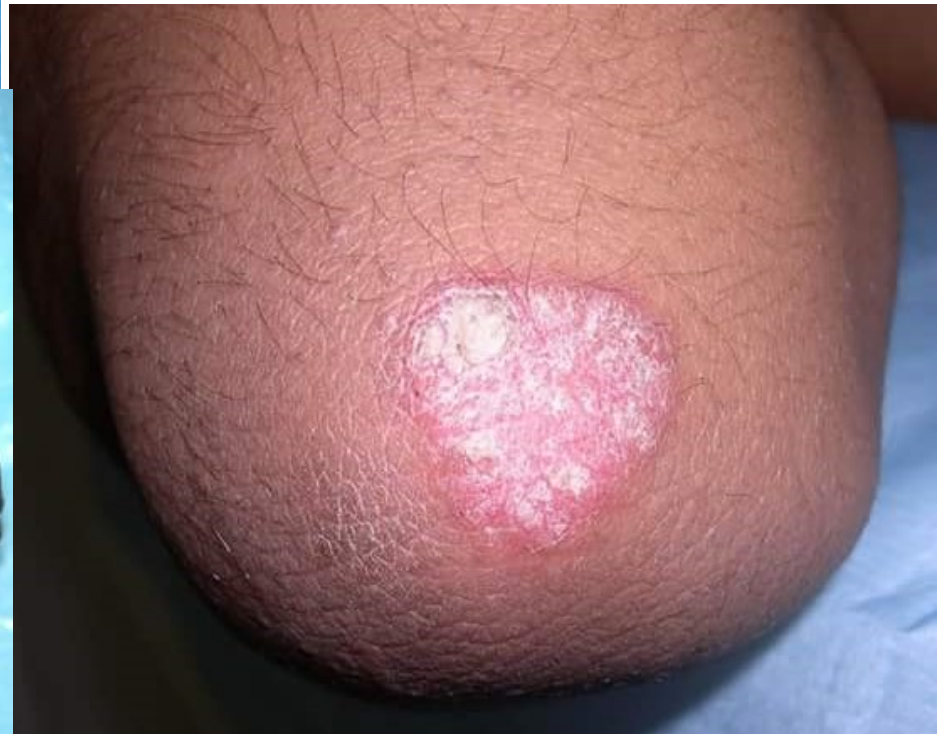

# Psoriasis





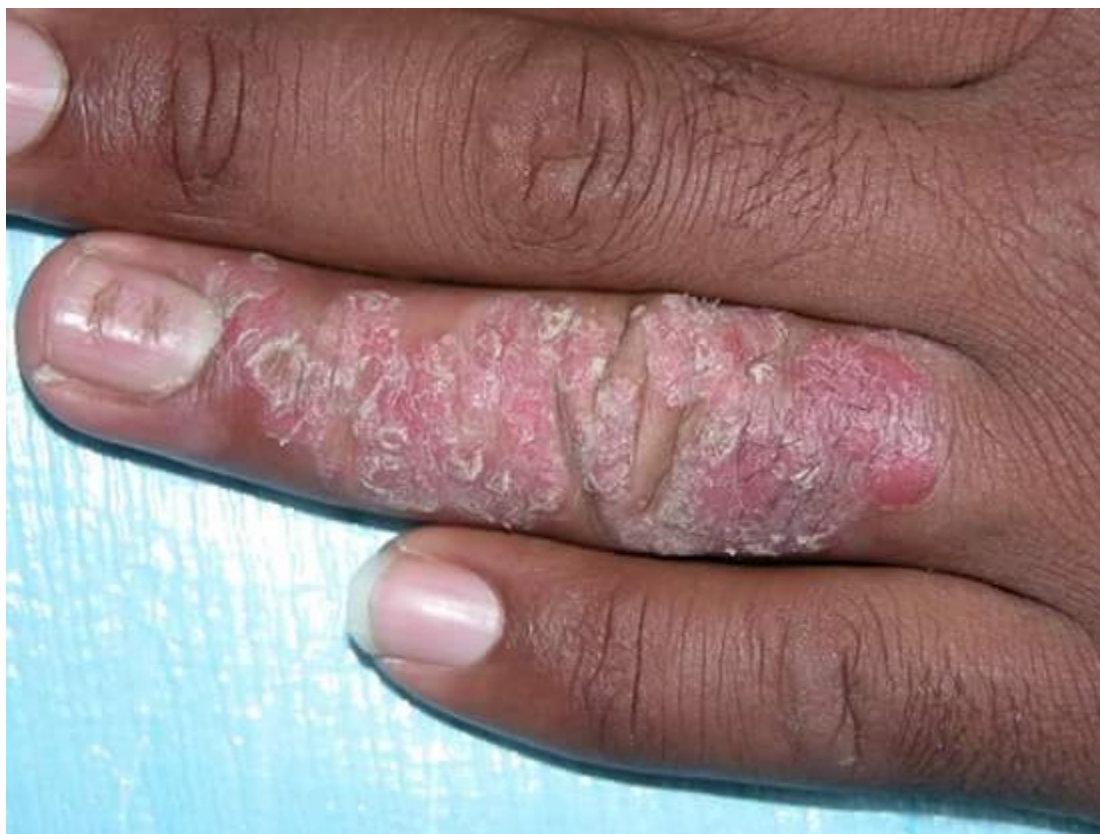

# Zosteriform lichen planus





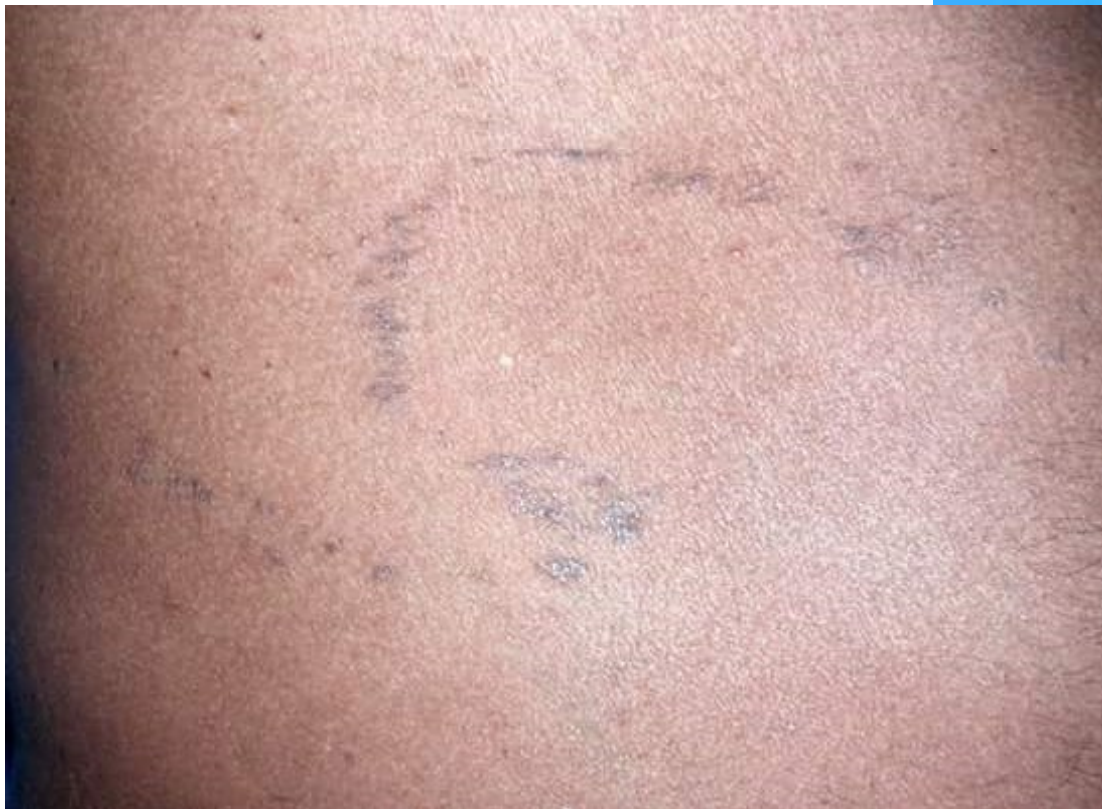

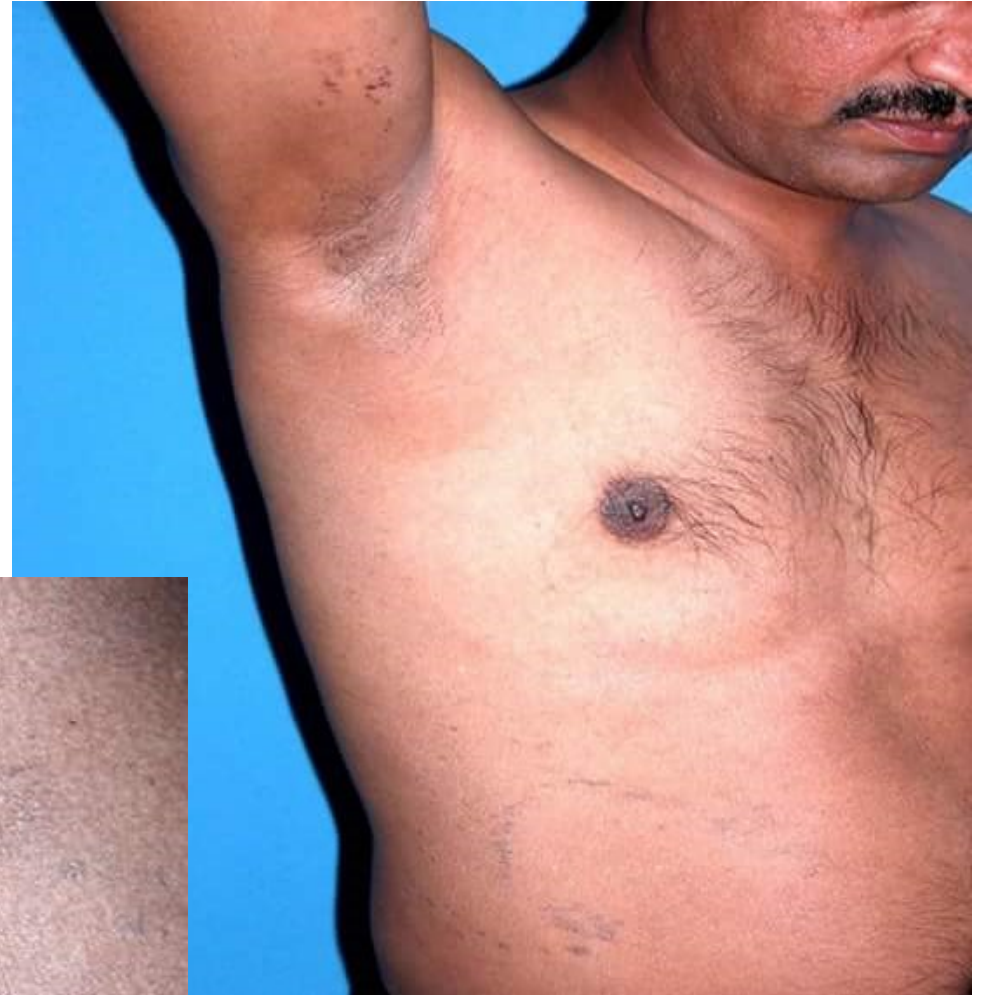

# Lichen planus



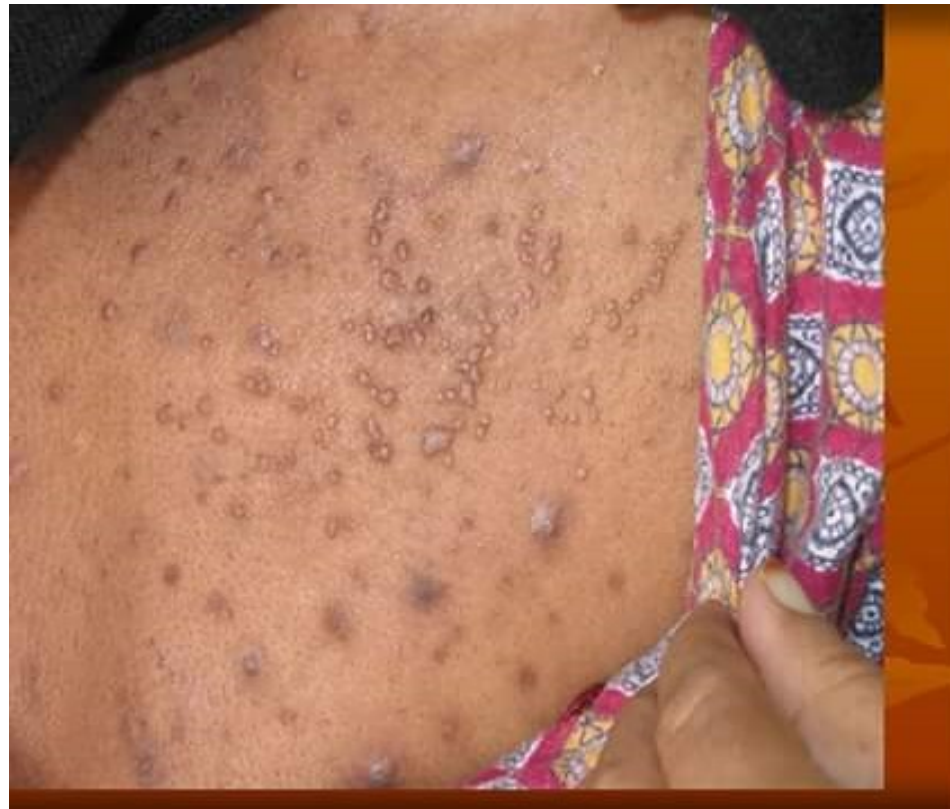

# Psoriasis





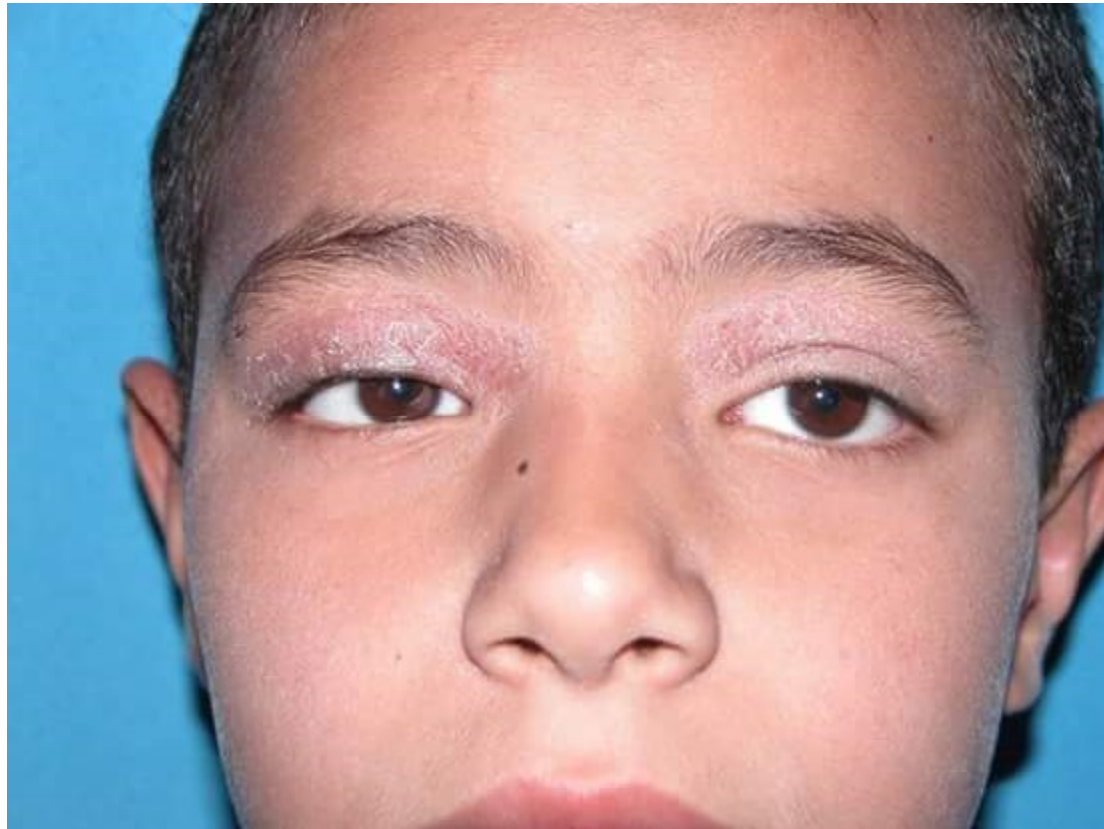

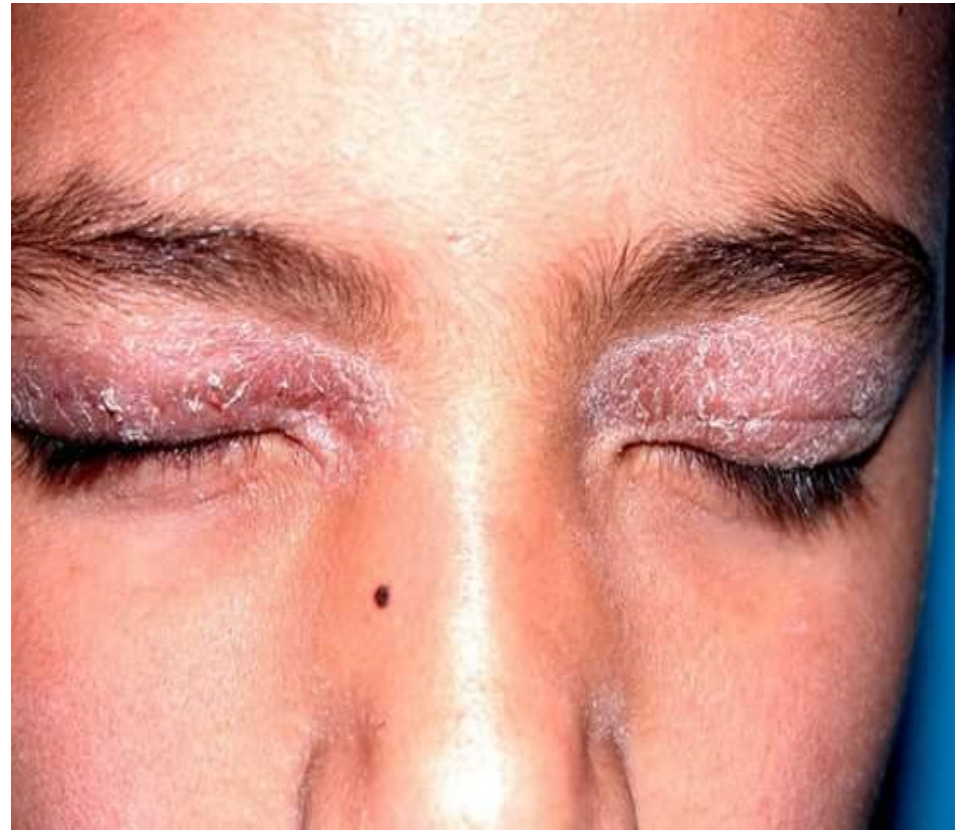

# Lichen planus





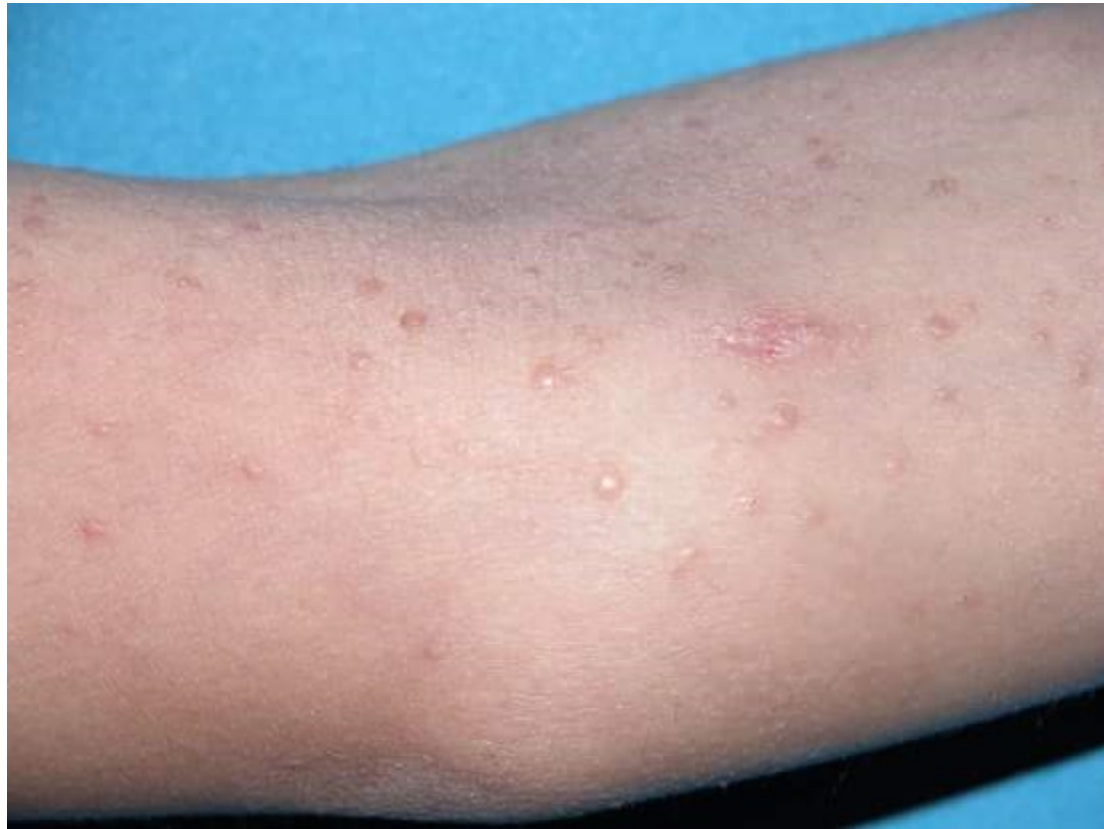

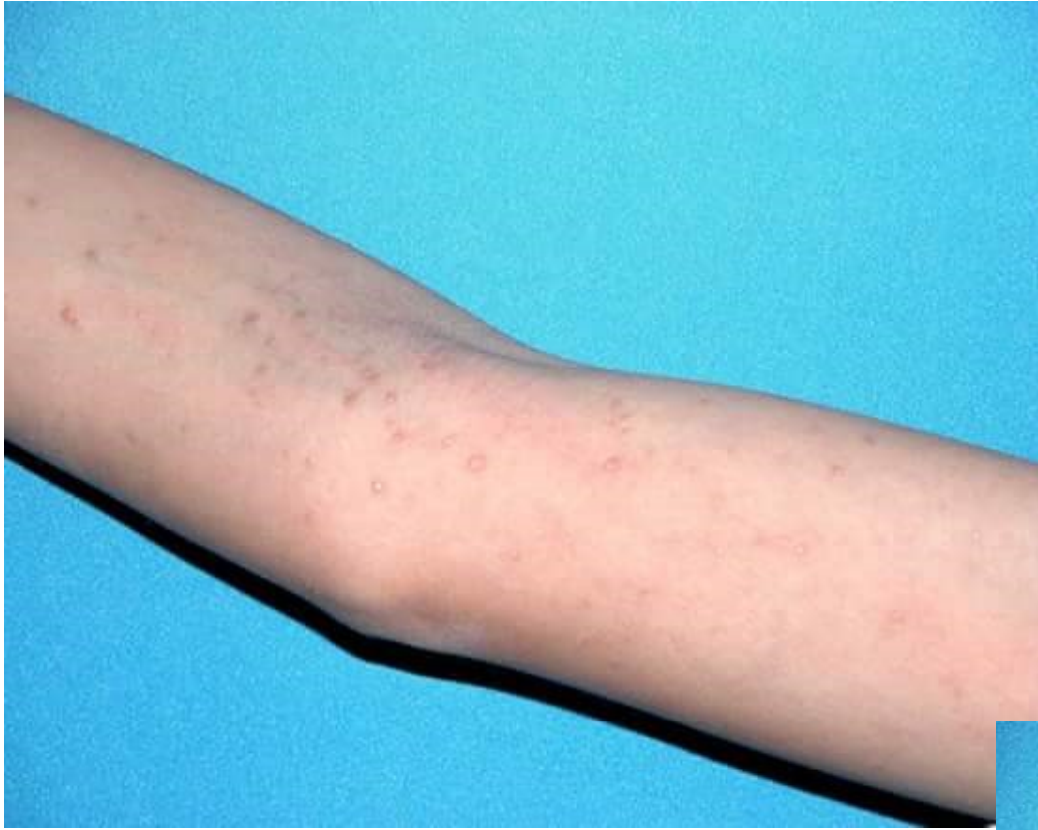

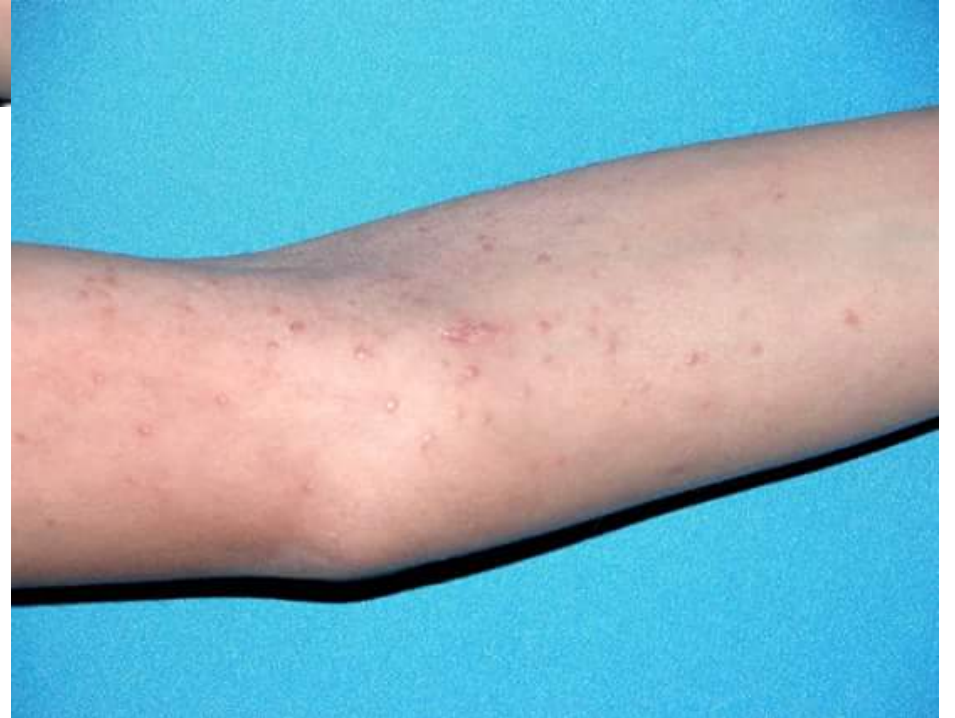

# Lichen planus





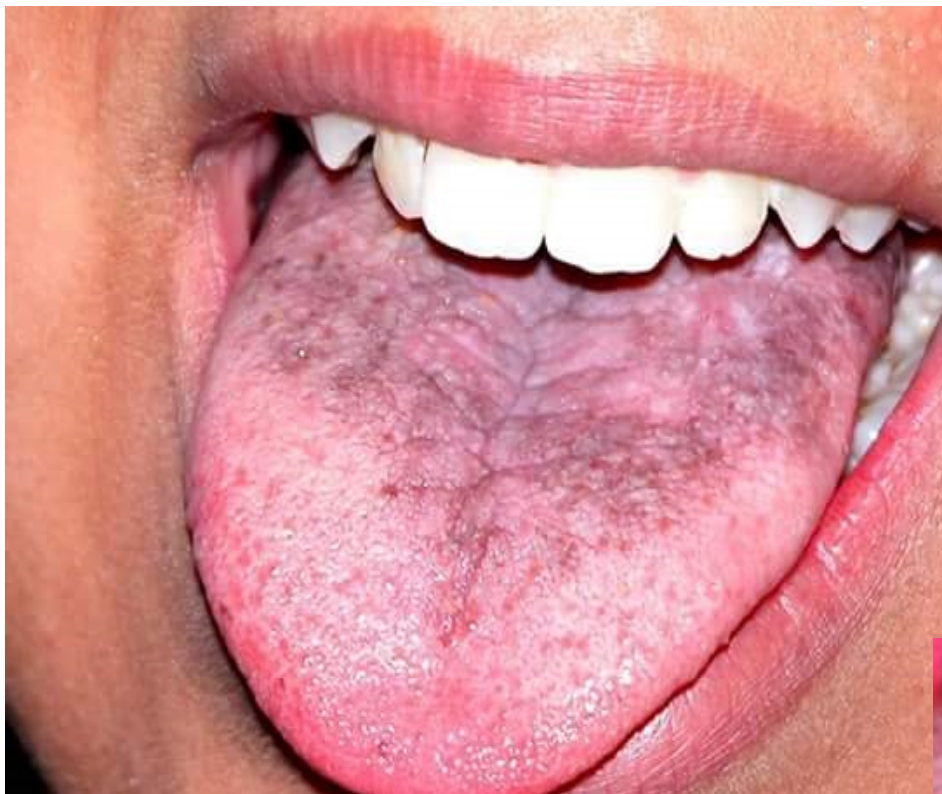

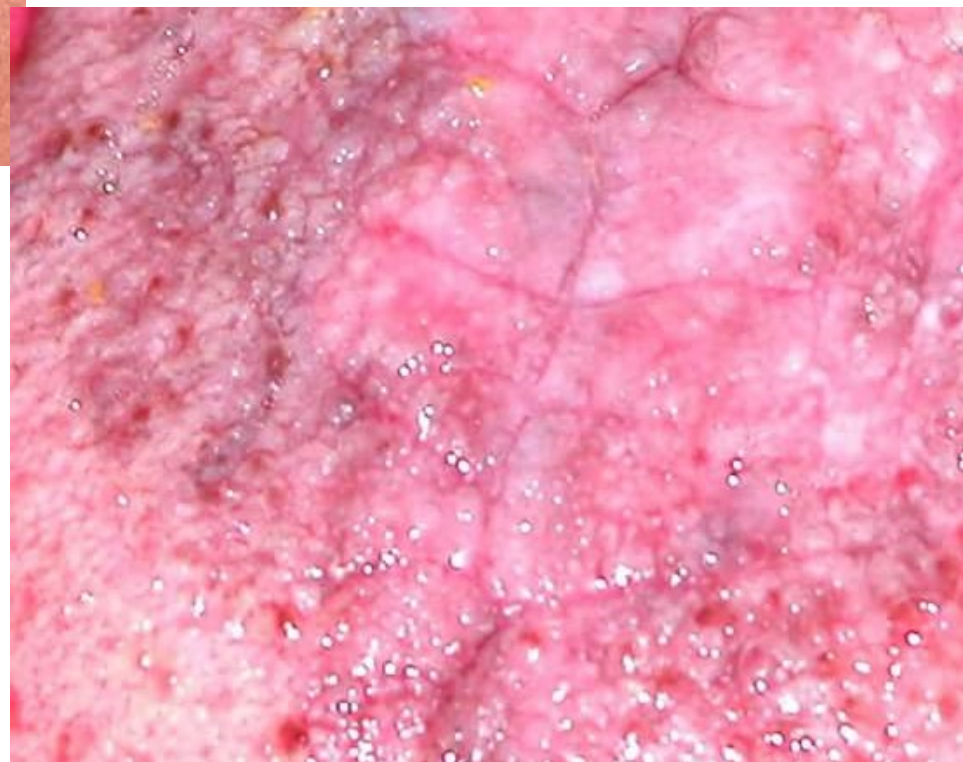

# Lichen striatus



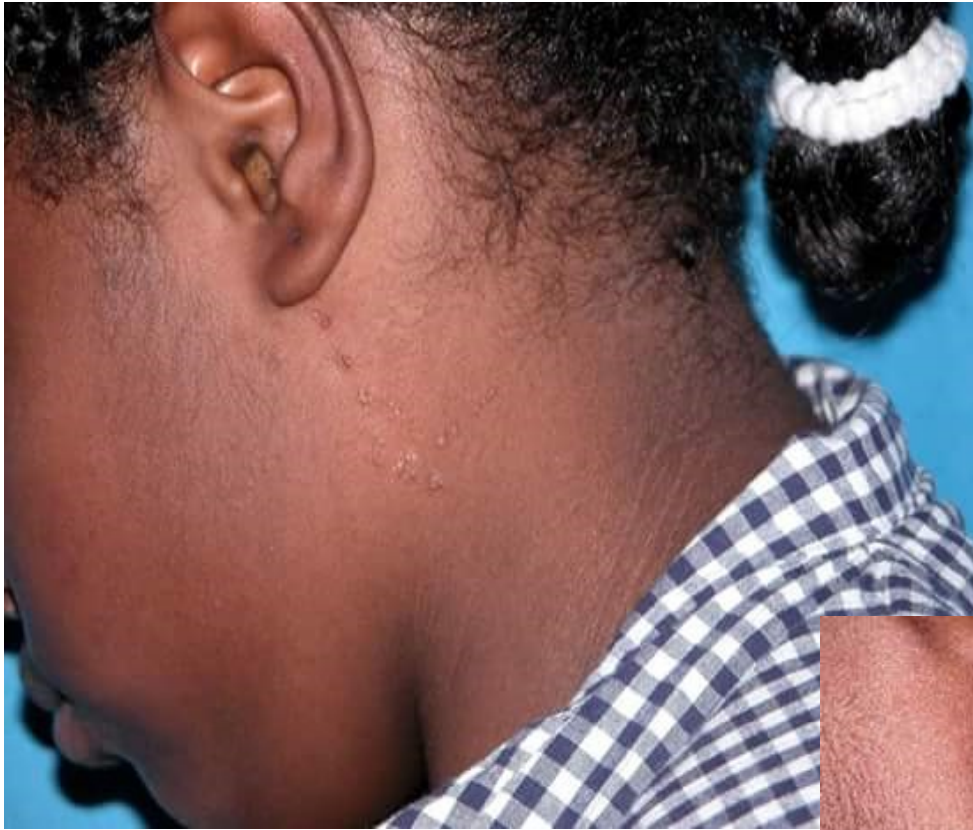

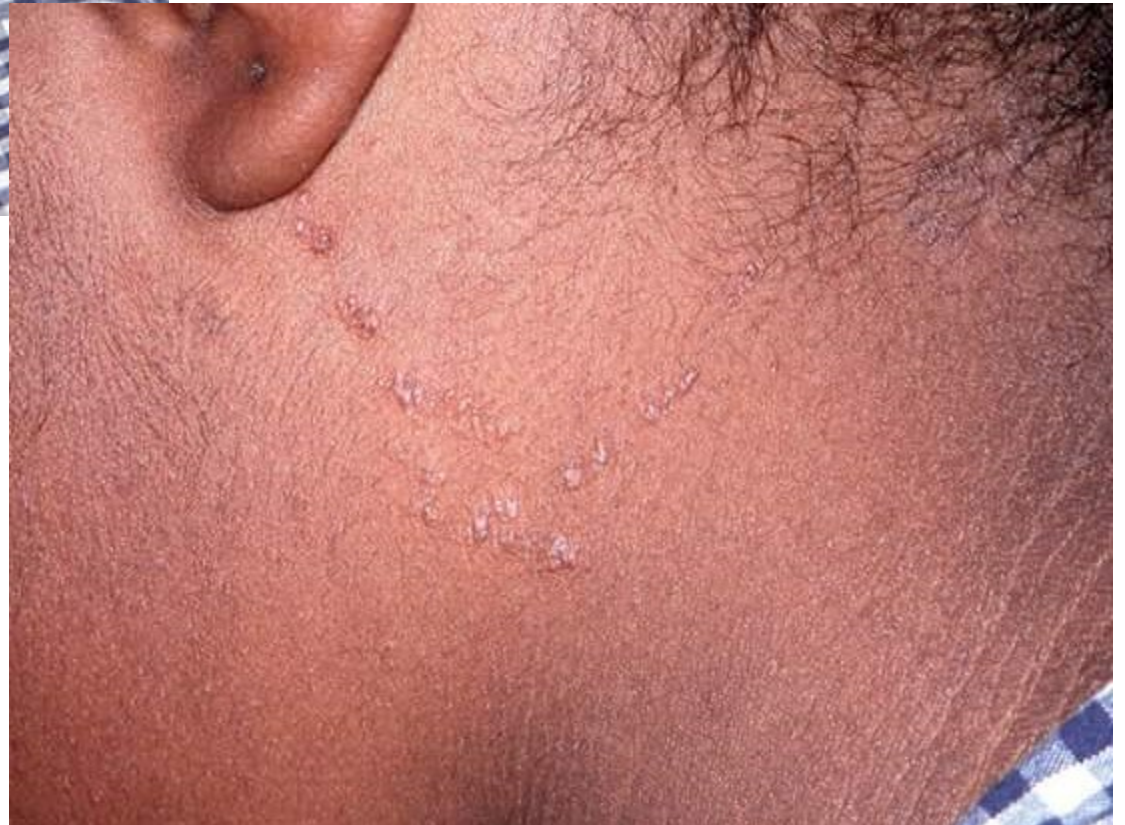

# Lichen planus









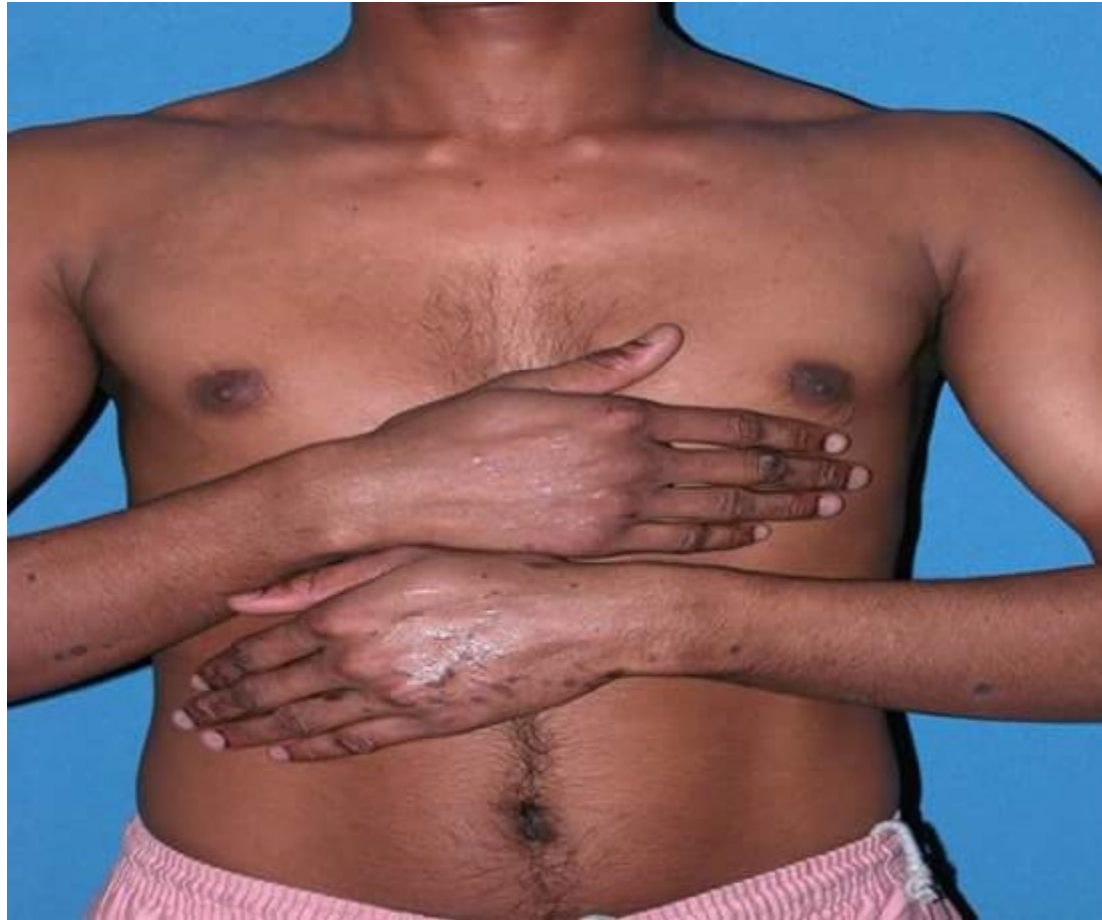

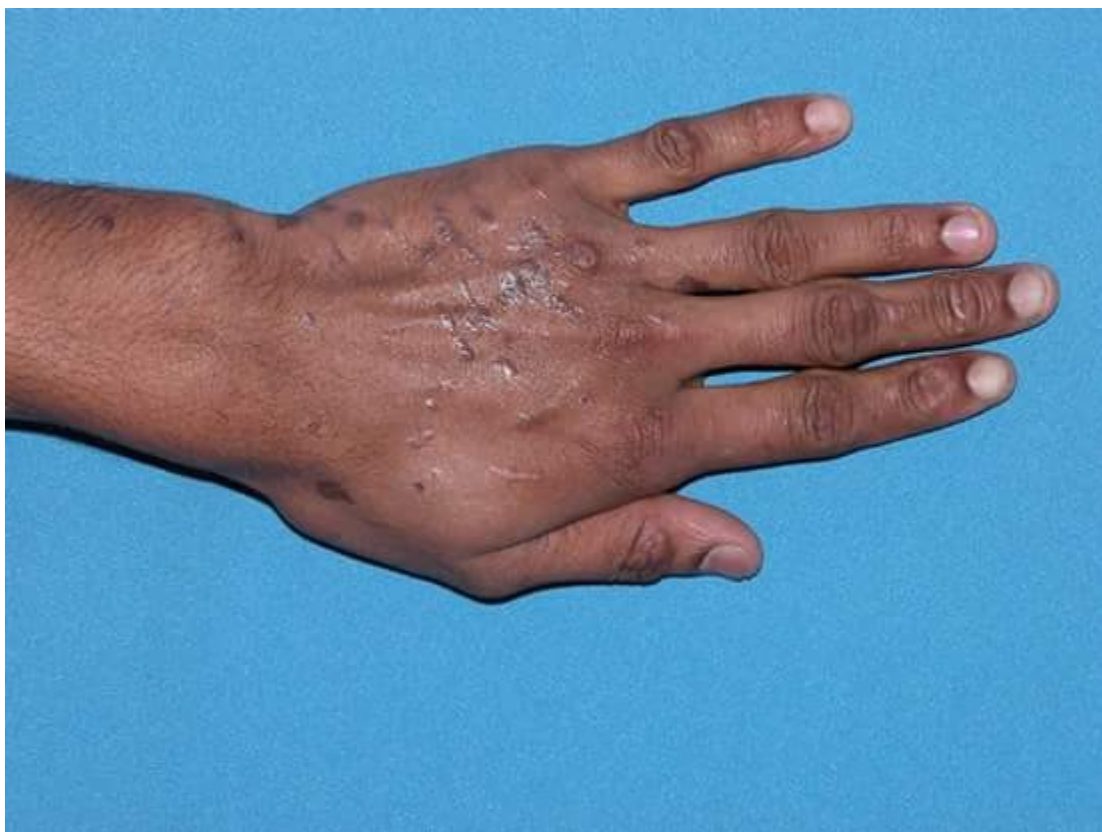

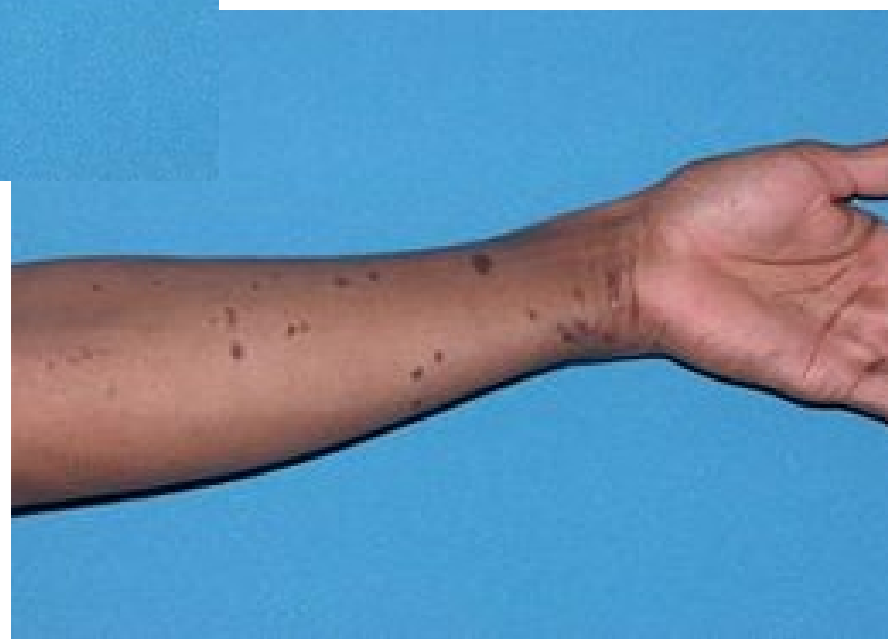

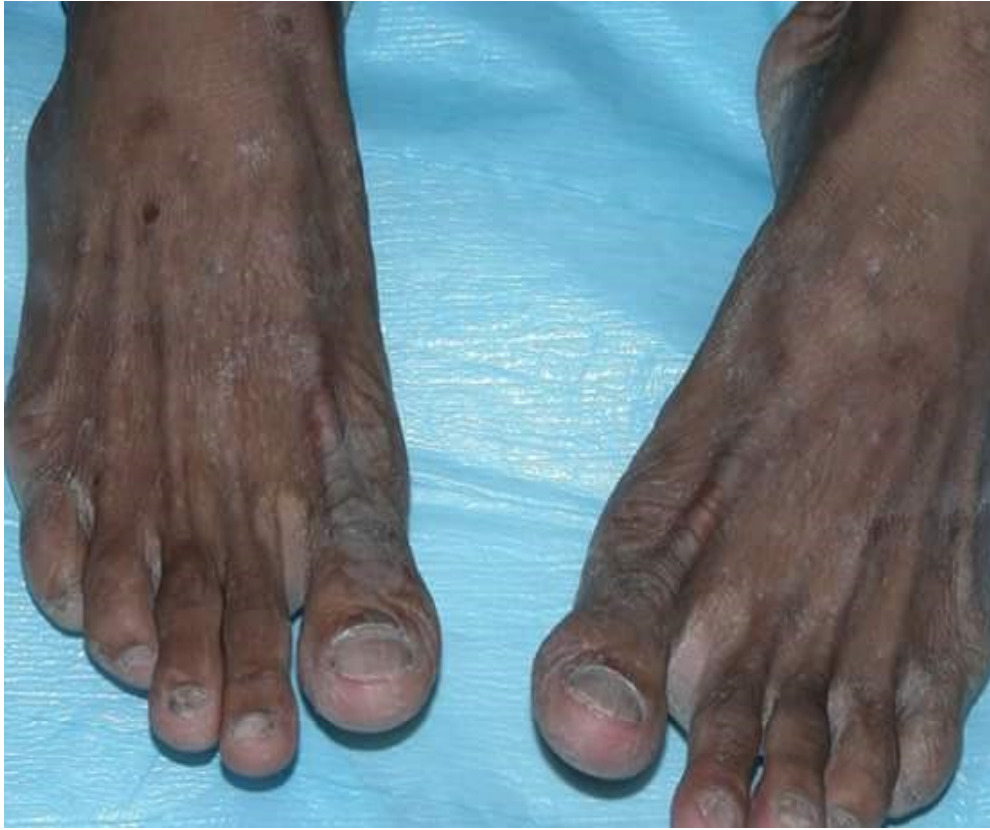

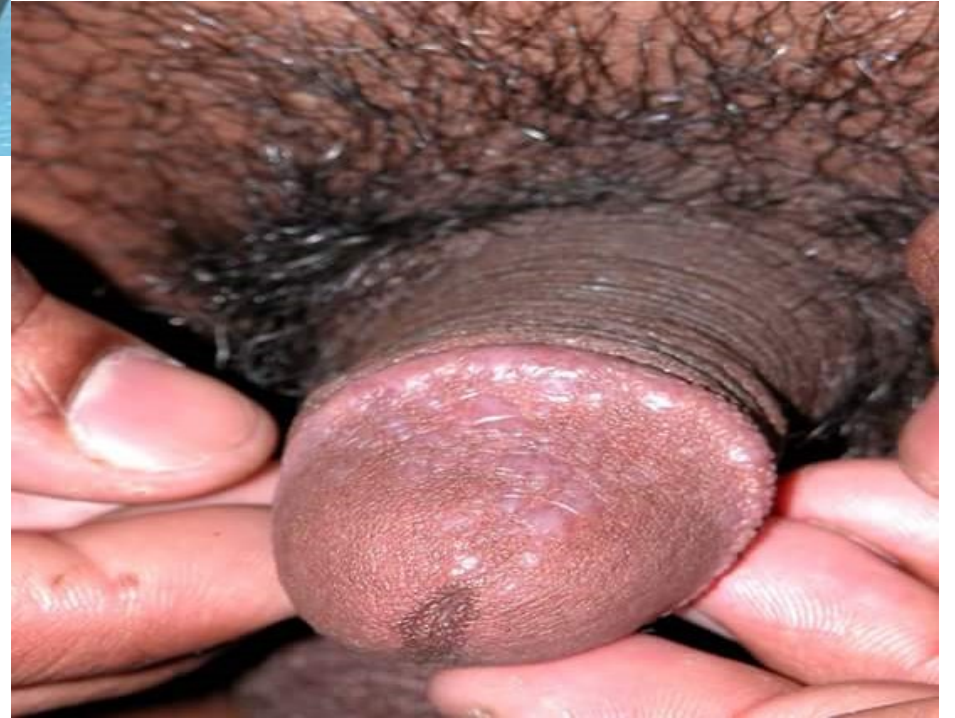

# Psoriasis









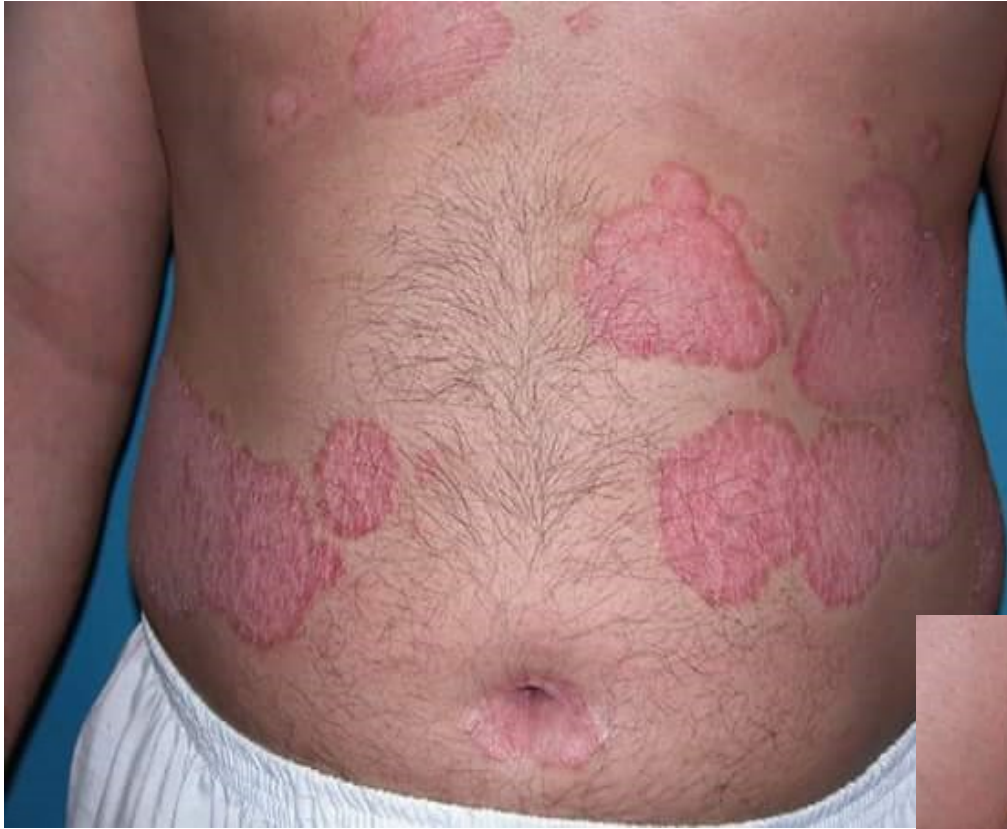

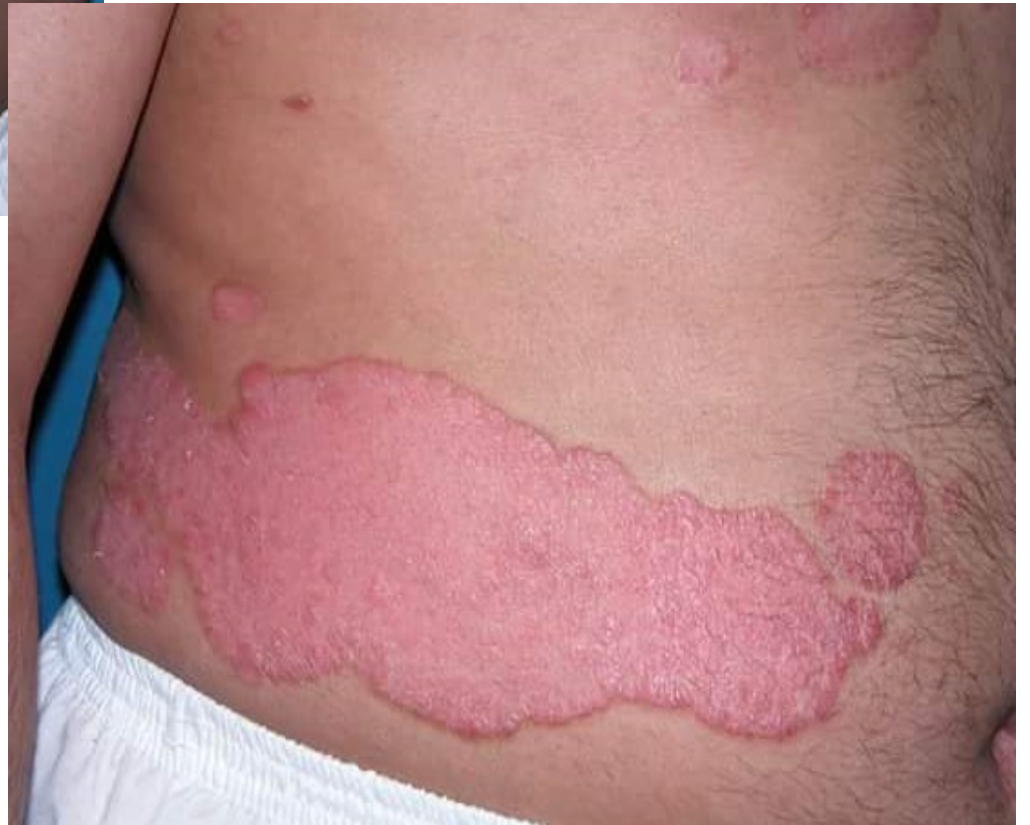

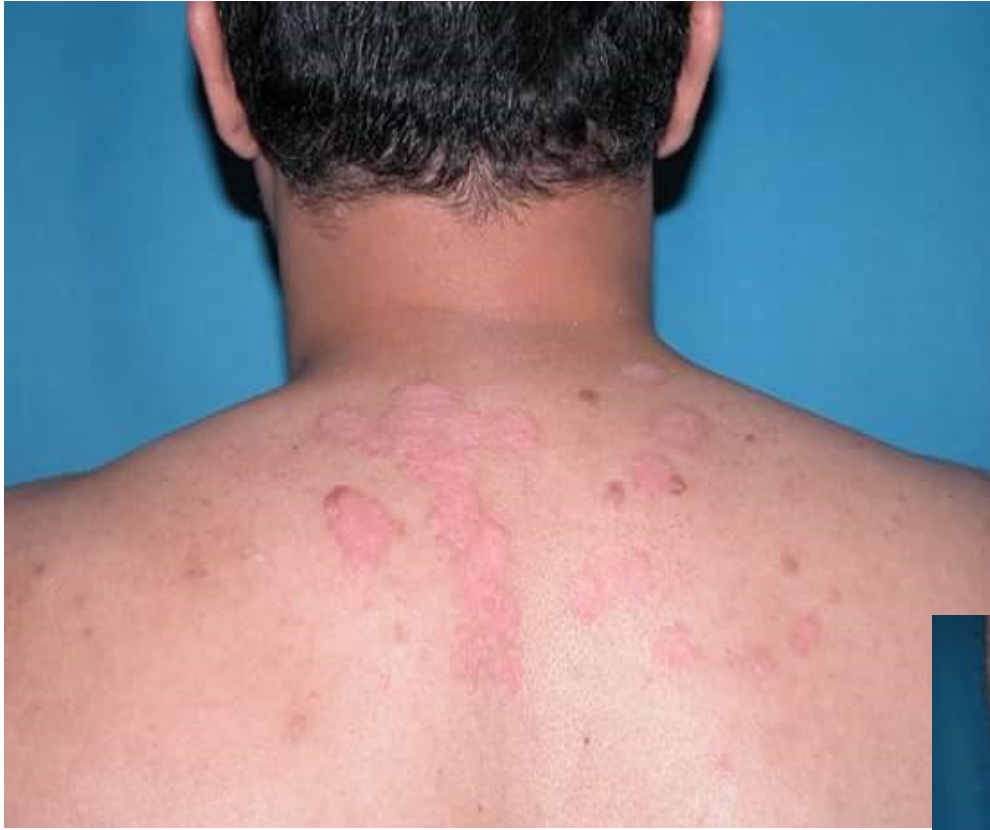

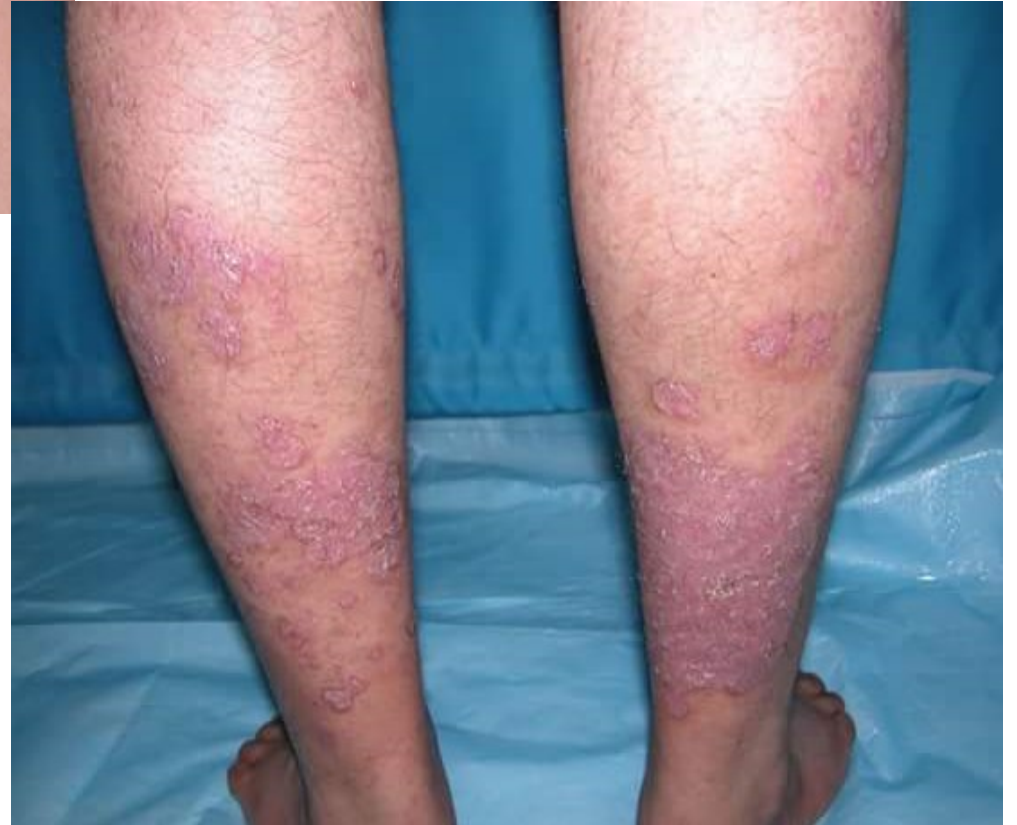

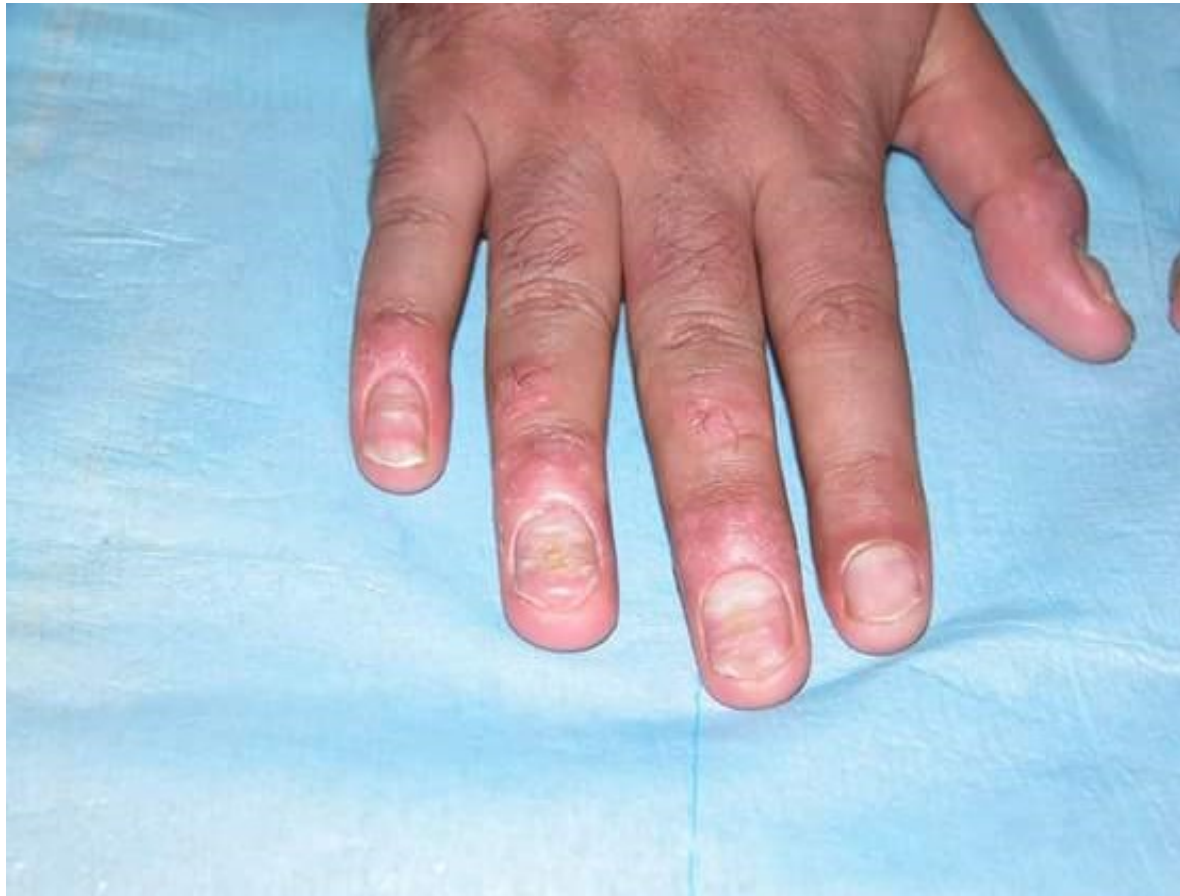

# Psoriasis with kobner







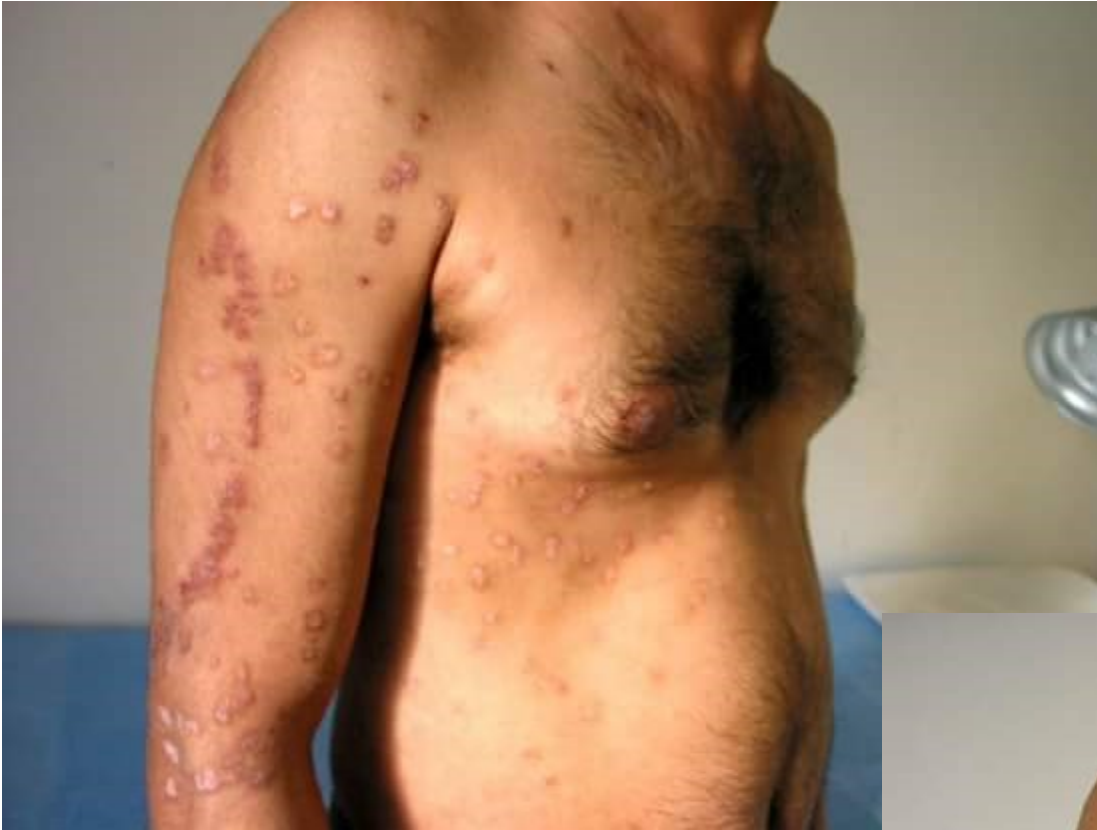

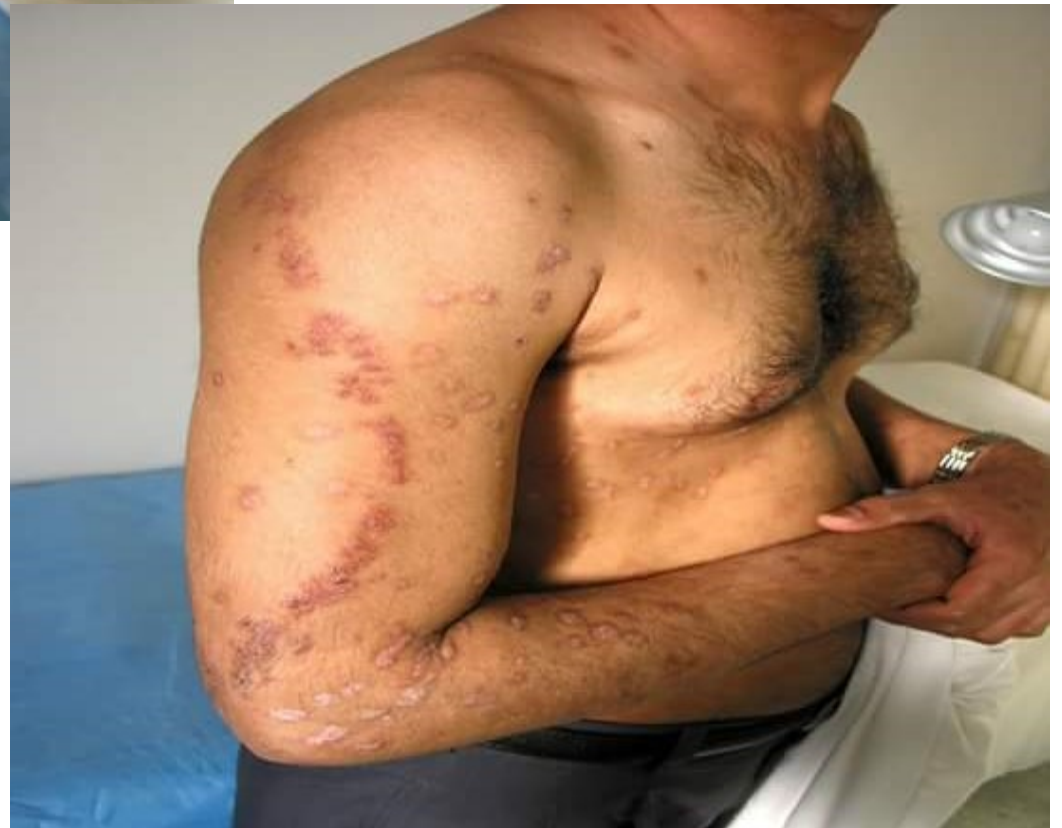

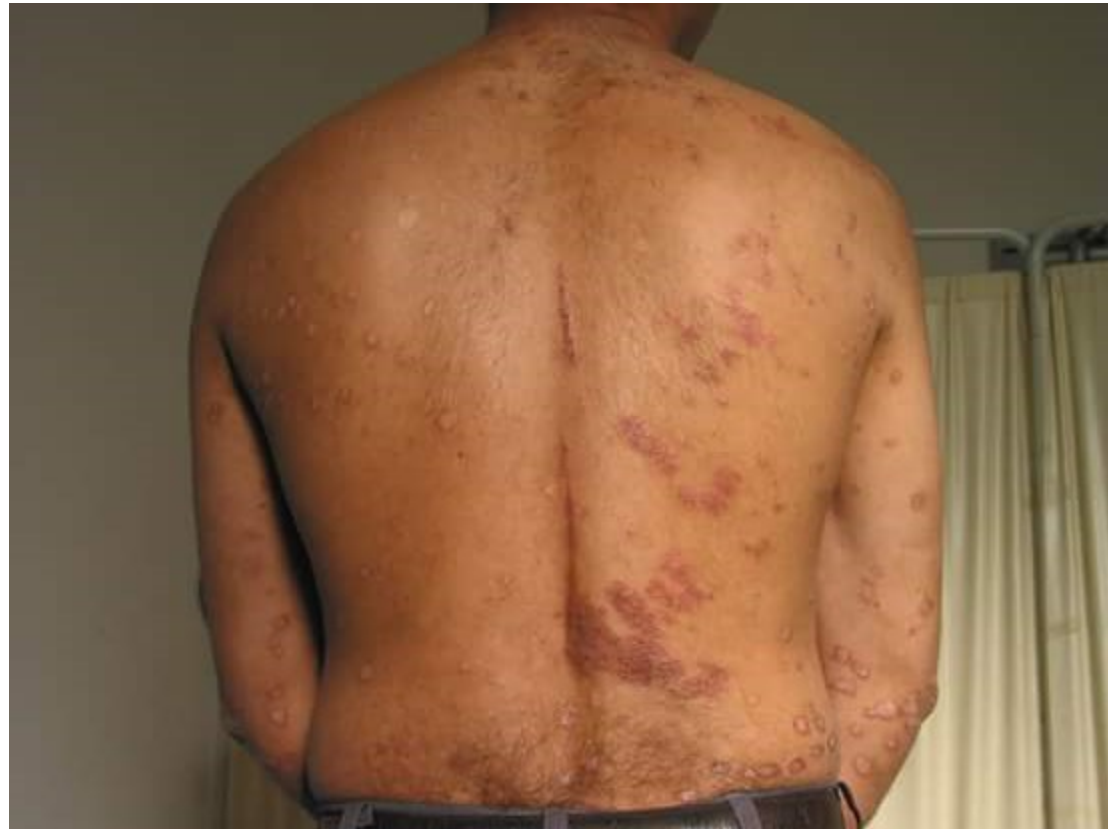

# Lichen planus



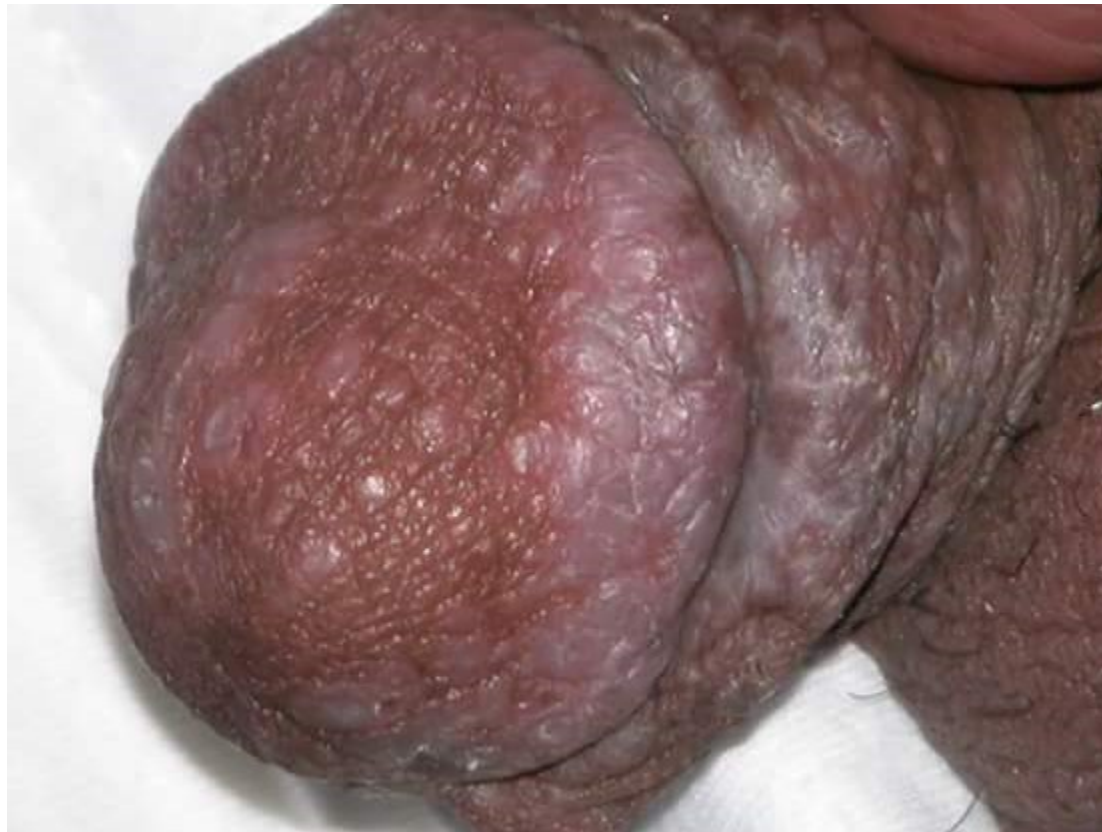

# Lichen striatus





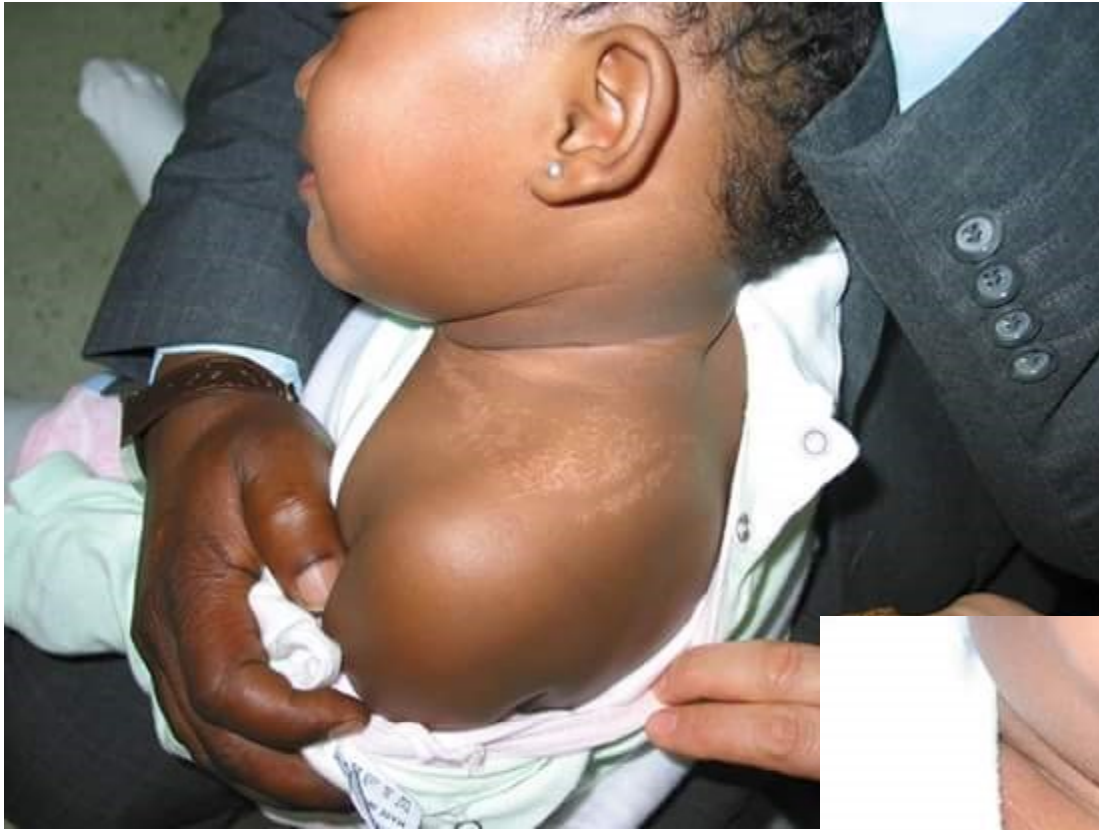

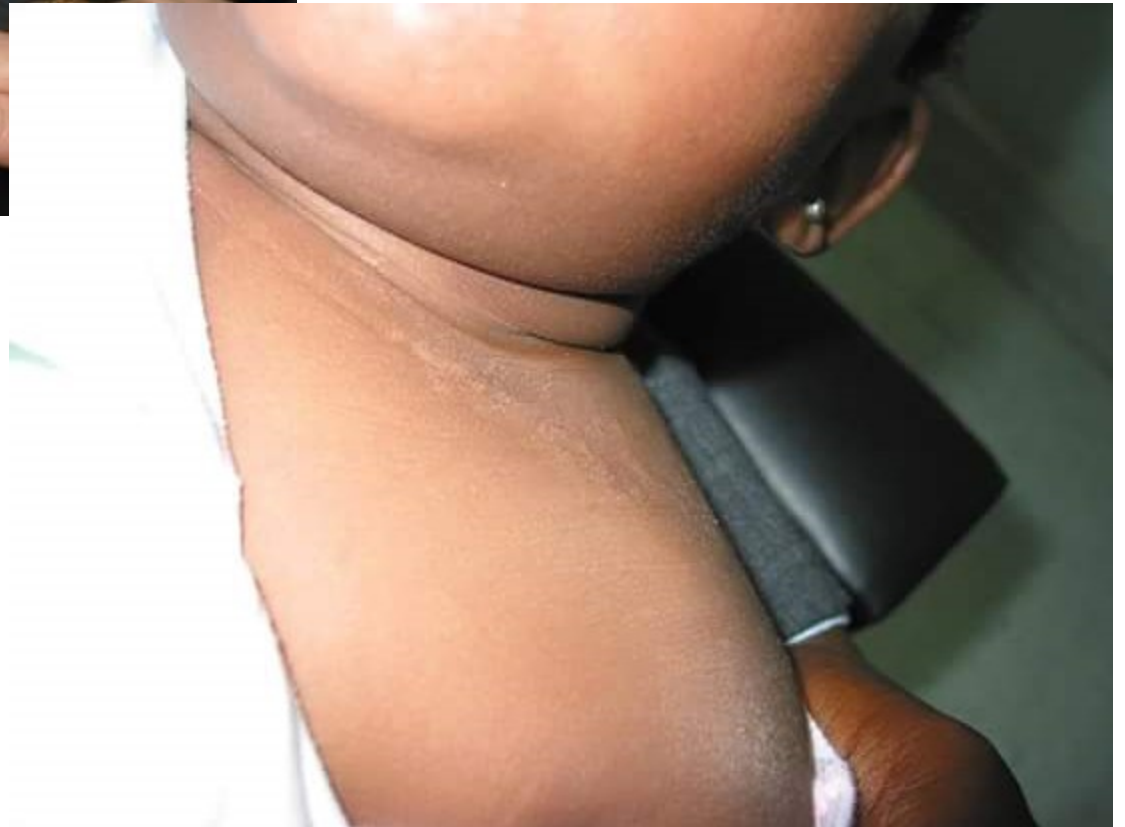

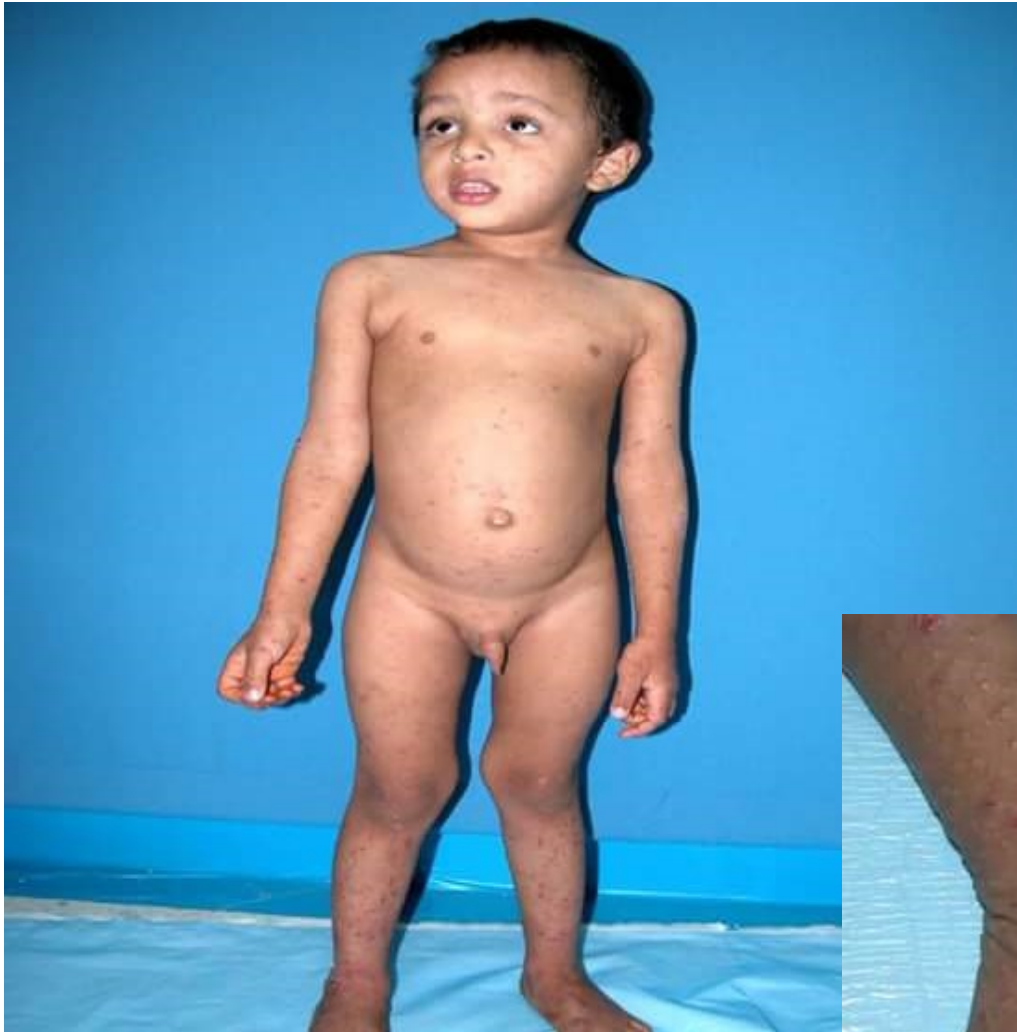

Kaposi's  
varicelliforme  
eruption











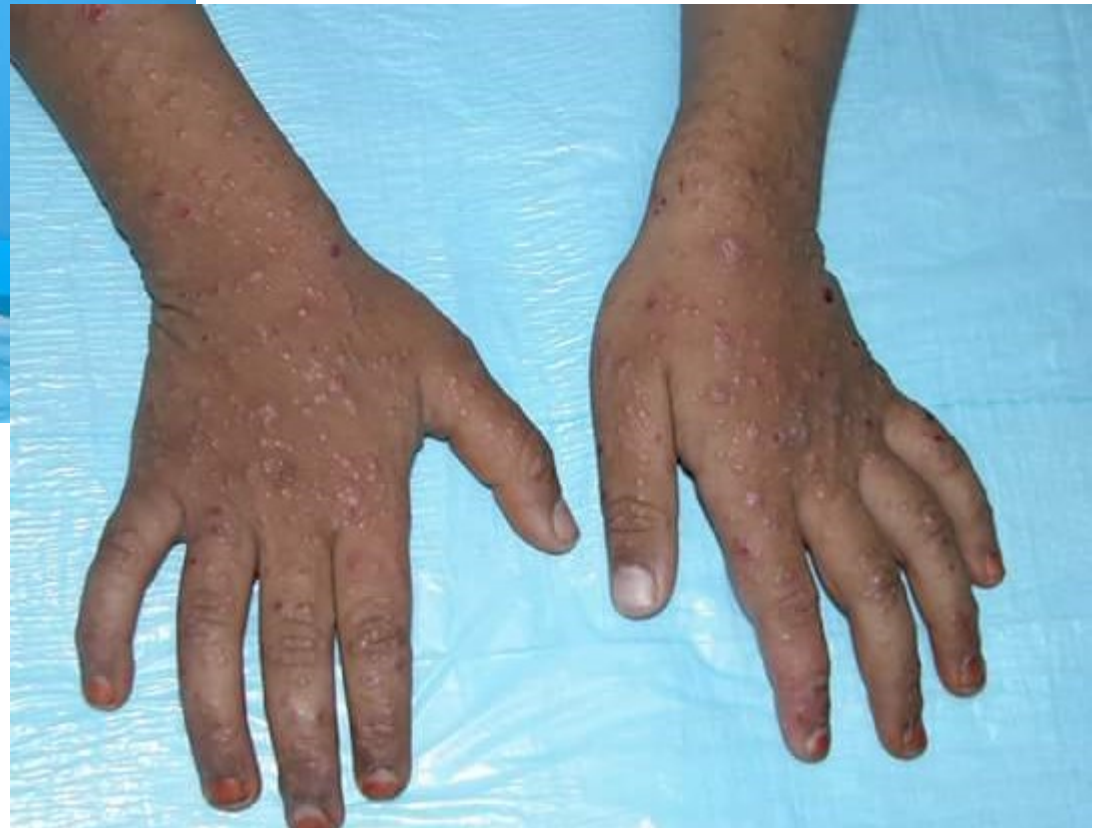

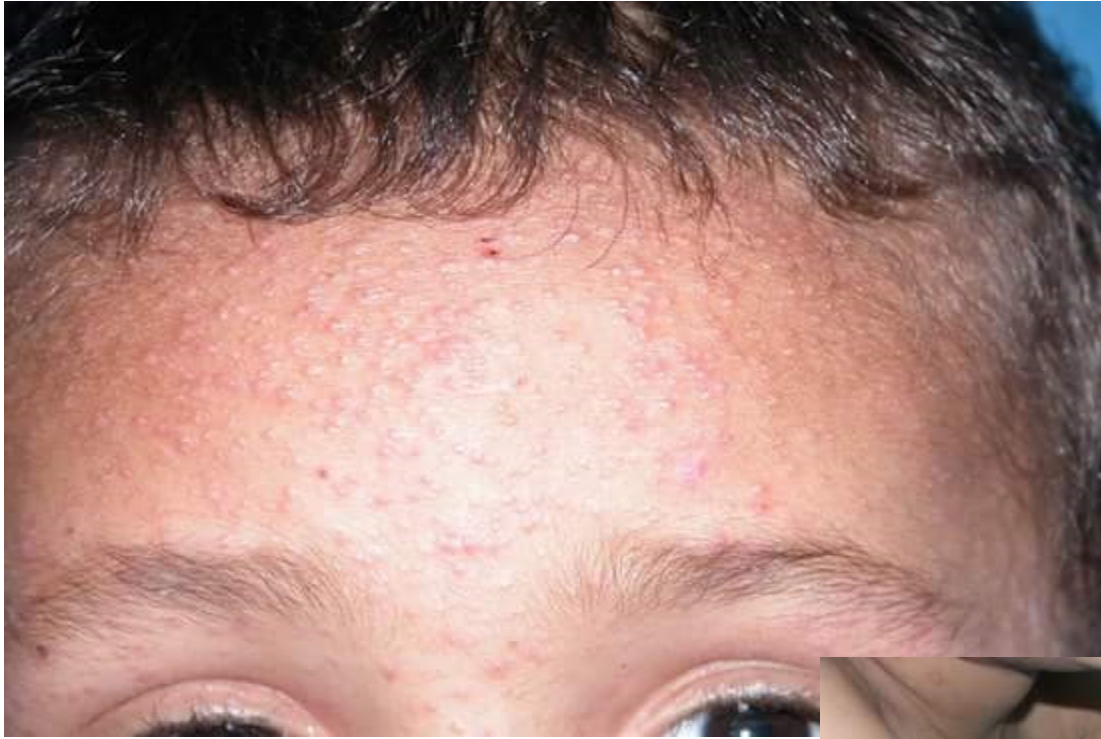

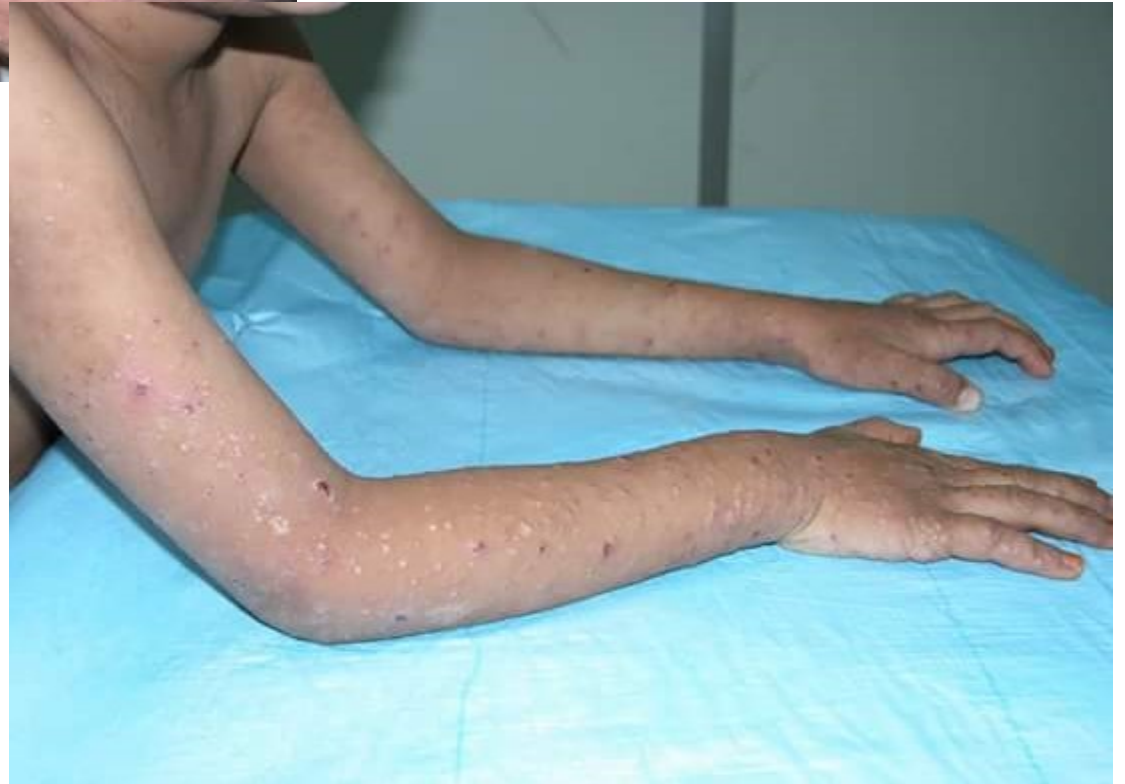

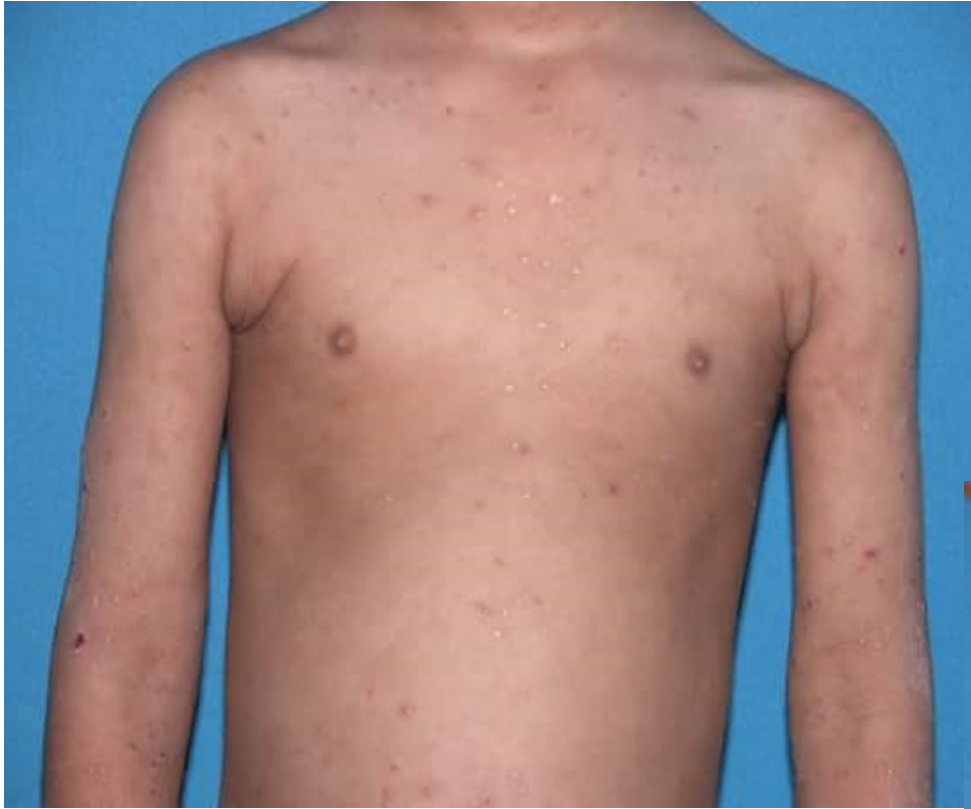

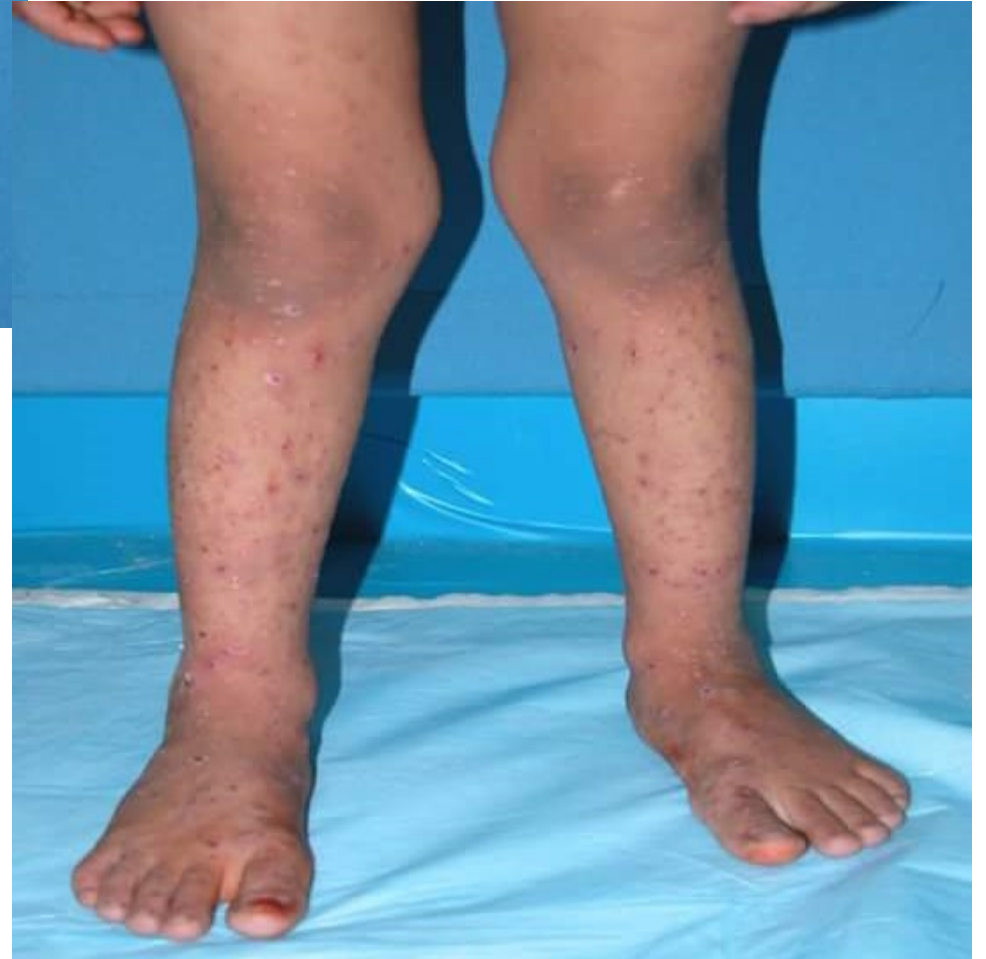

# Eruptive syringoma





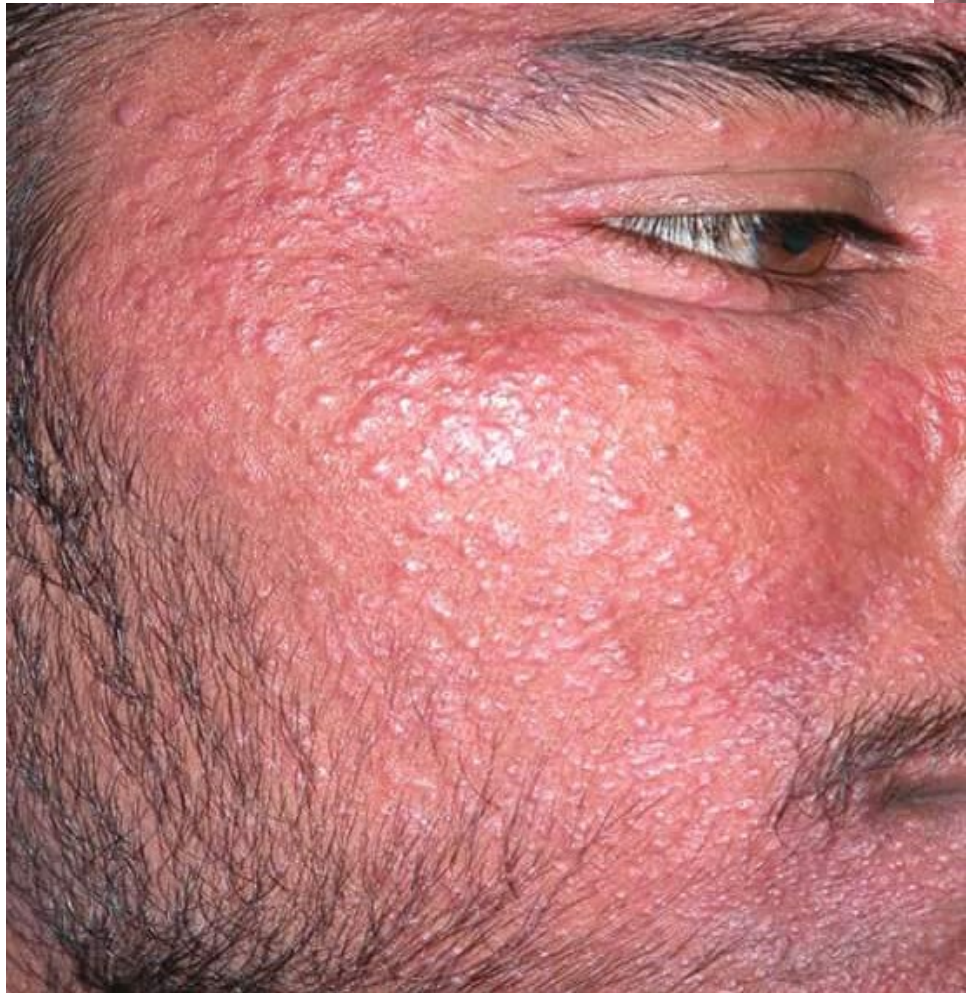

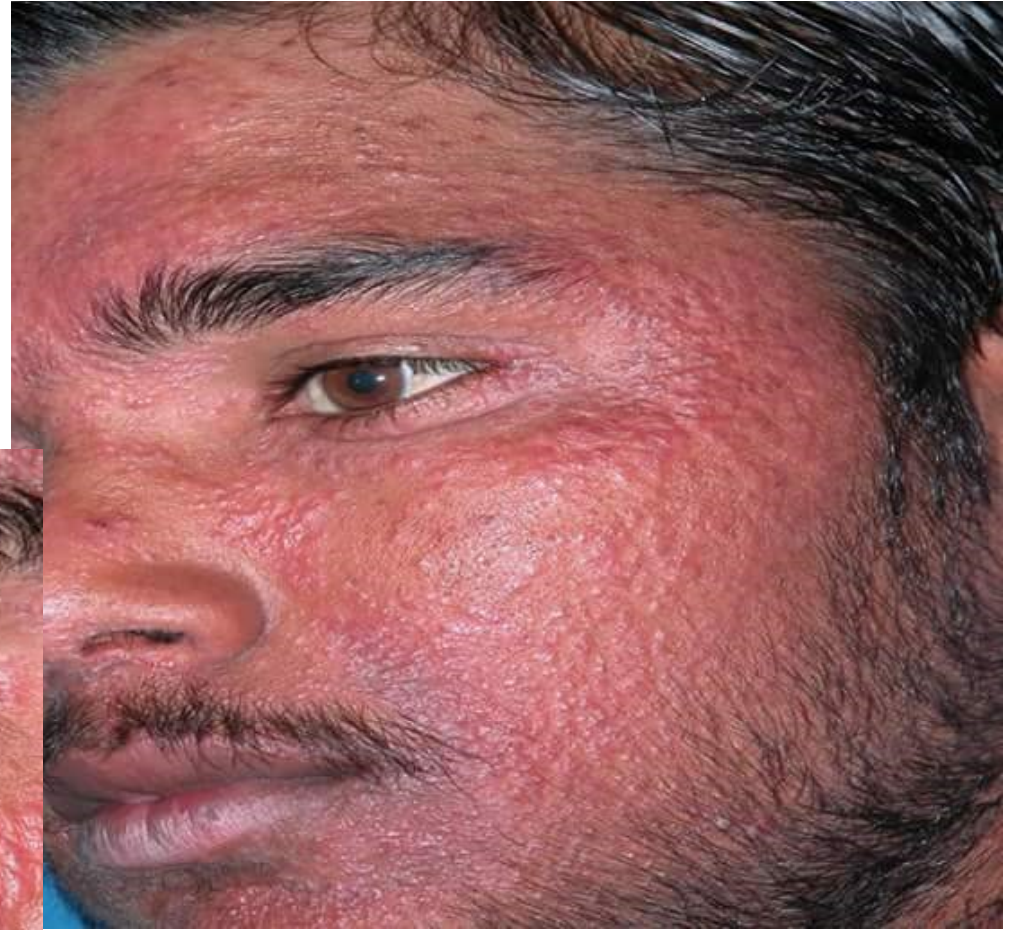

# Cellular nevus



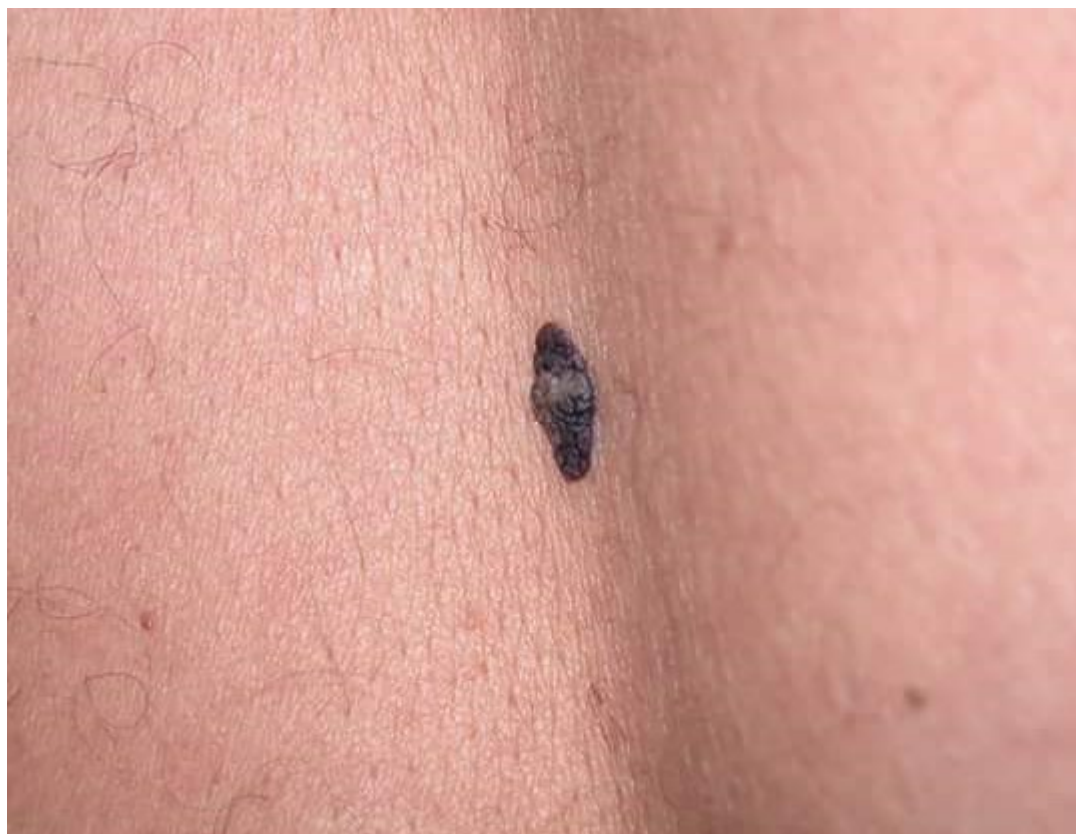

BCC



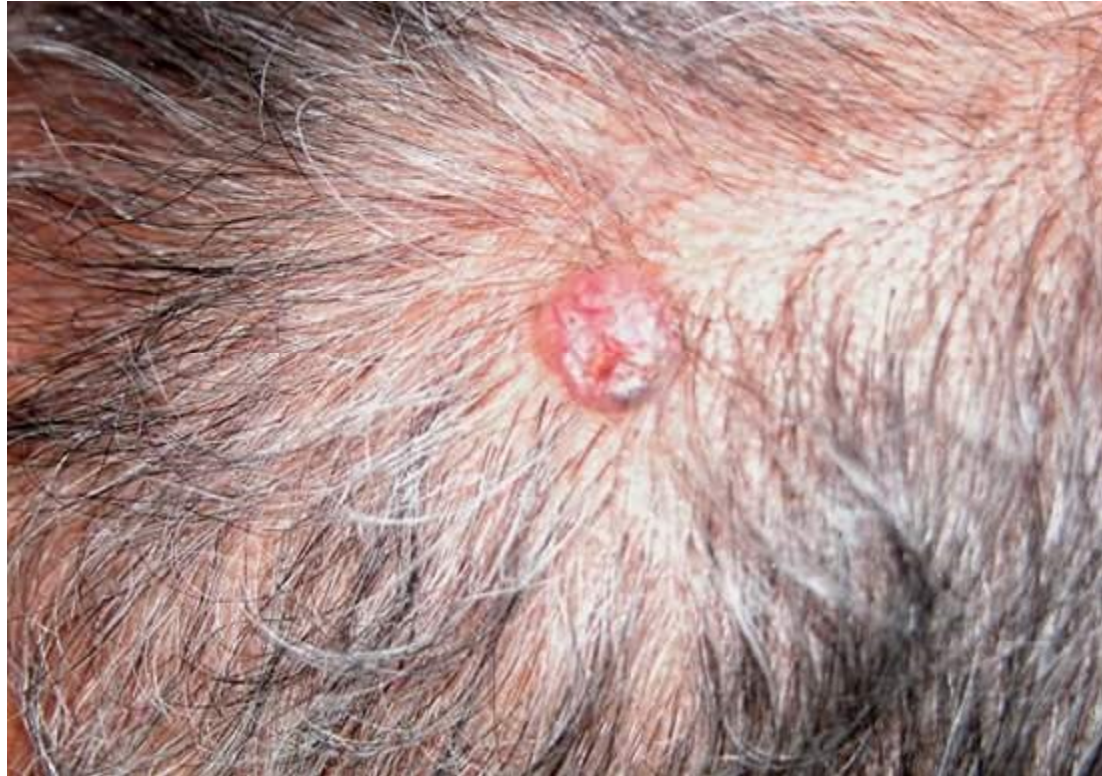

# Papulopastular rosacea

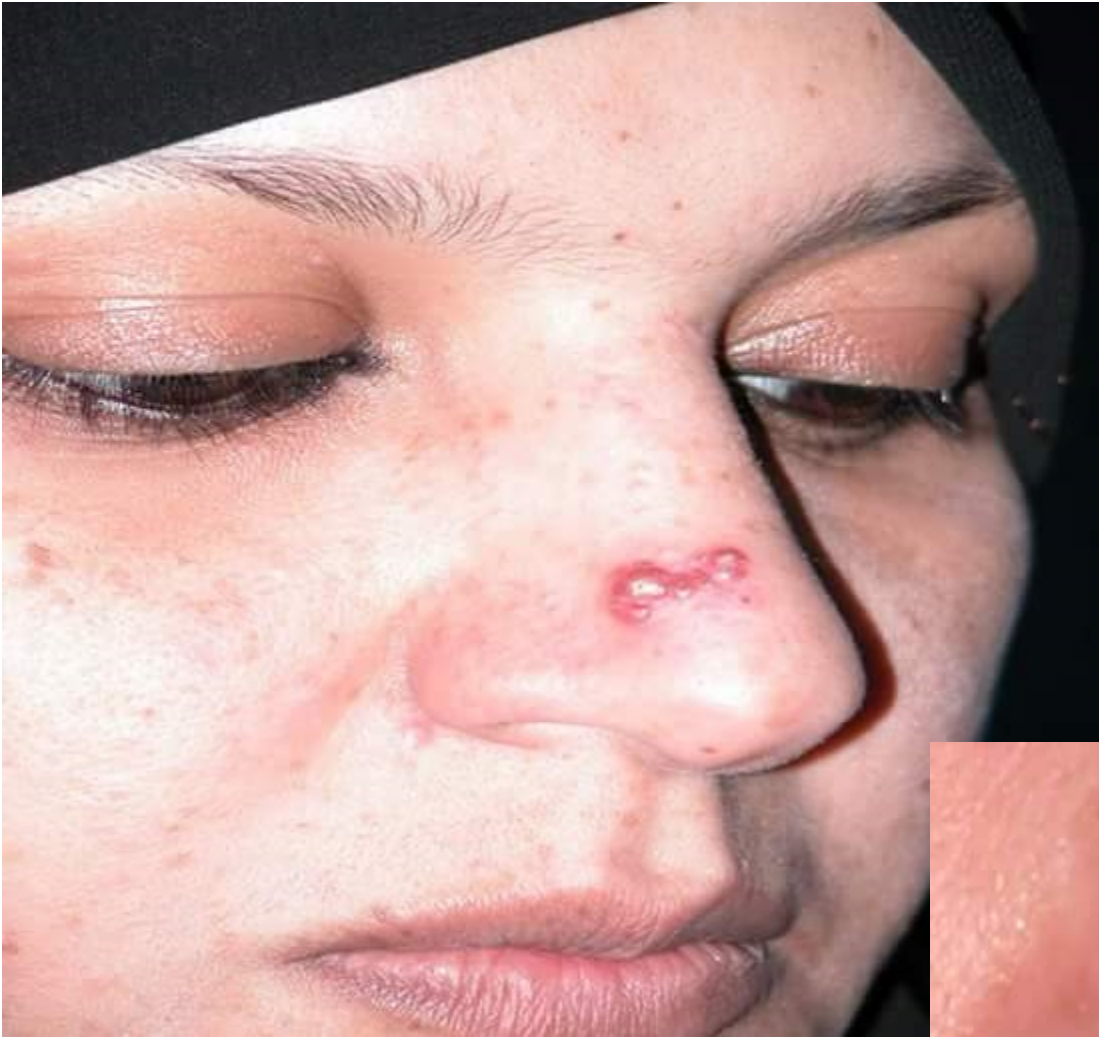

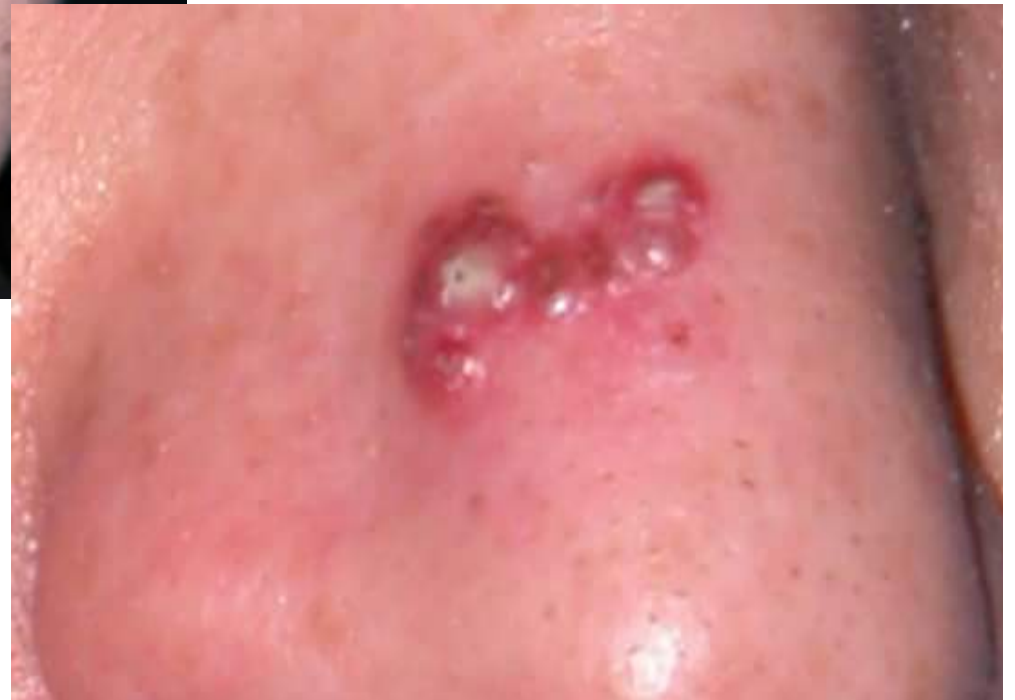

# Seborrheic keratosis



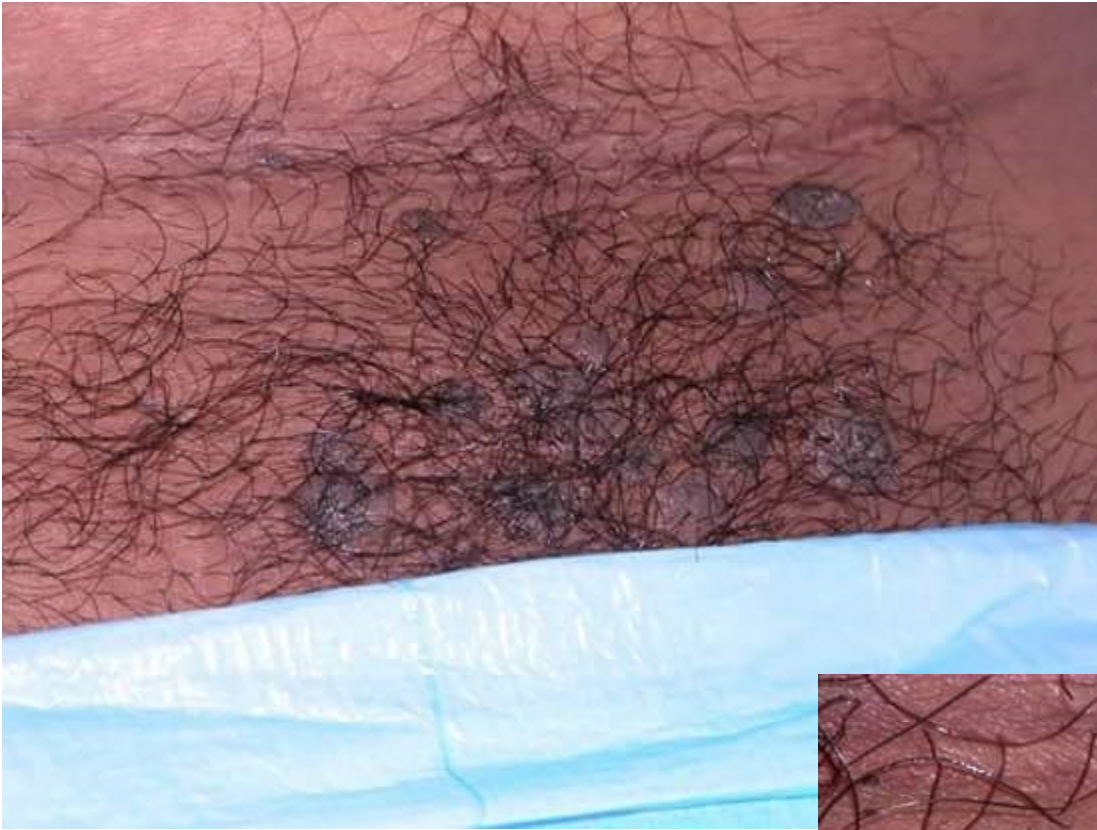

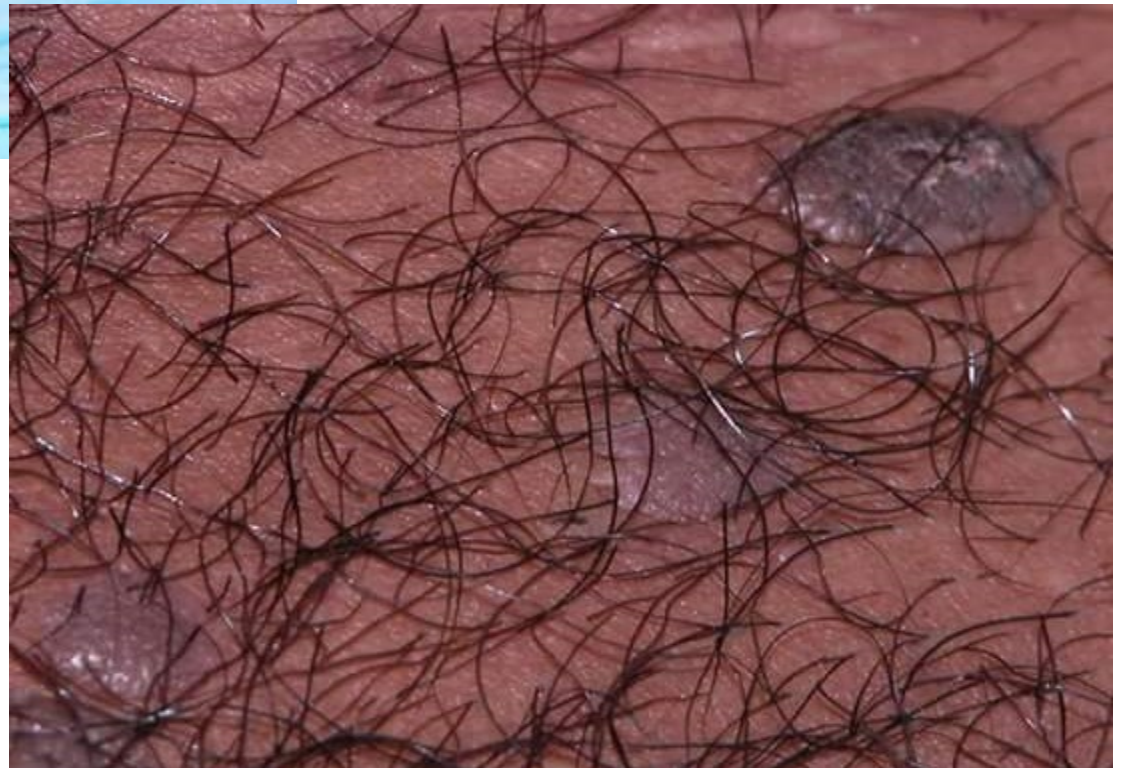

# Epidermal nevus





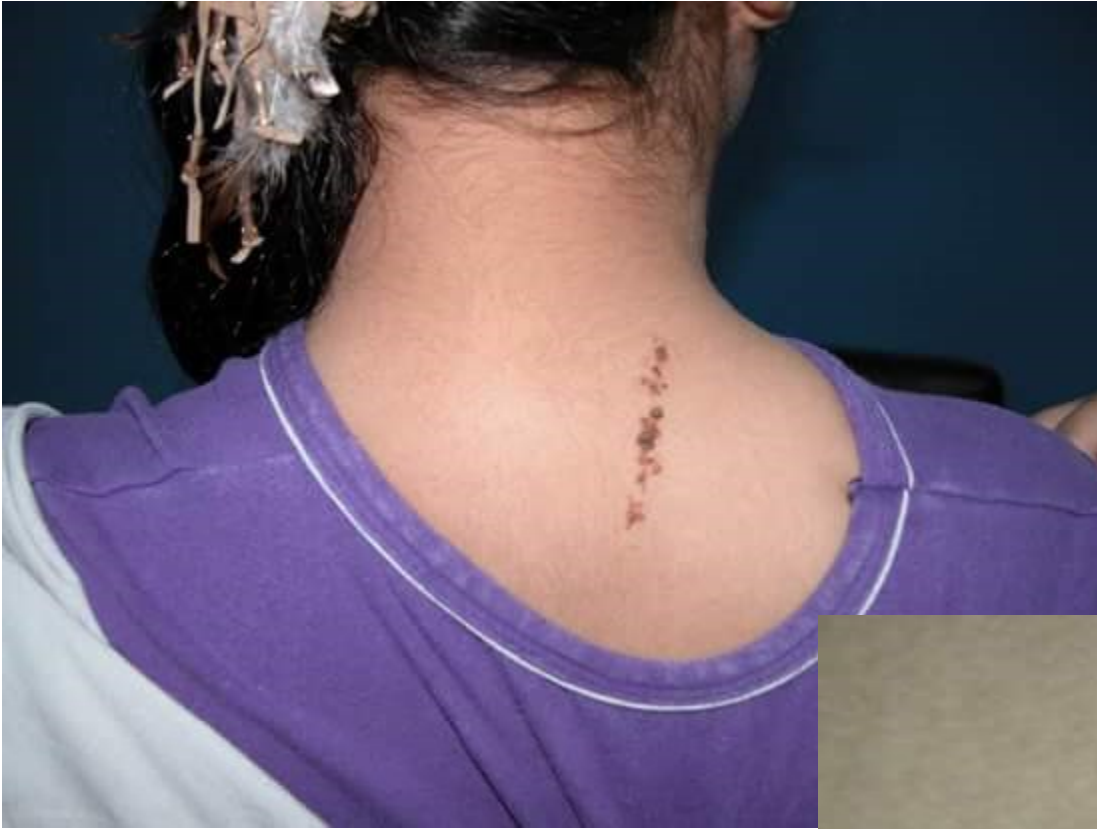

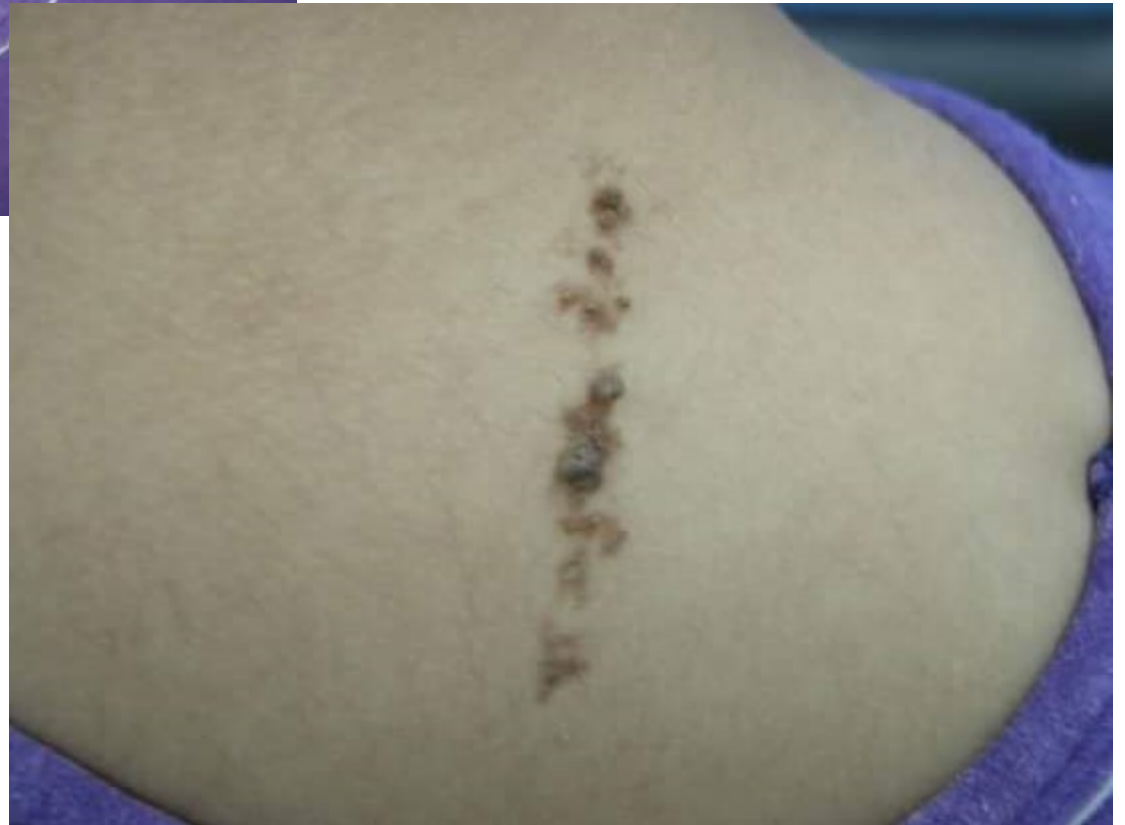

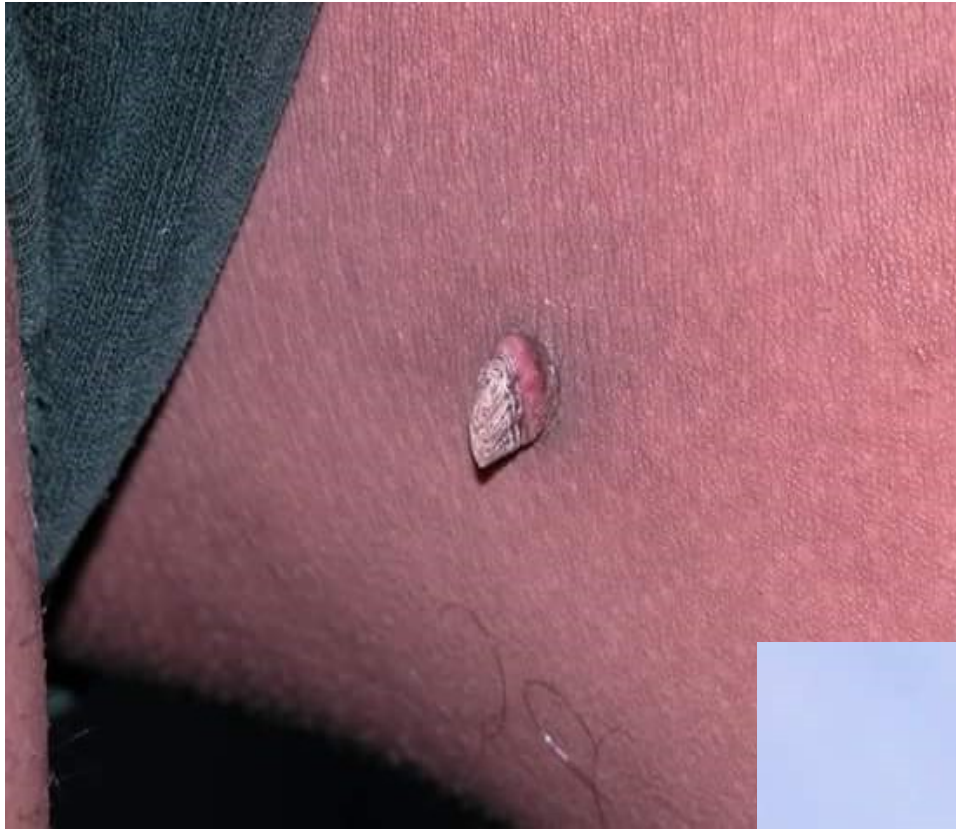

Cutaneous  
horn





# Superficial spreading BCC



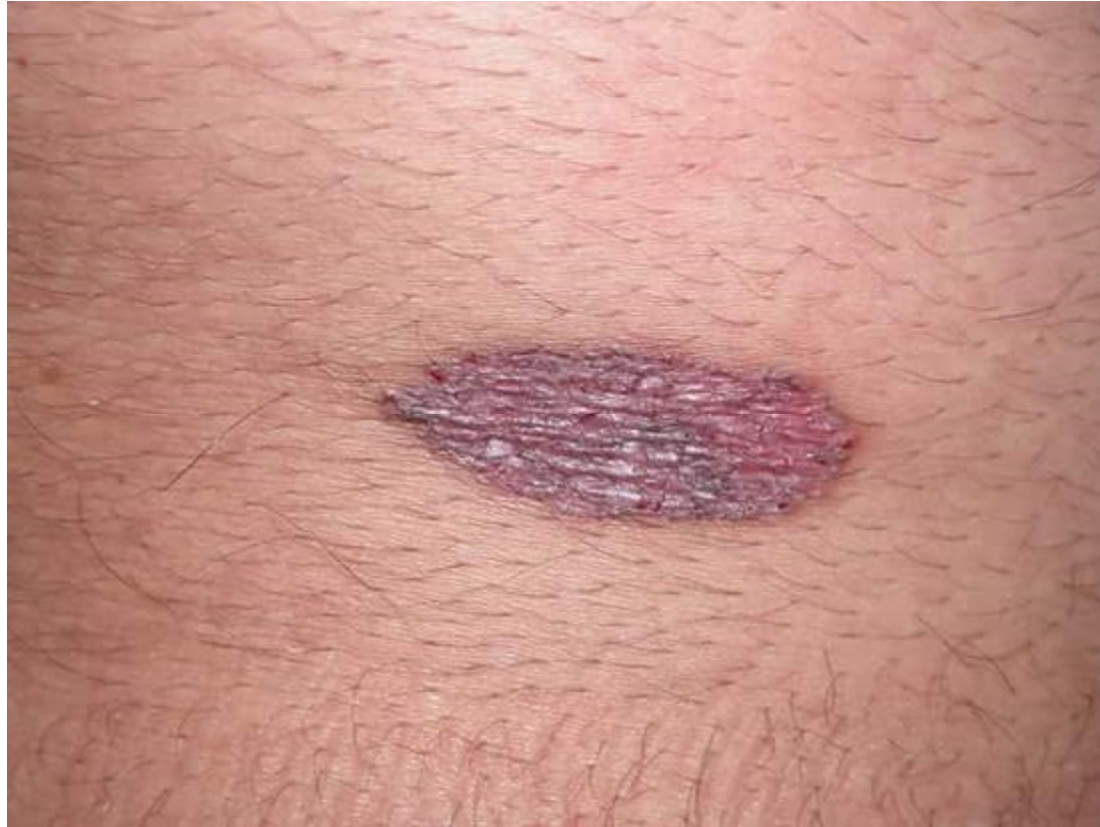

# Sebaceous nevus



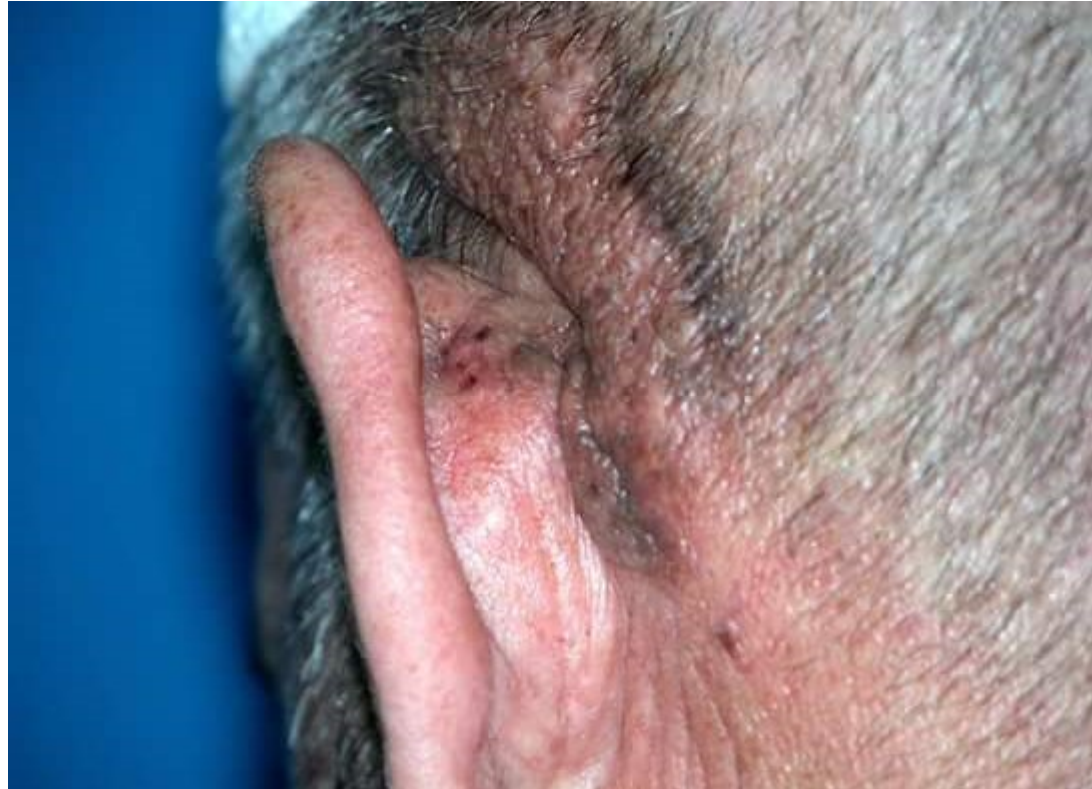

# Nevus unius lateris







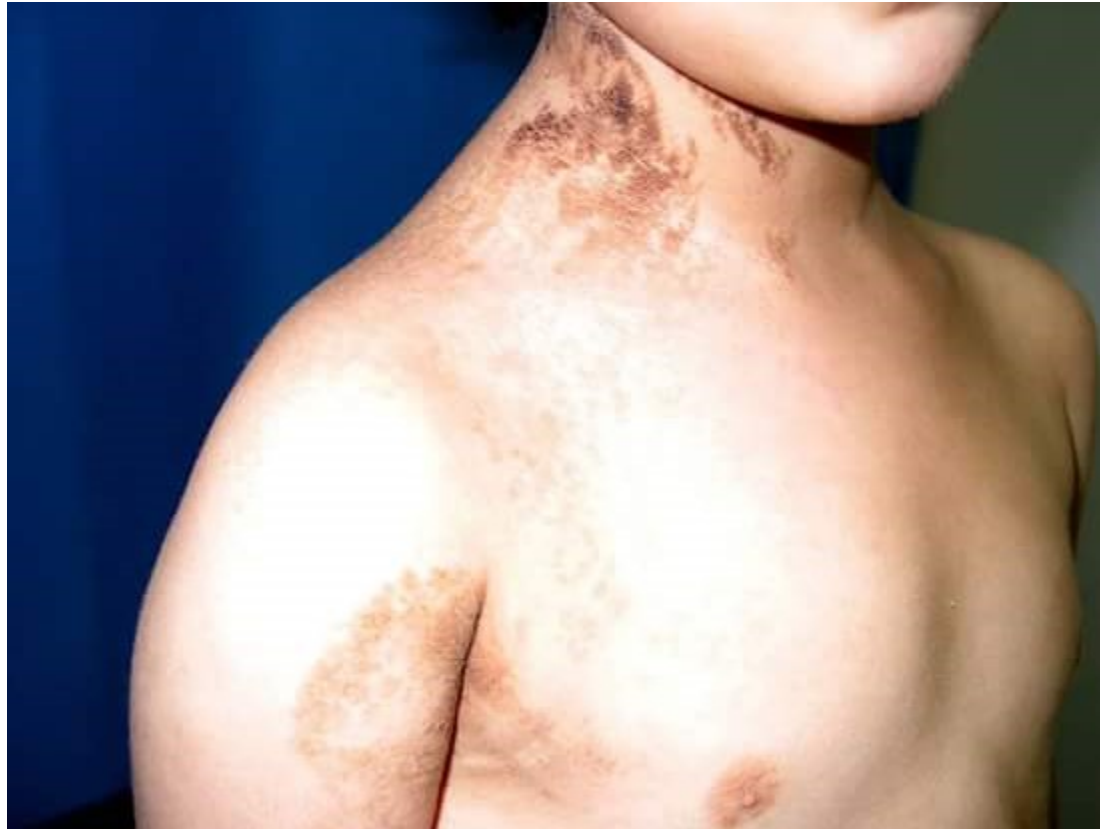

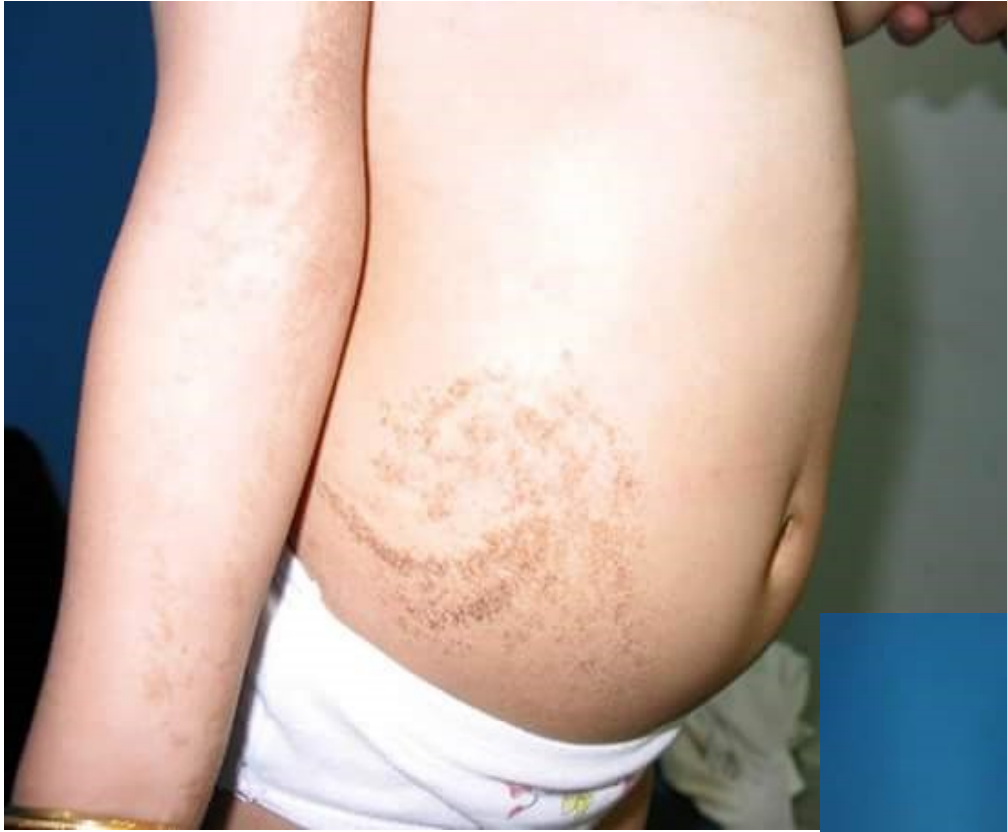

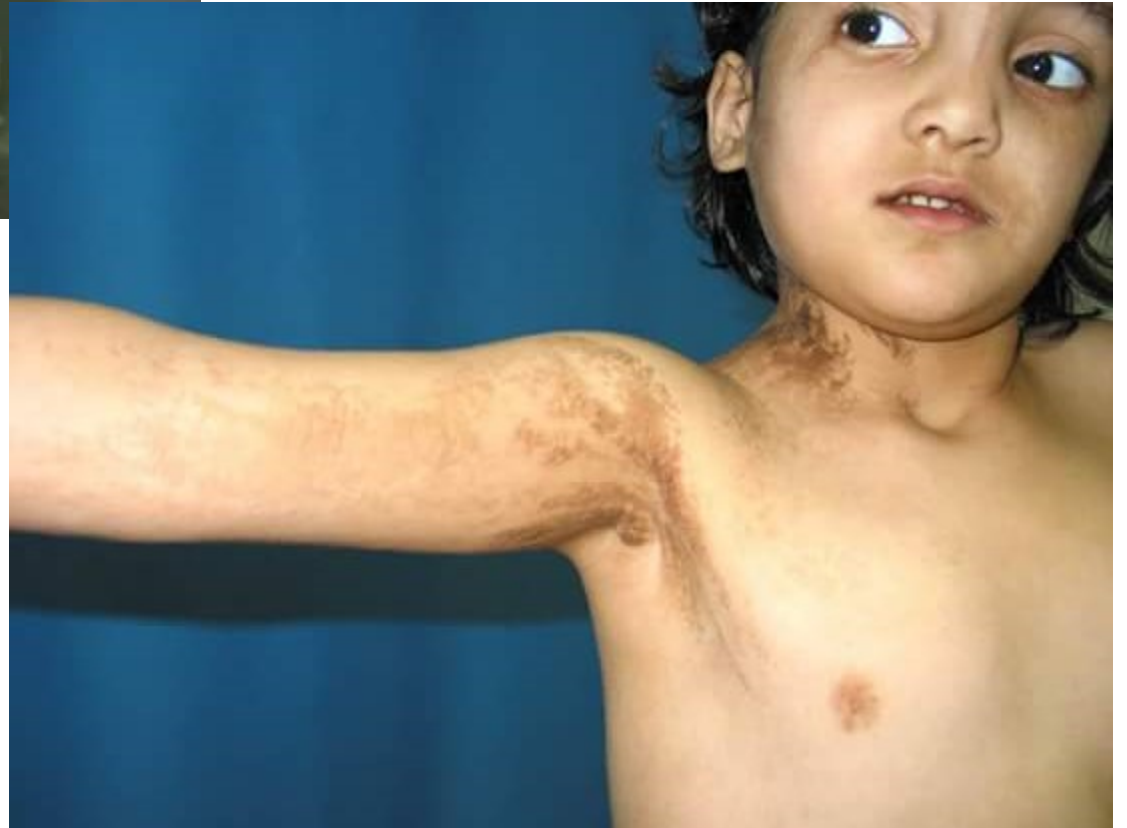

MF









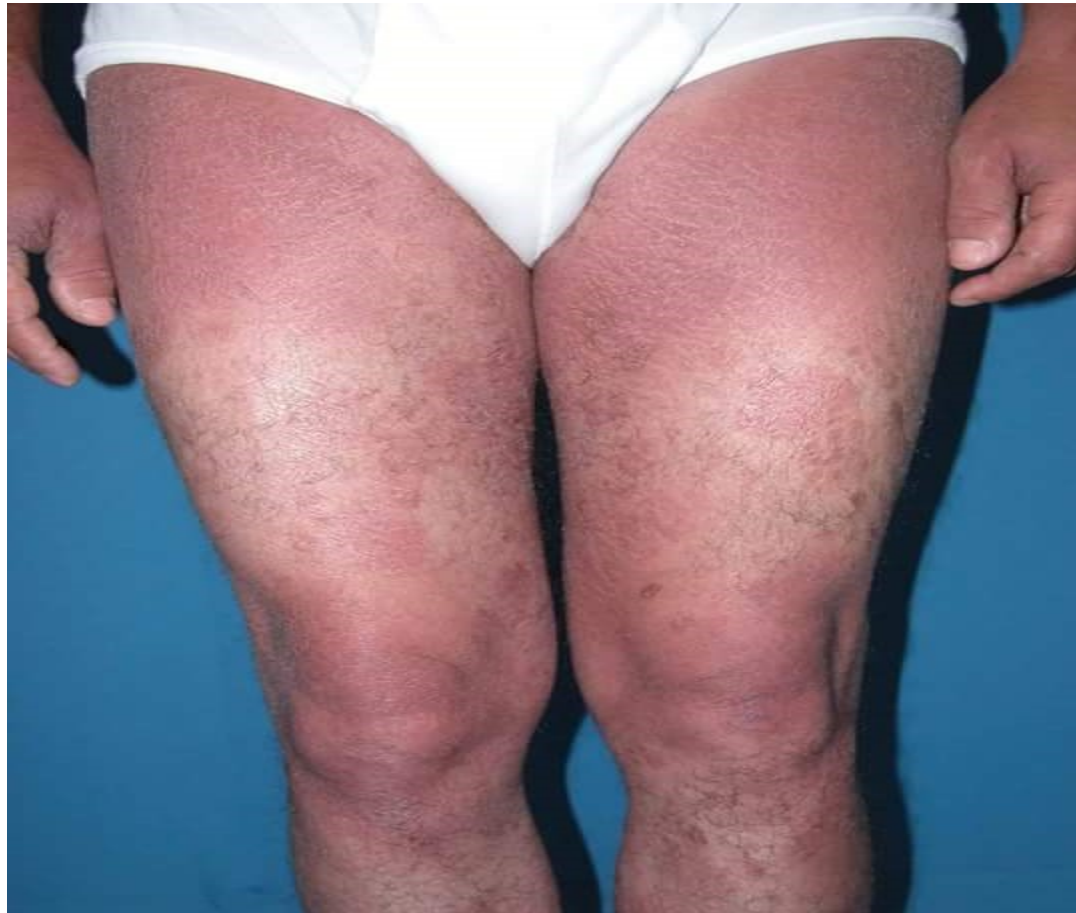

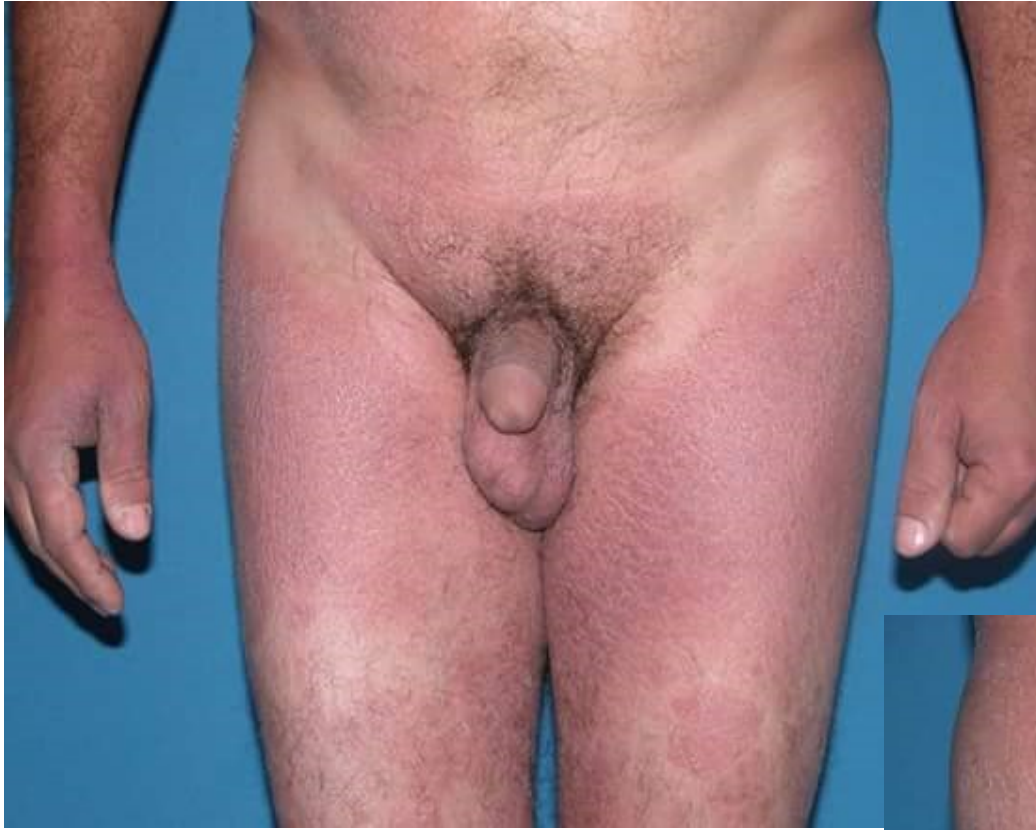

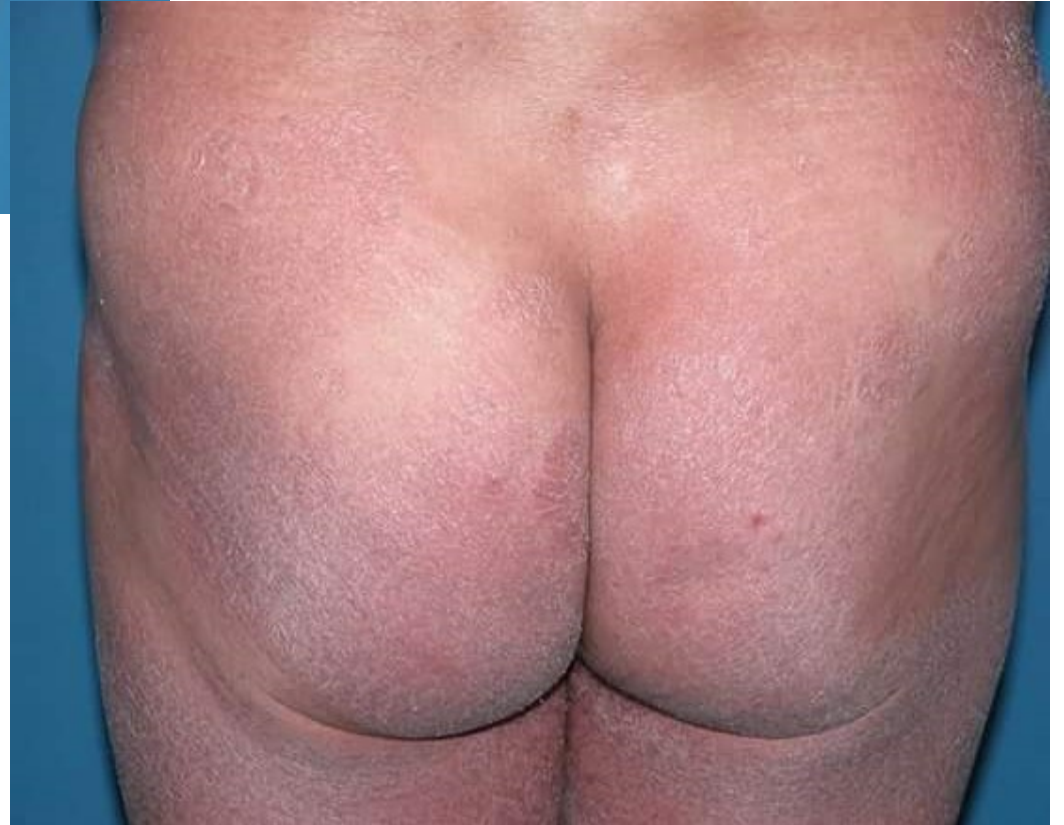

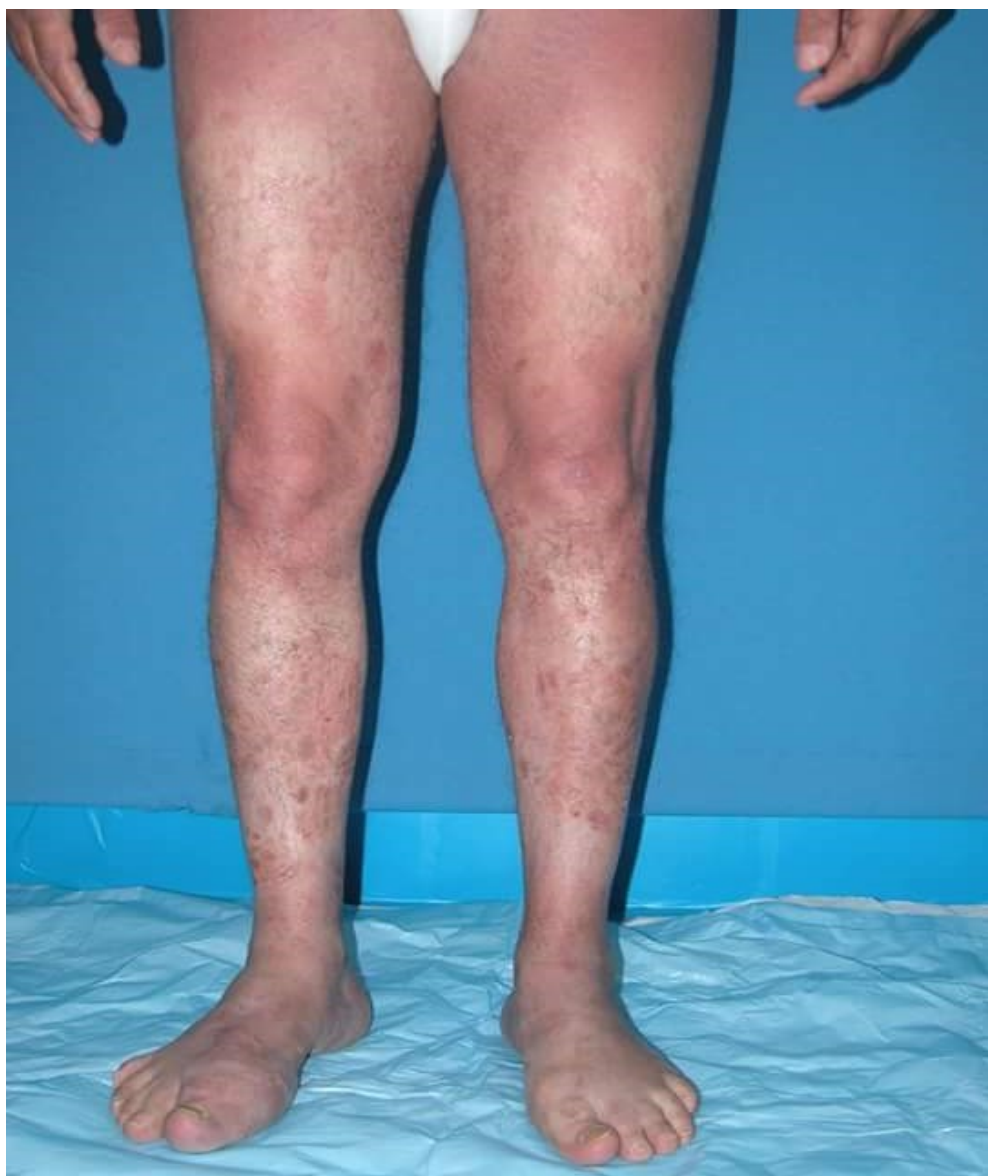

## Radiodermatitis (premalignant)





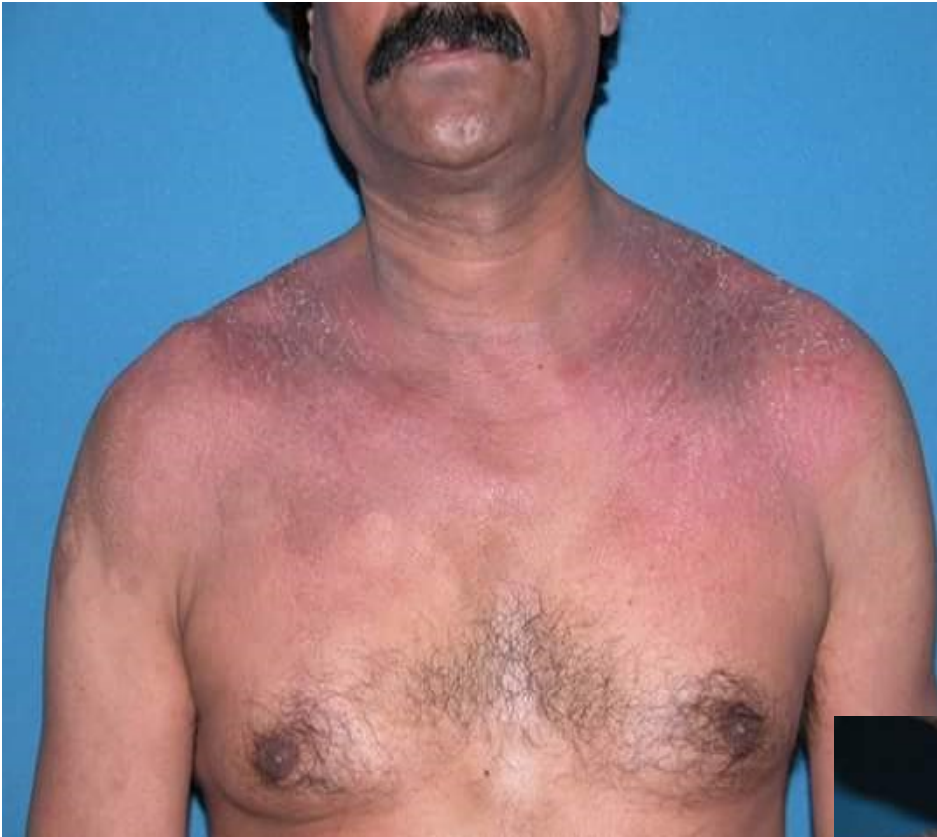

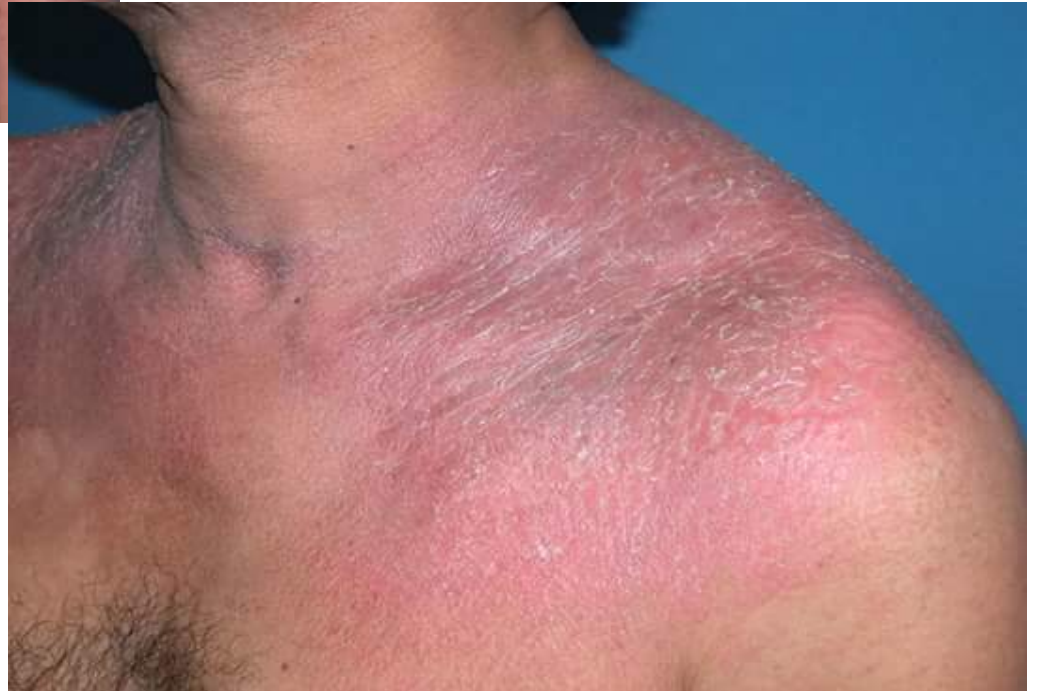

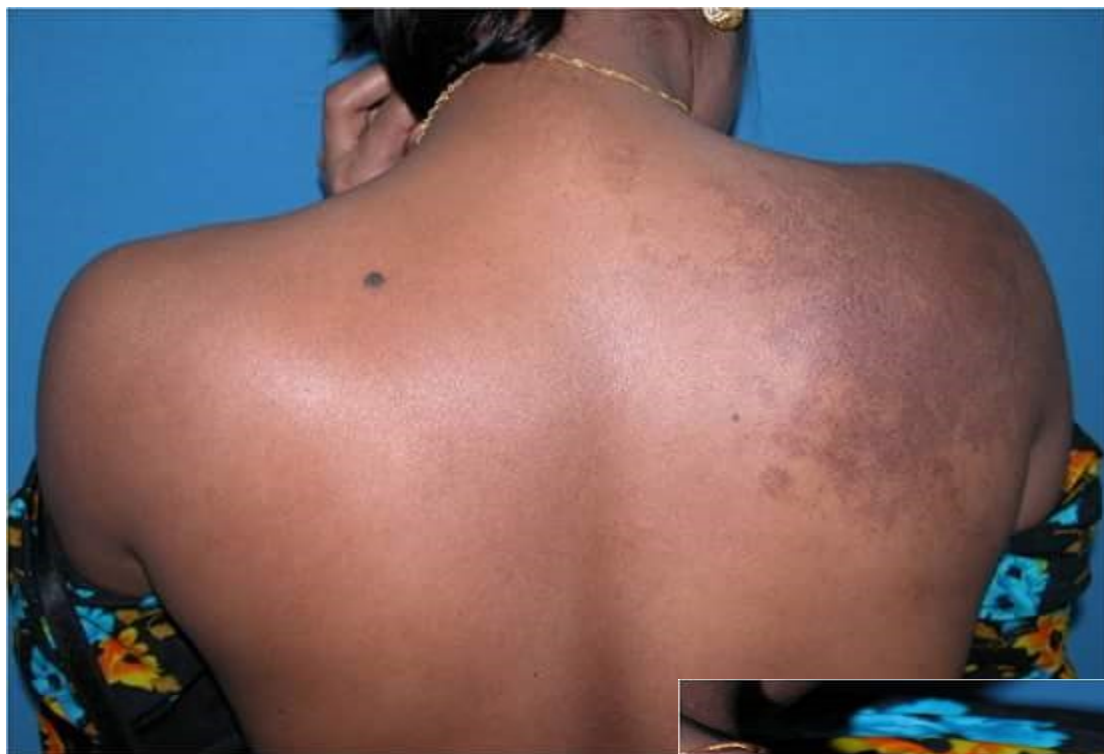

Becker's  
melanosis

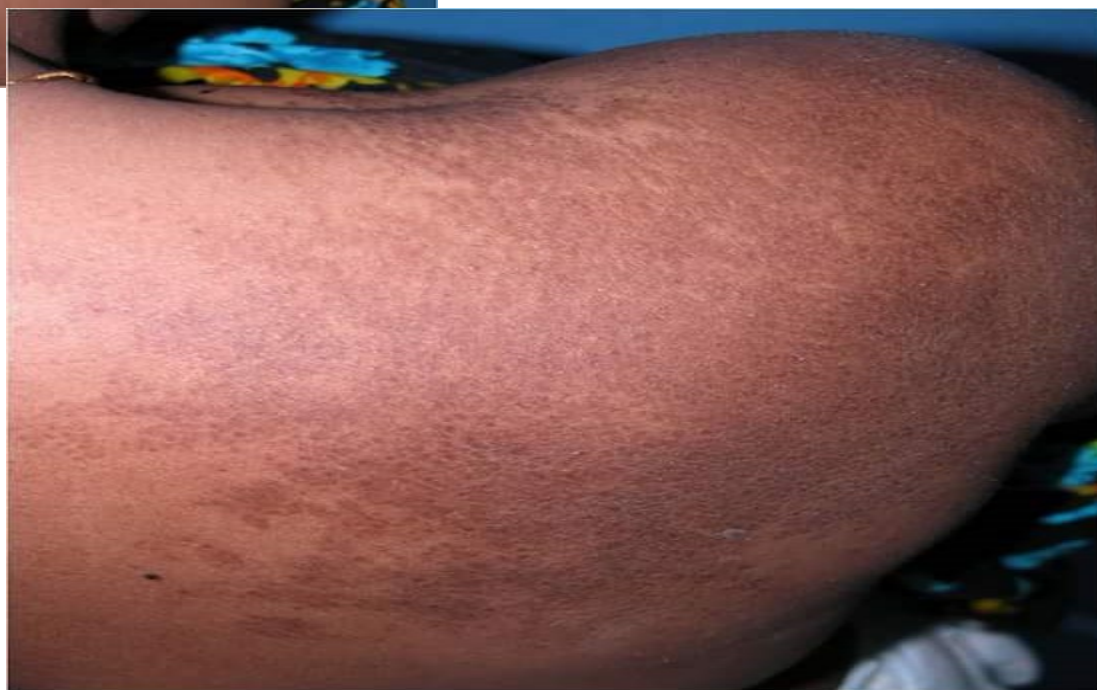

# Steatocytoma multiplex



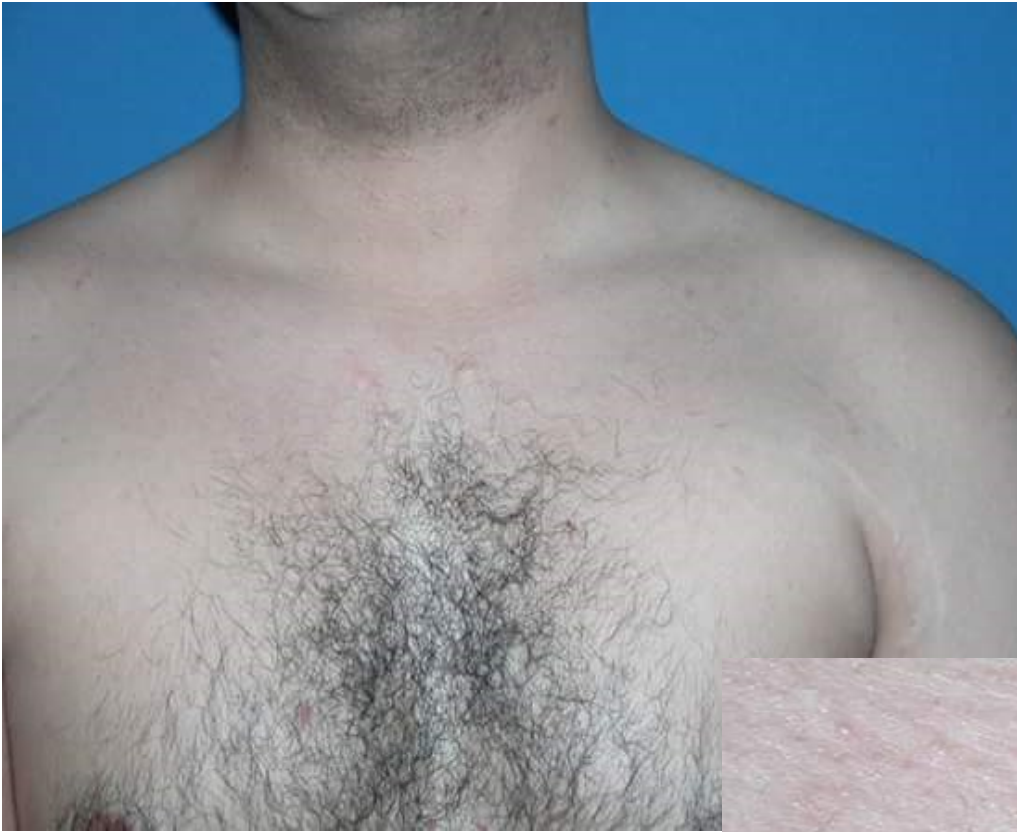

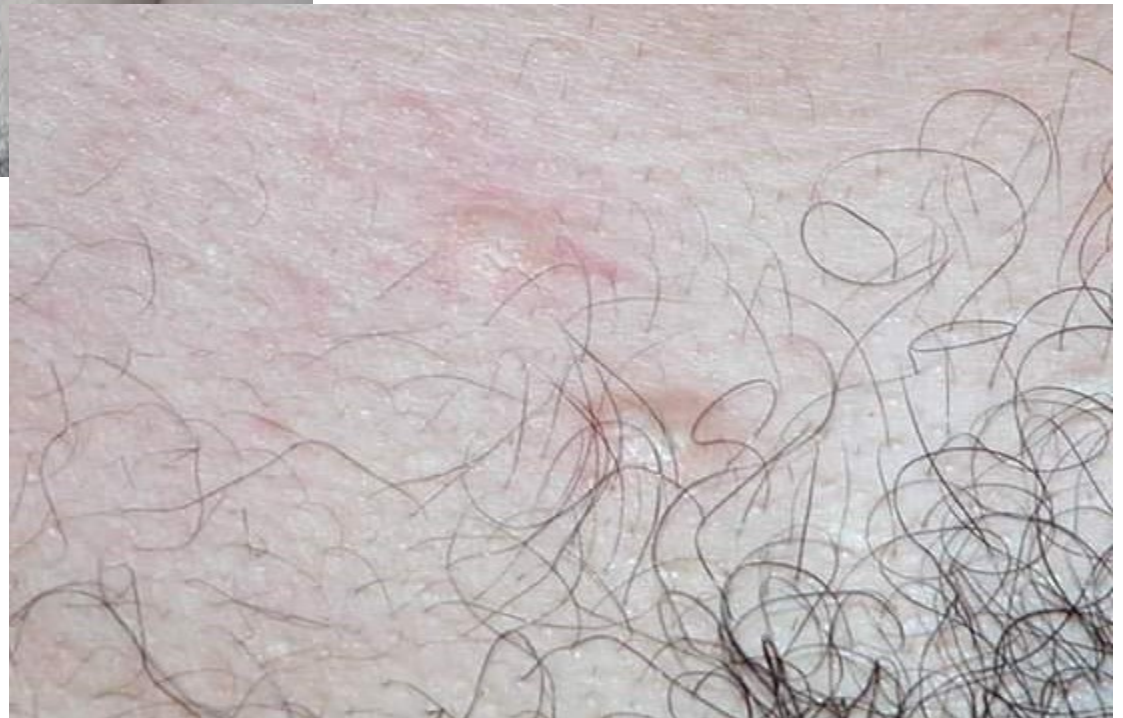

# Sebaceous nevus



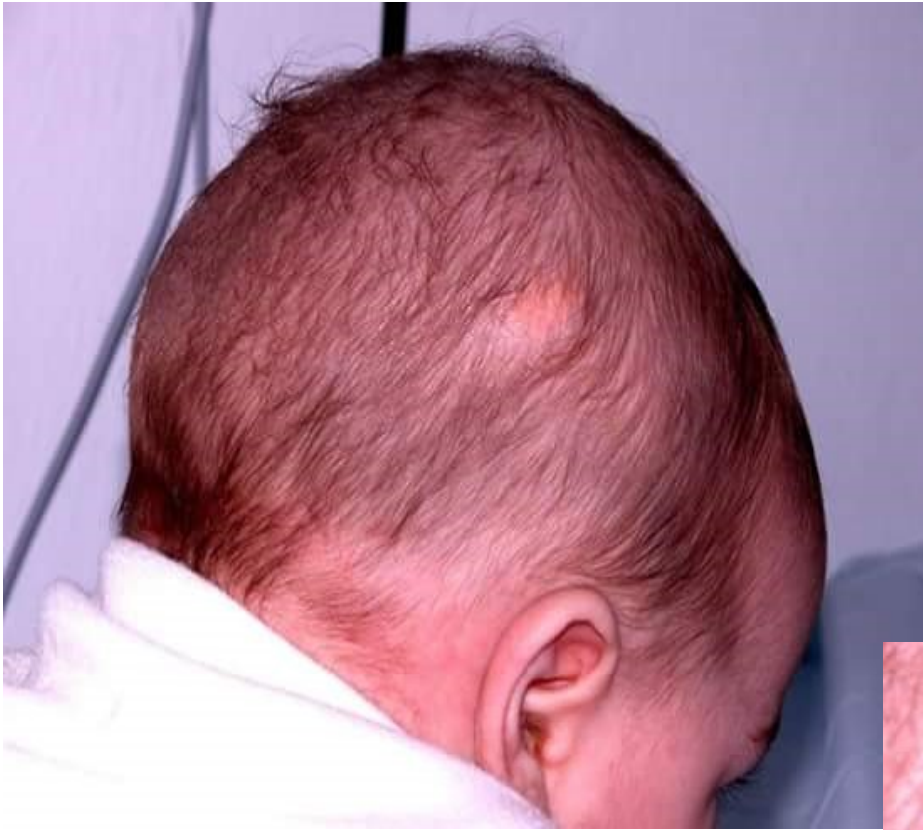

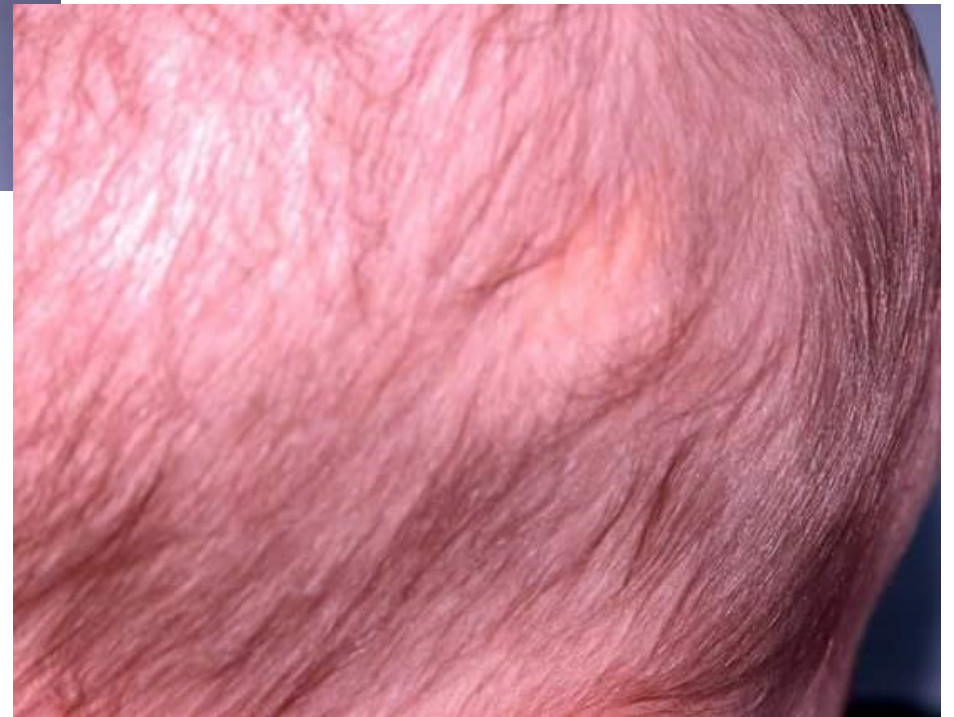

MF







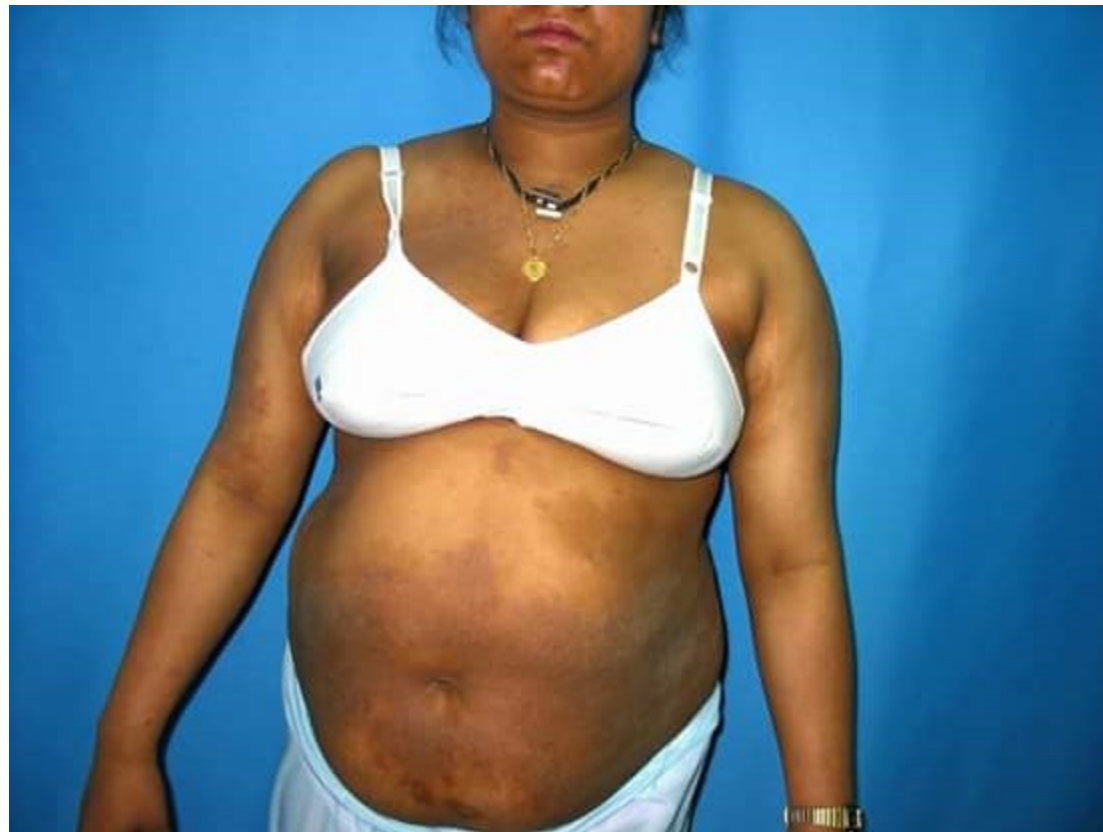

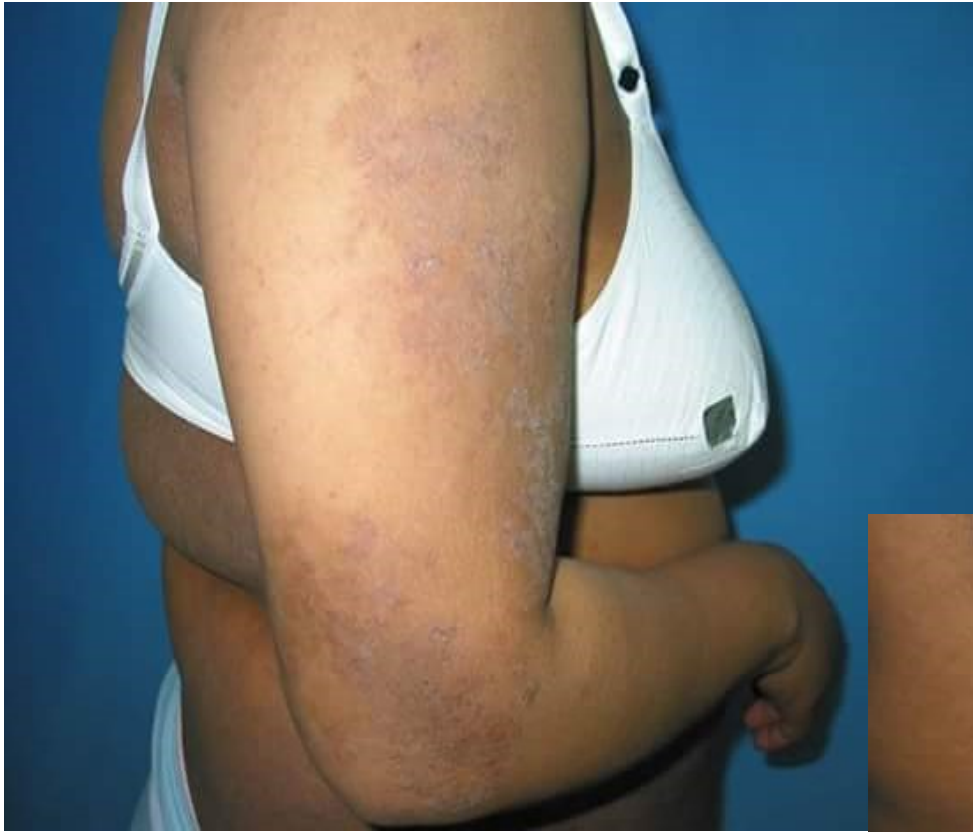

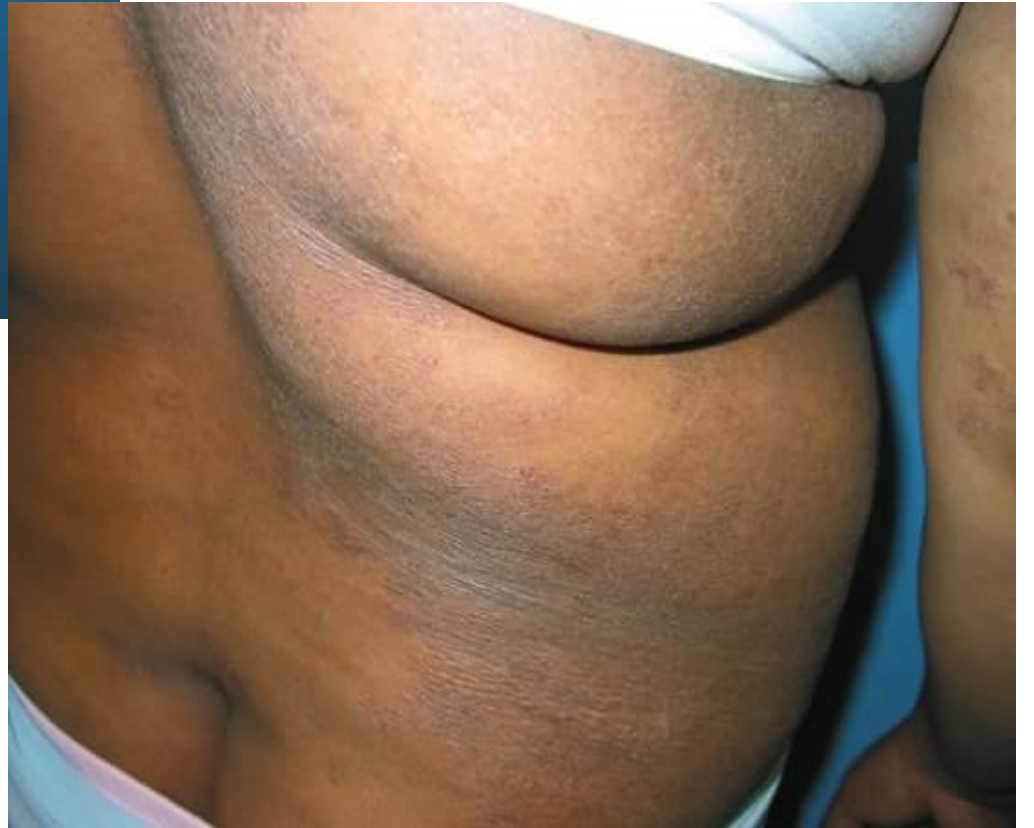

BCC



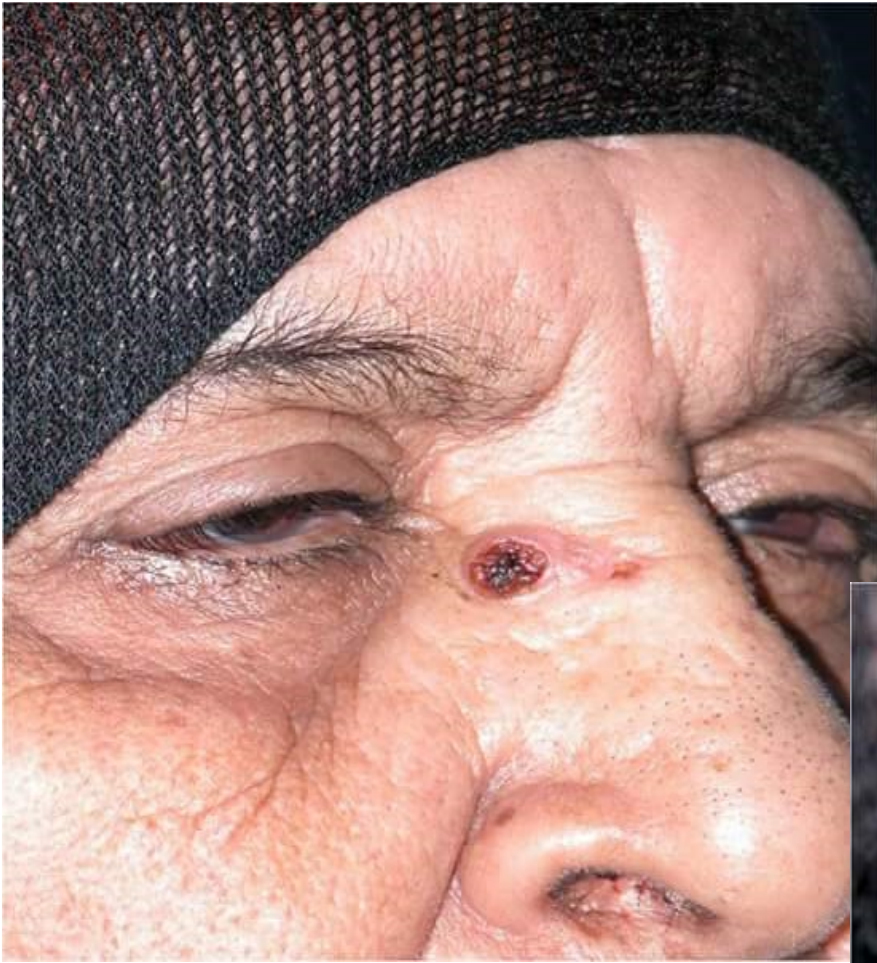

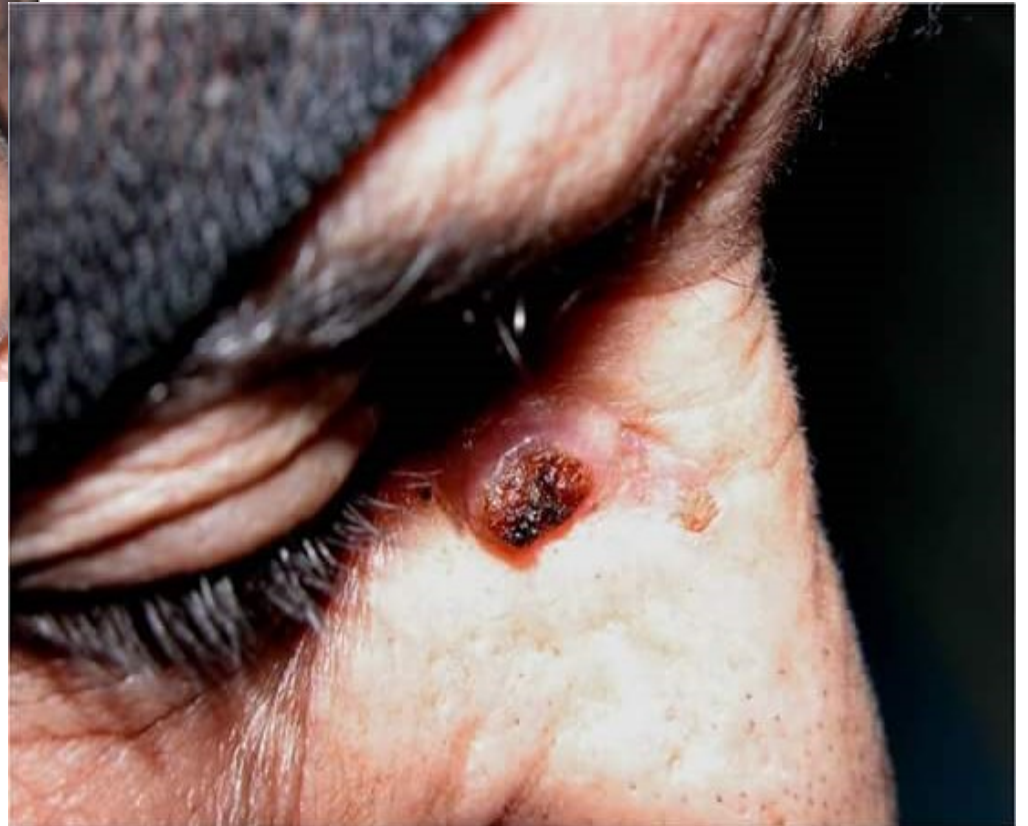

MF







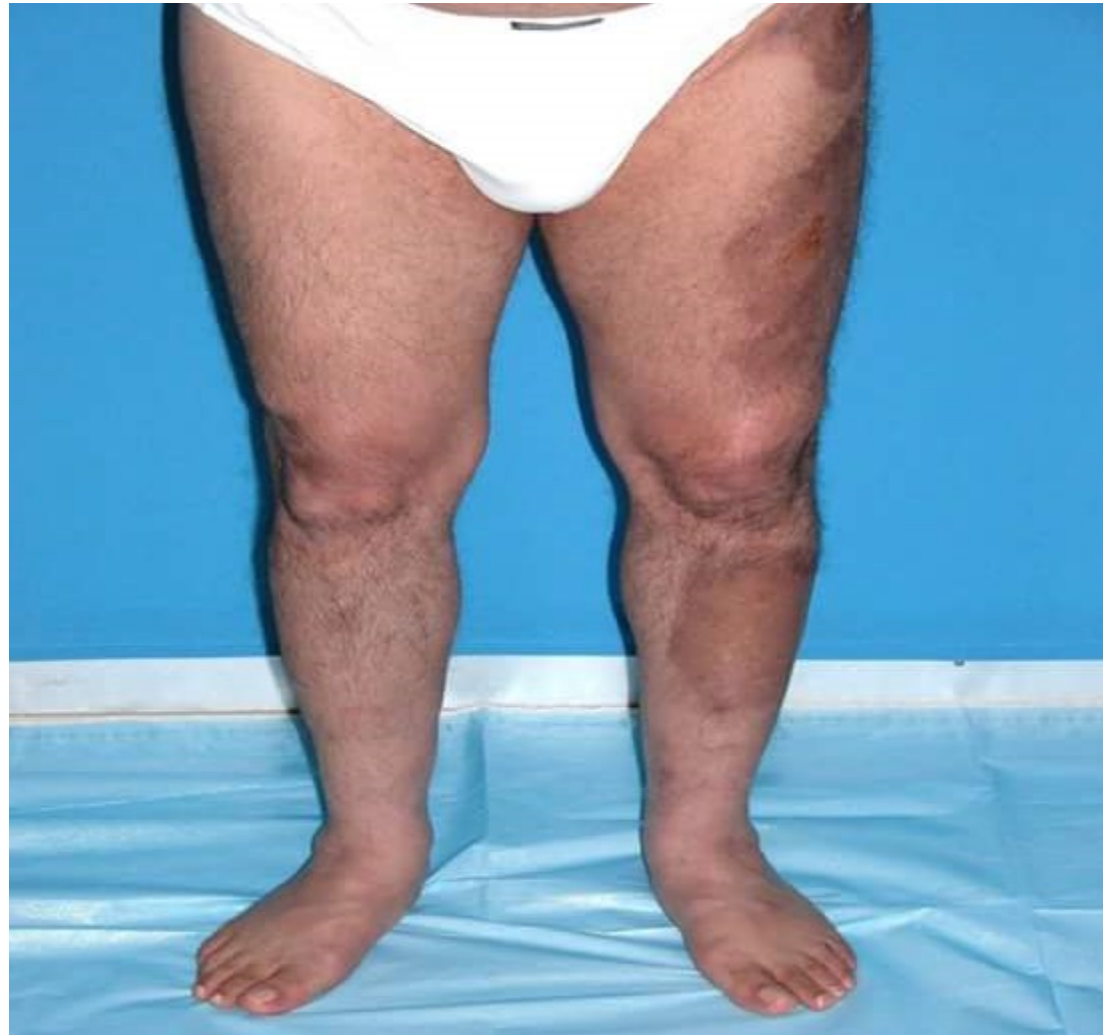

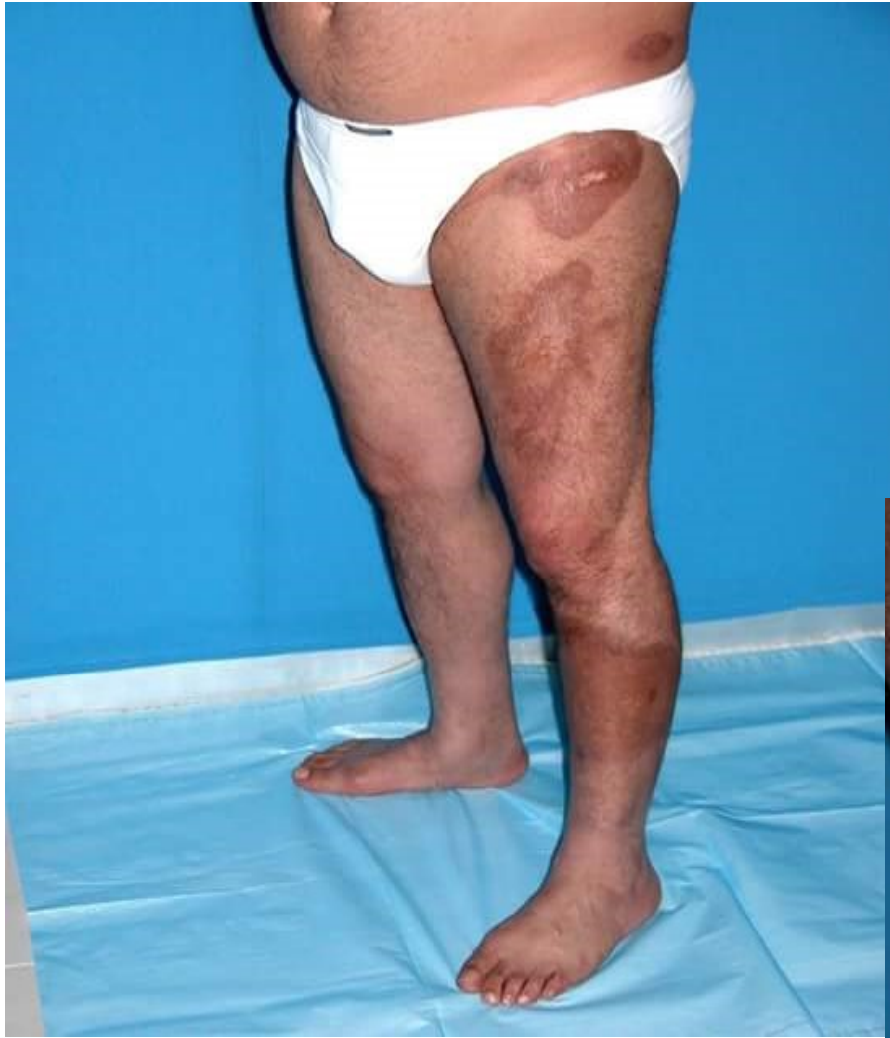

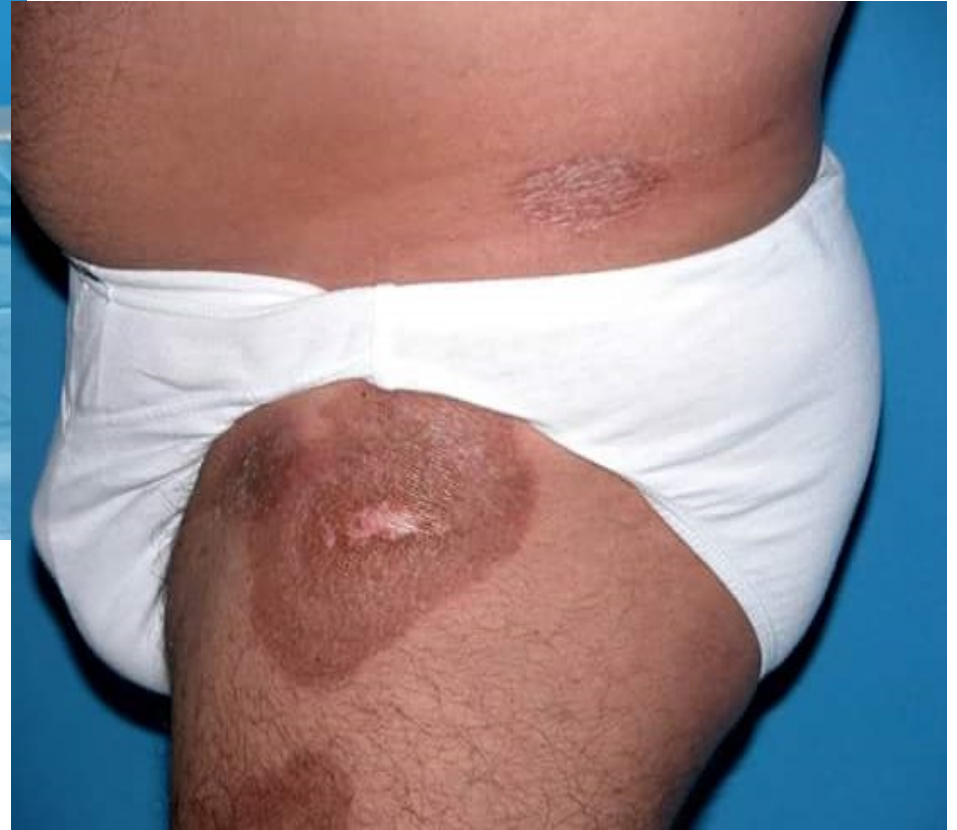

## Pagetoid reticulosis (variant of MF)





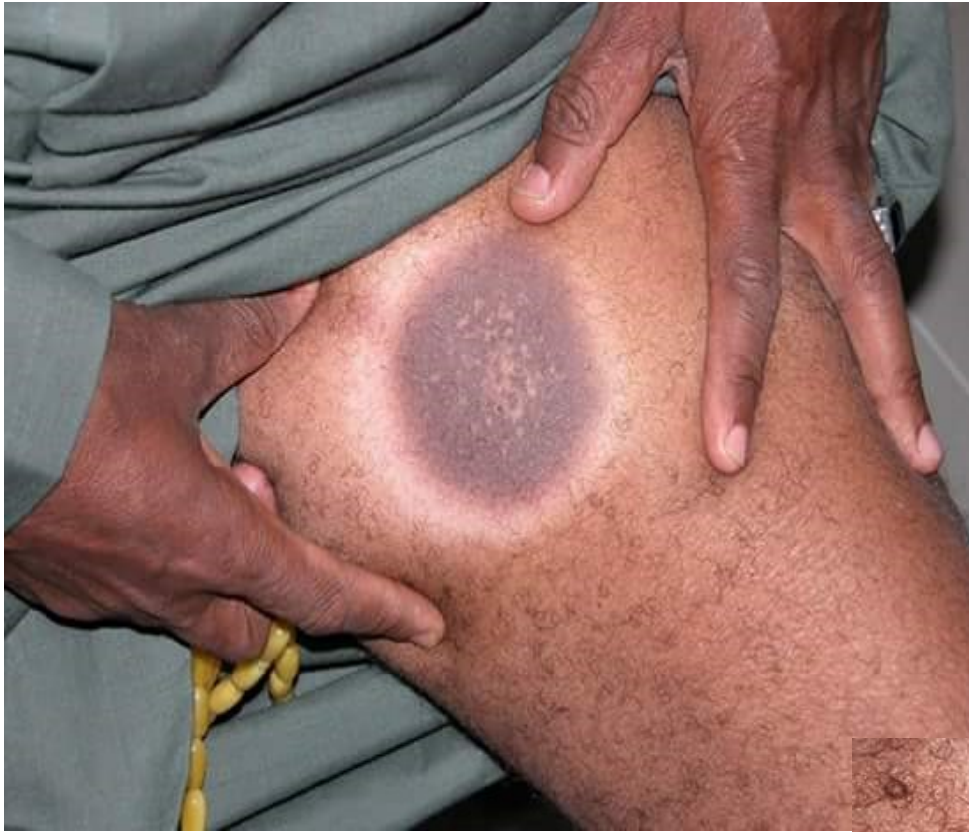

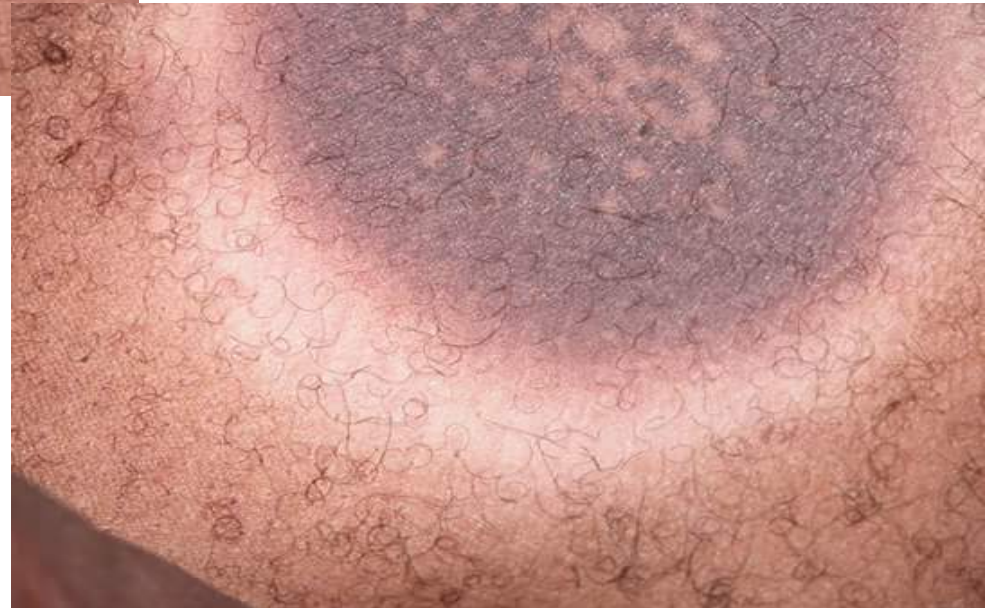

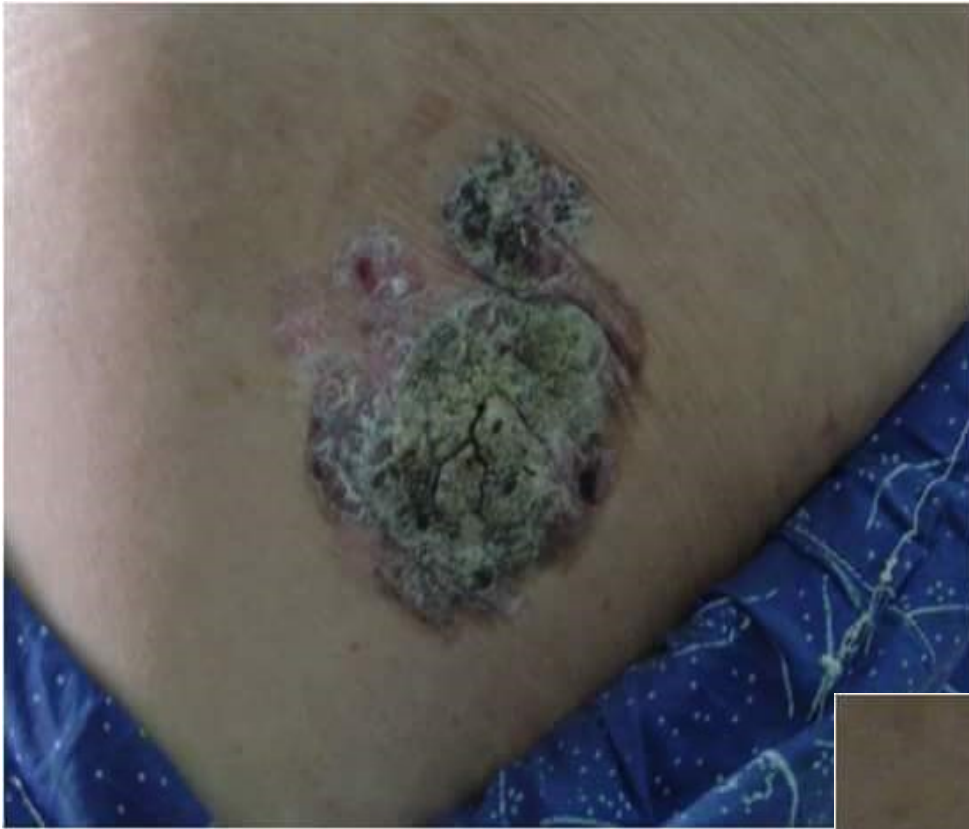

Crusted  
bowen's  
disease





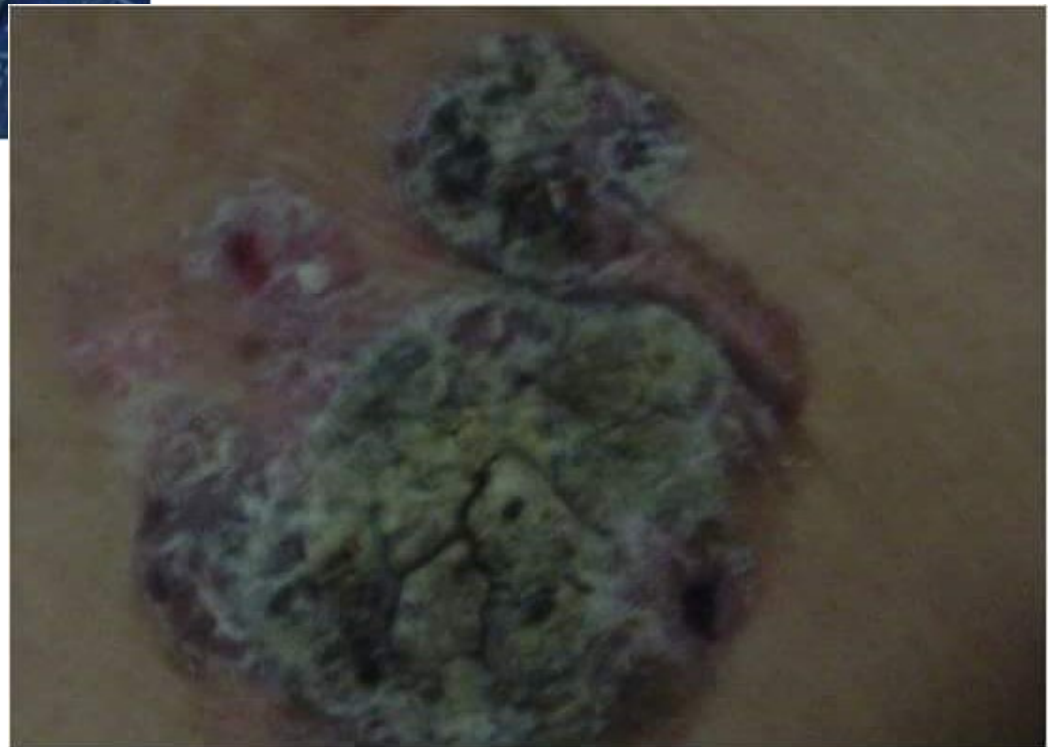

dermatofibroma





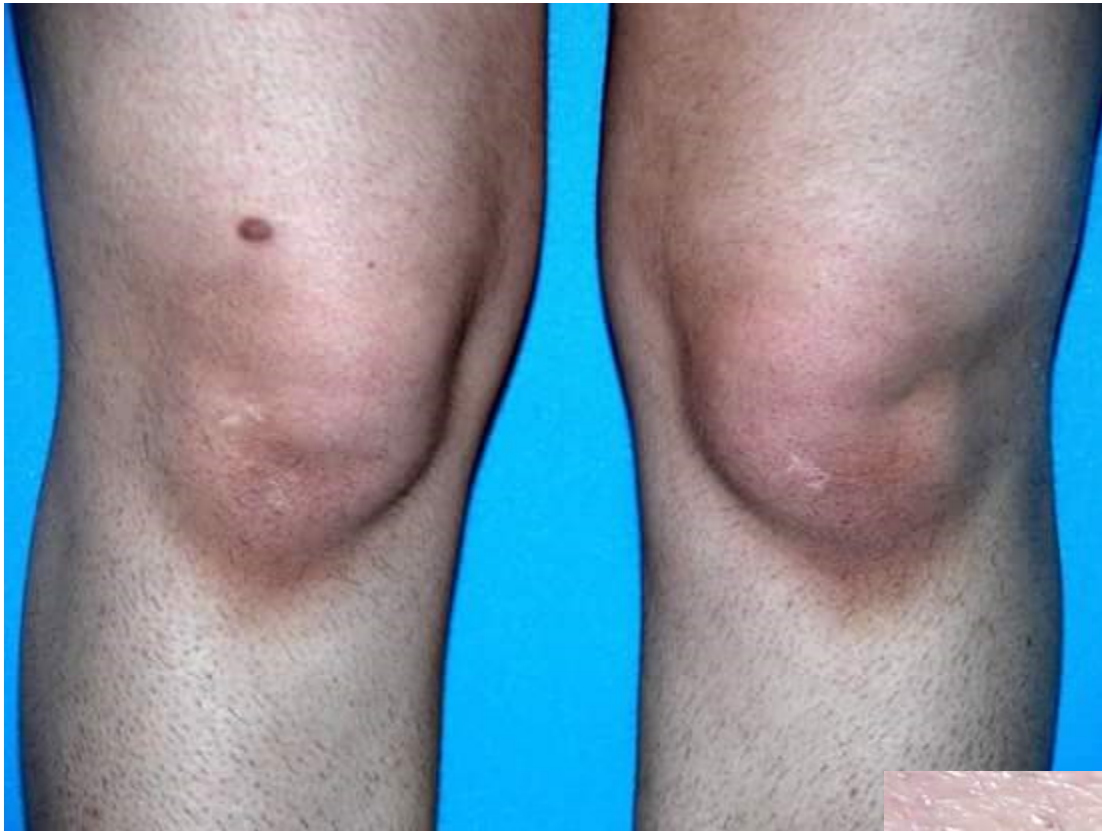

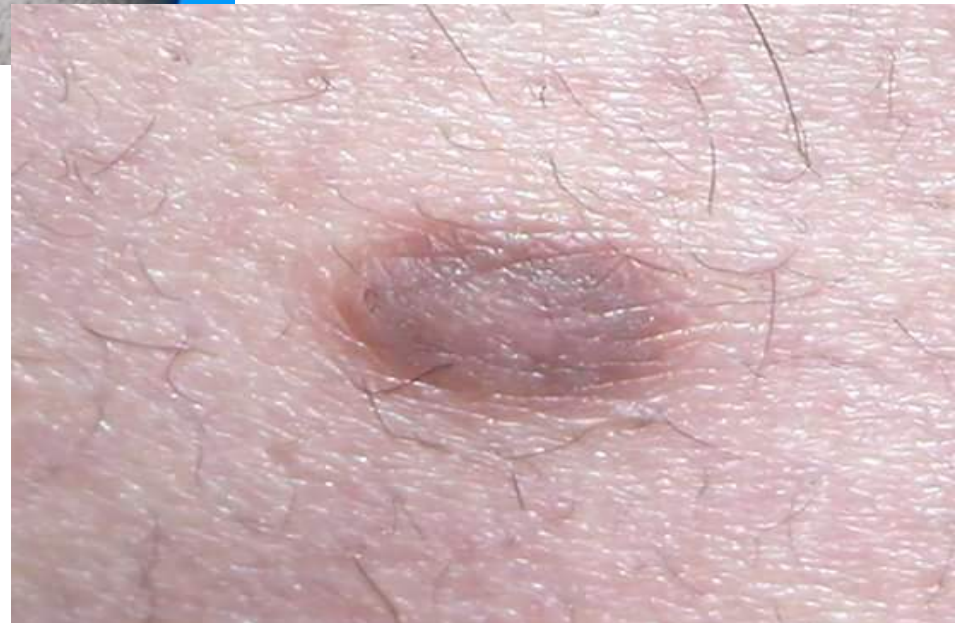

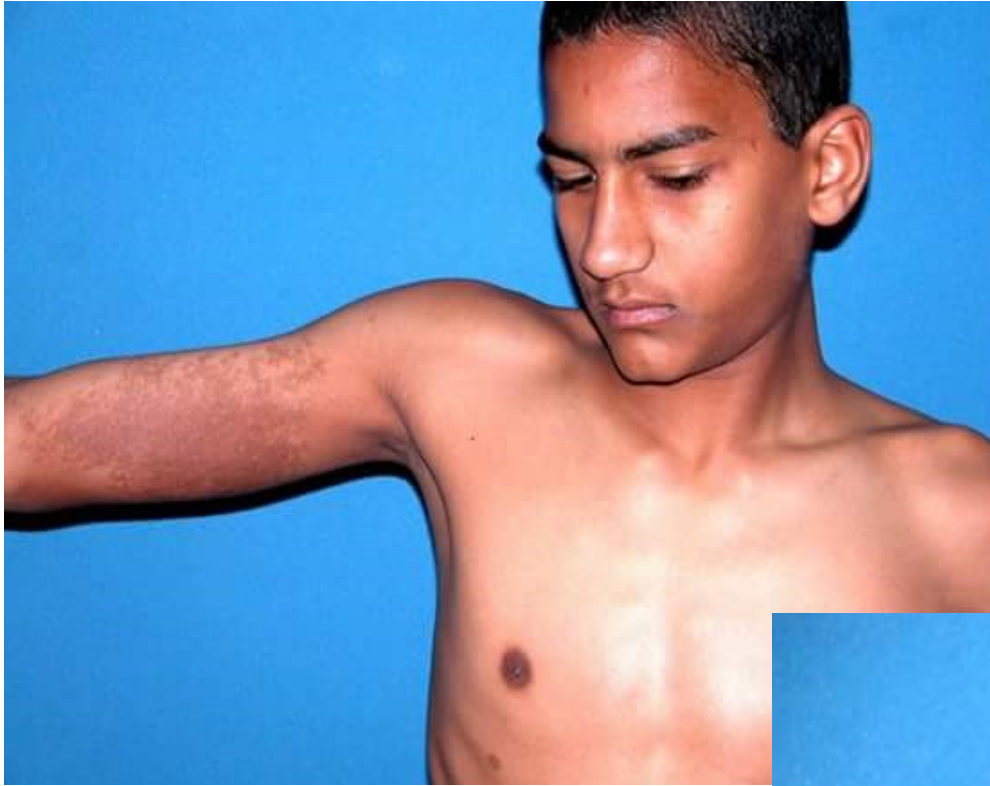

Becker's  
melanosis





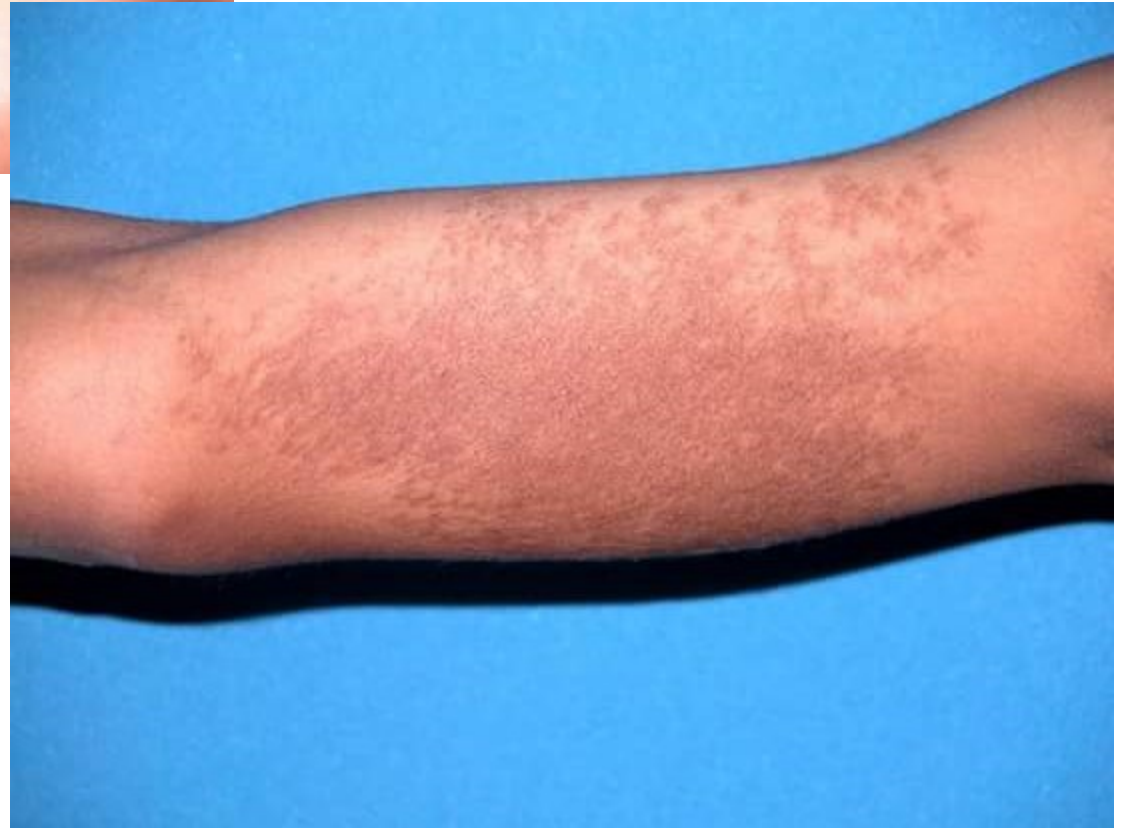

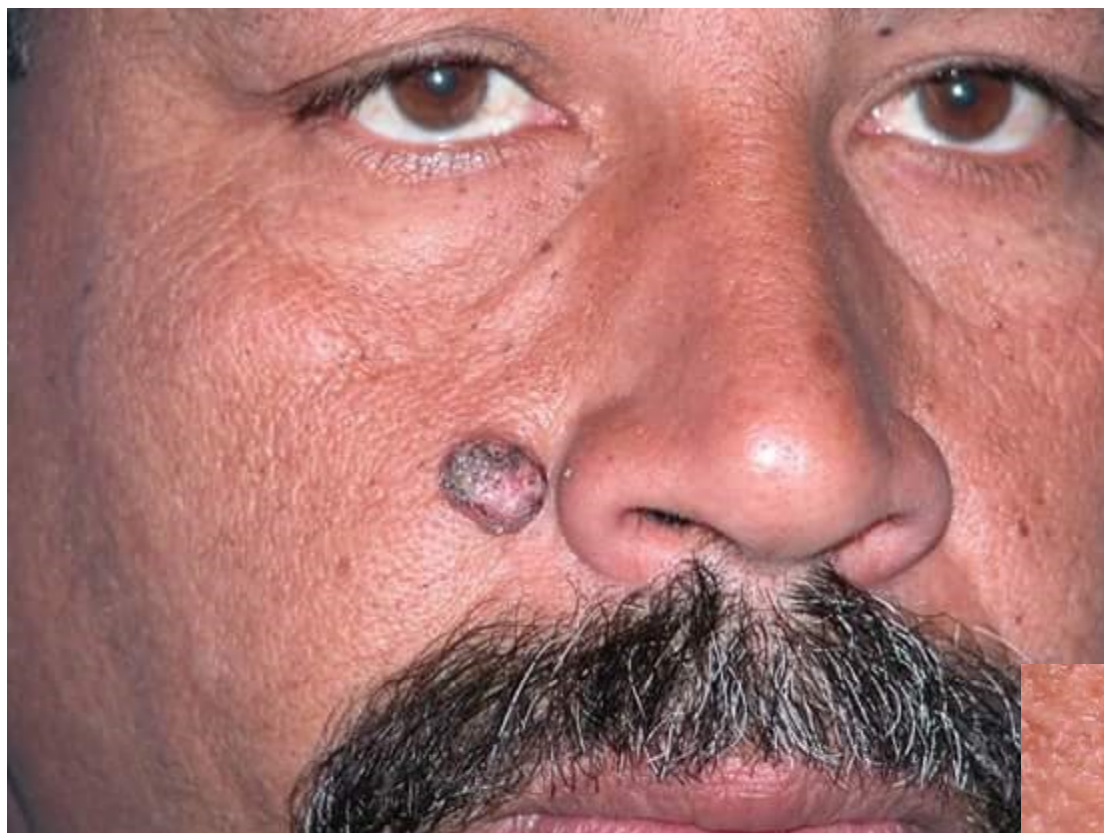

keratoacanthoma





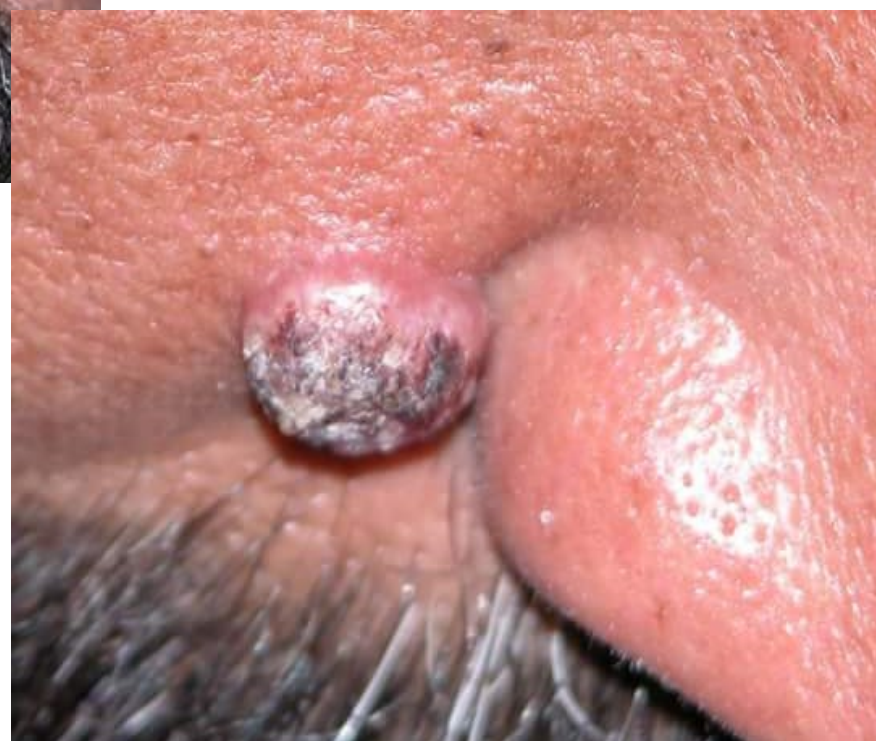

# Sebaceous nevus





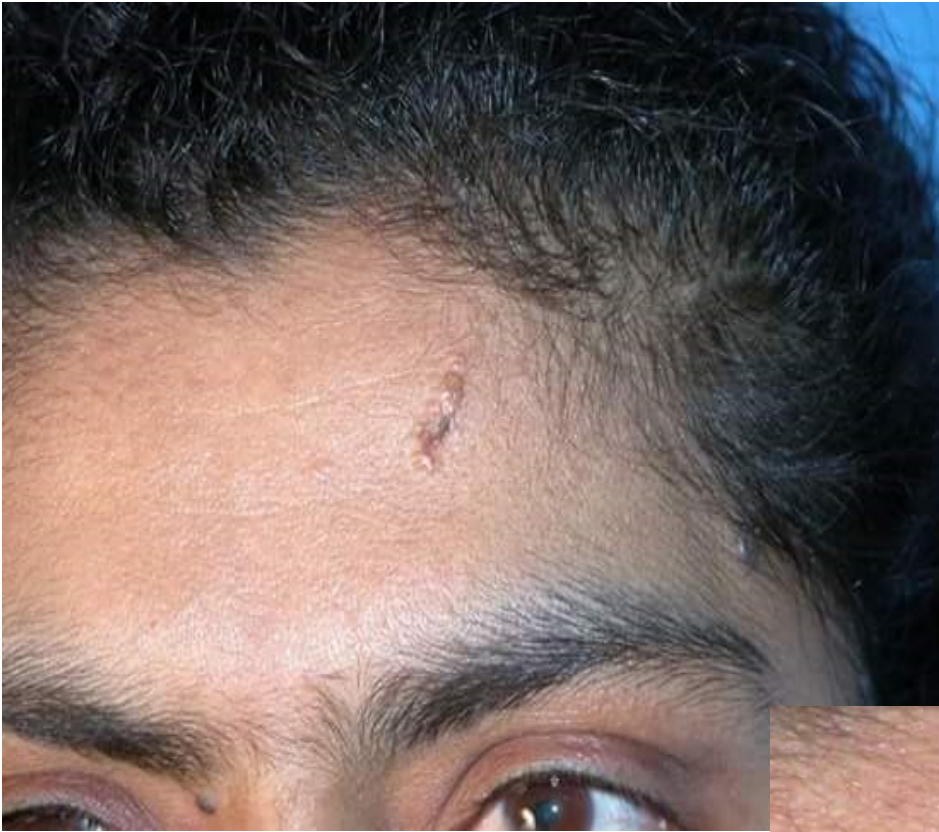

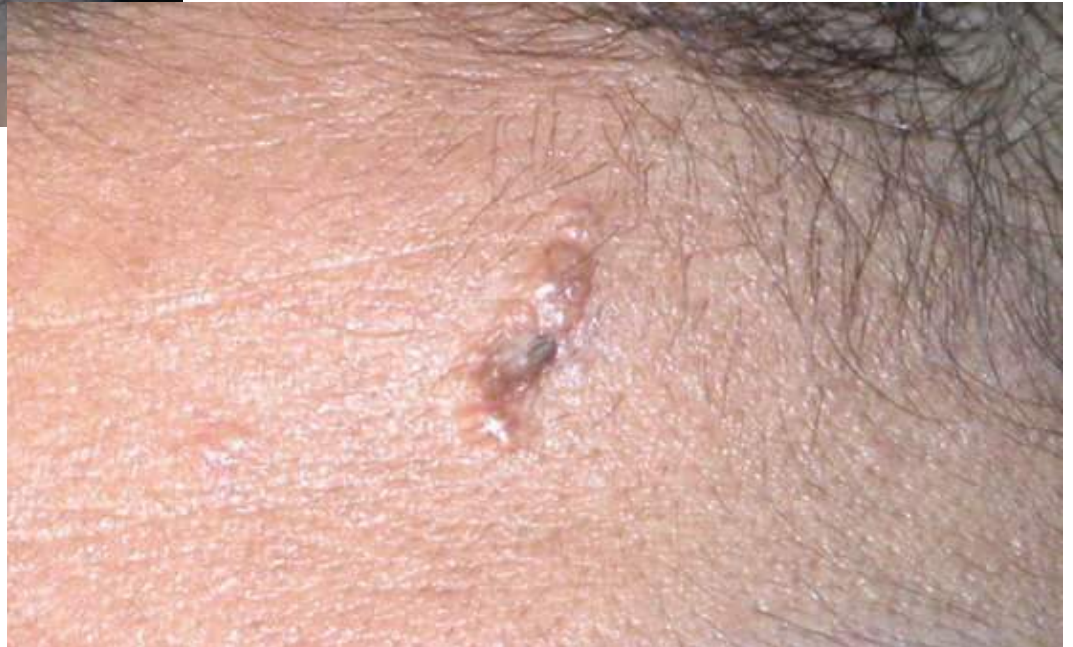

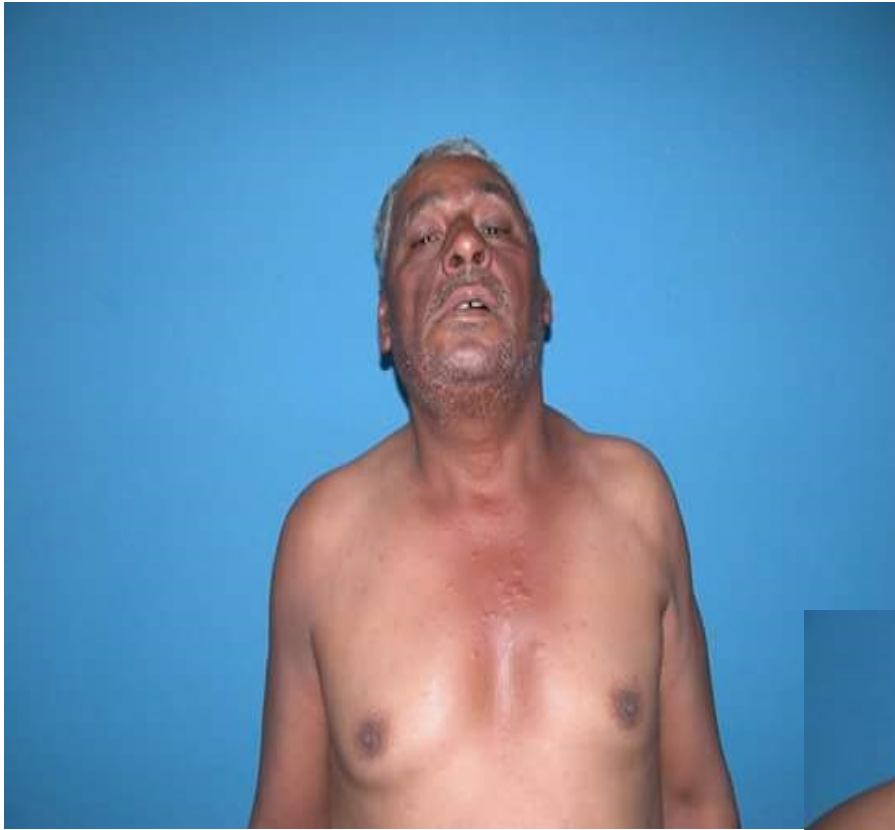

Steatocytoma  
multiplex



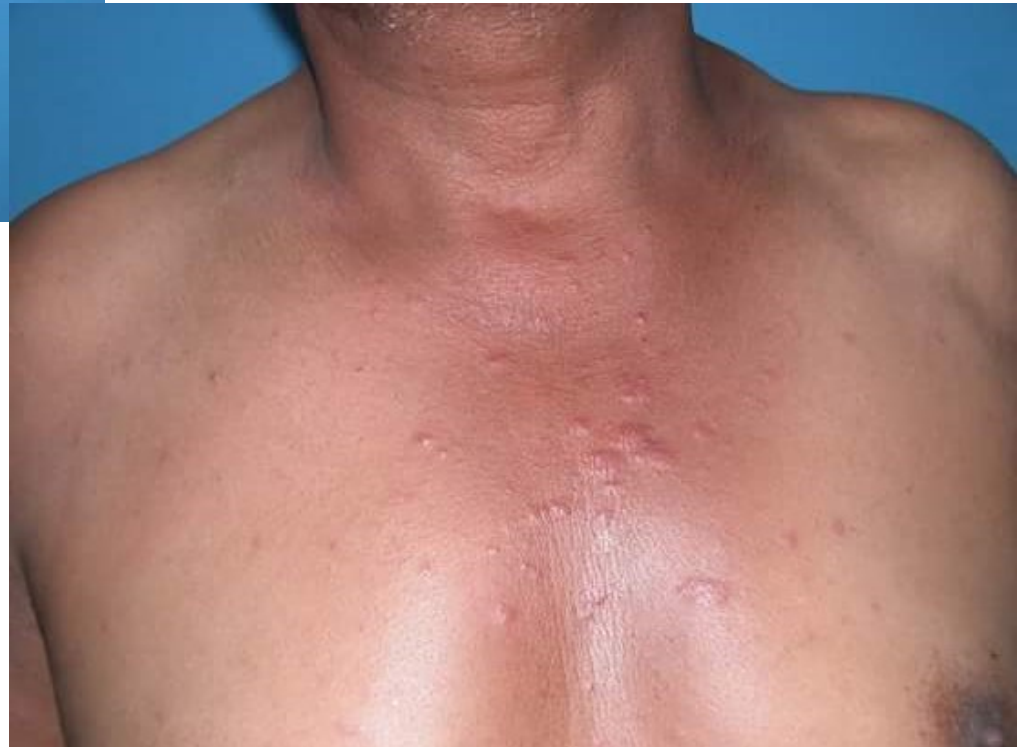

# Syringoma







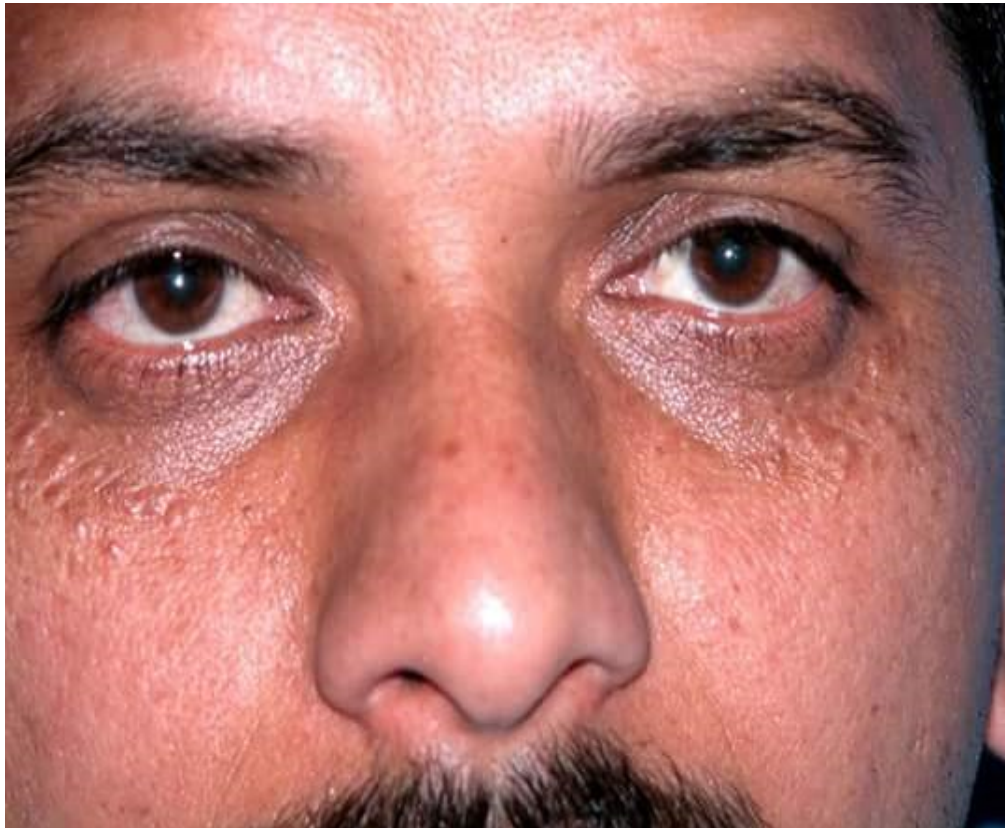

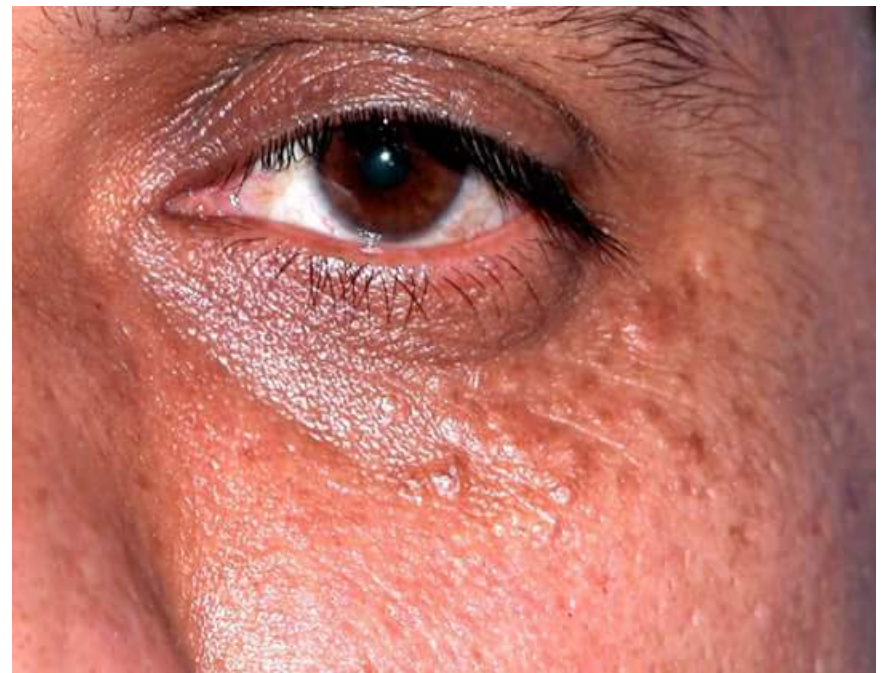

Syringoma



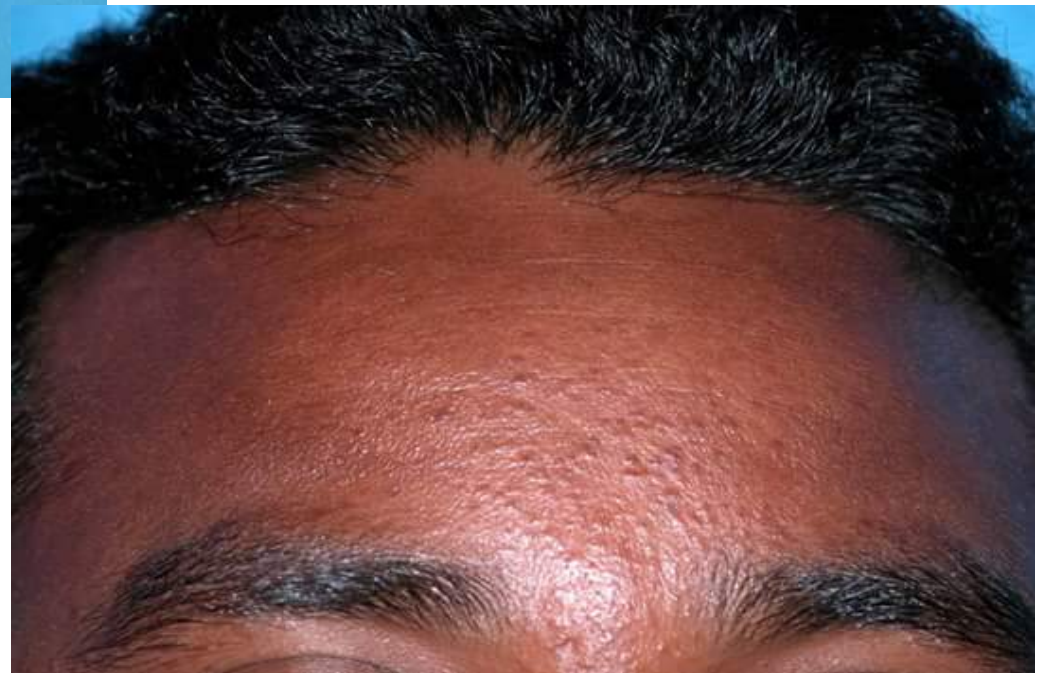

# Kaposi's sarcoma







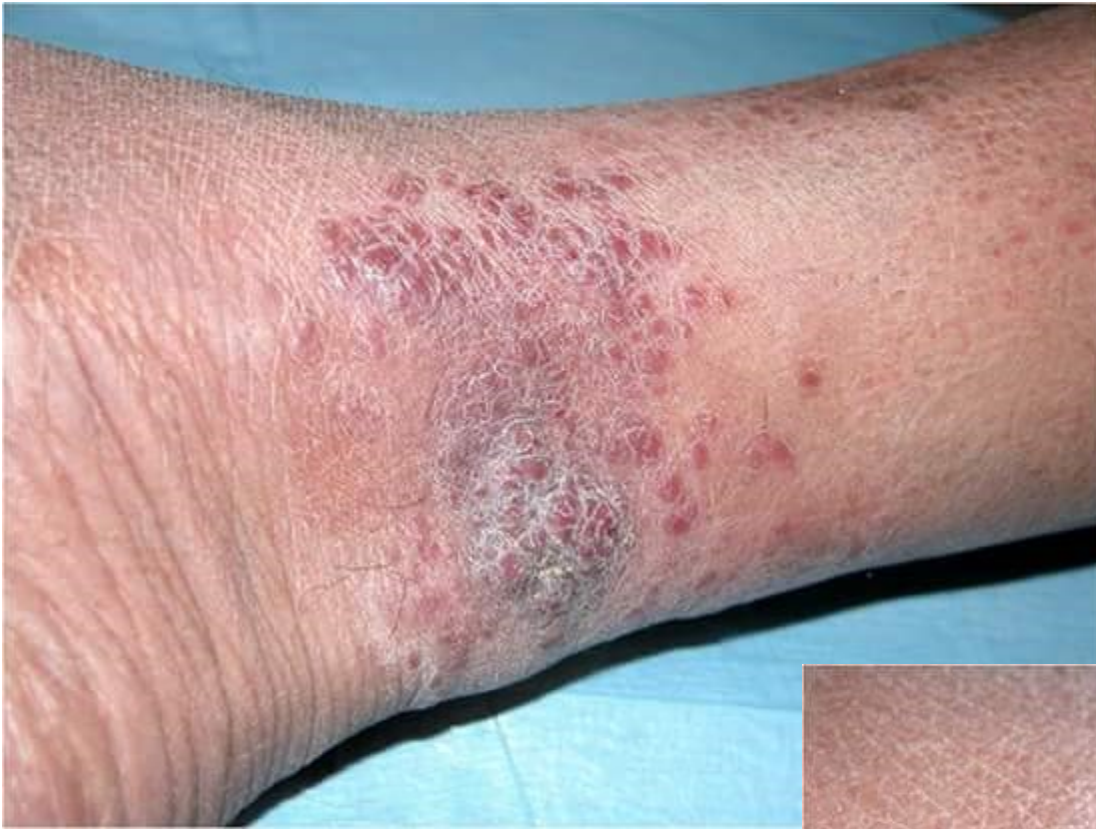

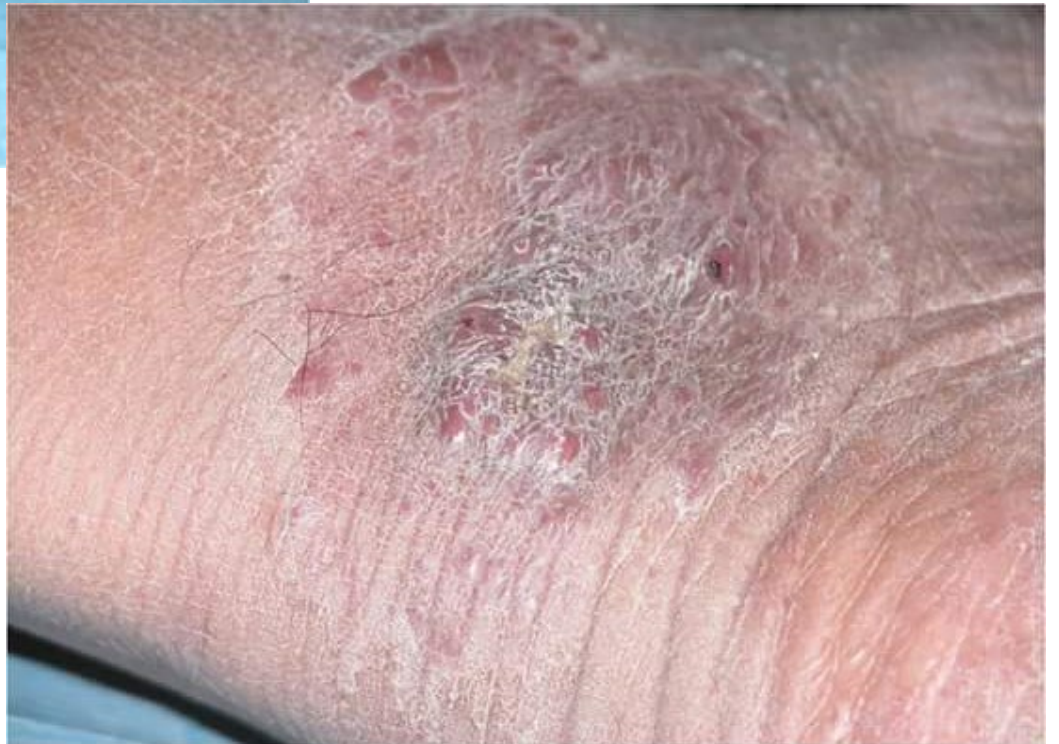

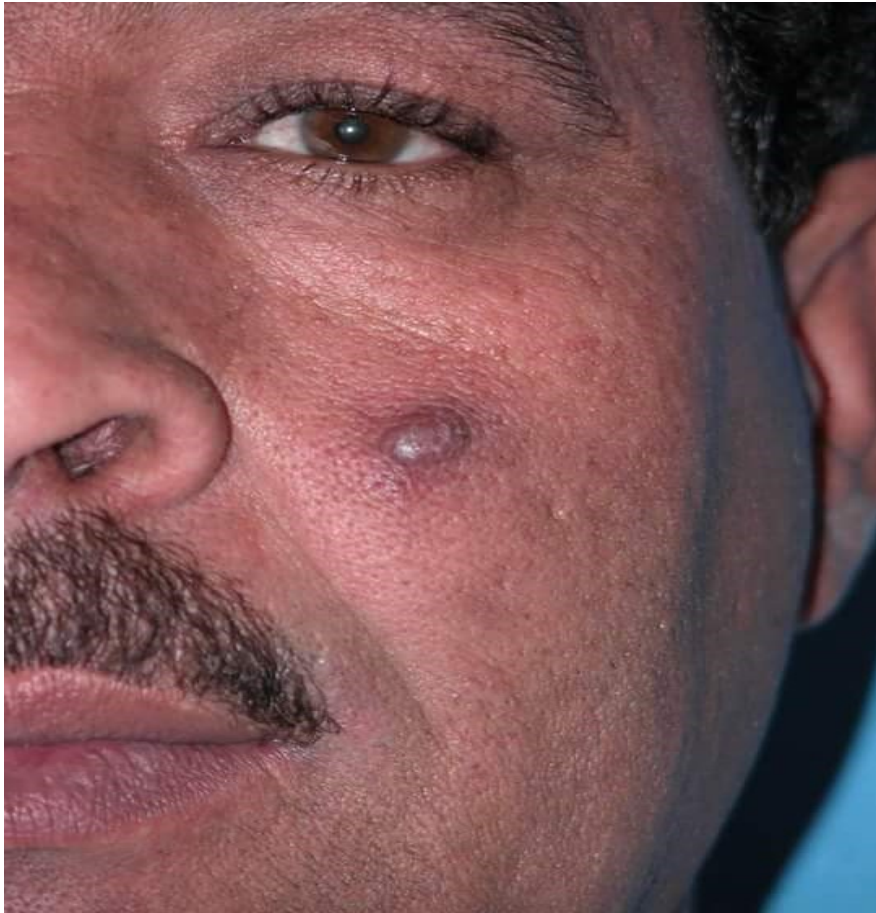

Nodular  
BCC







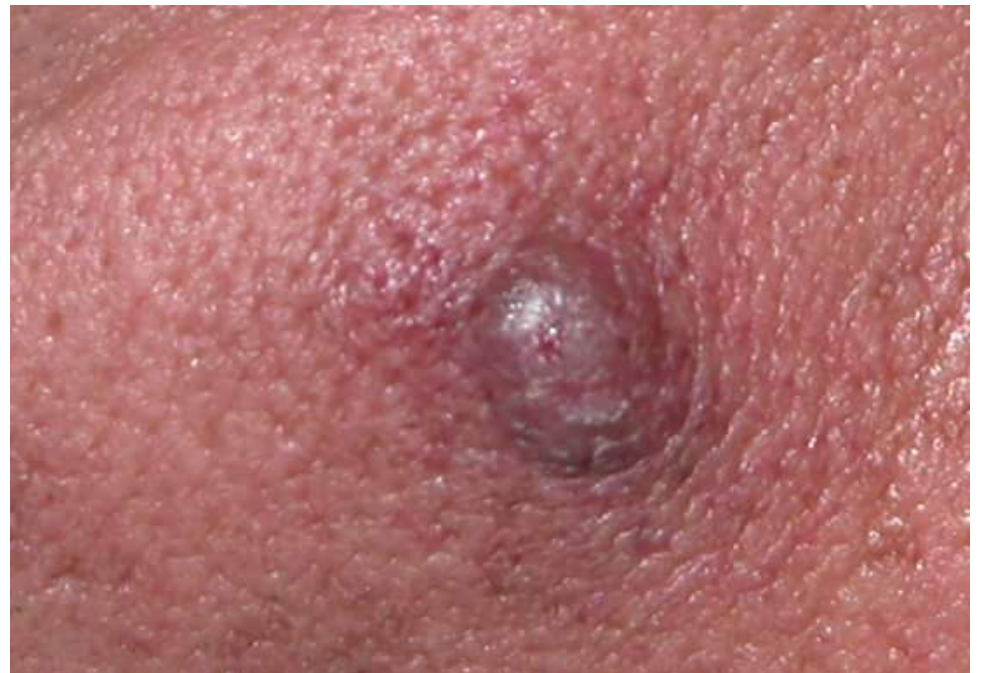

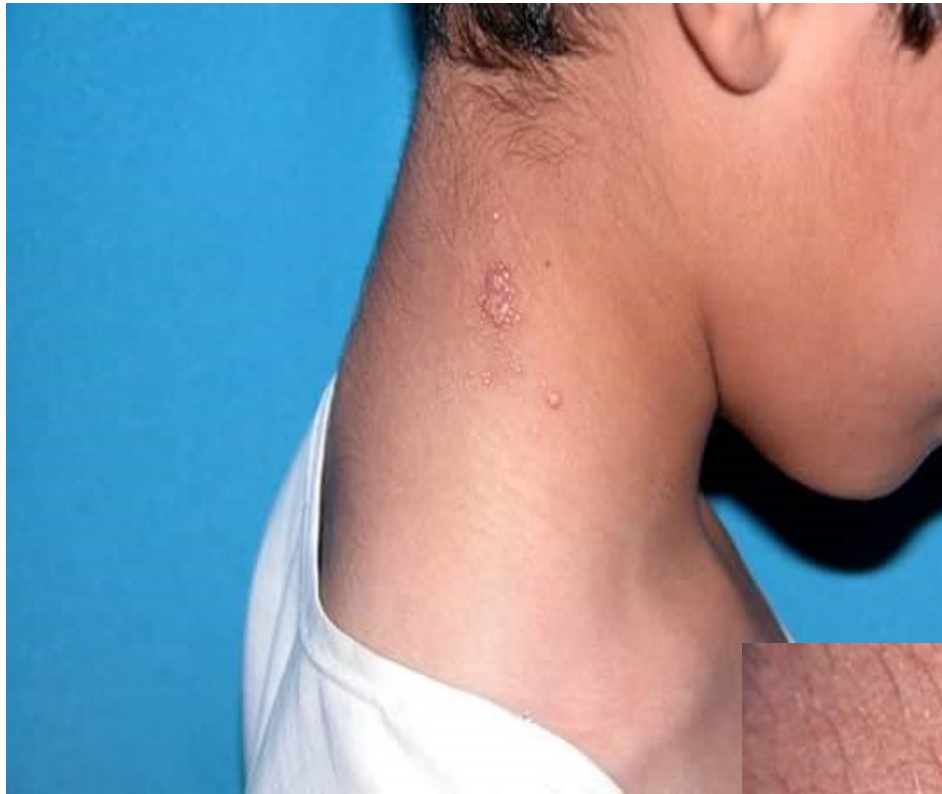

Lymphangioma  
circumscriptum



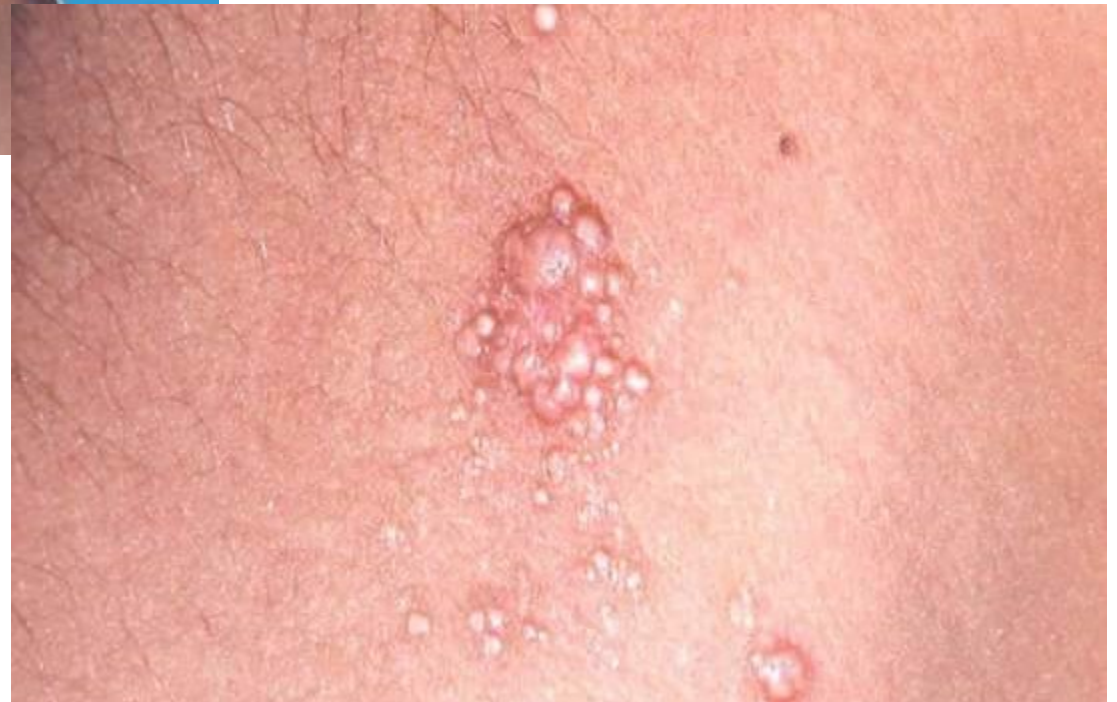

DLE



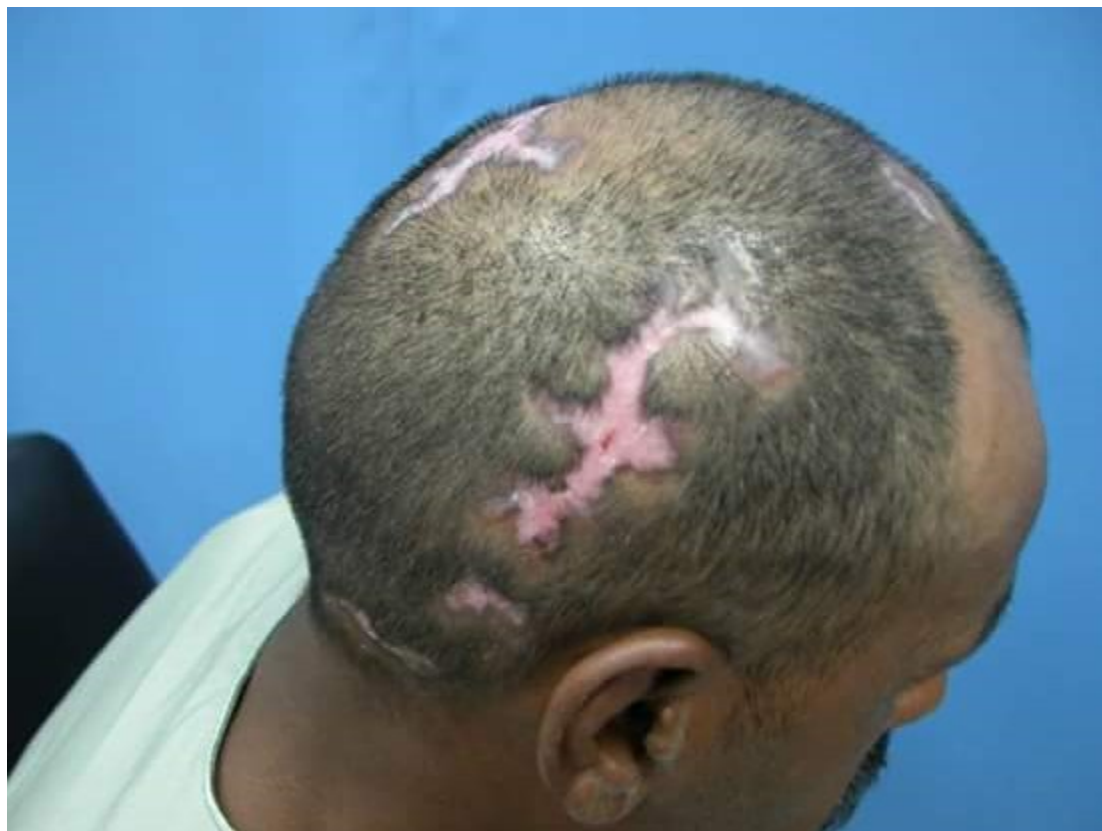

# B cell lymphoma





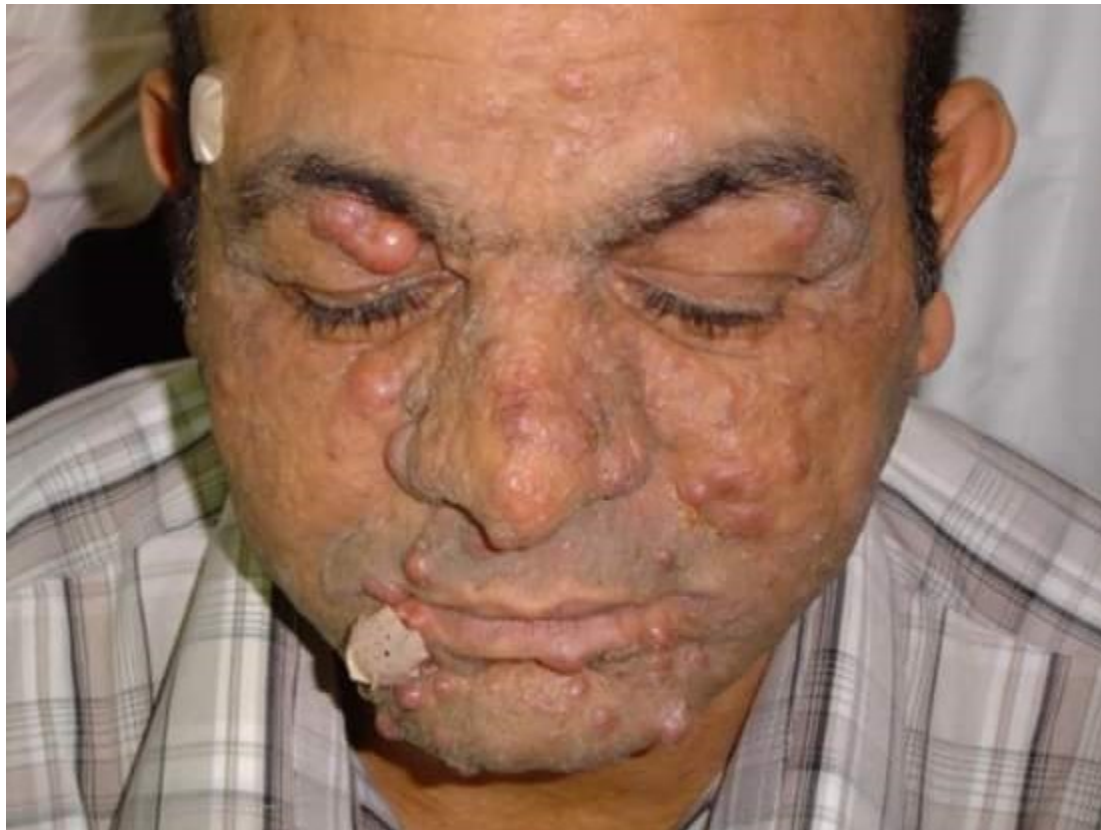

# B cell lymphoma





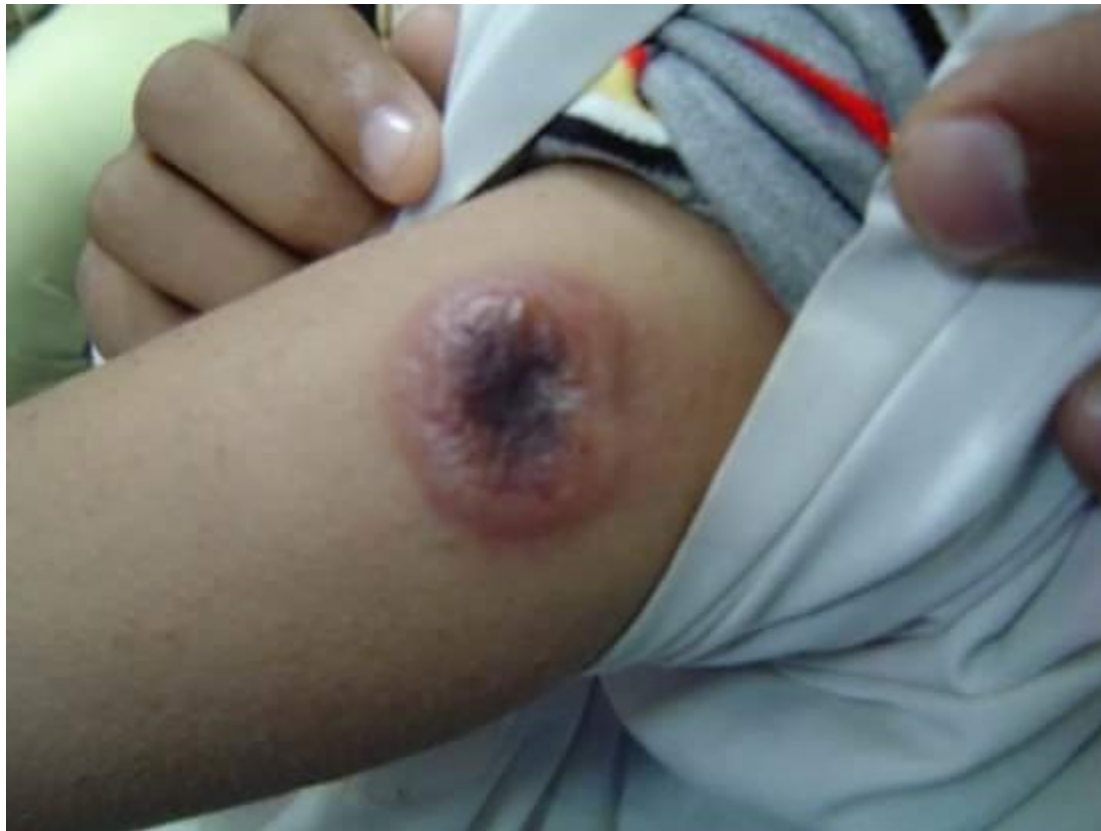

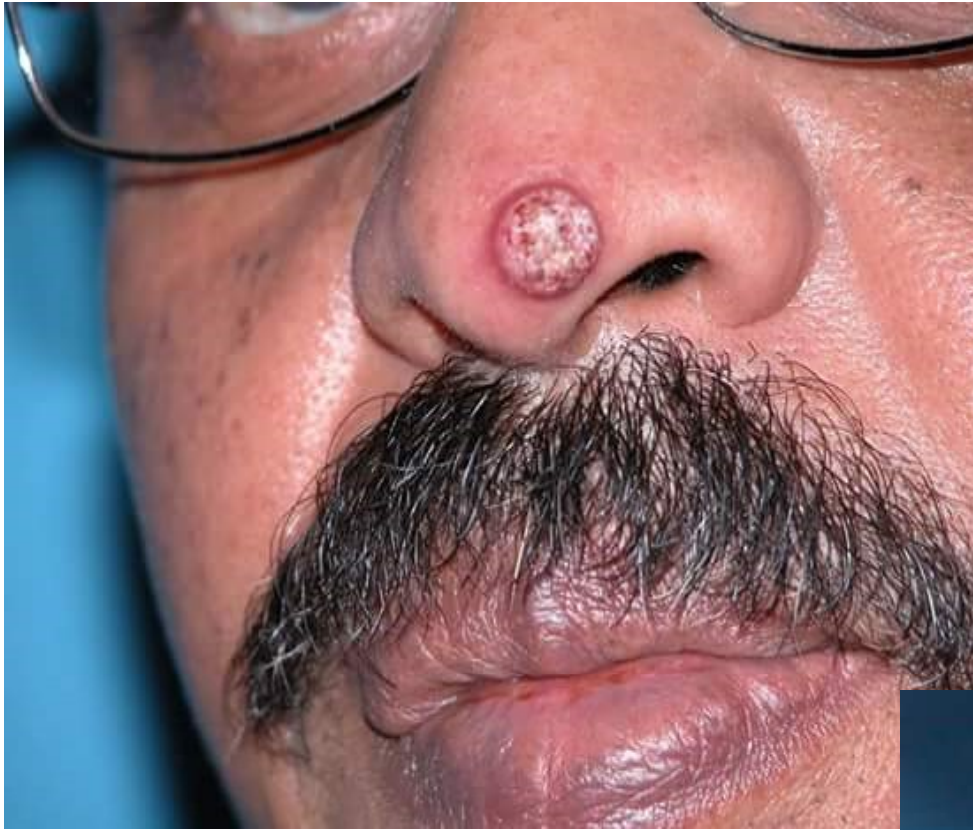

Keratoacanthoma





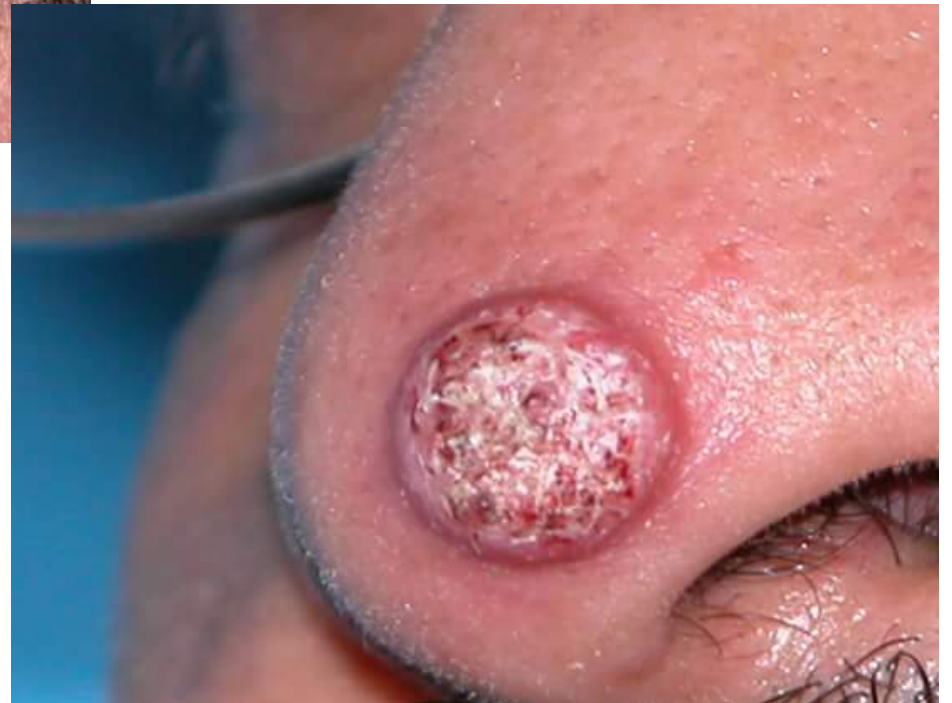

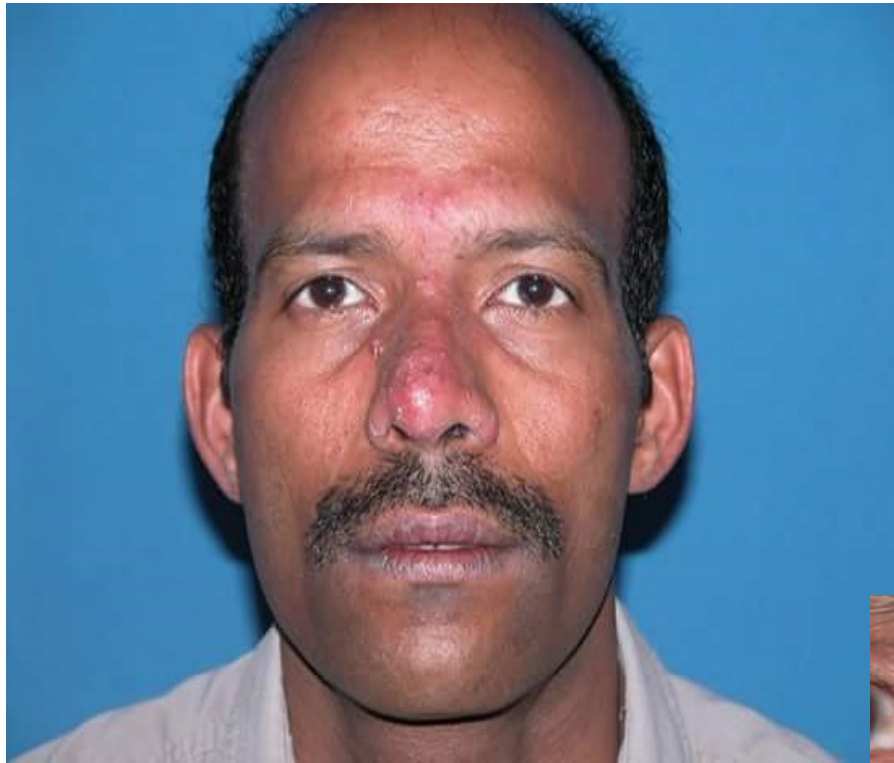

Papulopustular  
rosacea





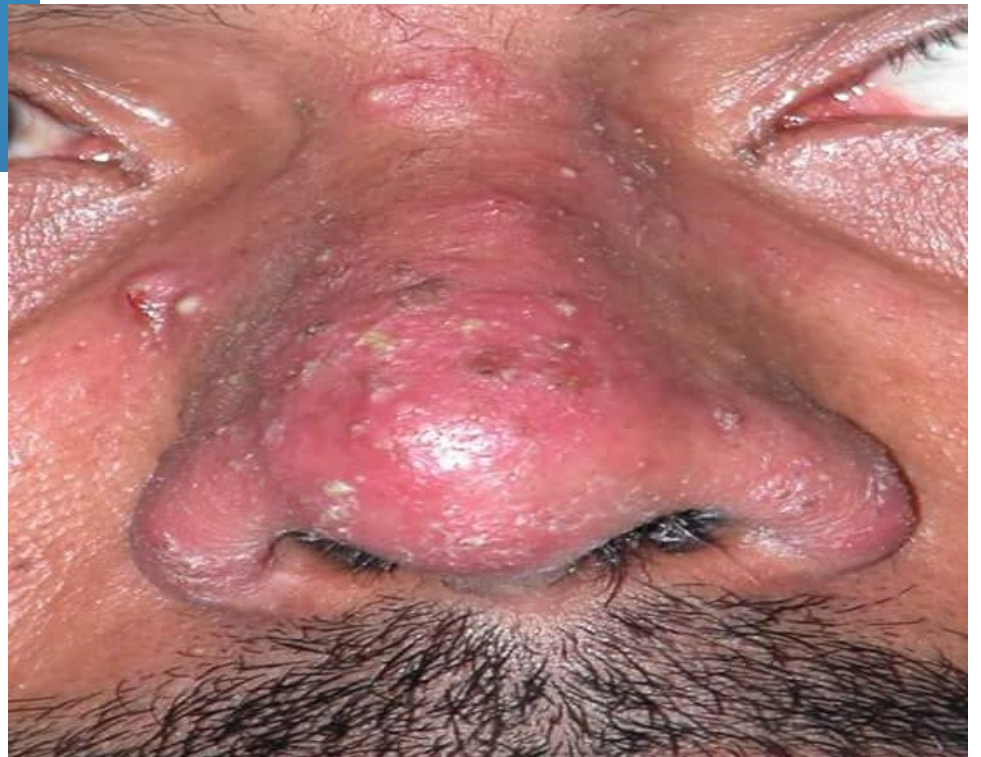

# Sturge Weber syndrome

- A 39 YEAR male complaining of unilateral port wine stain since birth. He also complaining of

1-Mental retardation

2-Epilepsy

3-Choroidal angioma

4-Macrocephaly

What is your diagnosis ?



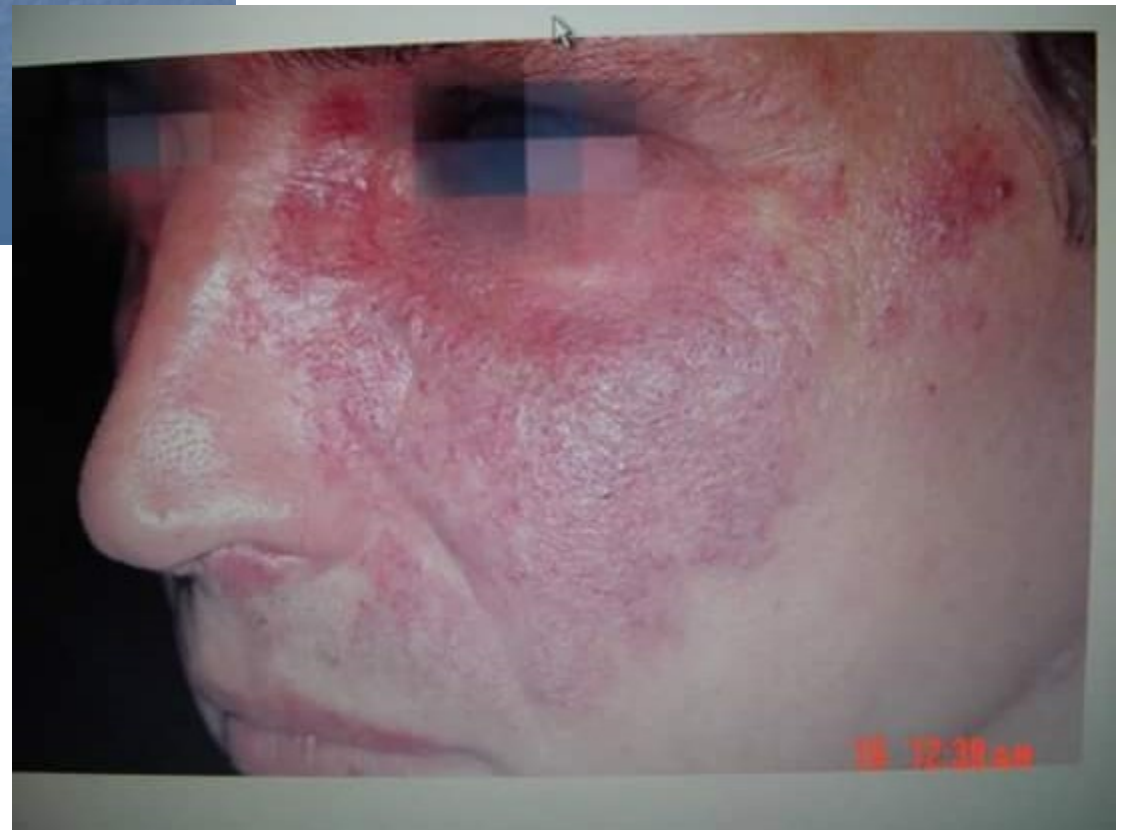

# Sebaceous nevus



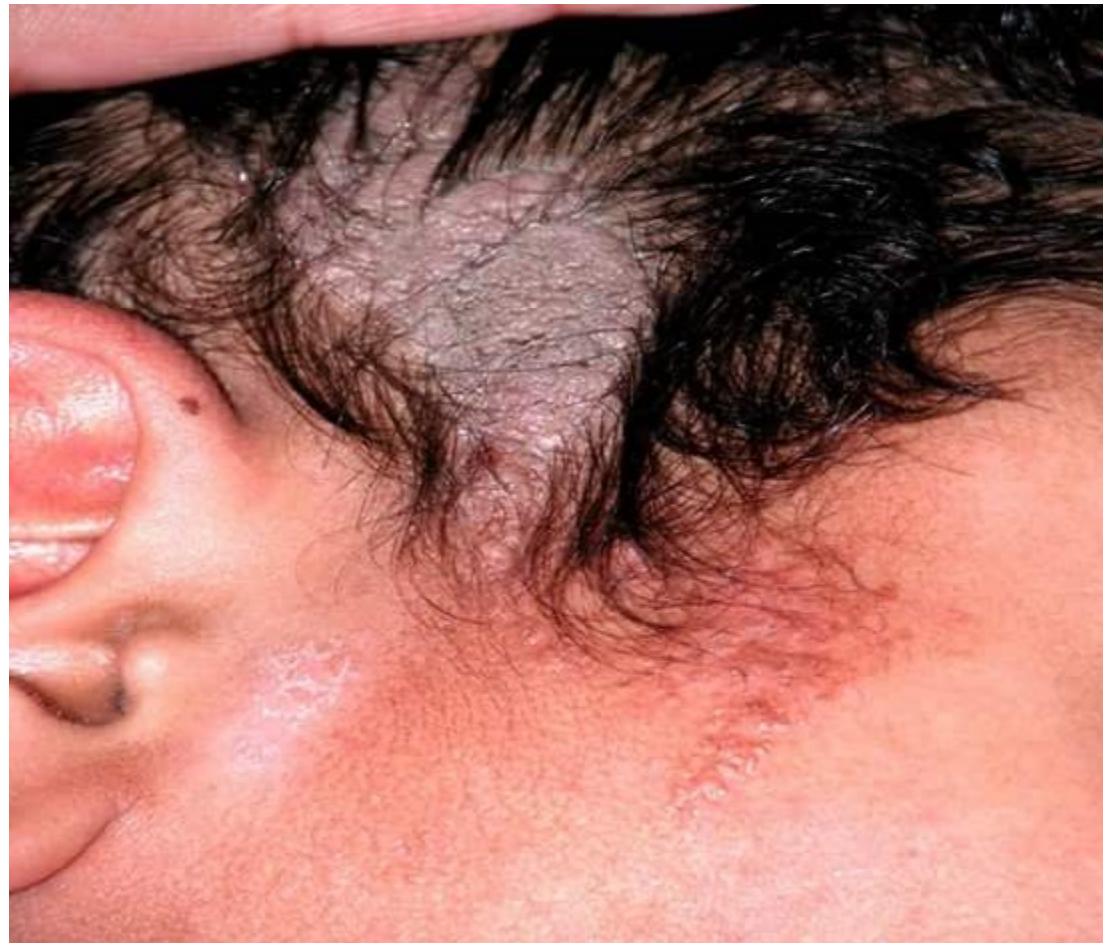

MF





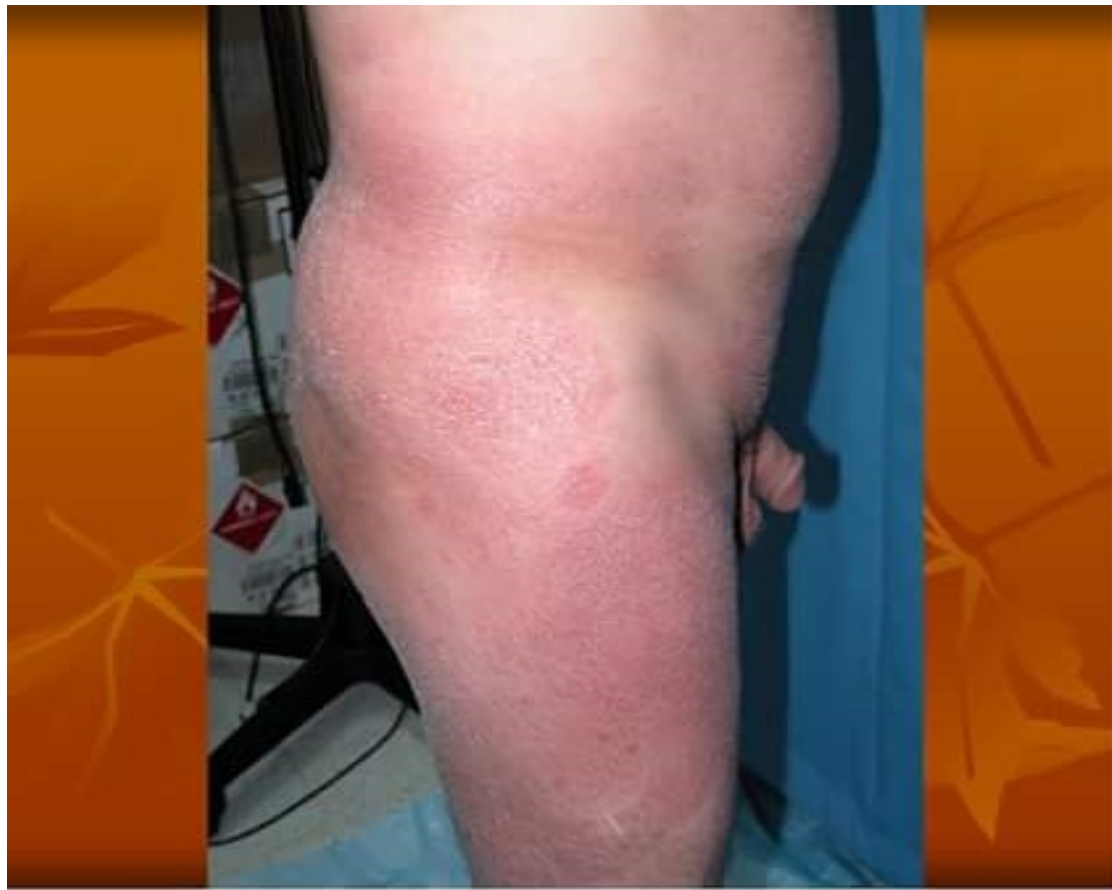

MF





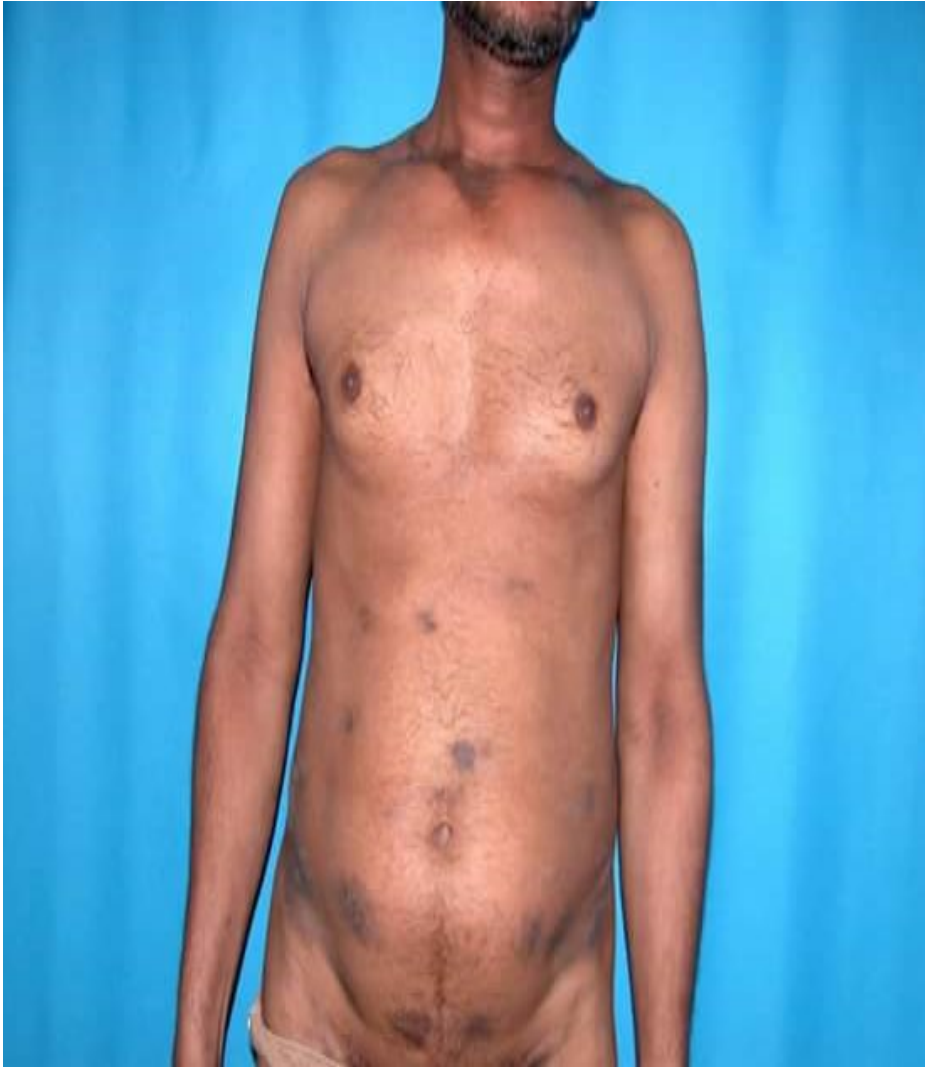

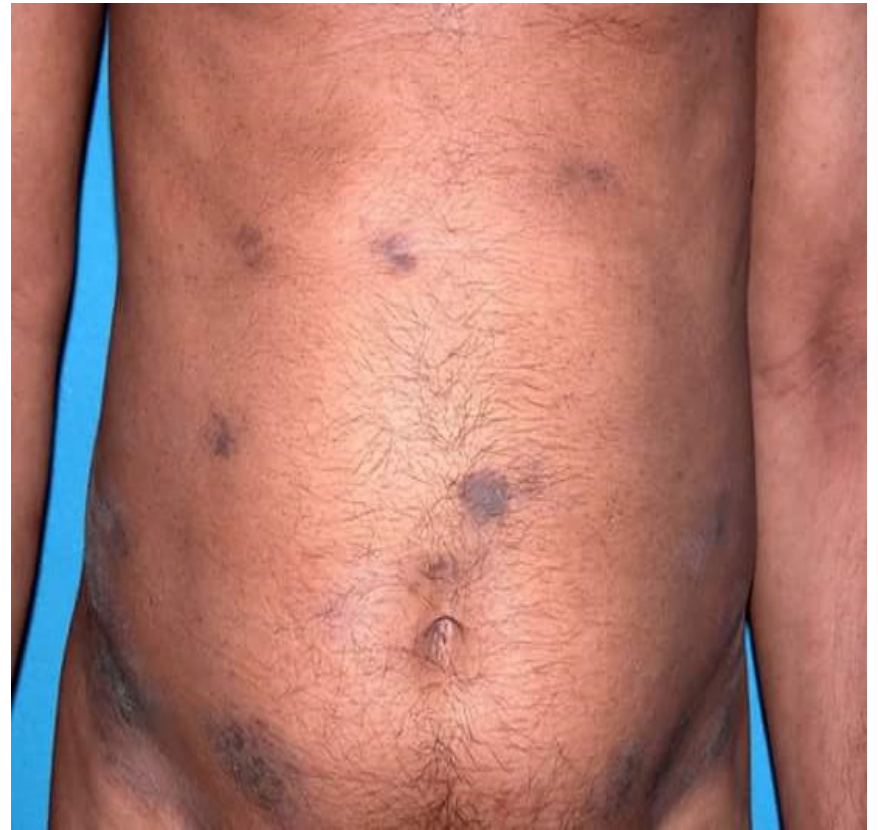

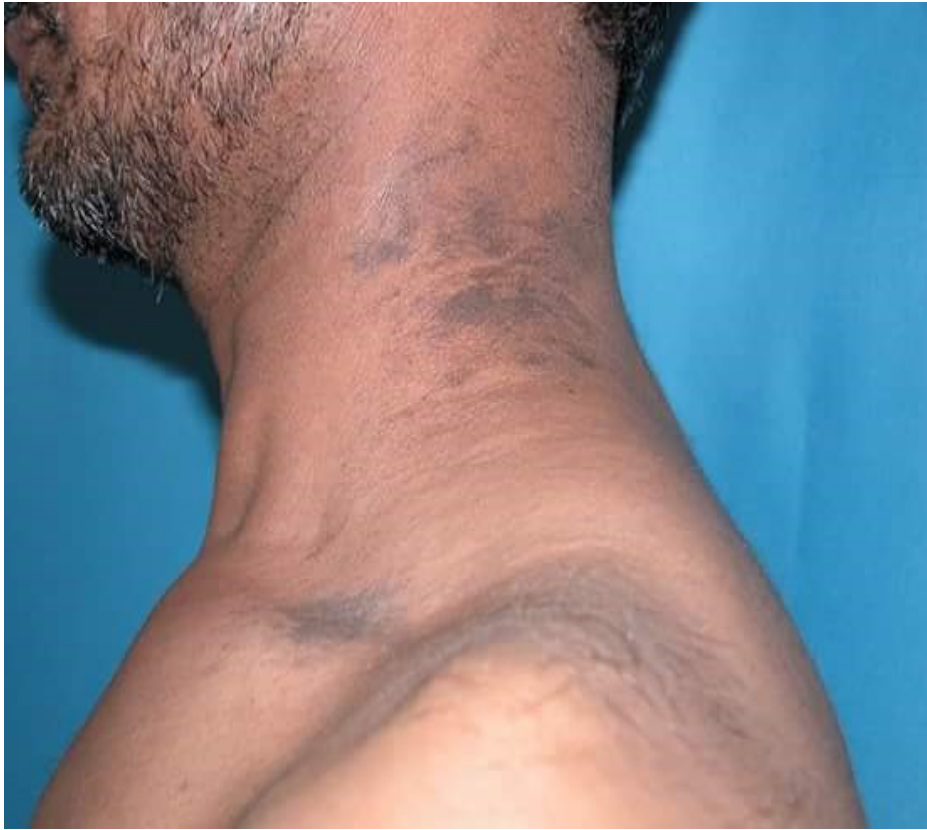

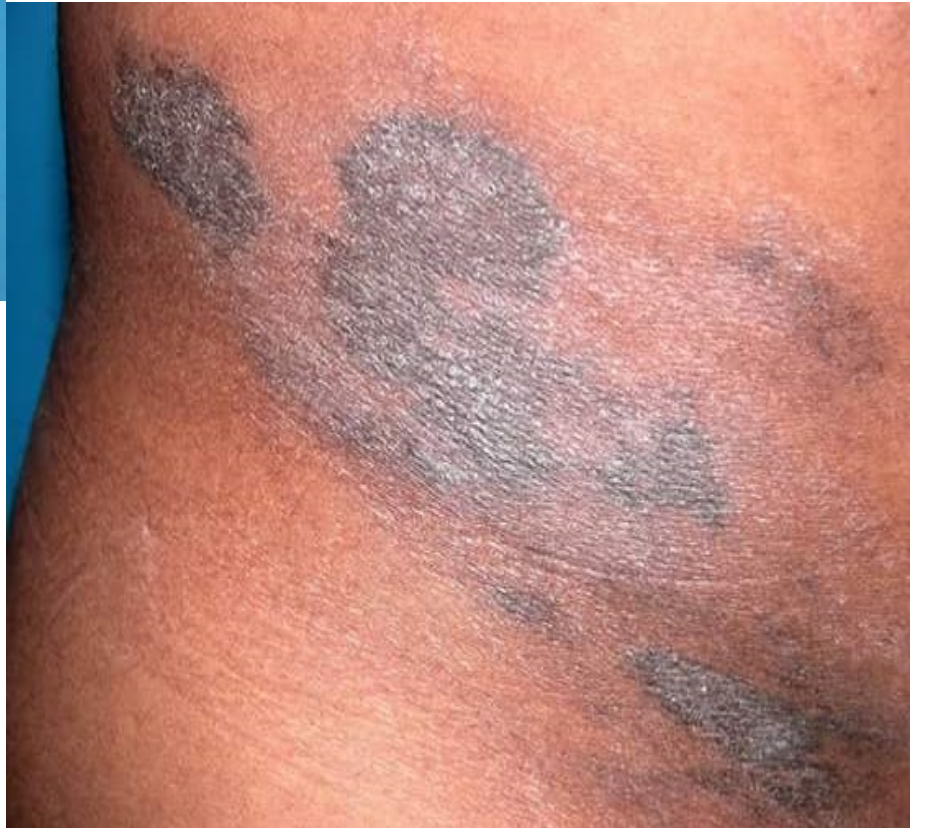

MF







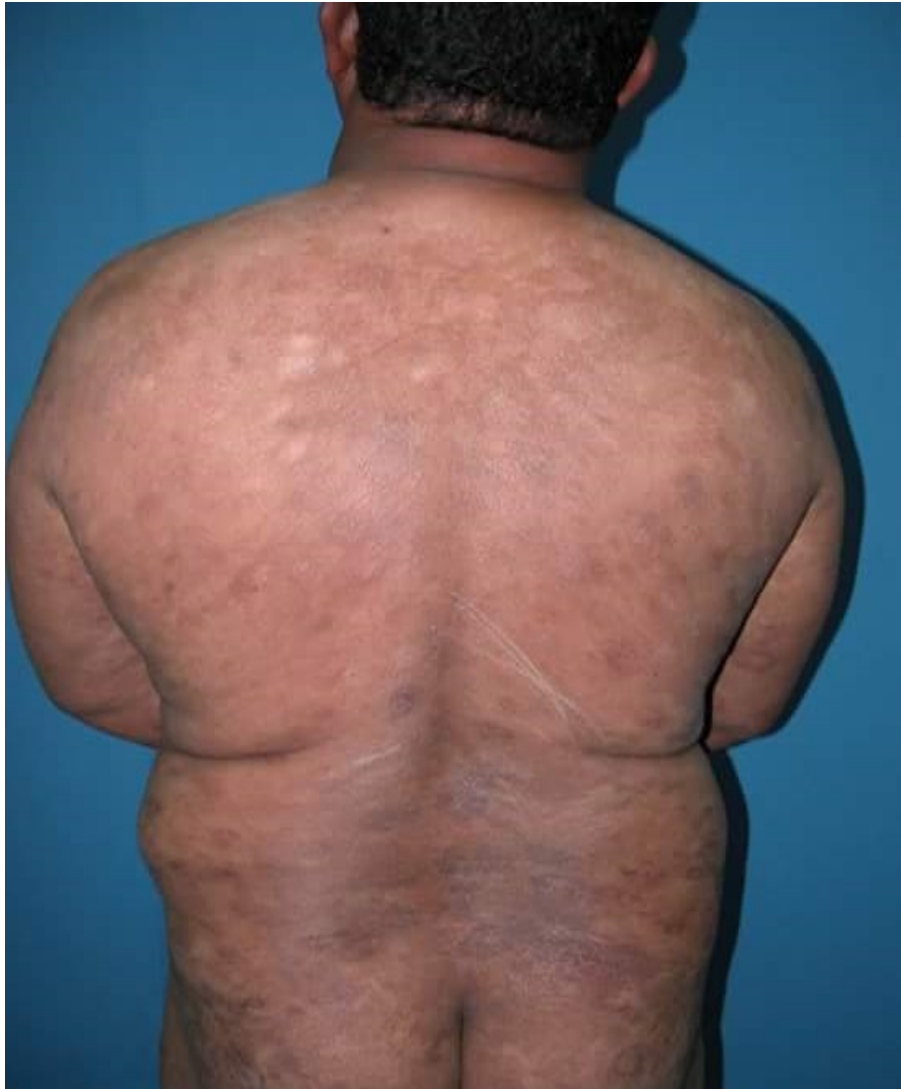

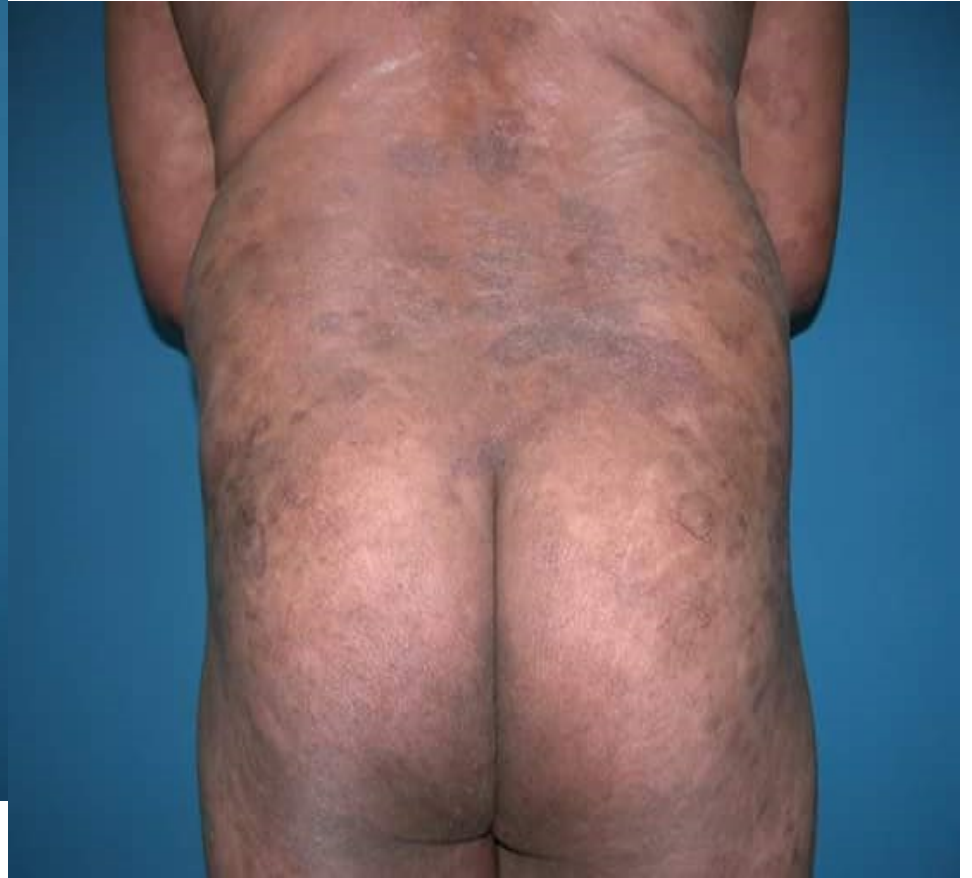

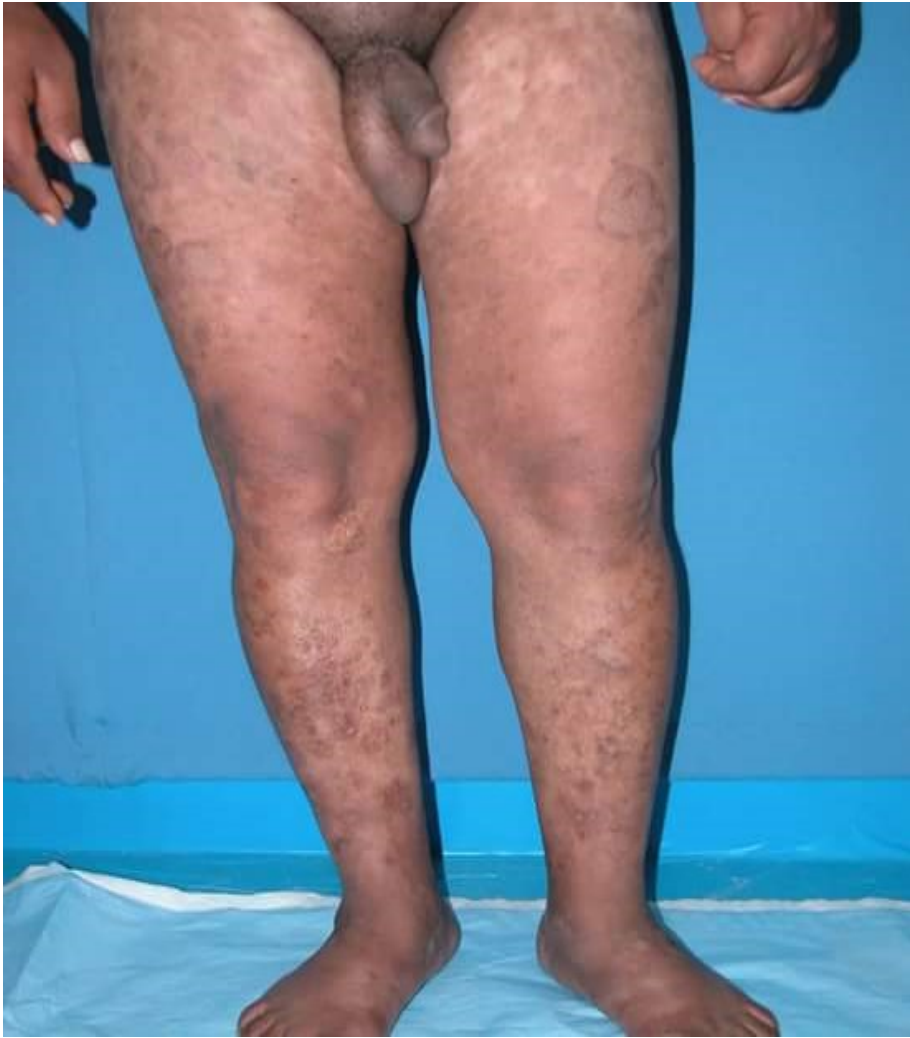

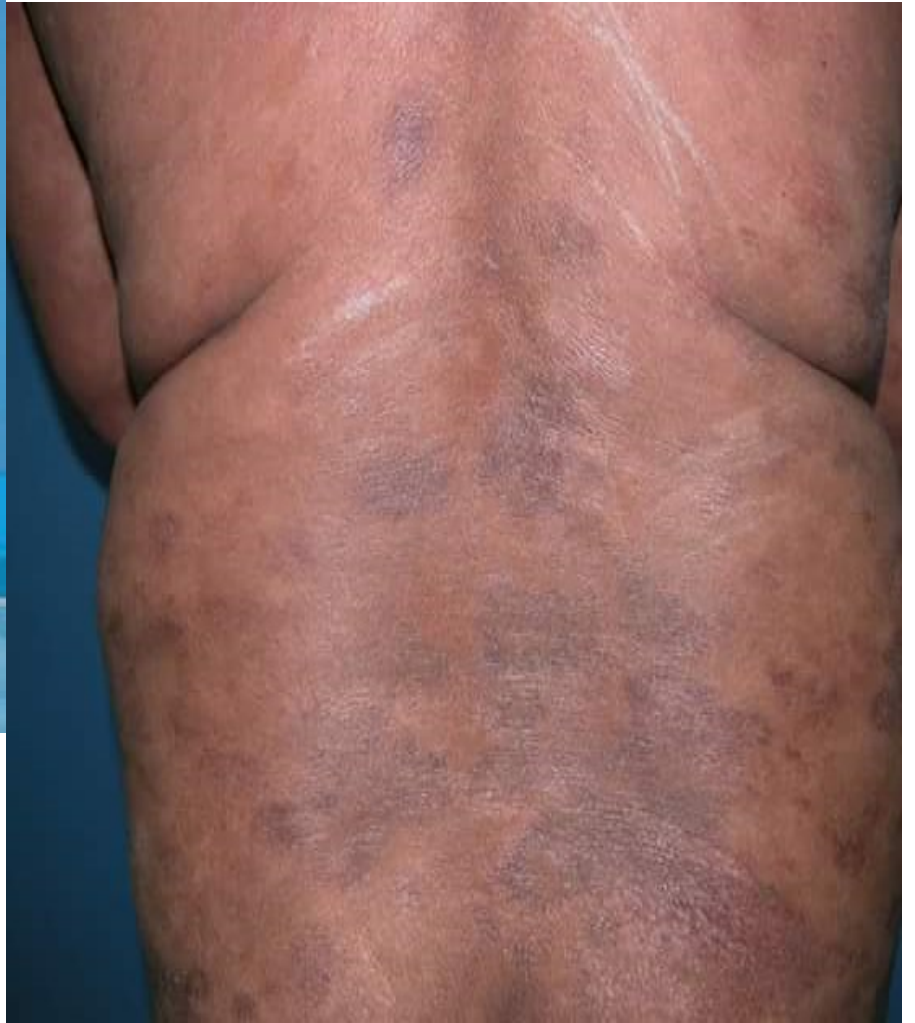

MF







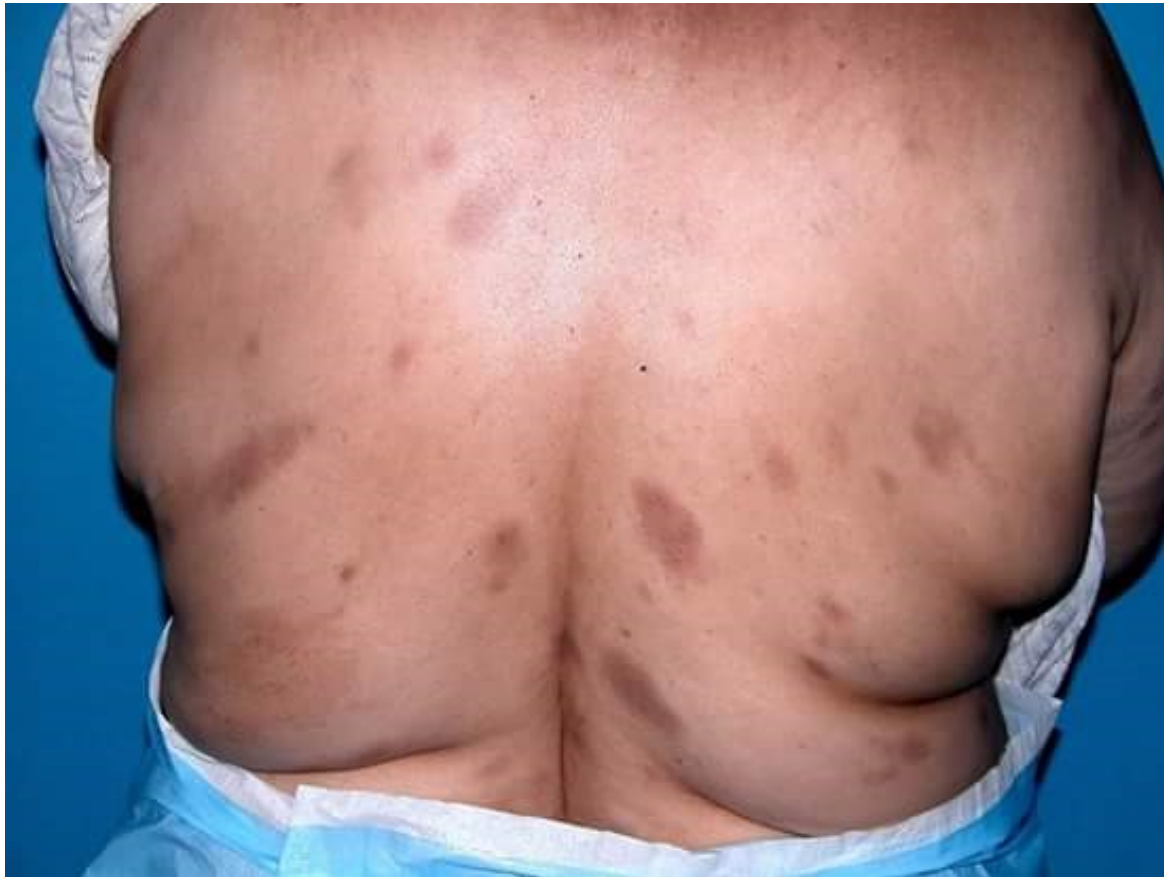

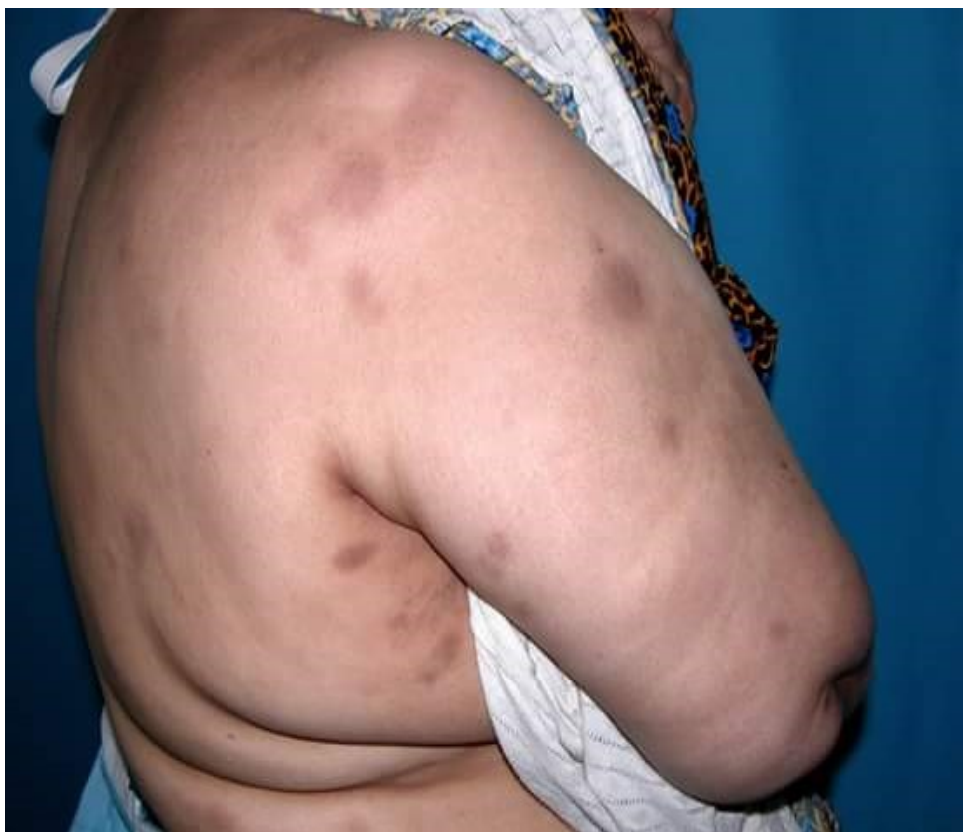

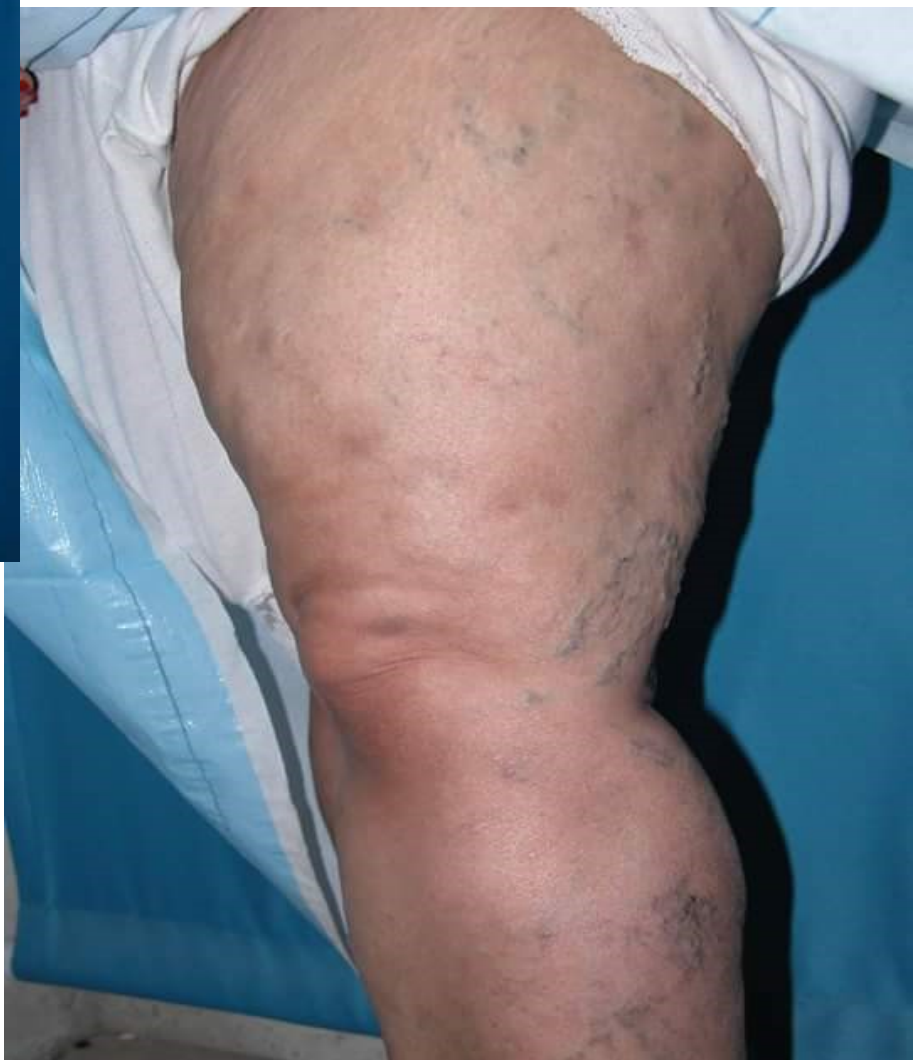

# PCT

- A 48 year old male patient complaining from skin lesions affecting the back of both hands since 9 months, lesion is in the form of small scattered vesicles, erosions & crustations, there is also scattered milia. Patient noticed some areas of hypertrichosis on his cheeks. patient is a chronic drunken with a problems in his liver



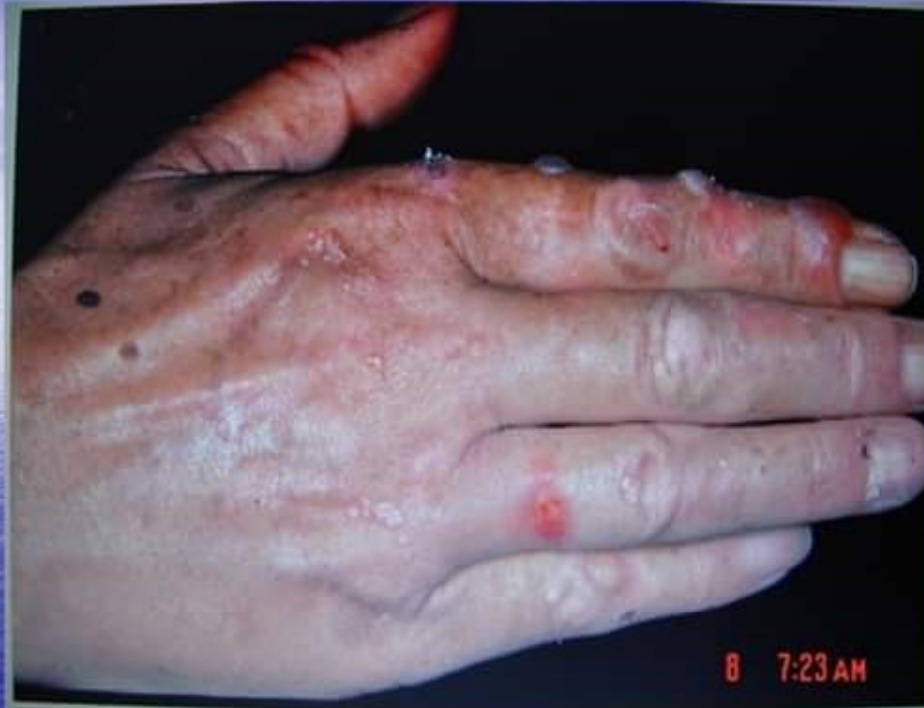

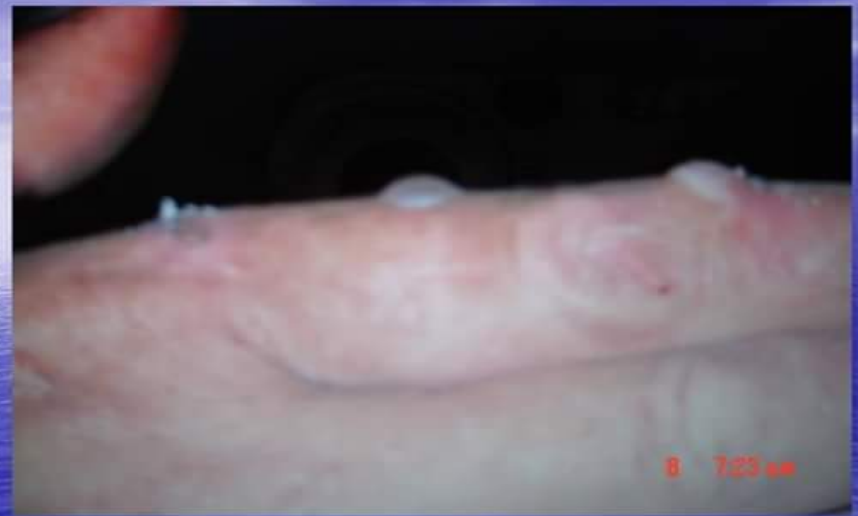

# Lichen amyloidosis







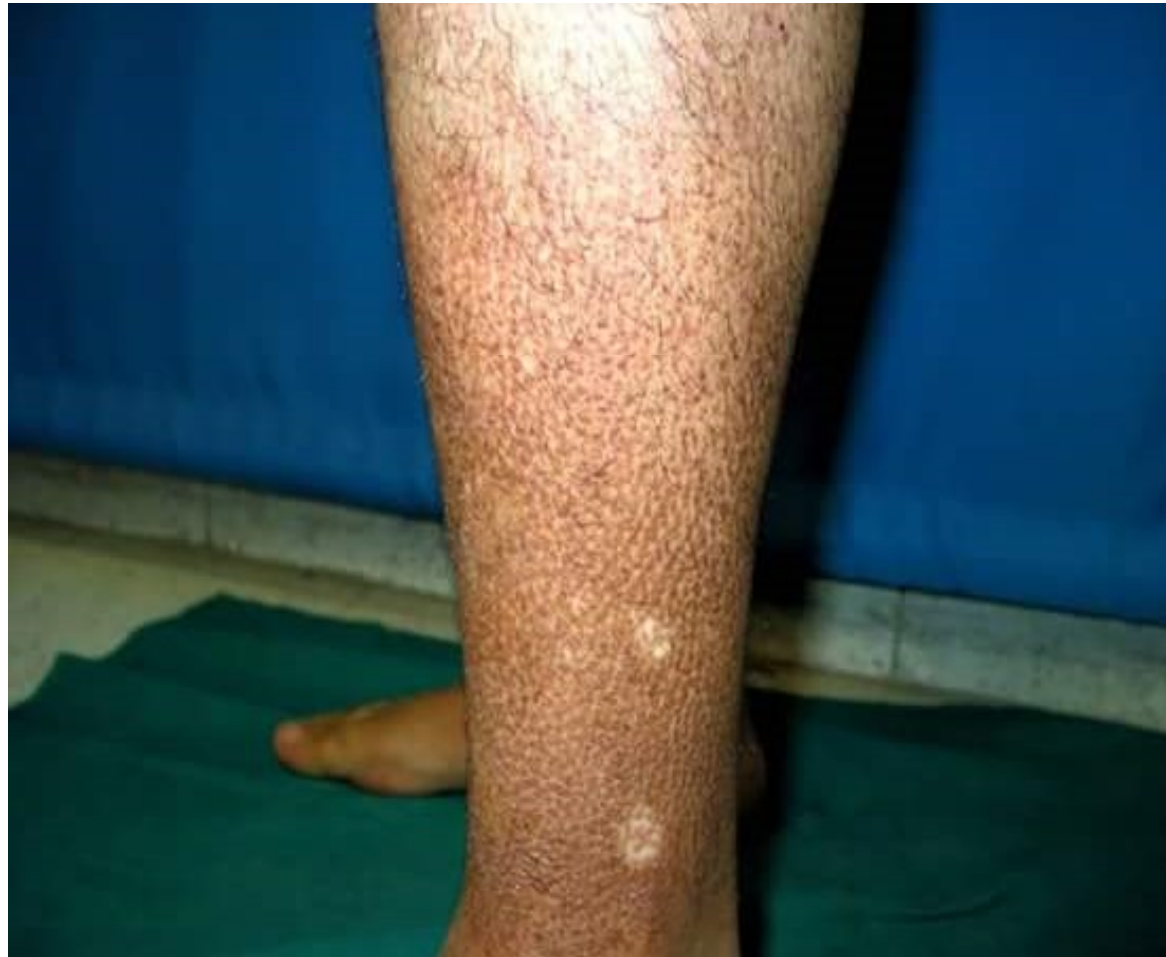

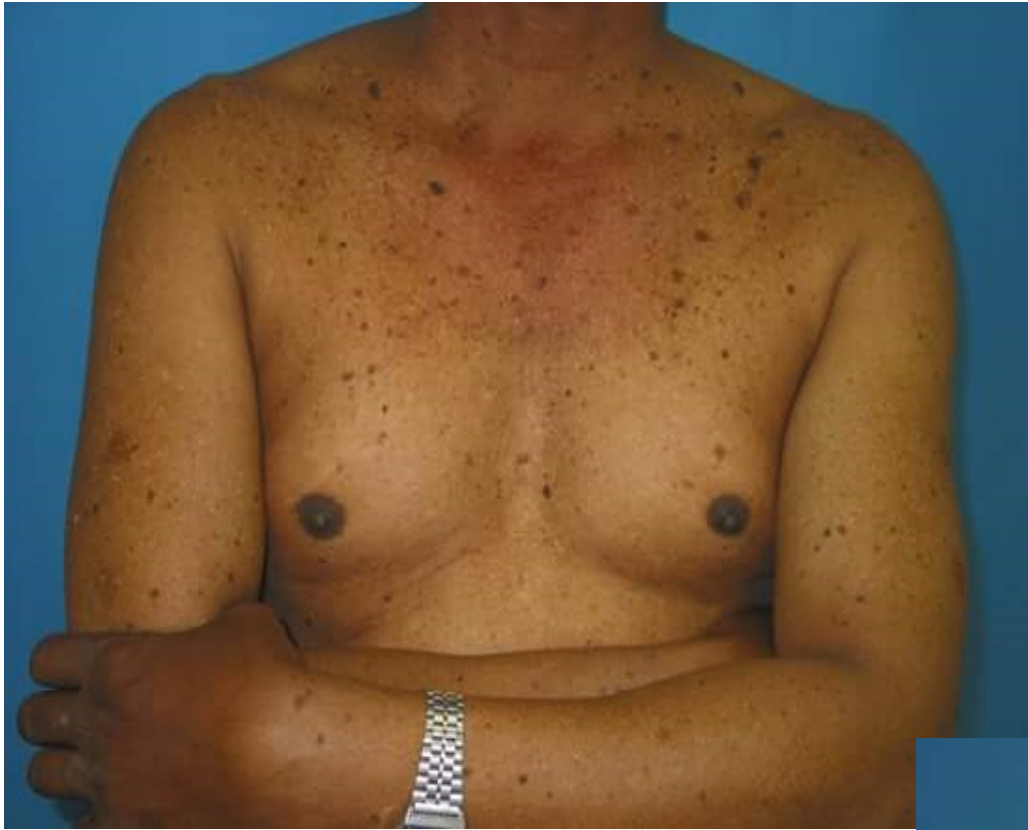

Seborrheic  
keratosis  
(Leser Trelet sign)





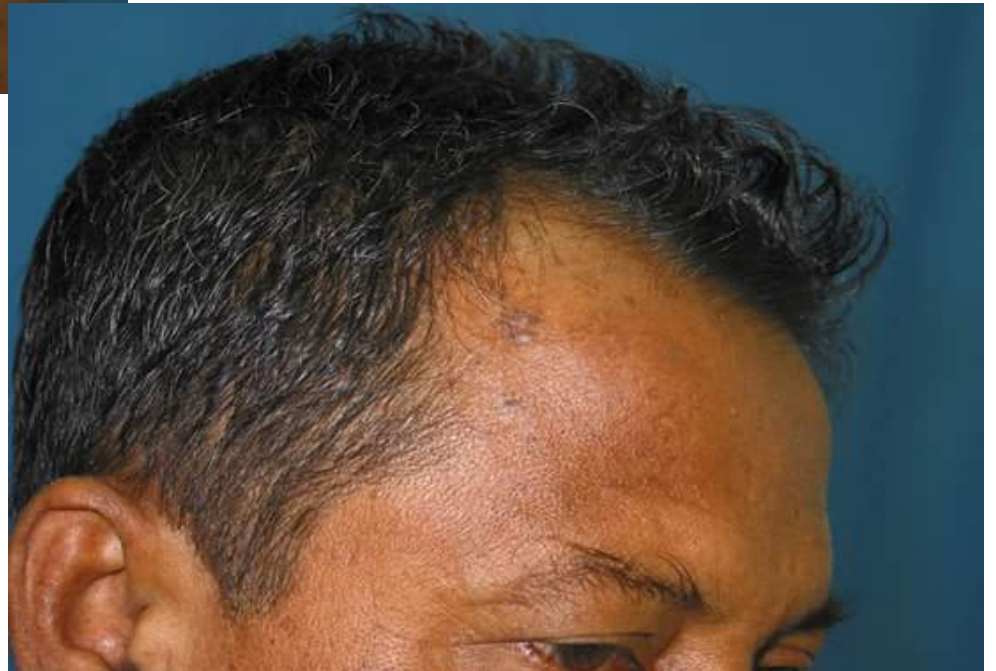

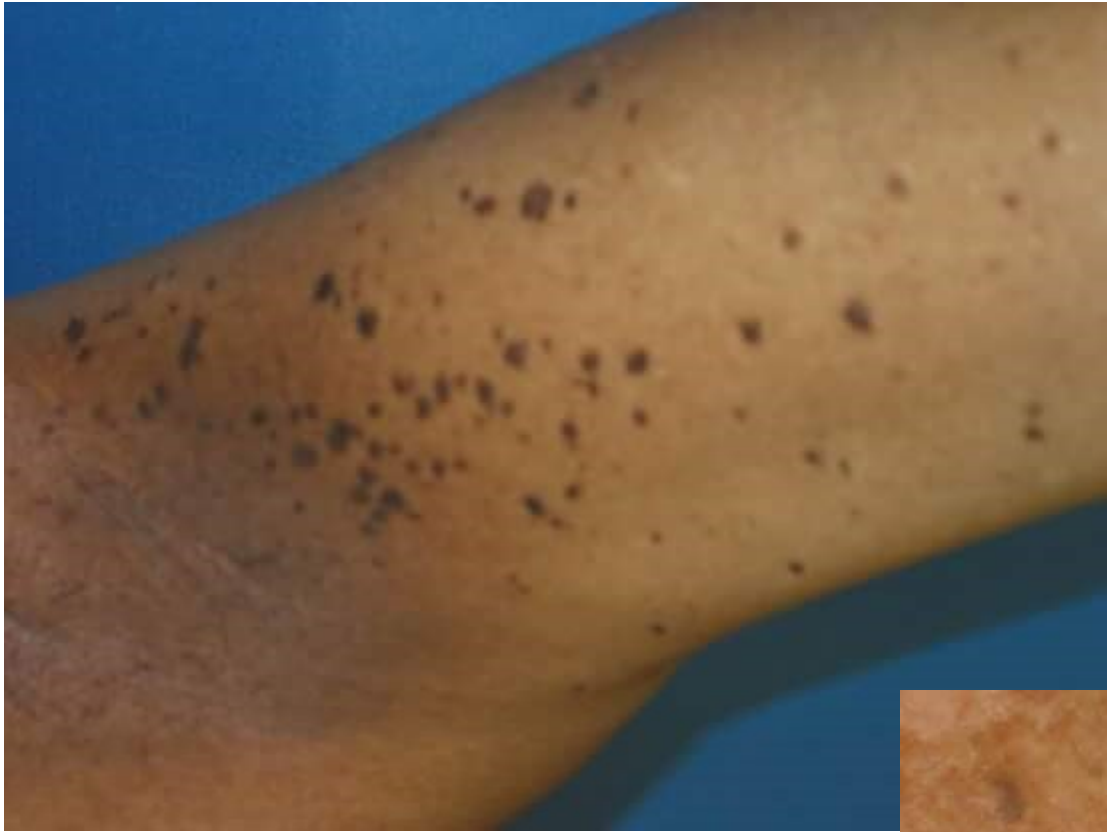

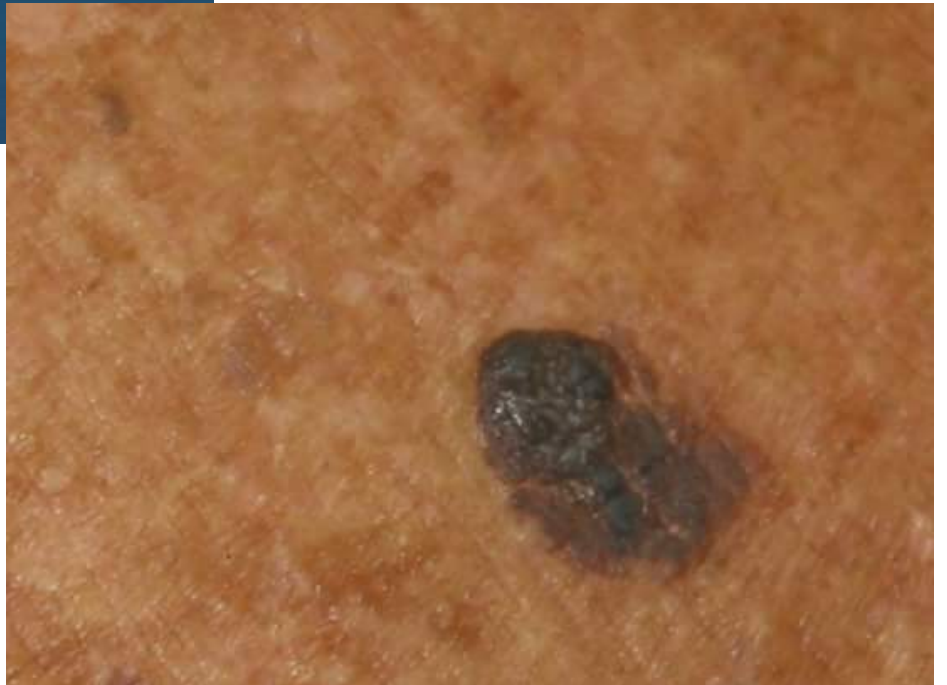

# Insect bite

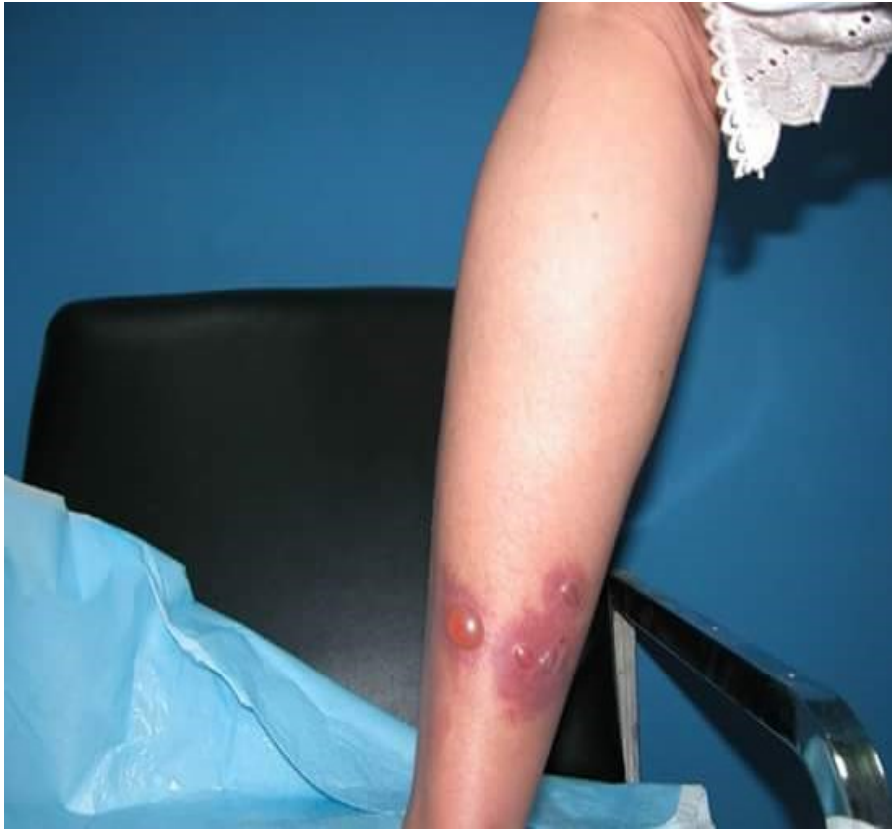

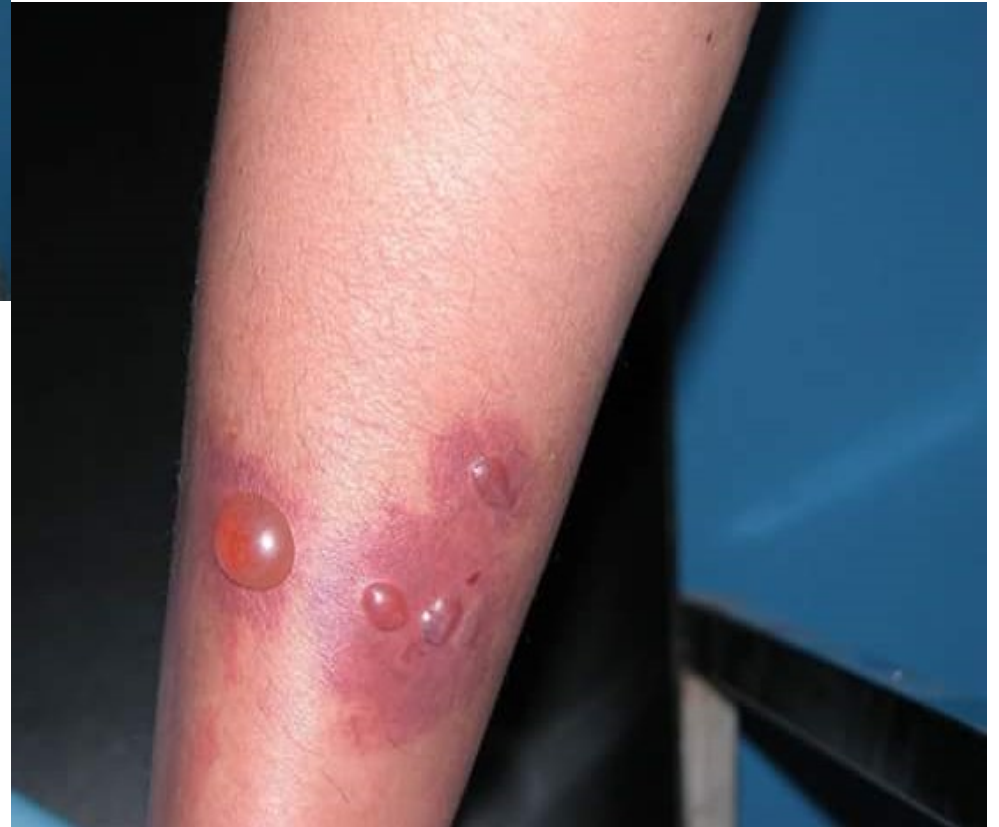

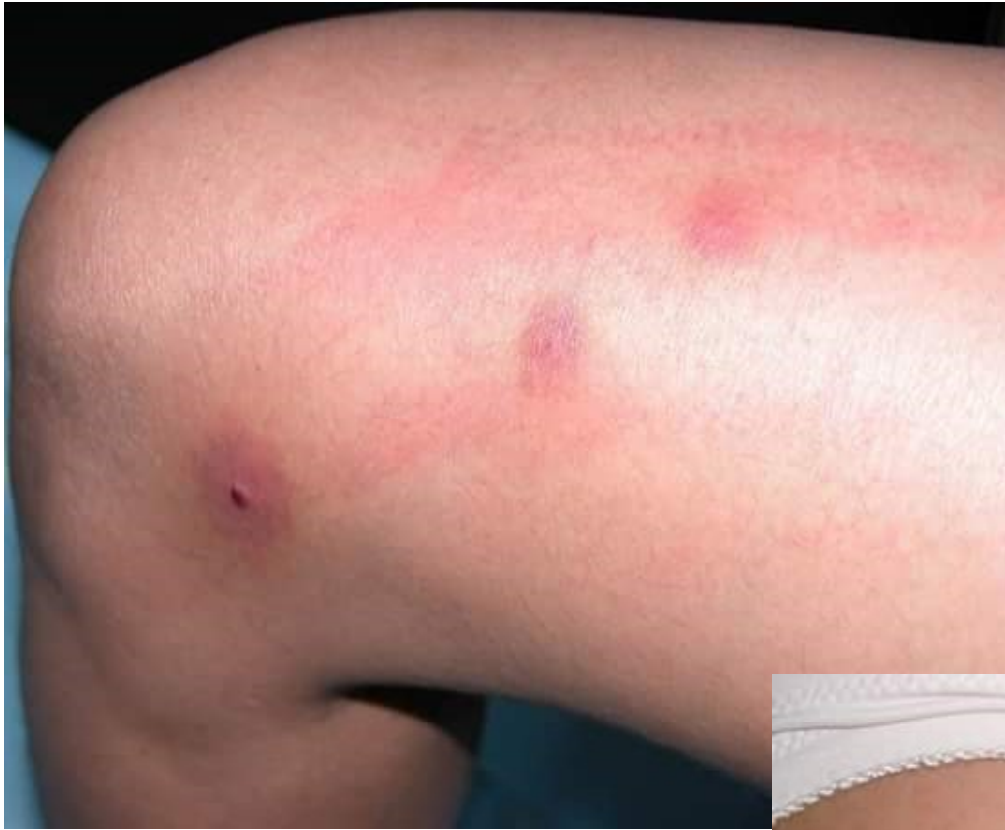

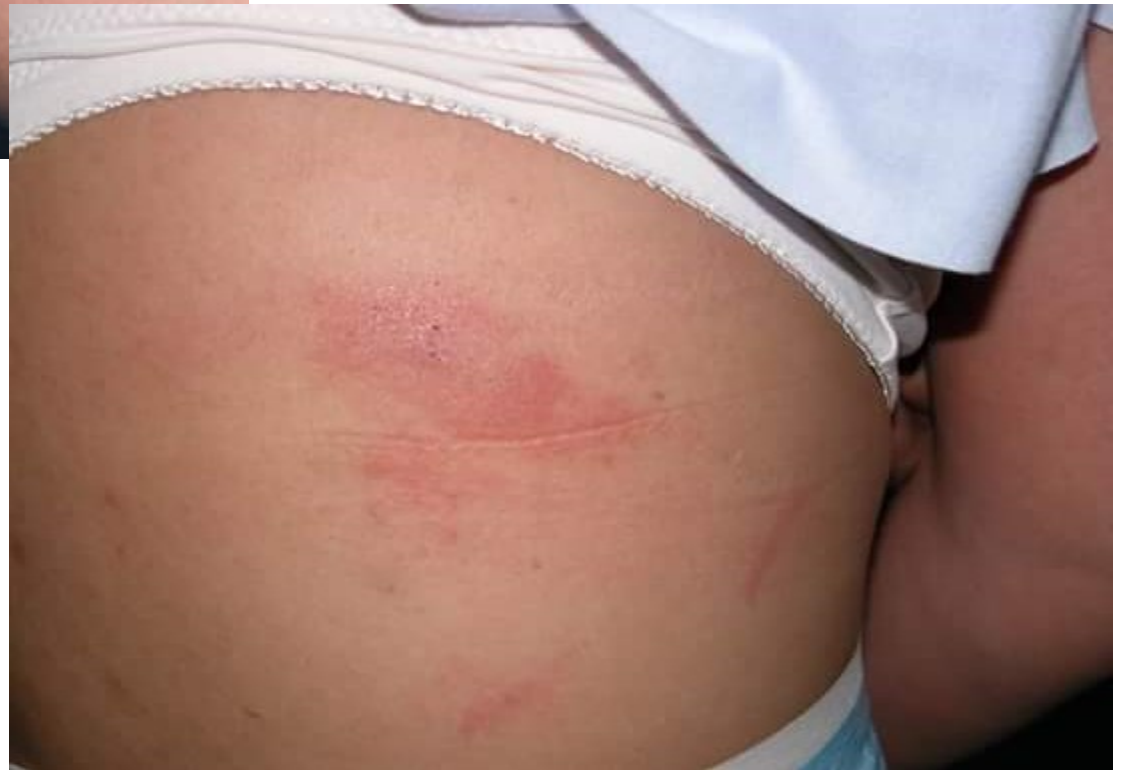

# Insect bite





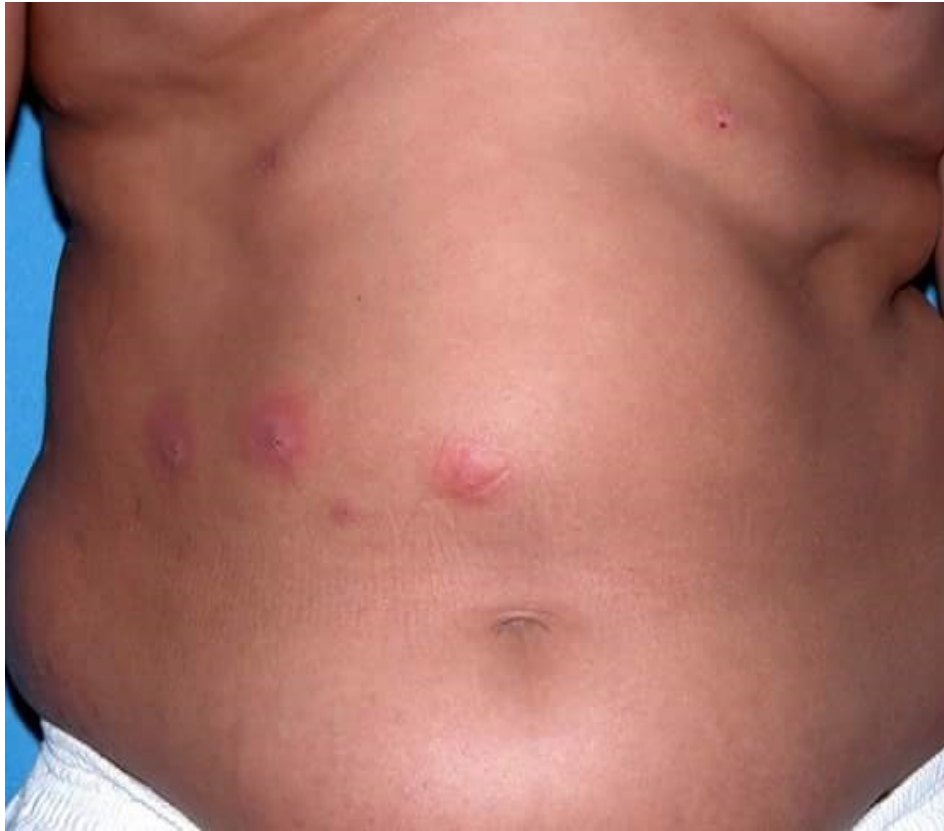

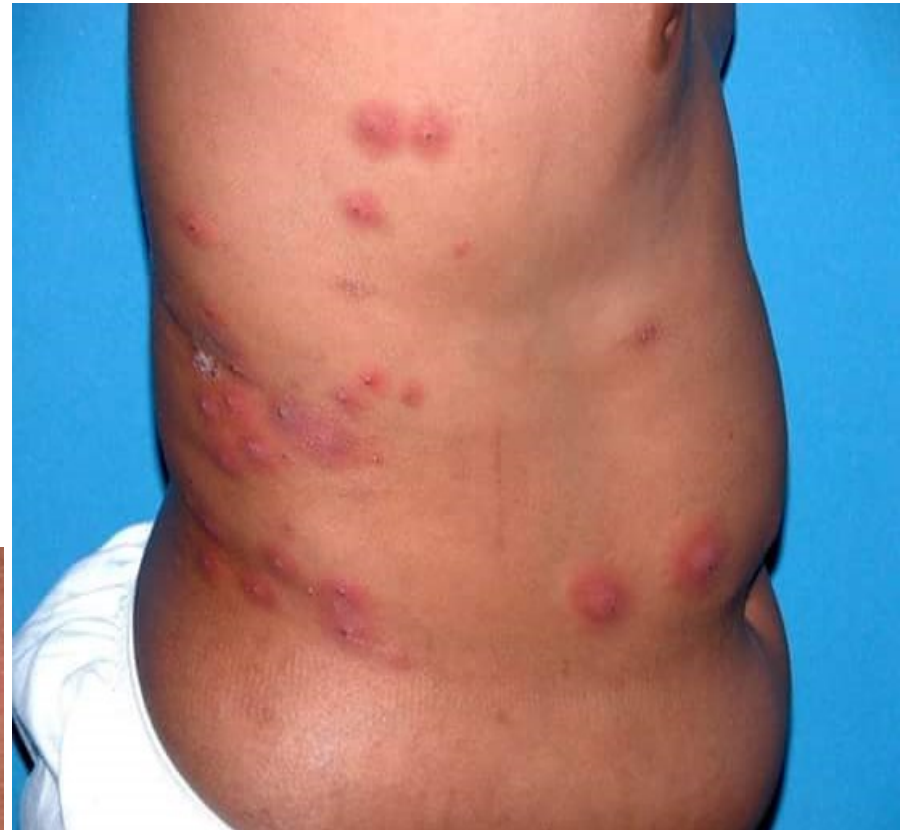

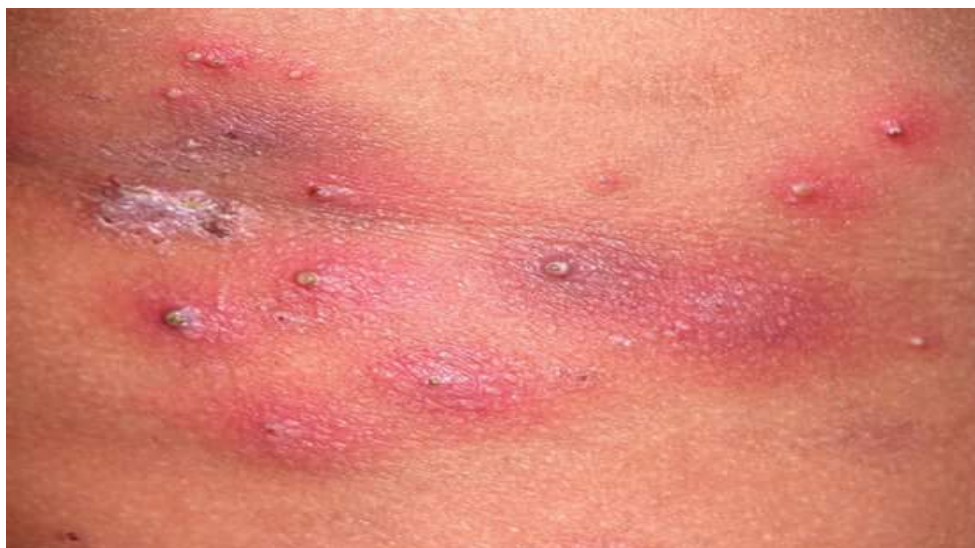

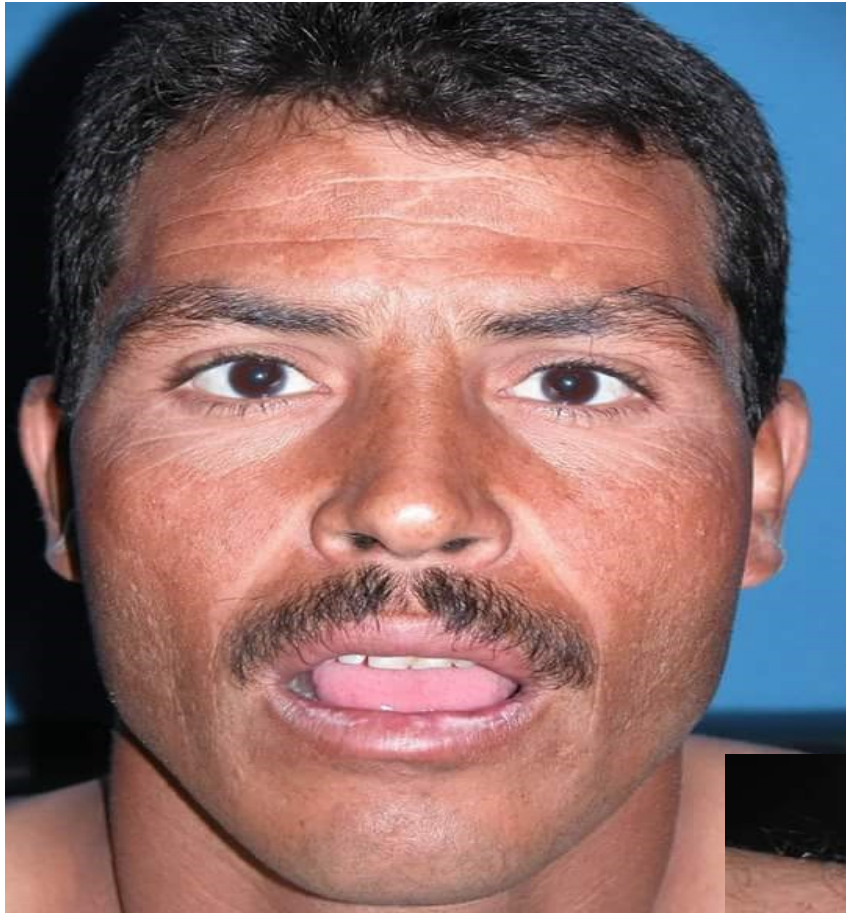

DLE







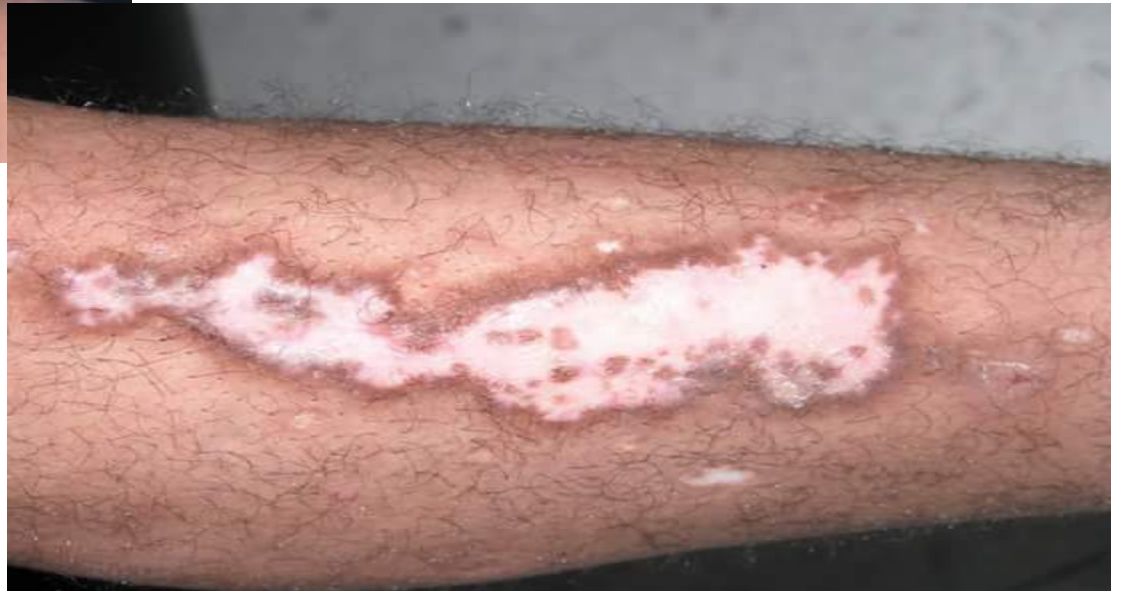

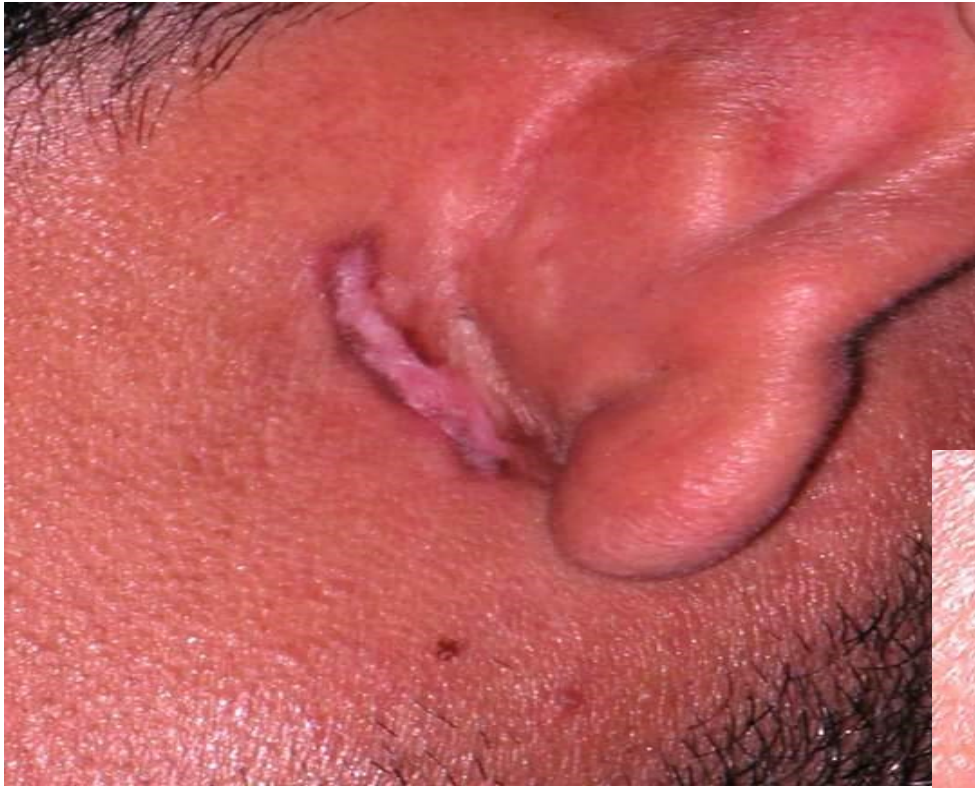

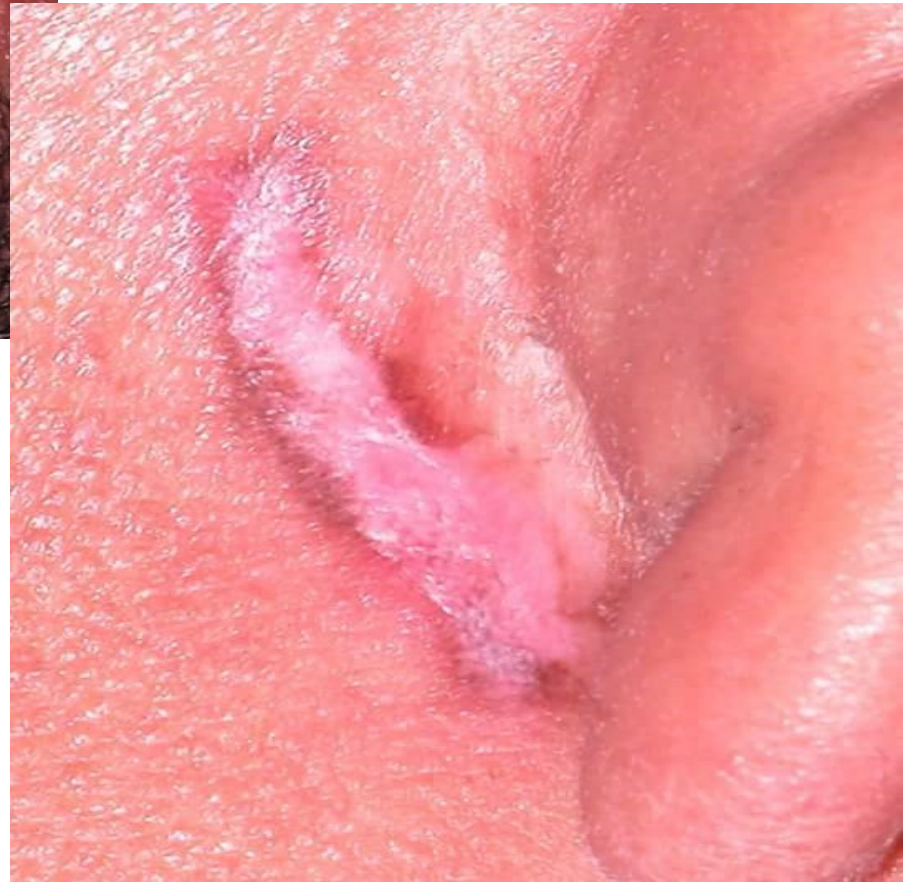

## Inflammatory edema







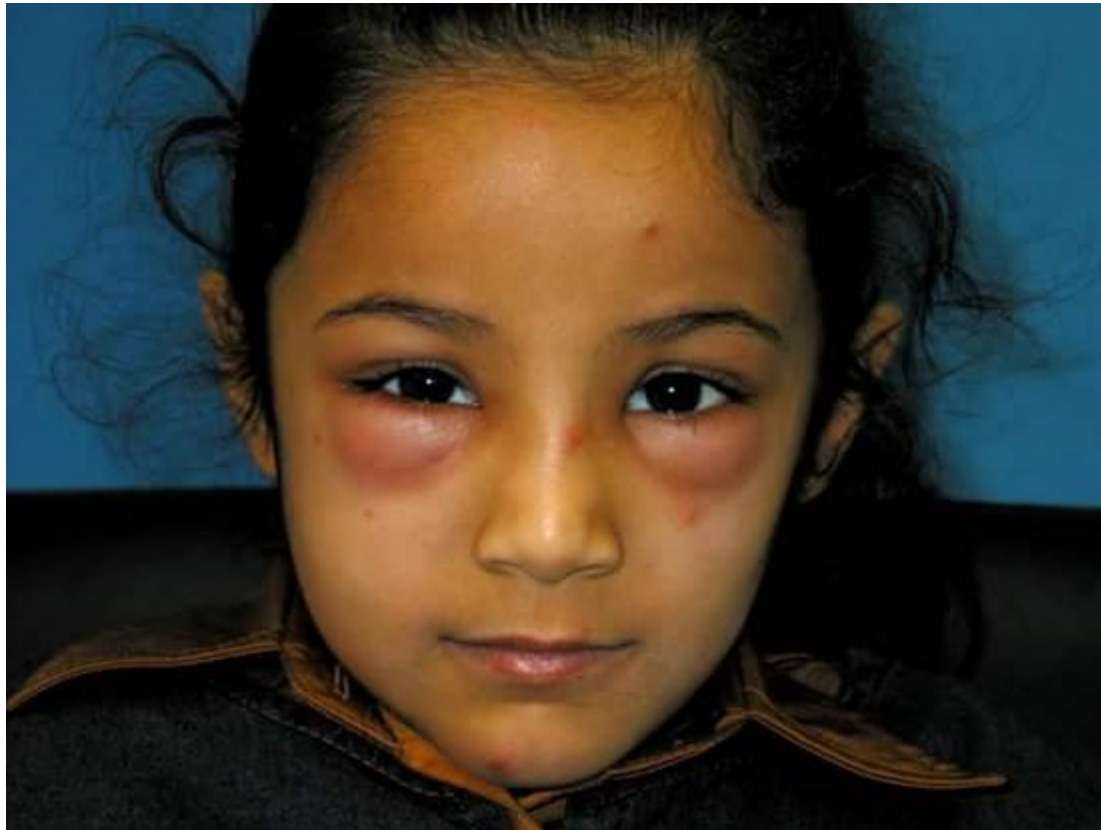

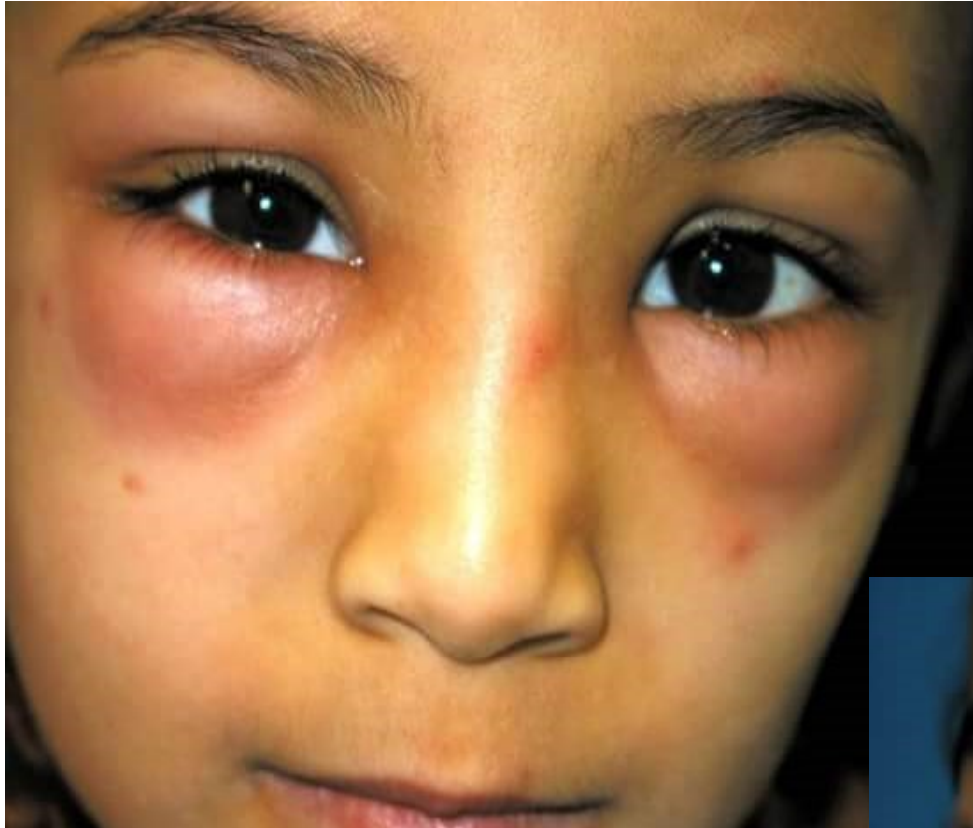

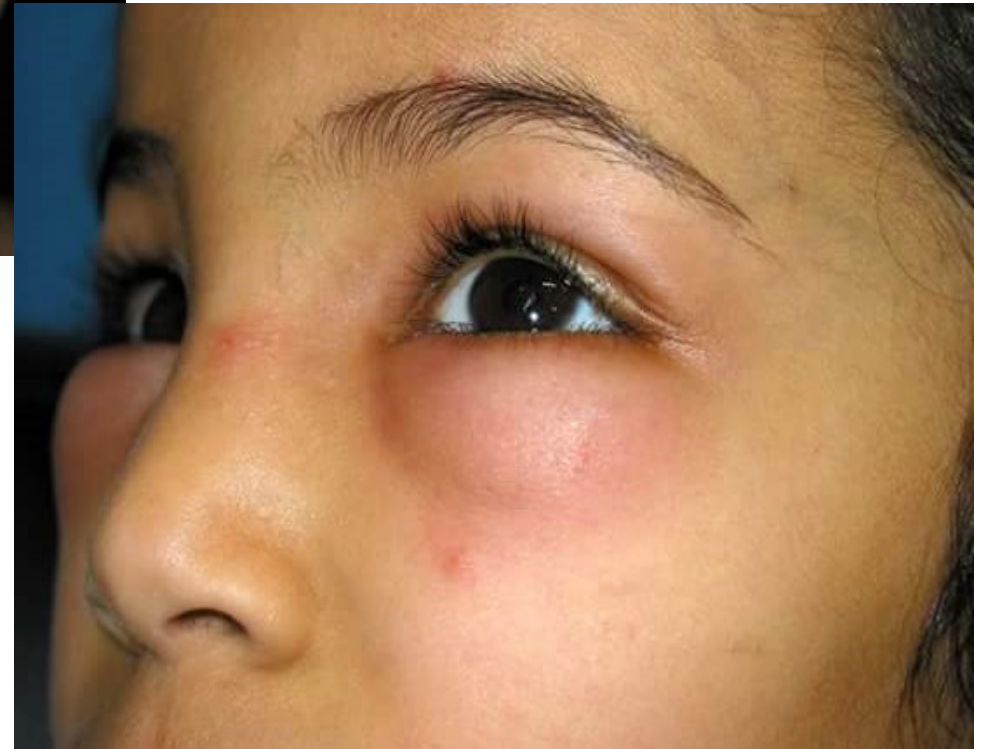

# Chicken pox



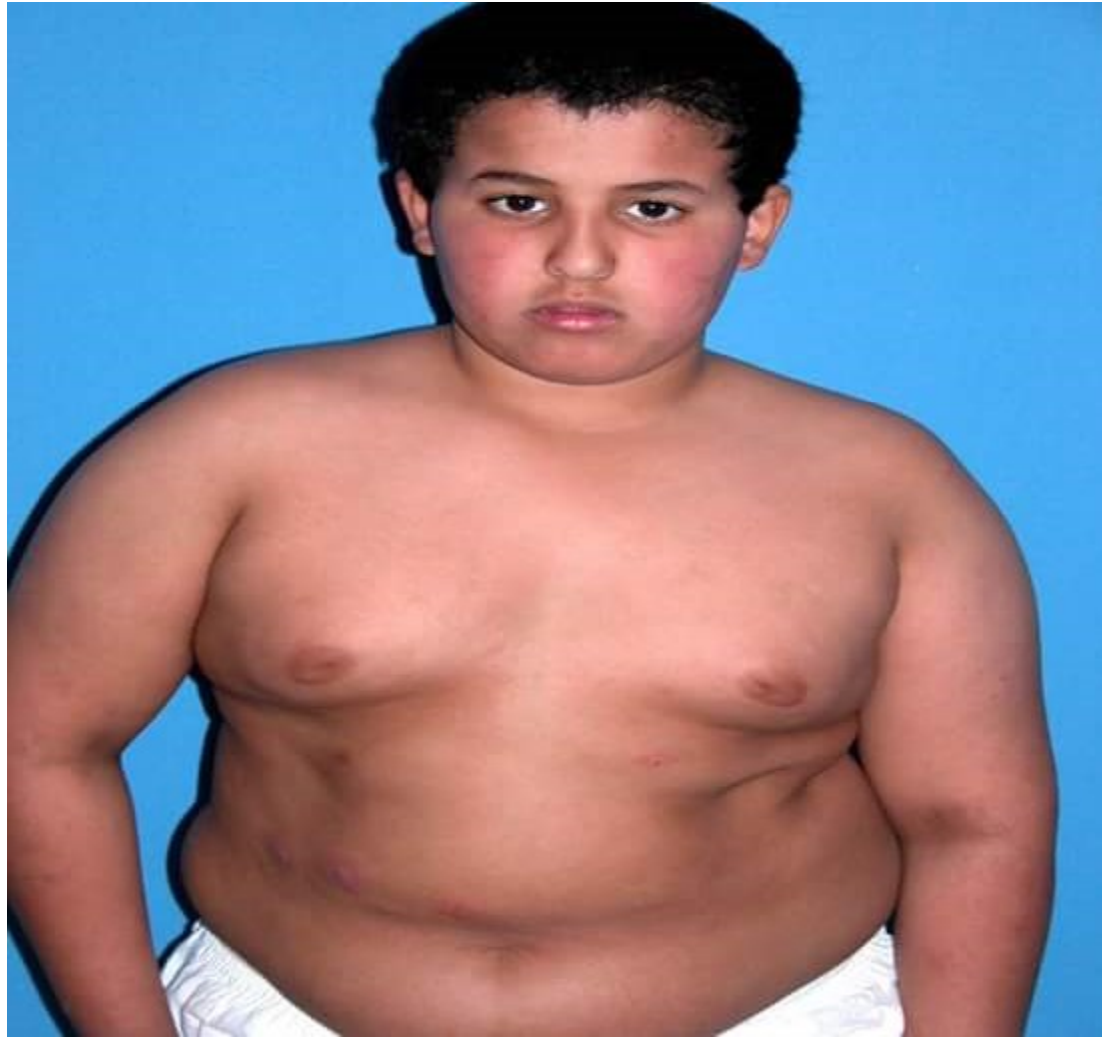

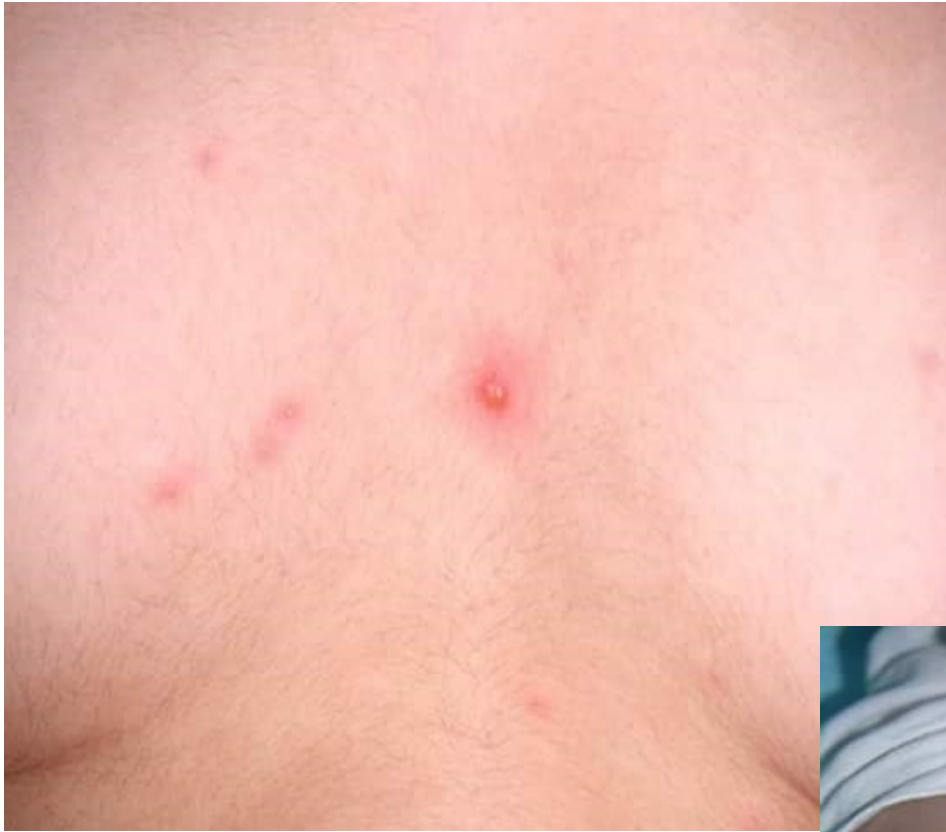

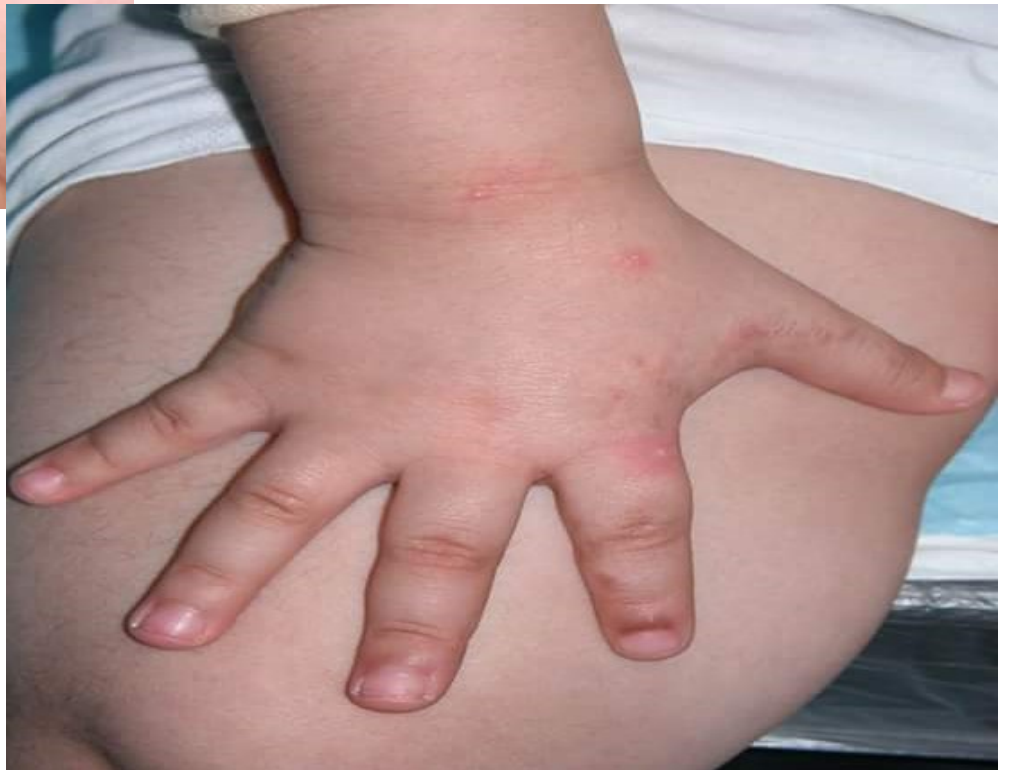

## Dystrophic epidermolysis bullosa





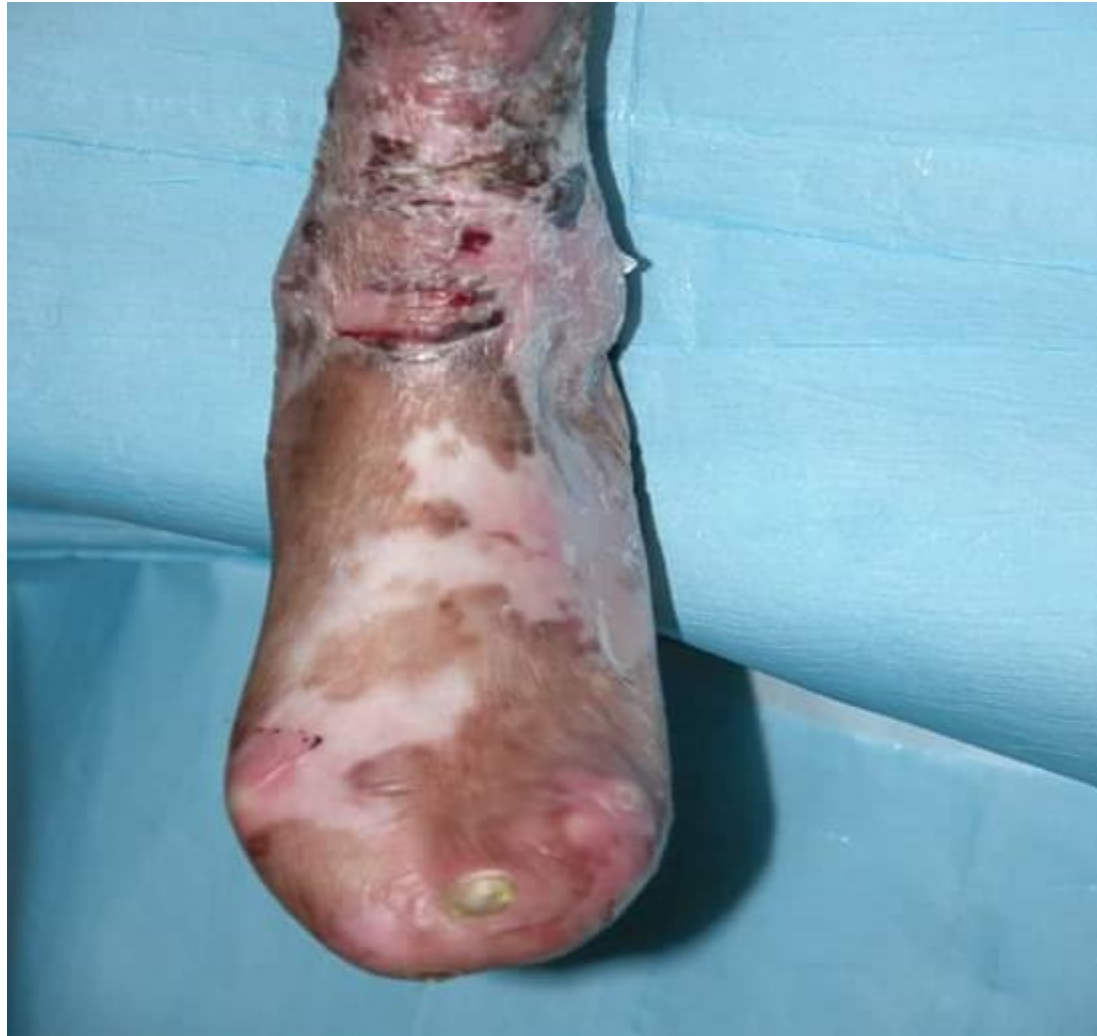

EM





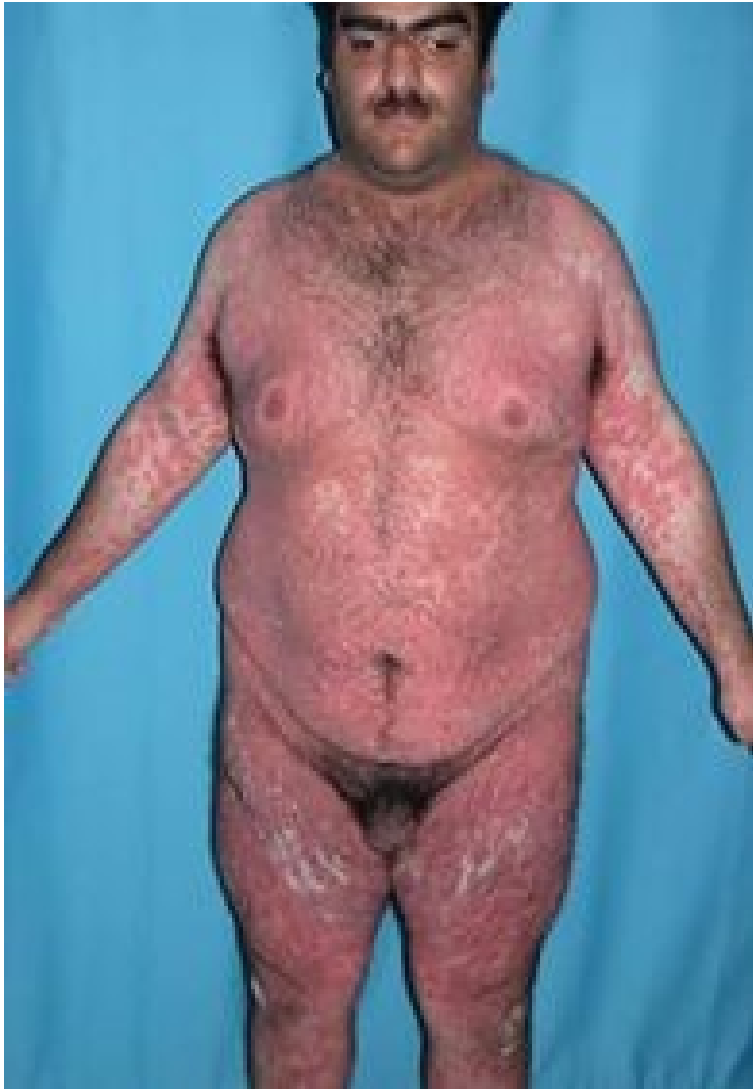

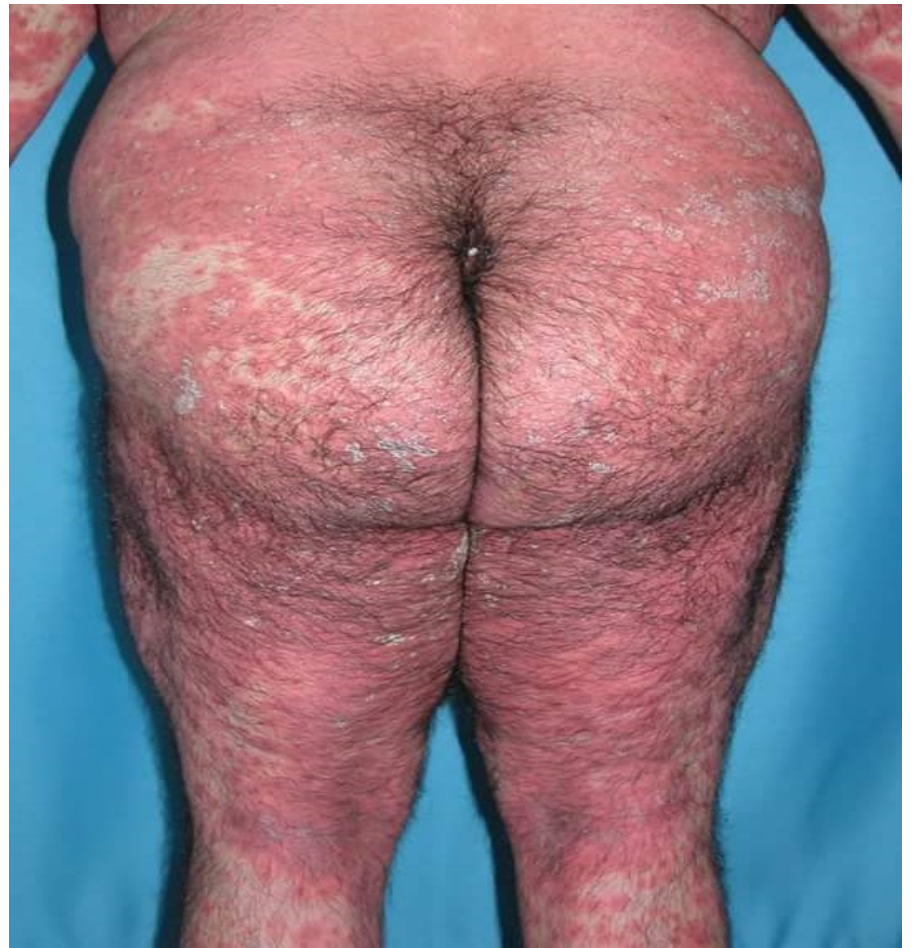

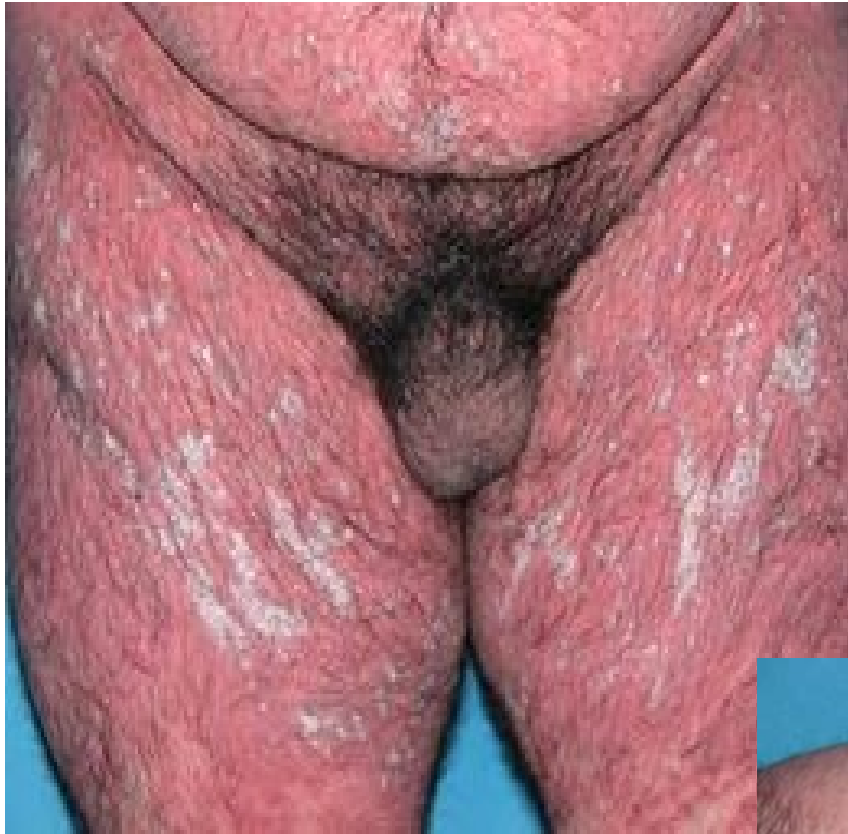

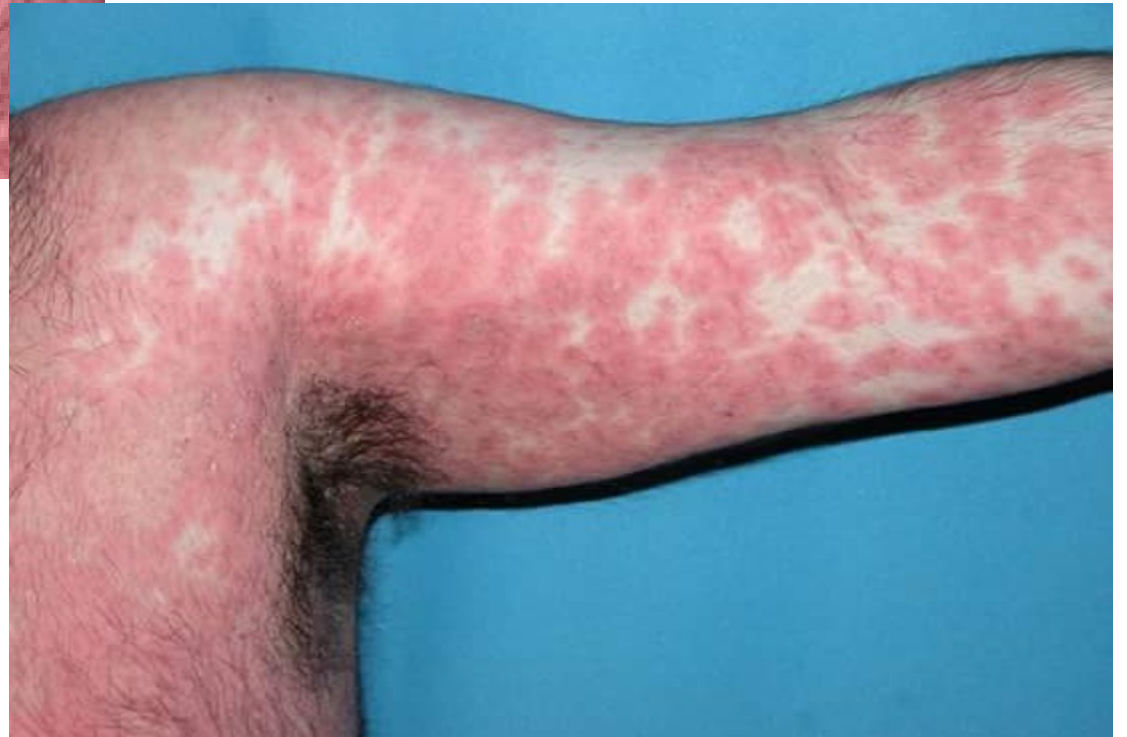

EM







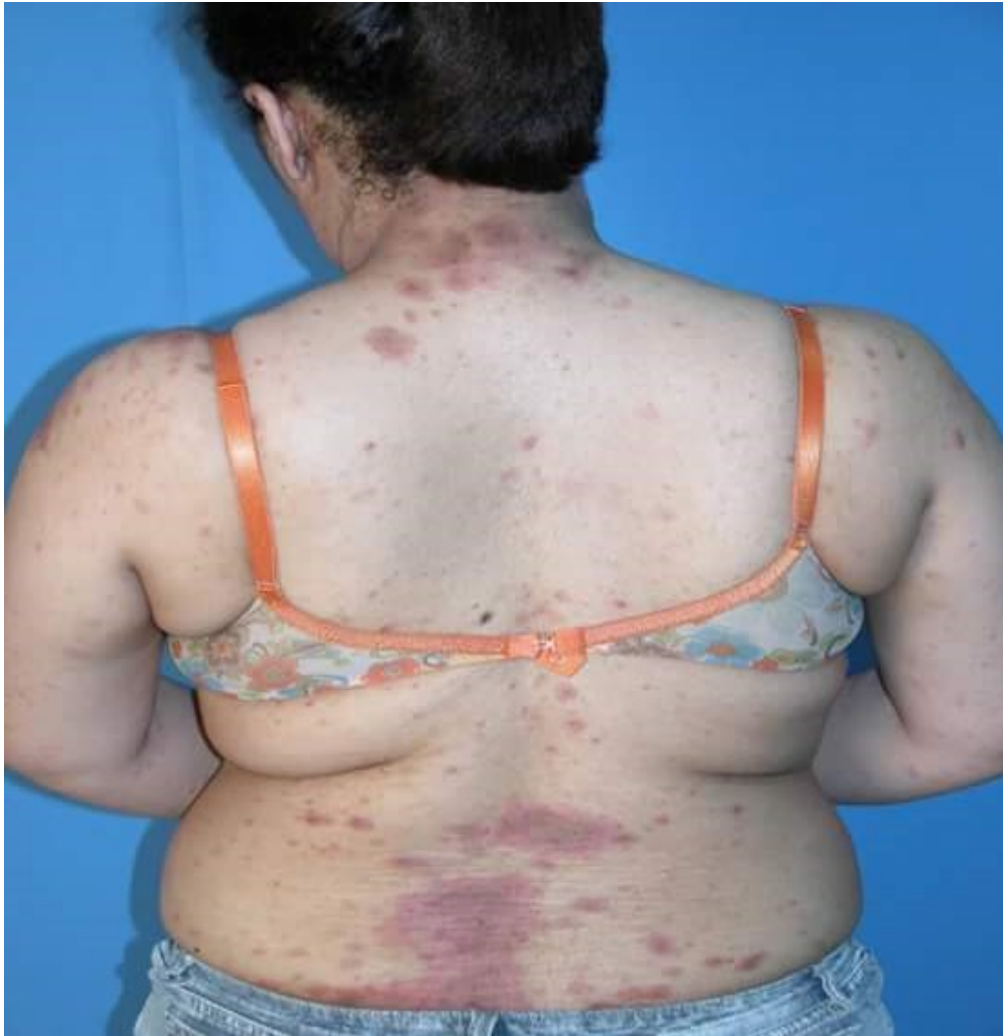

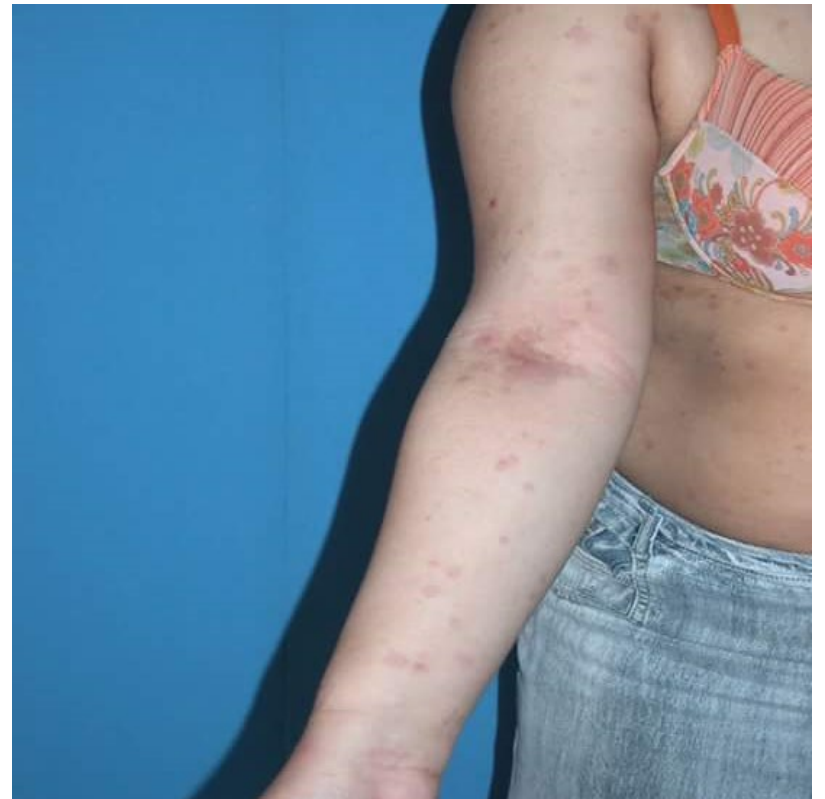

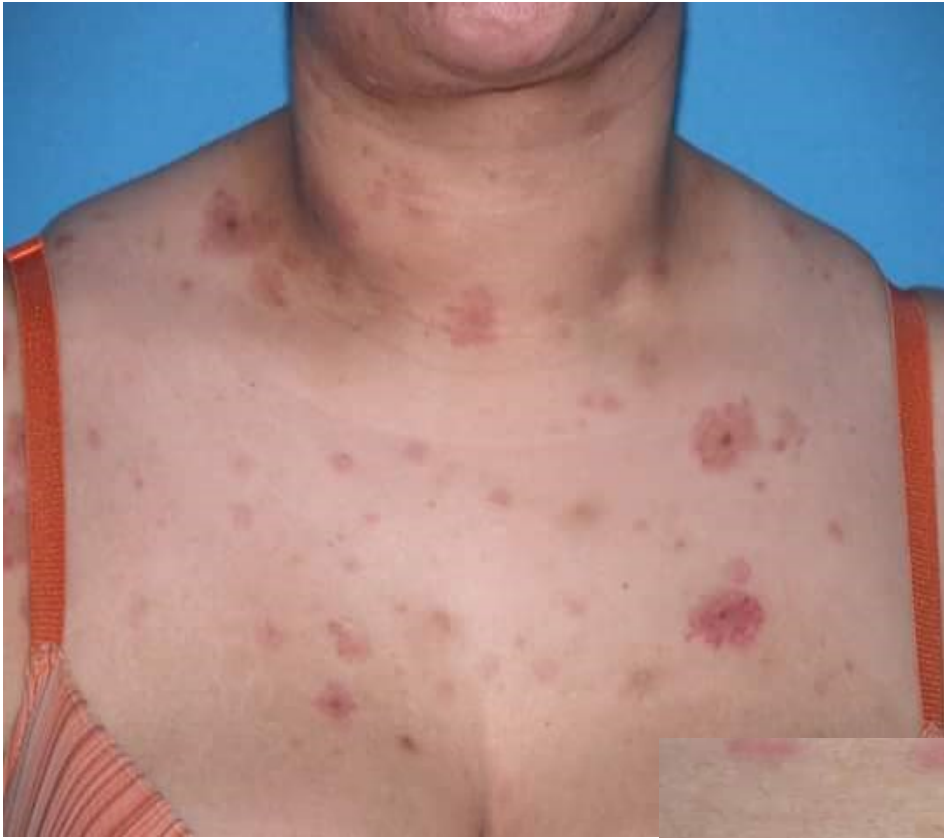

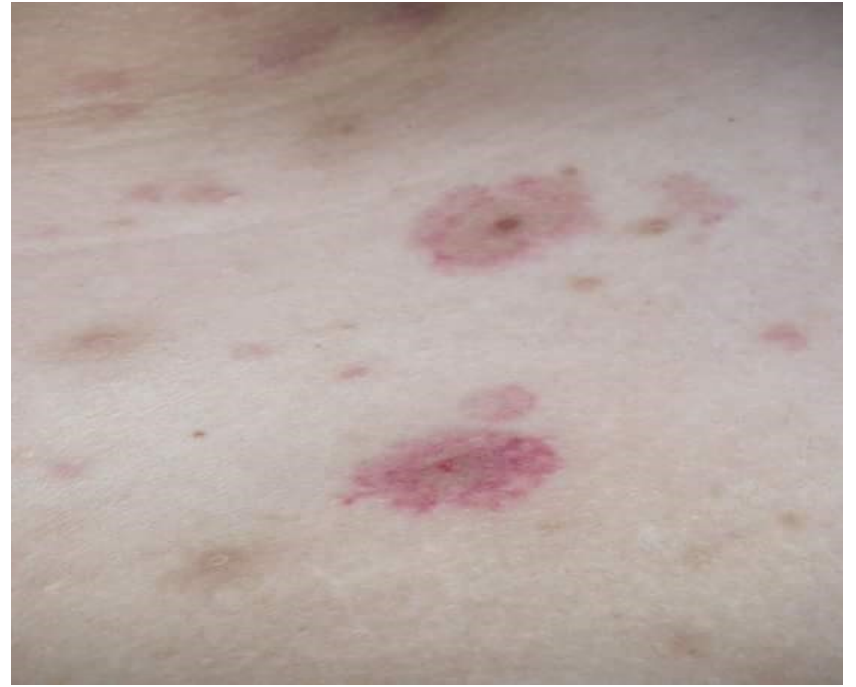

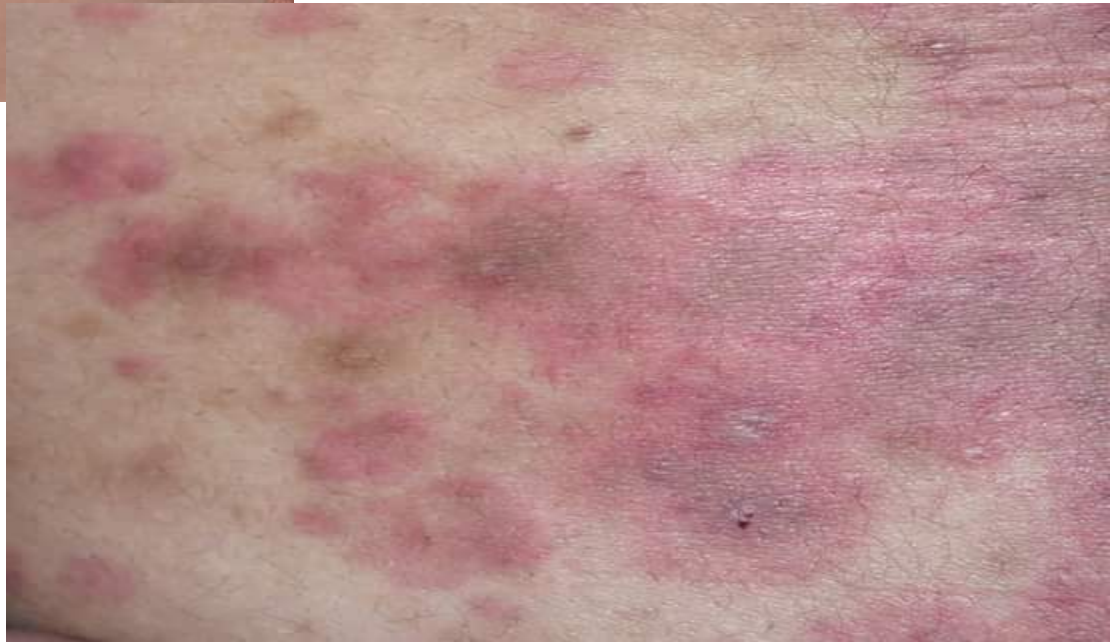

EM









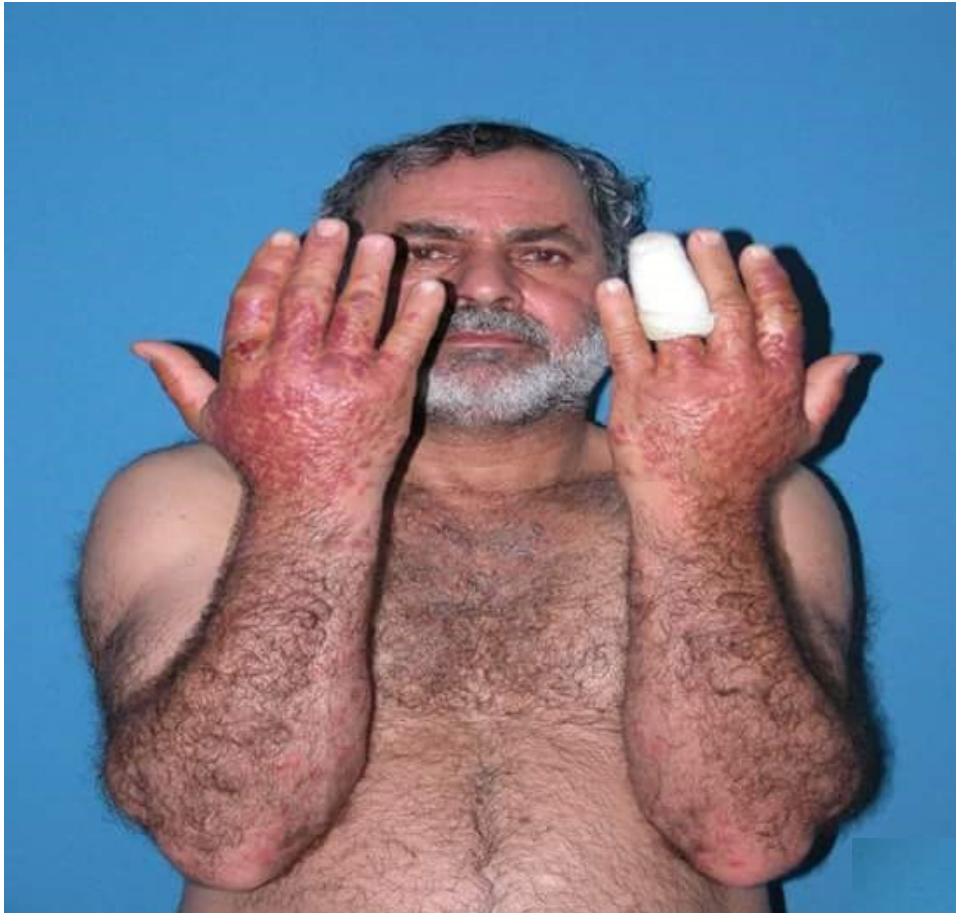

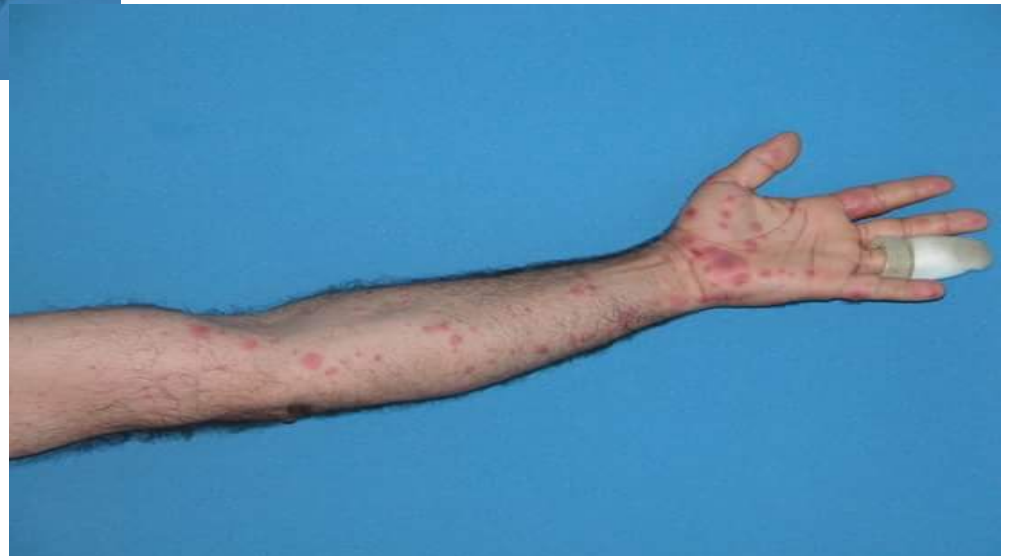

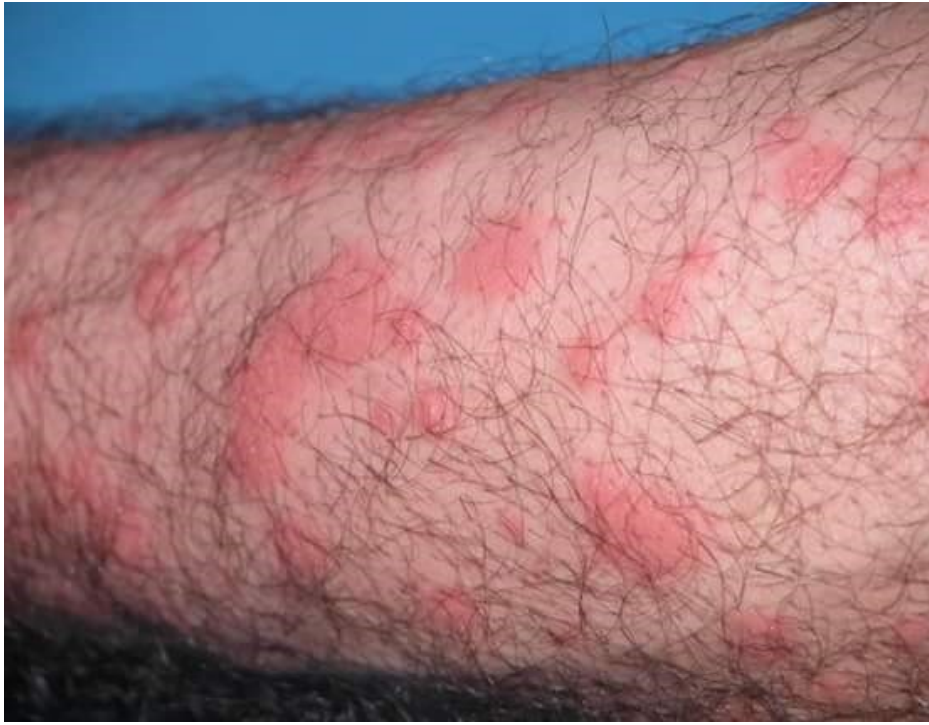

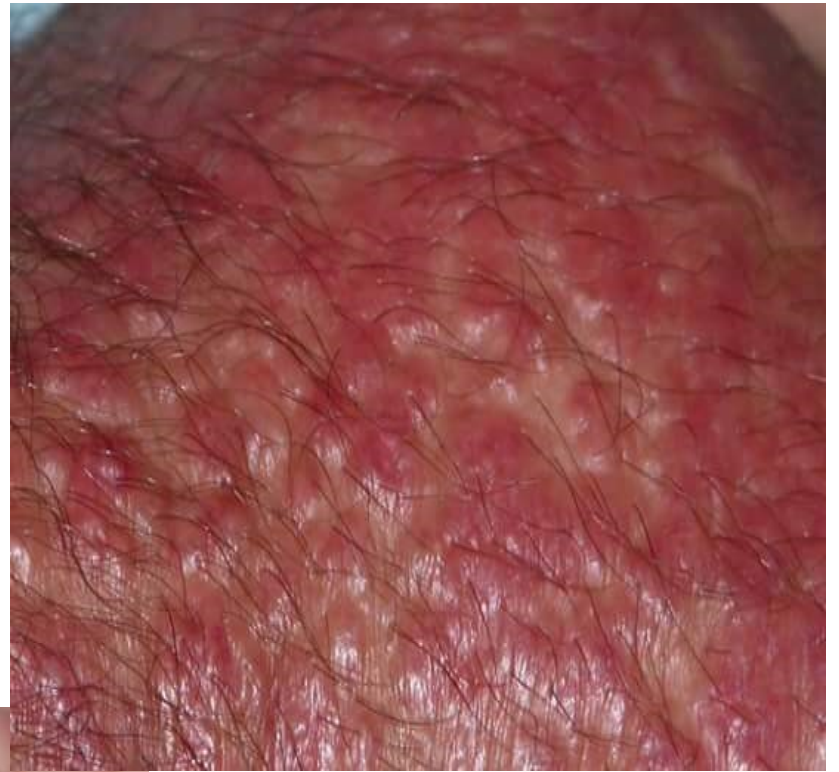

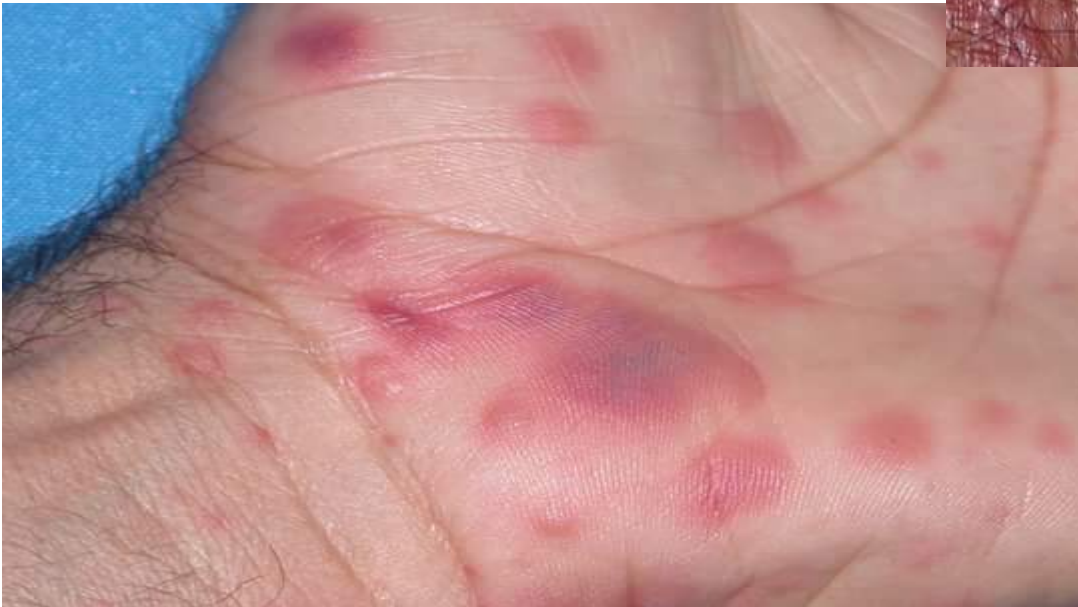

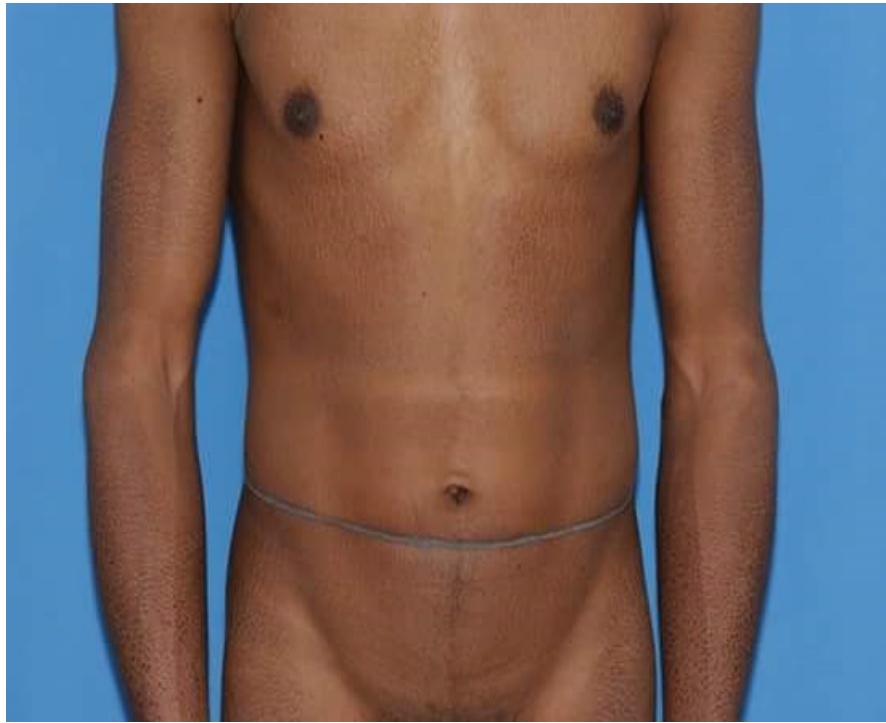

Lamellar  
ichthyosis







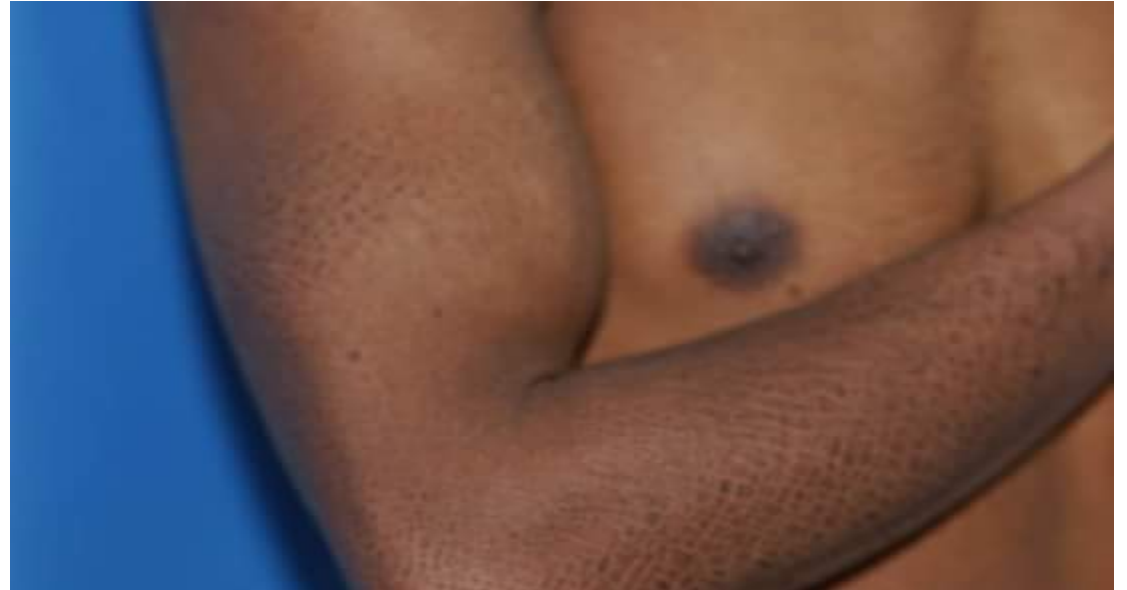

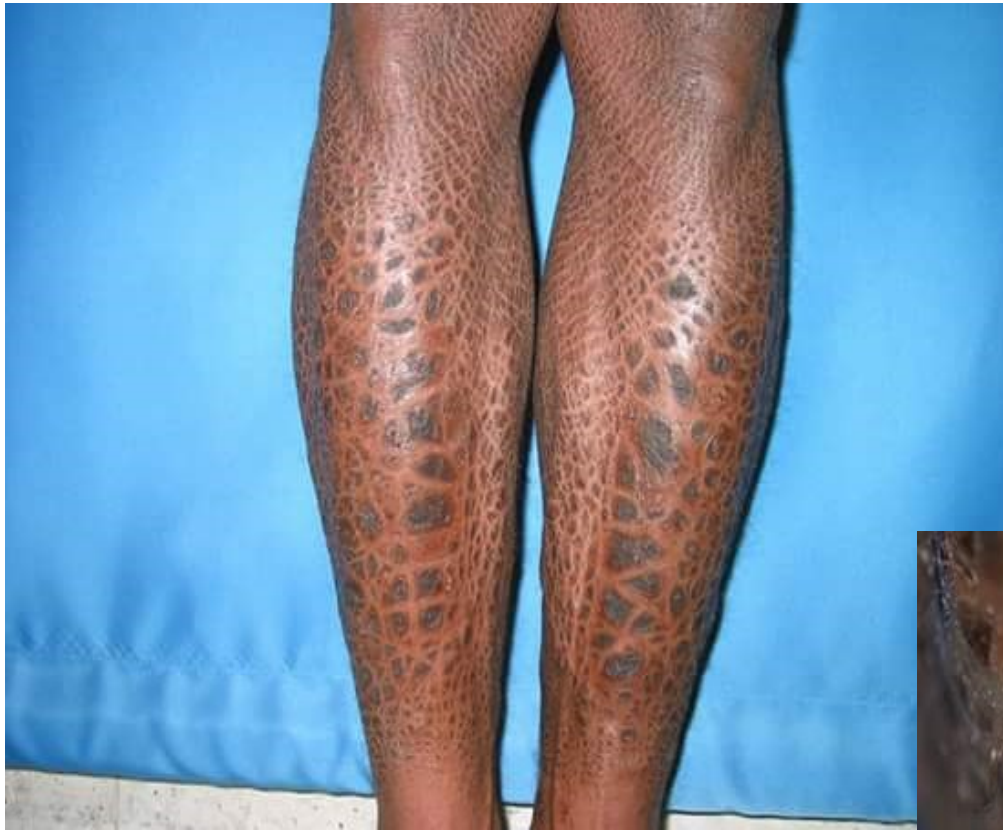

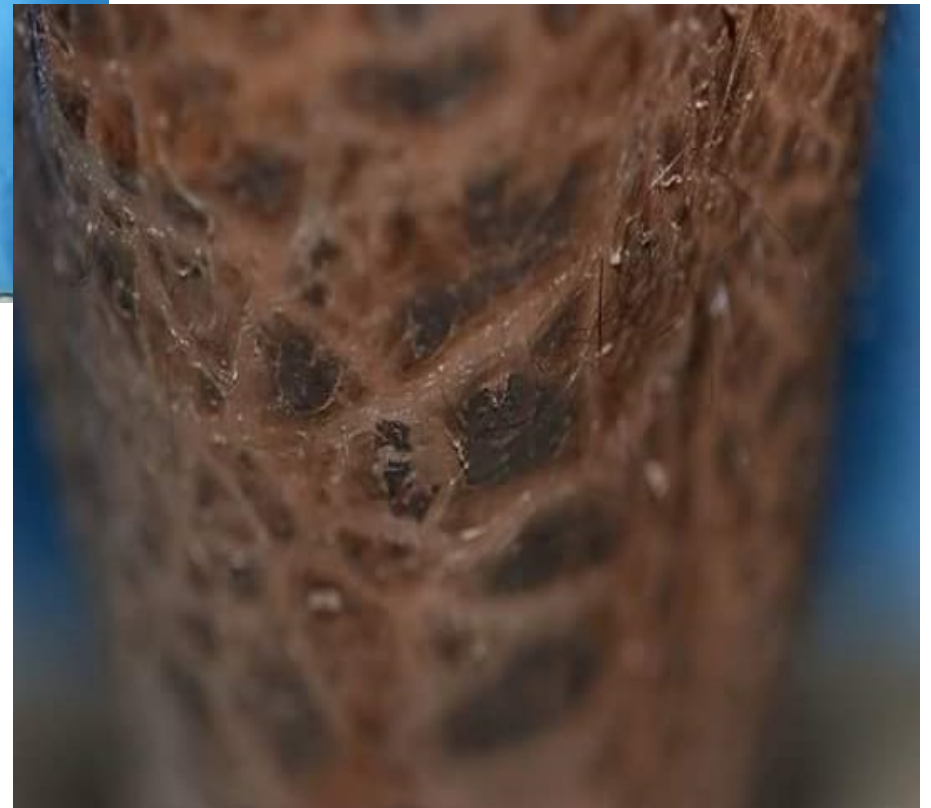

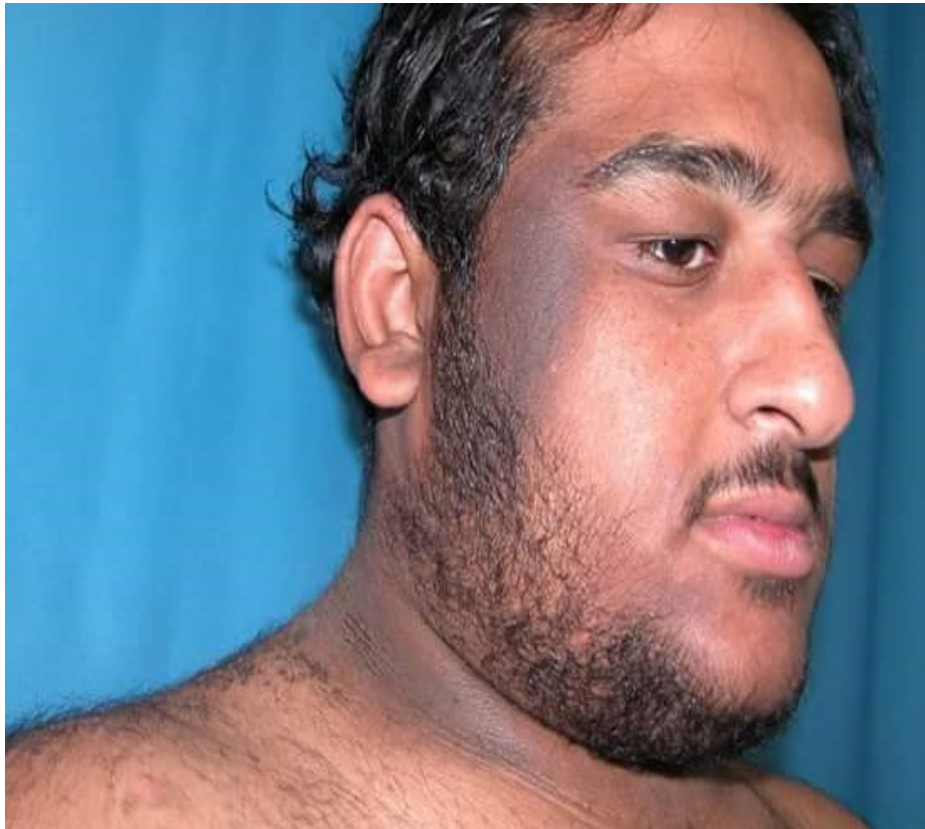

Acanthosis  
nigricans







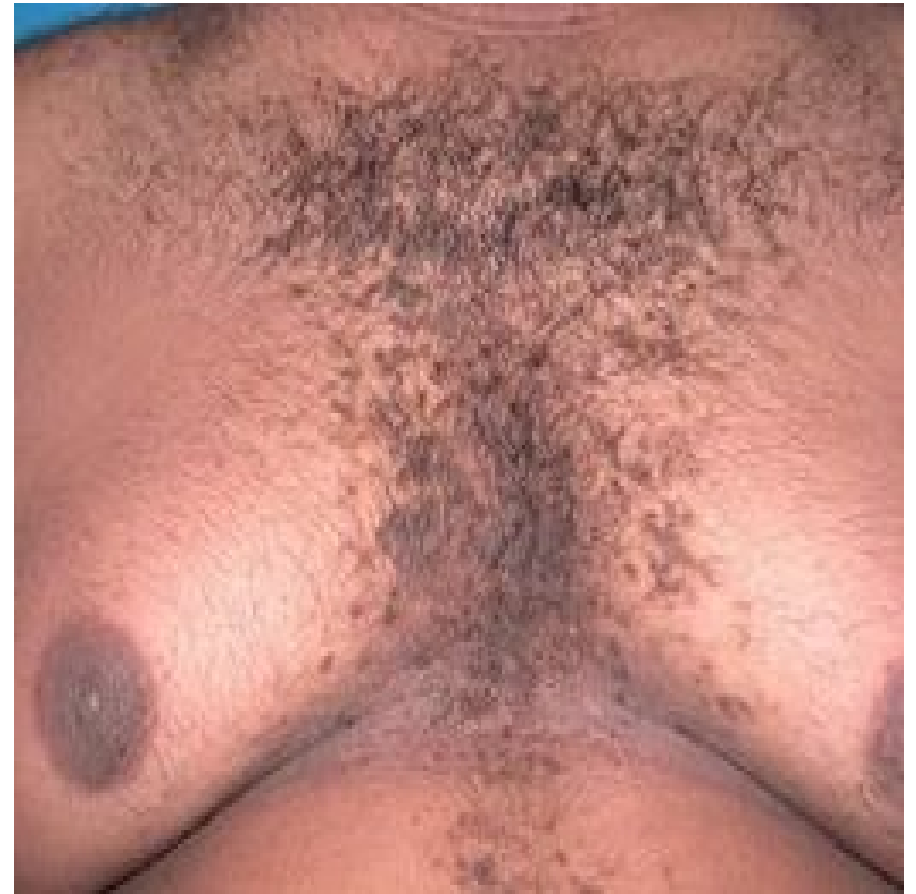

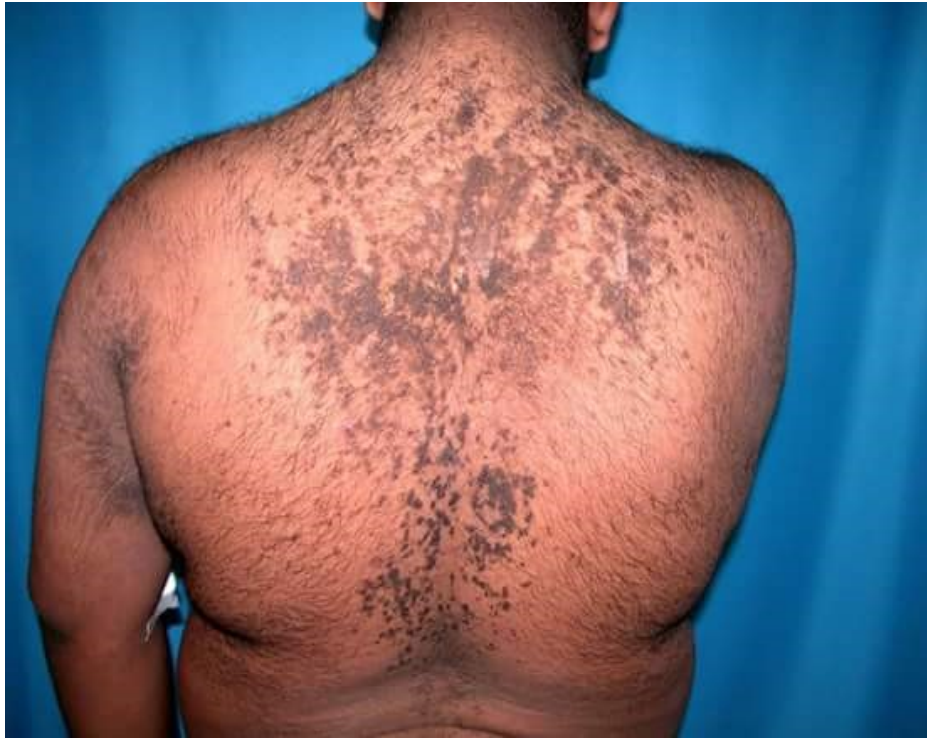

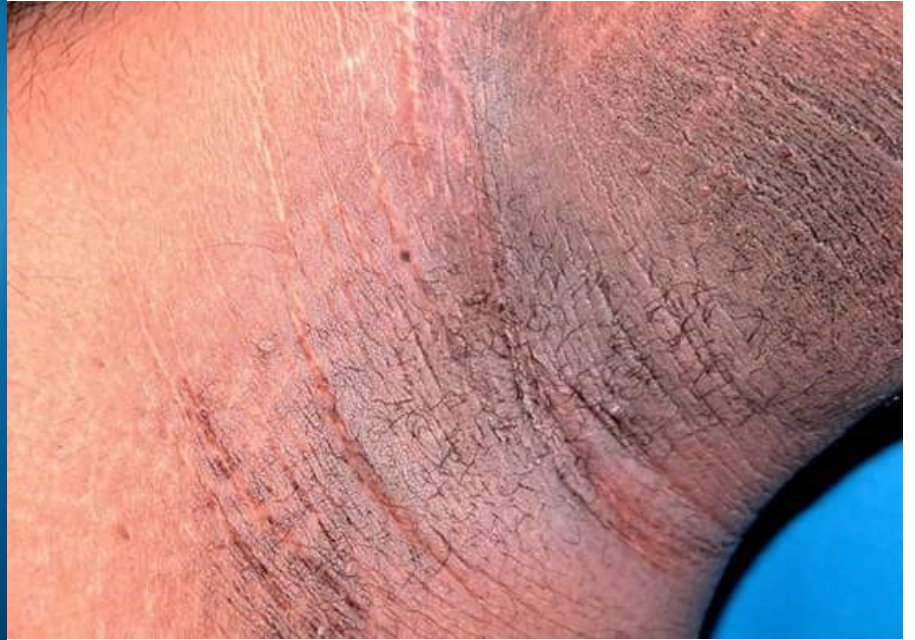

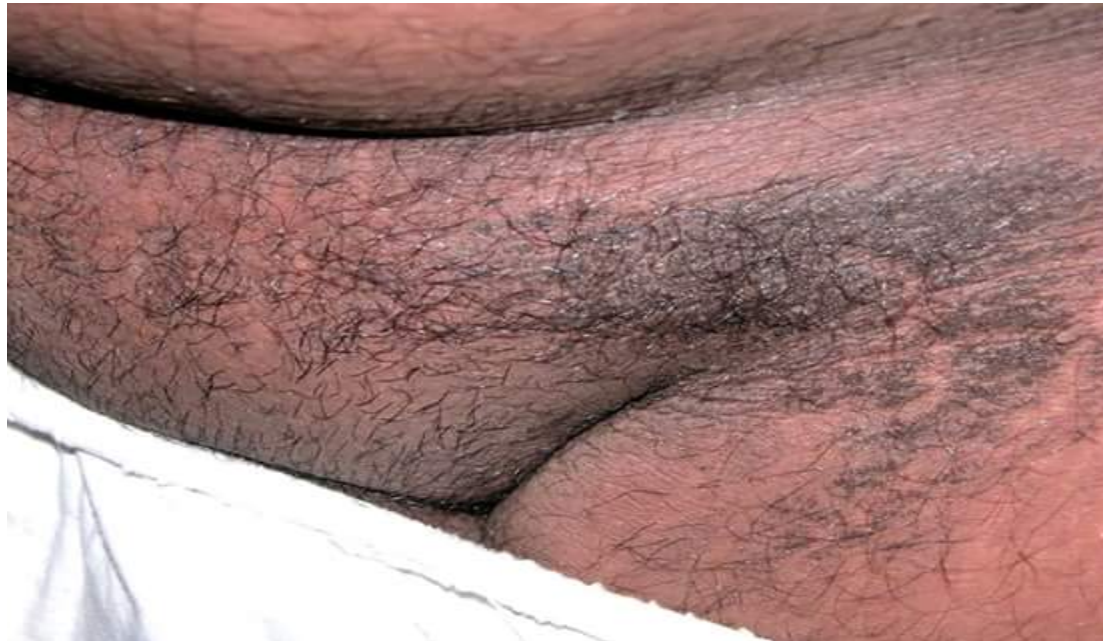

# Acanthosis nigricans



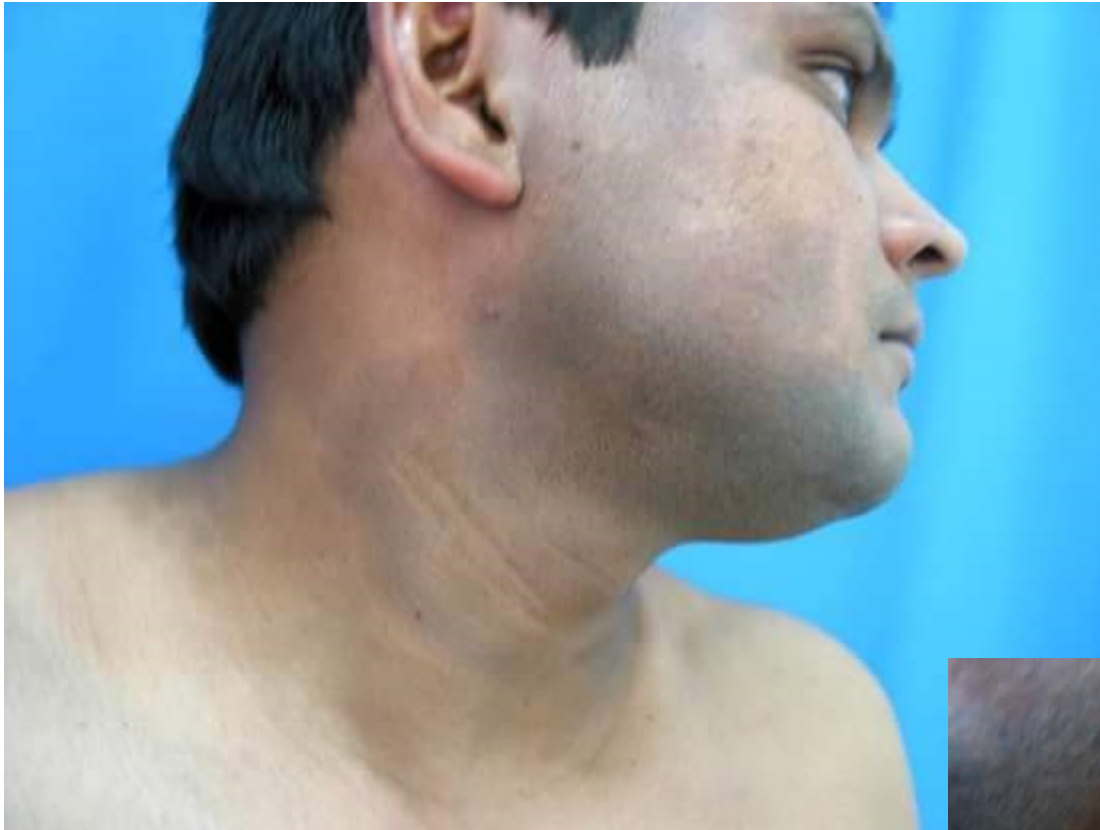

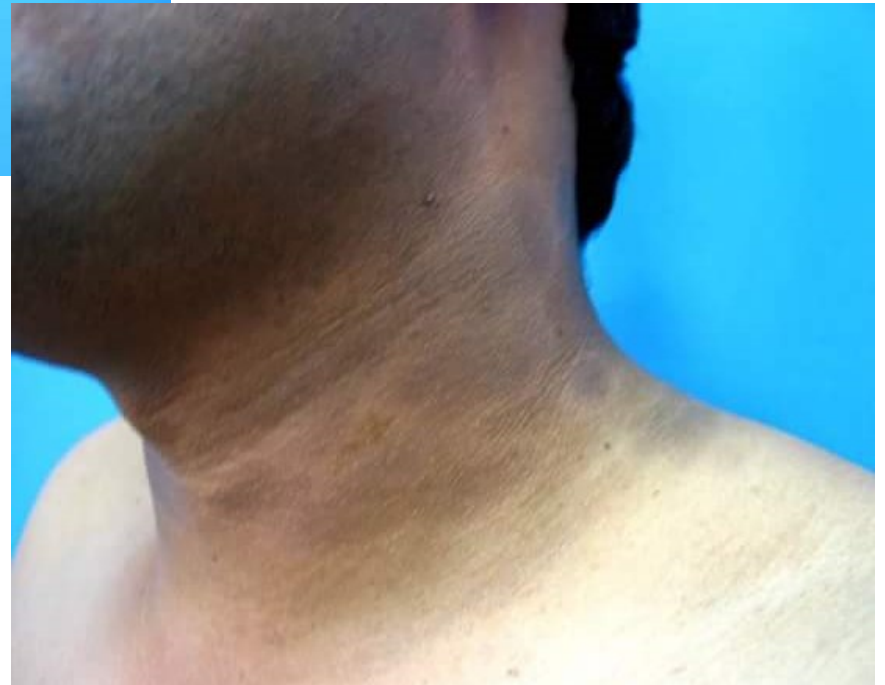

# Urticarial vasculitis







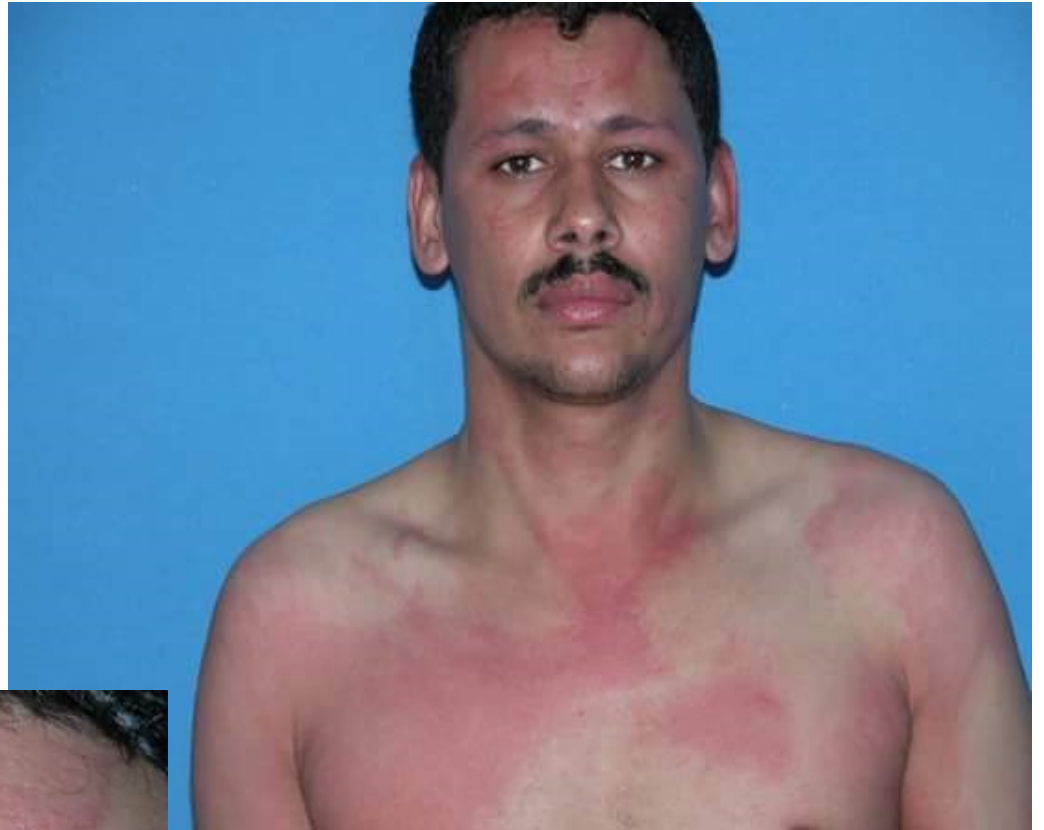

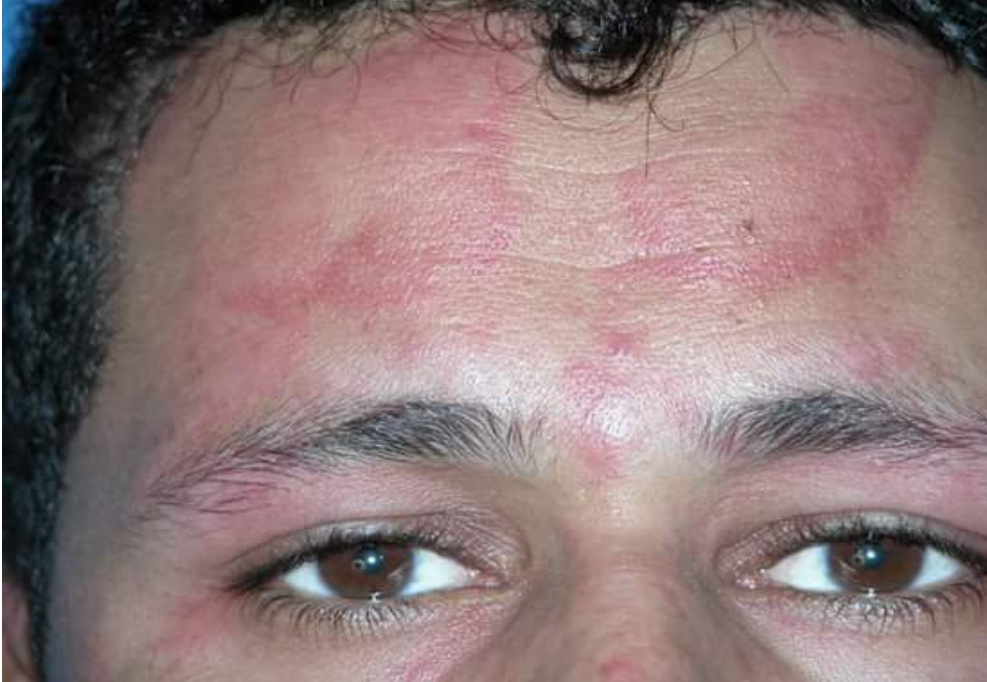

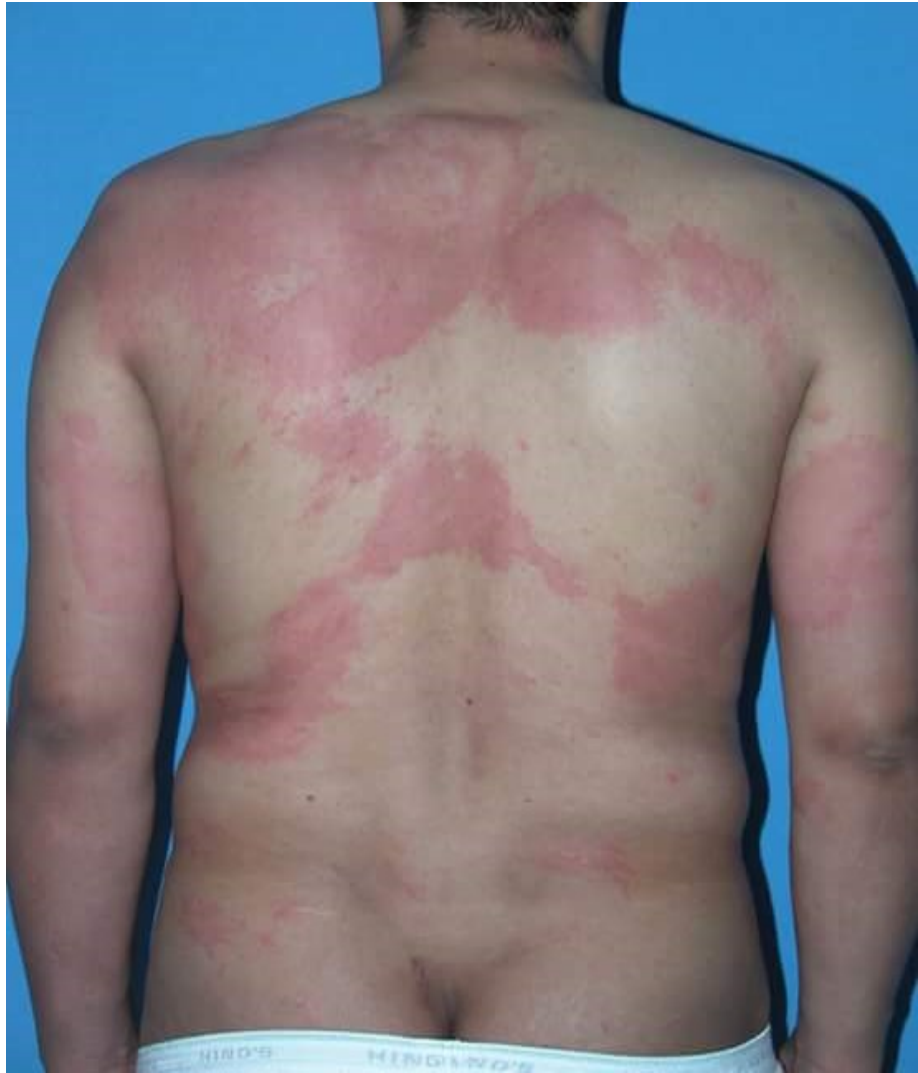

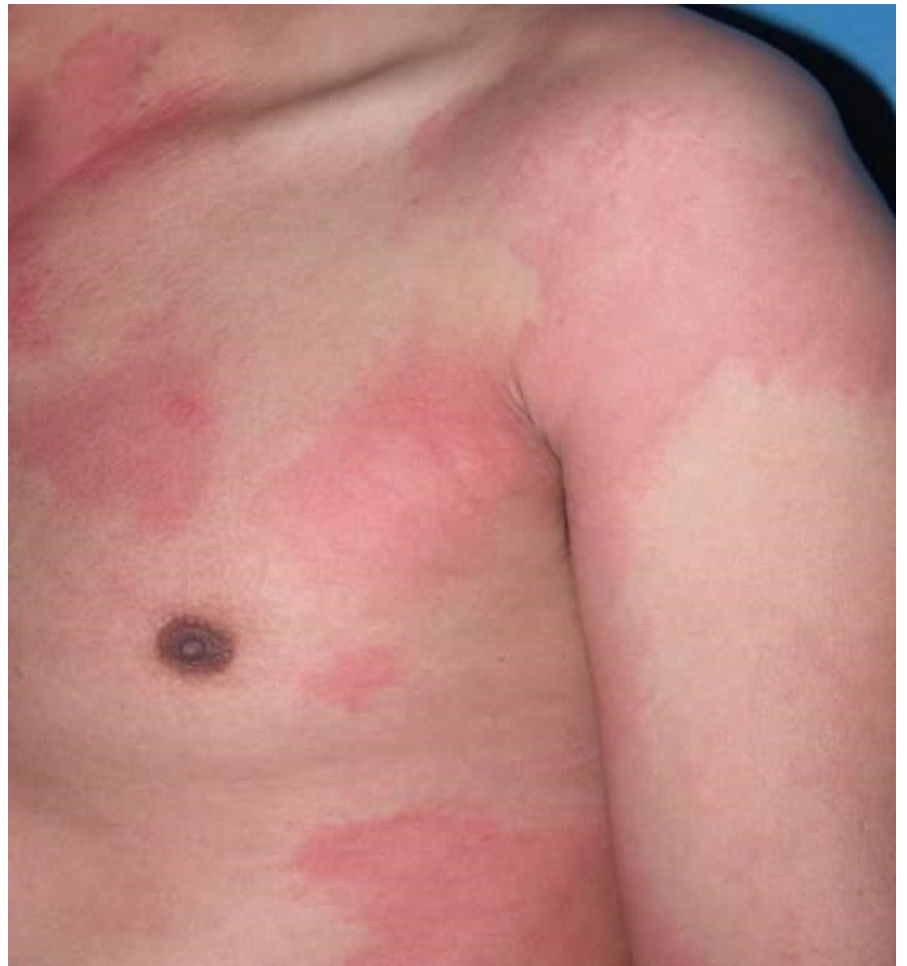

# Secondary syphilis



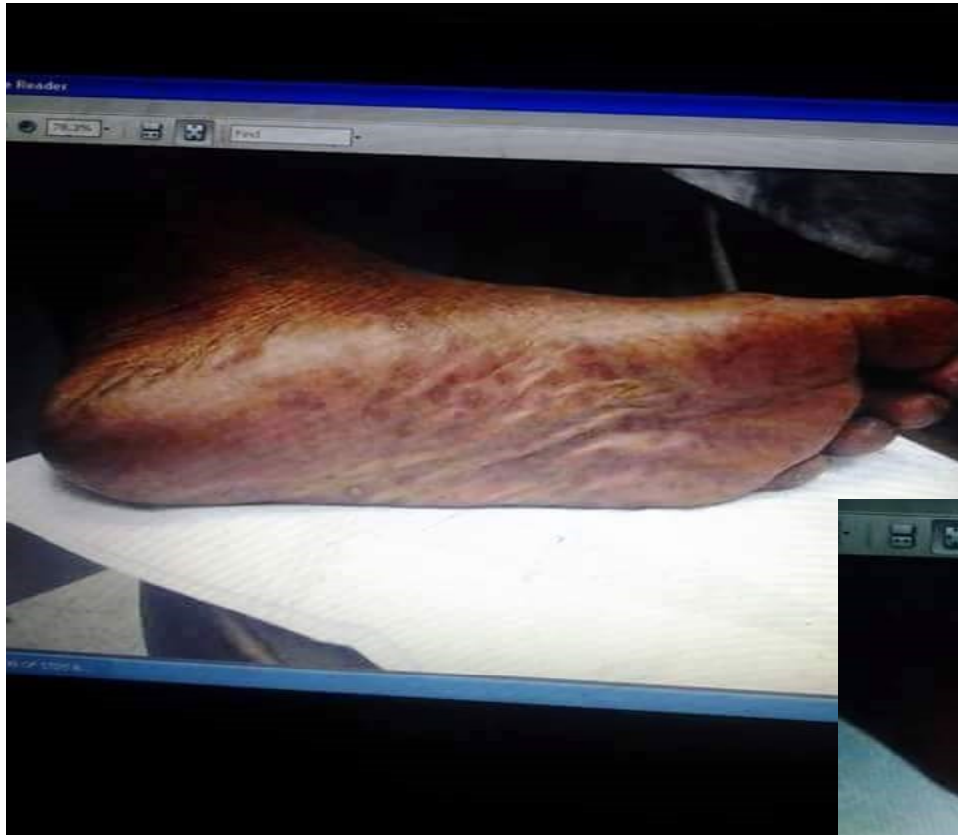

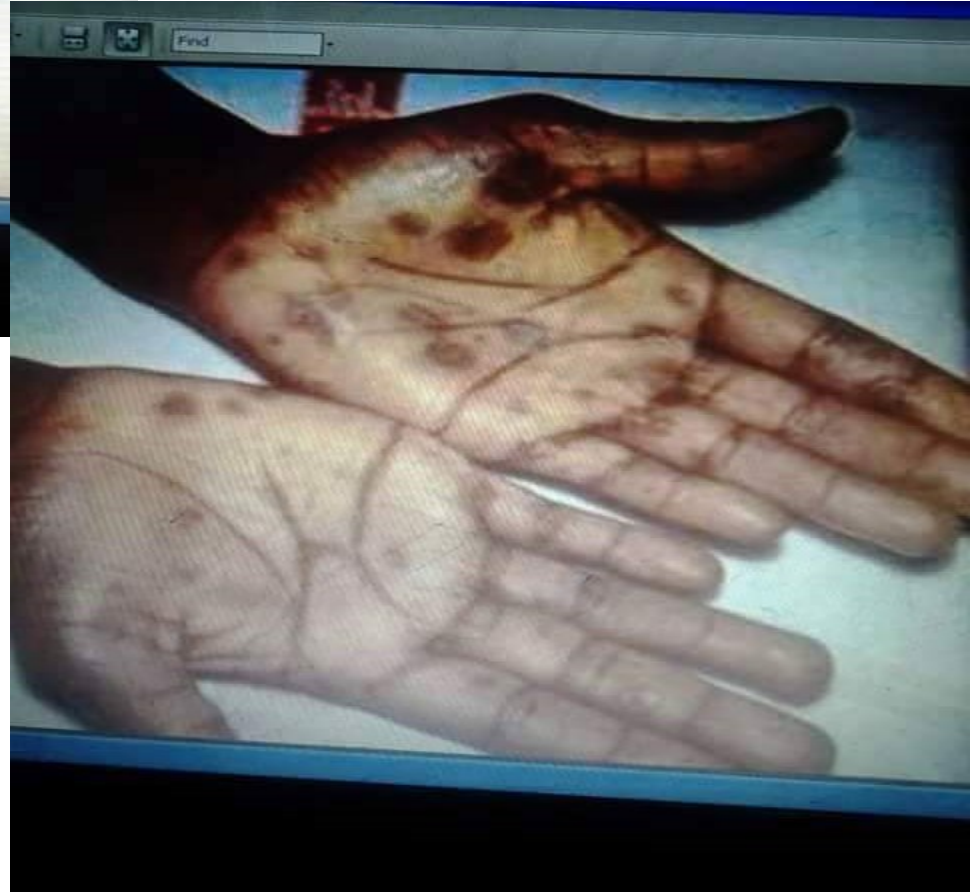

morphea





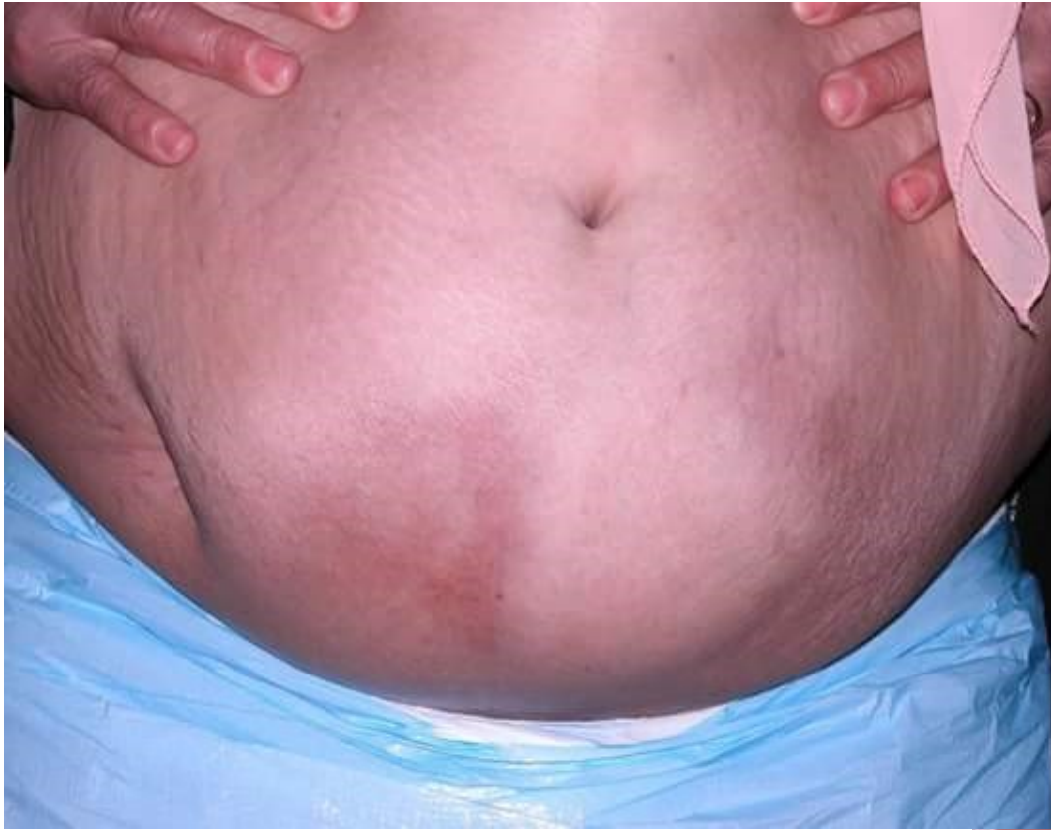

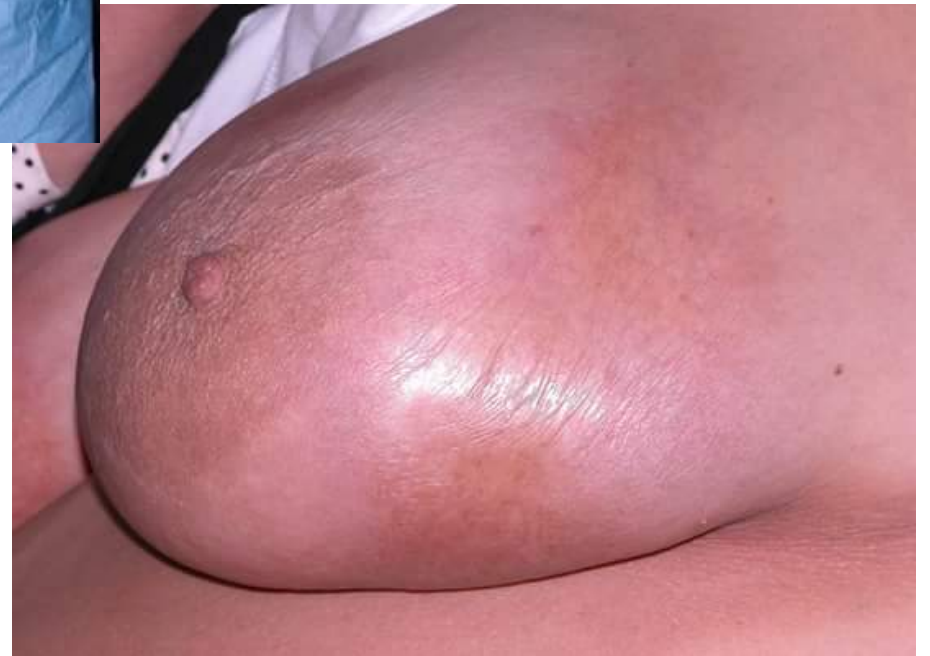

morphea





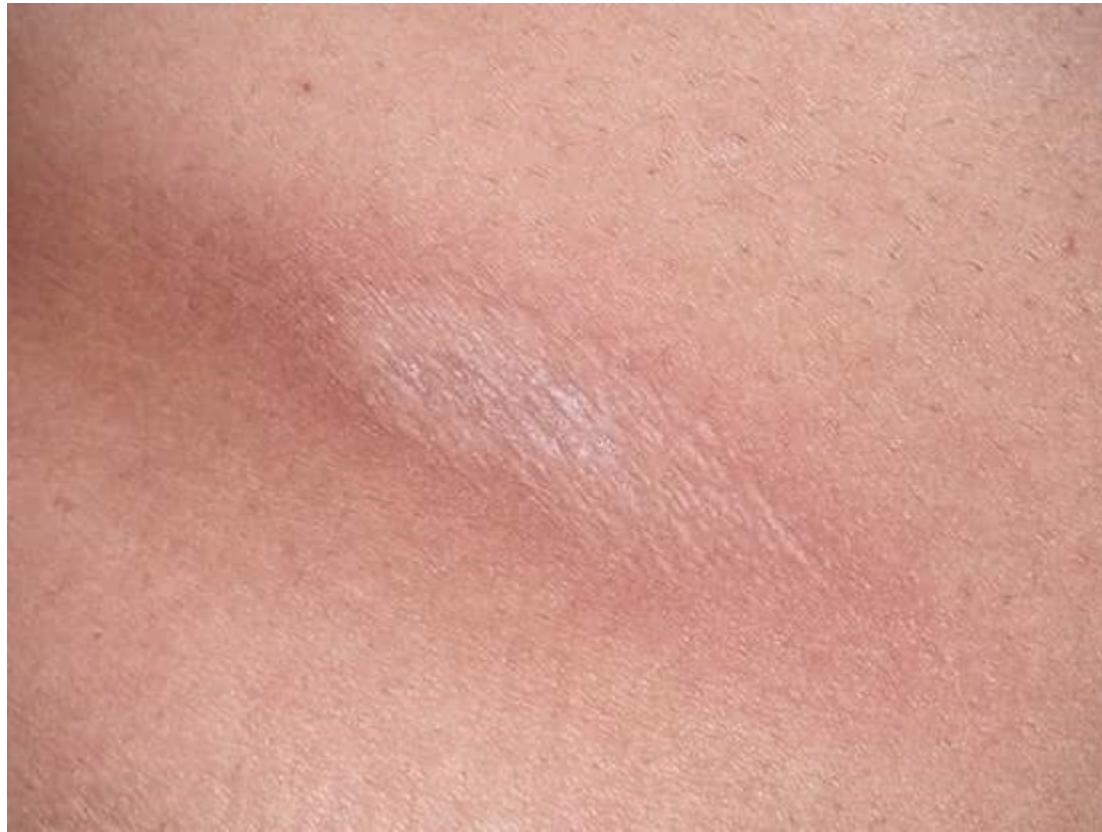

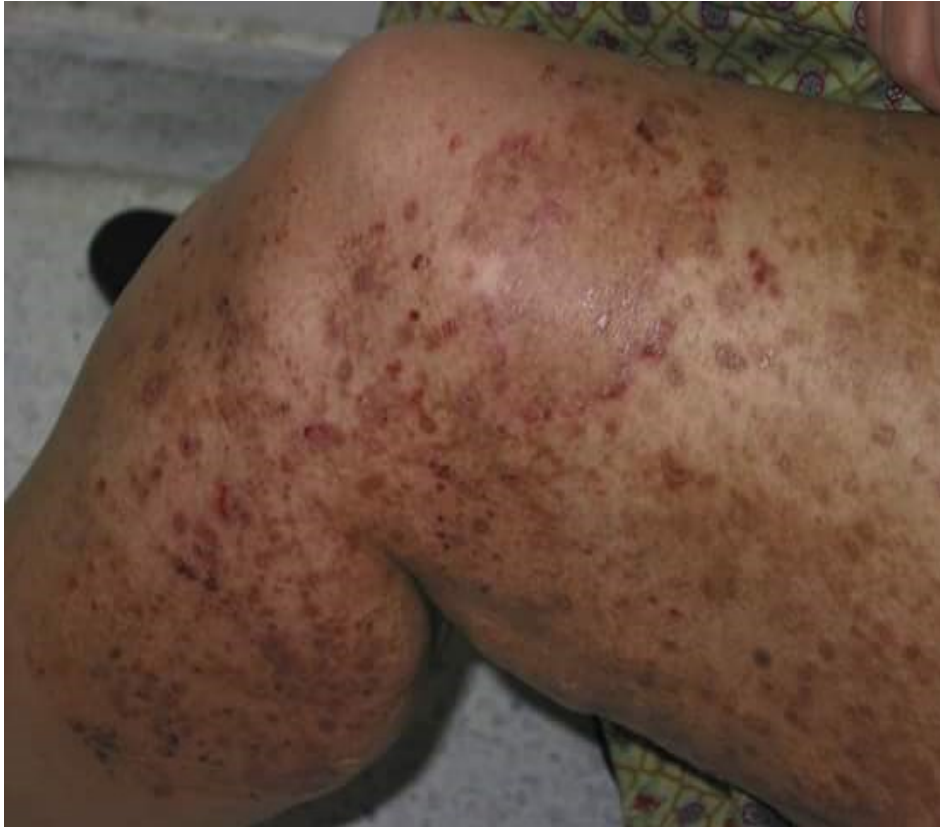

DH



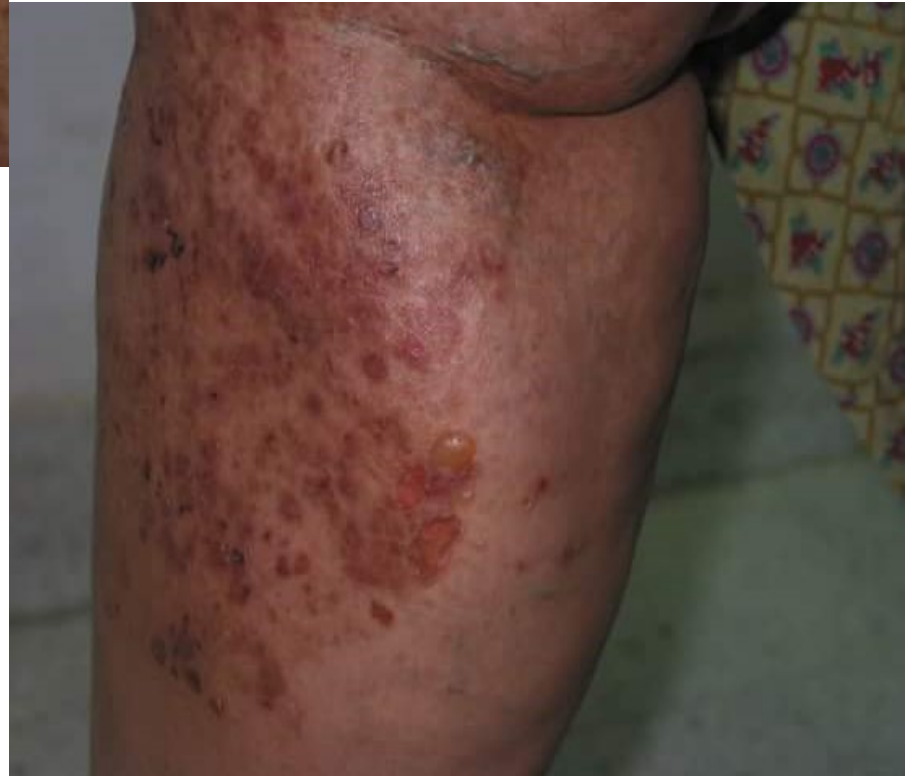

# Dermatitis artifacta





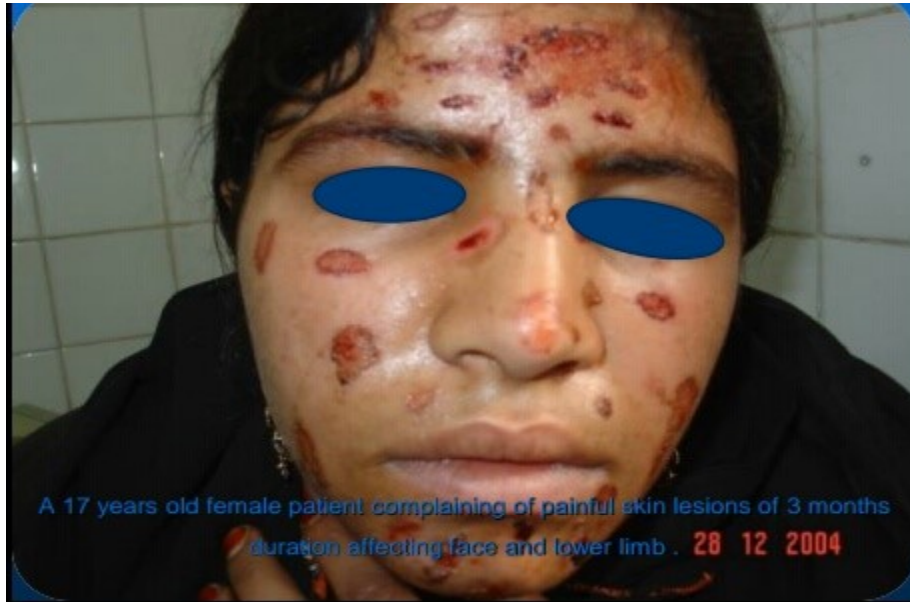

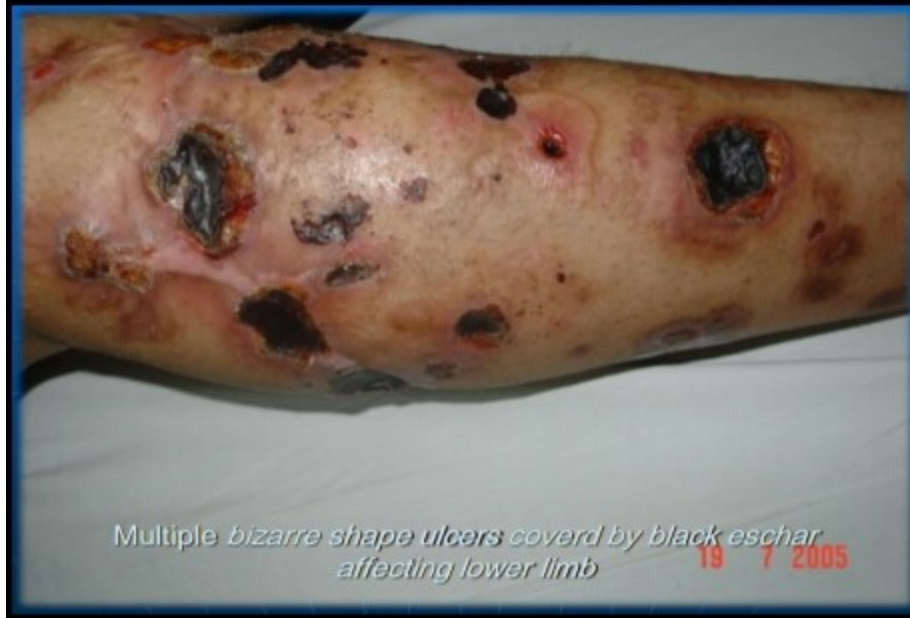

## Dermatitis artifacta



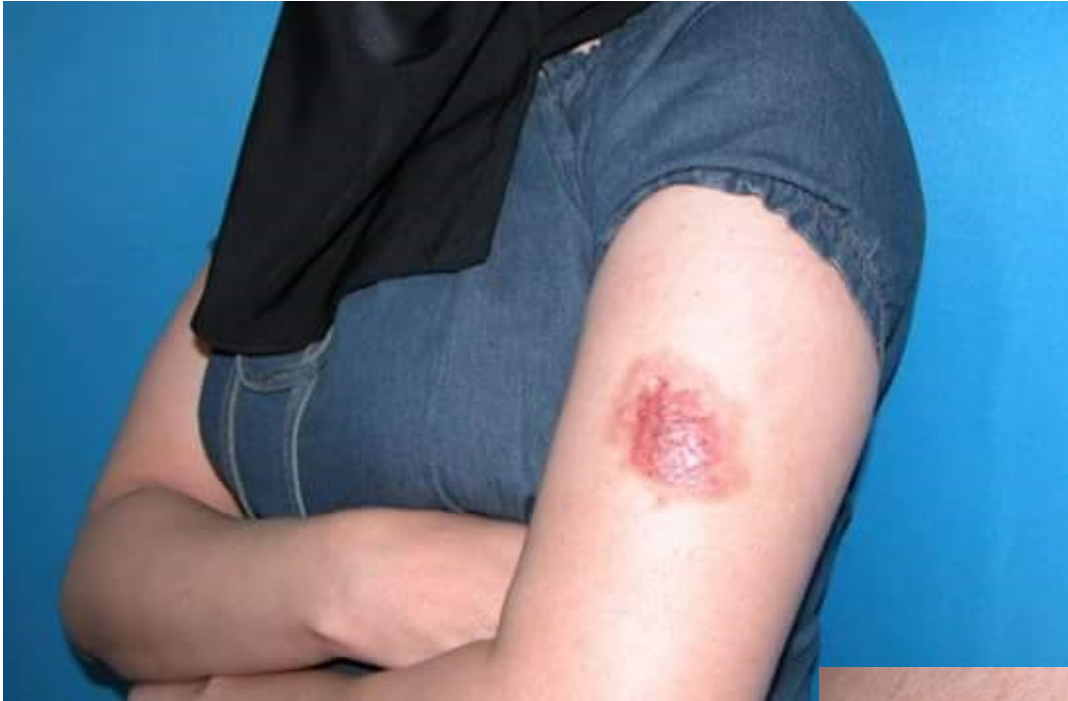

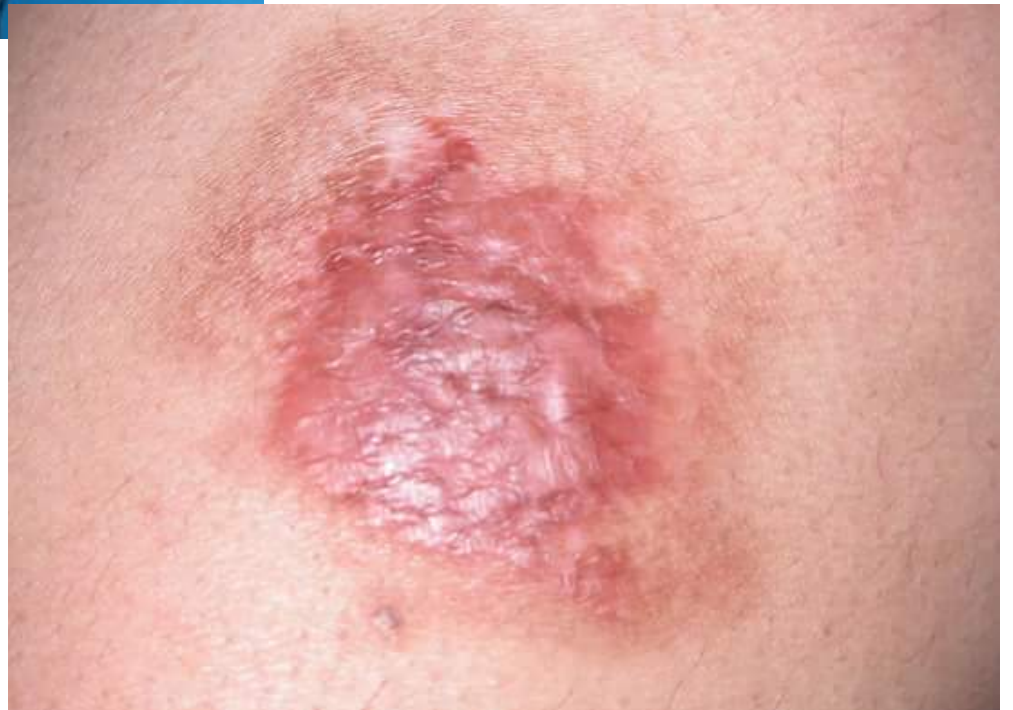

# Contact dermatitis



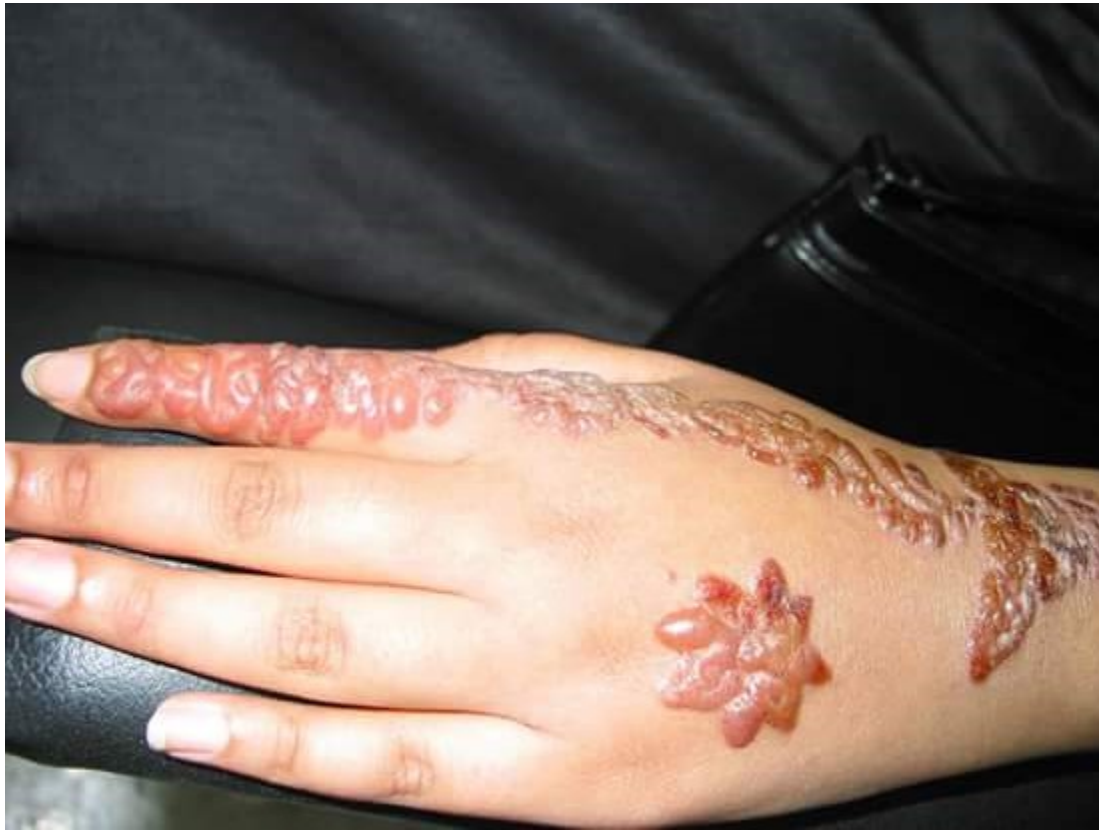

## Contact dermatitis (Henna dermatitis)







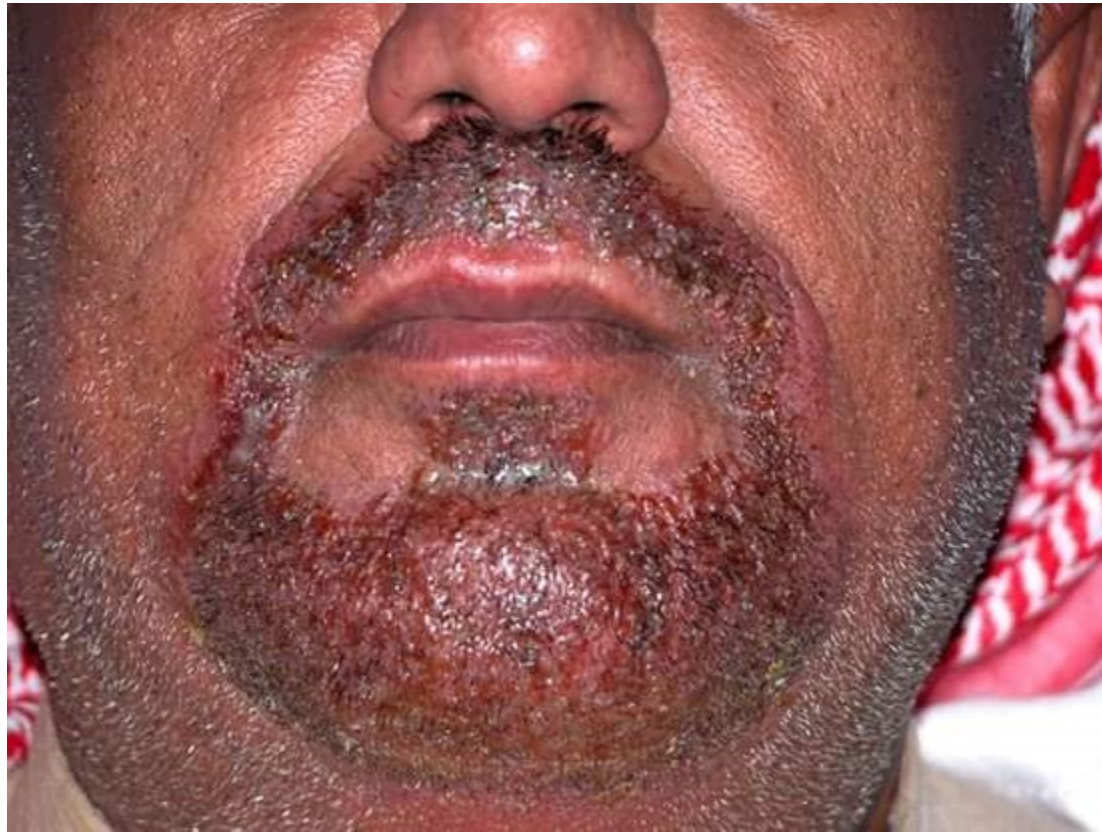

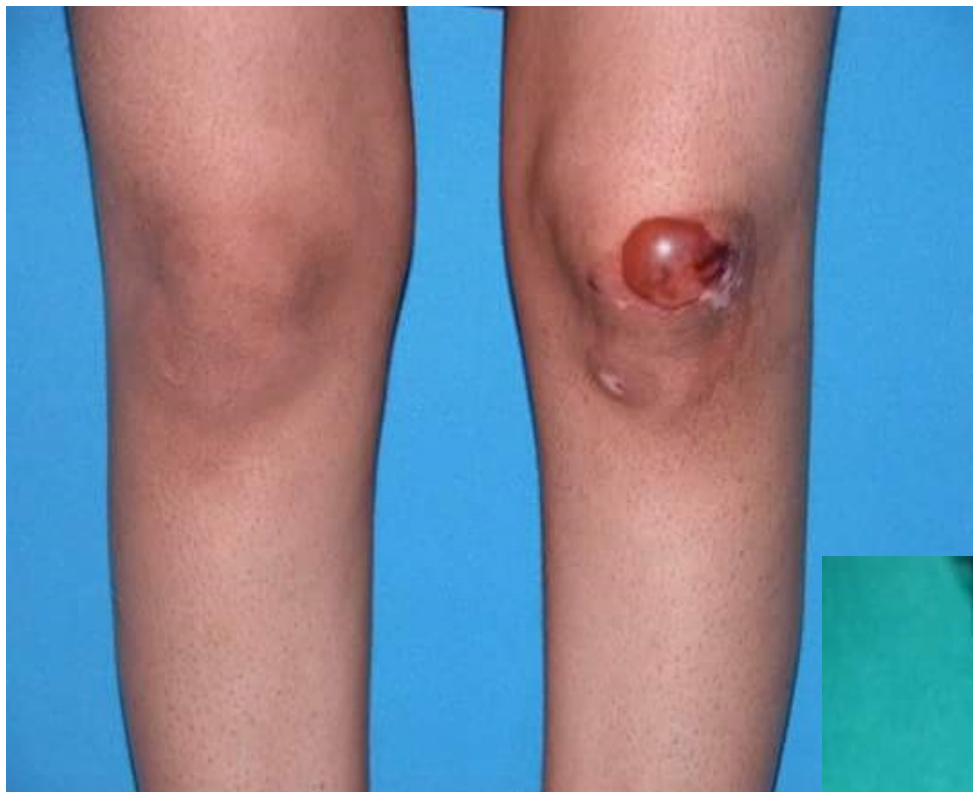

Fixed rug eruption  
(bullous drug eruption)



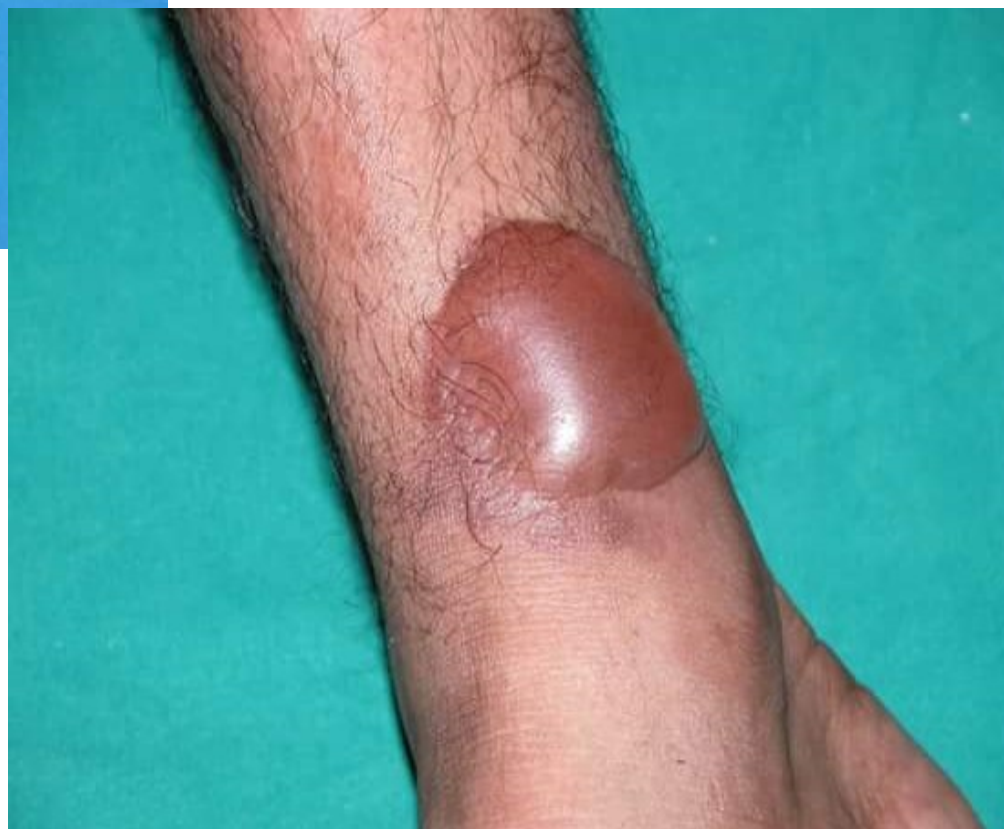

# Granuloma annulare









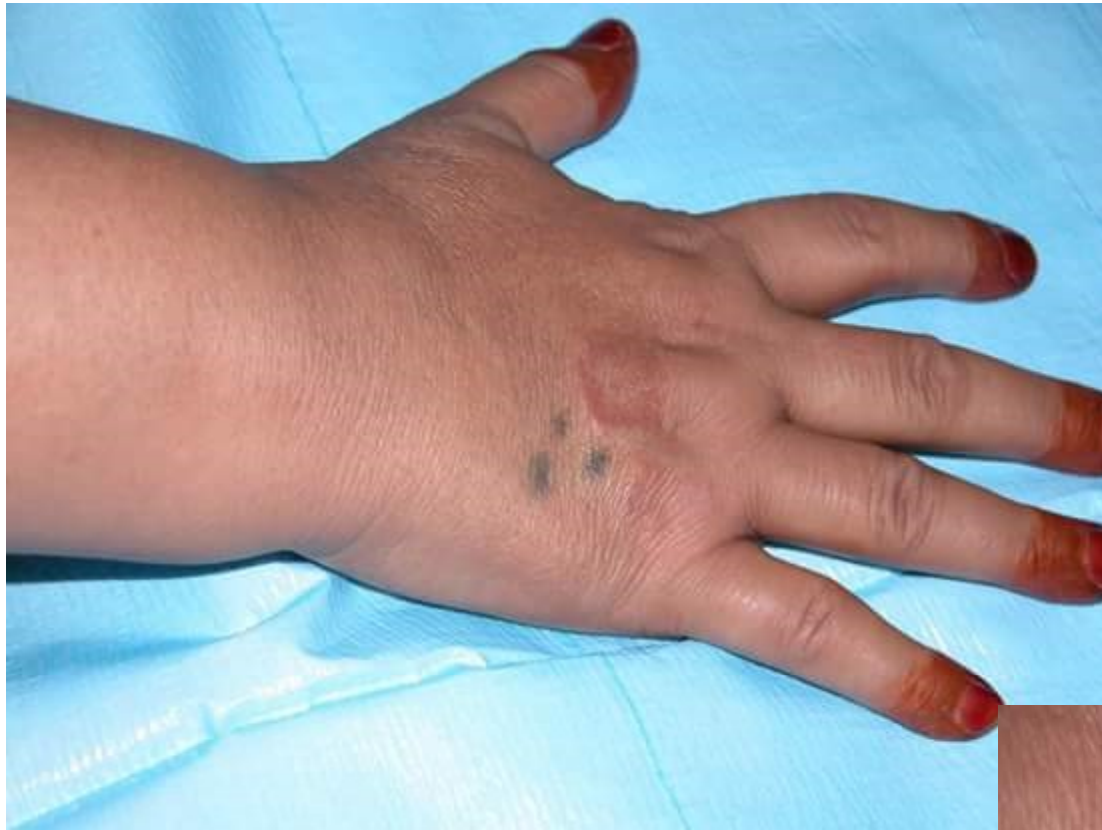

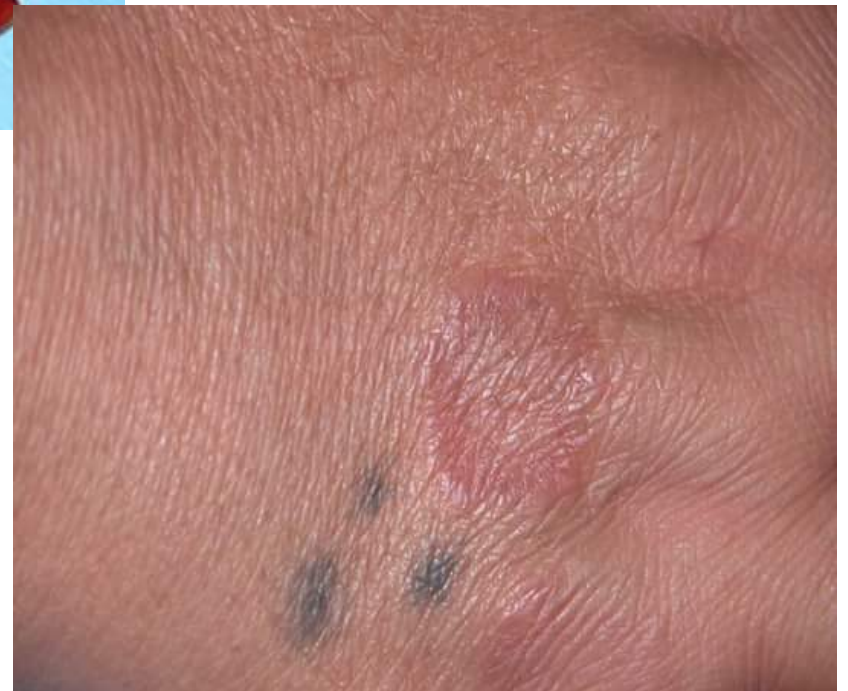

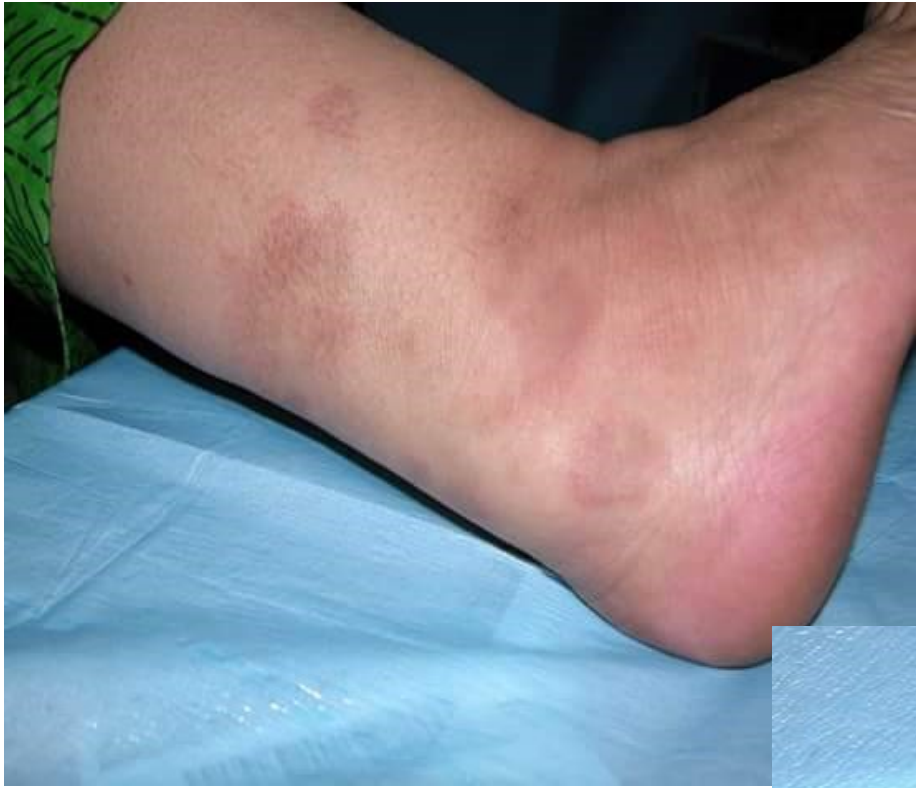

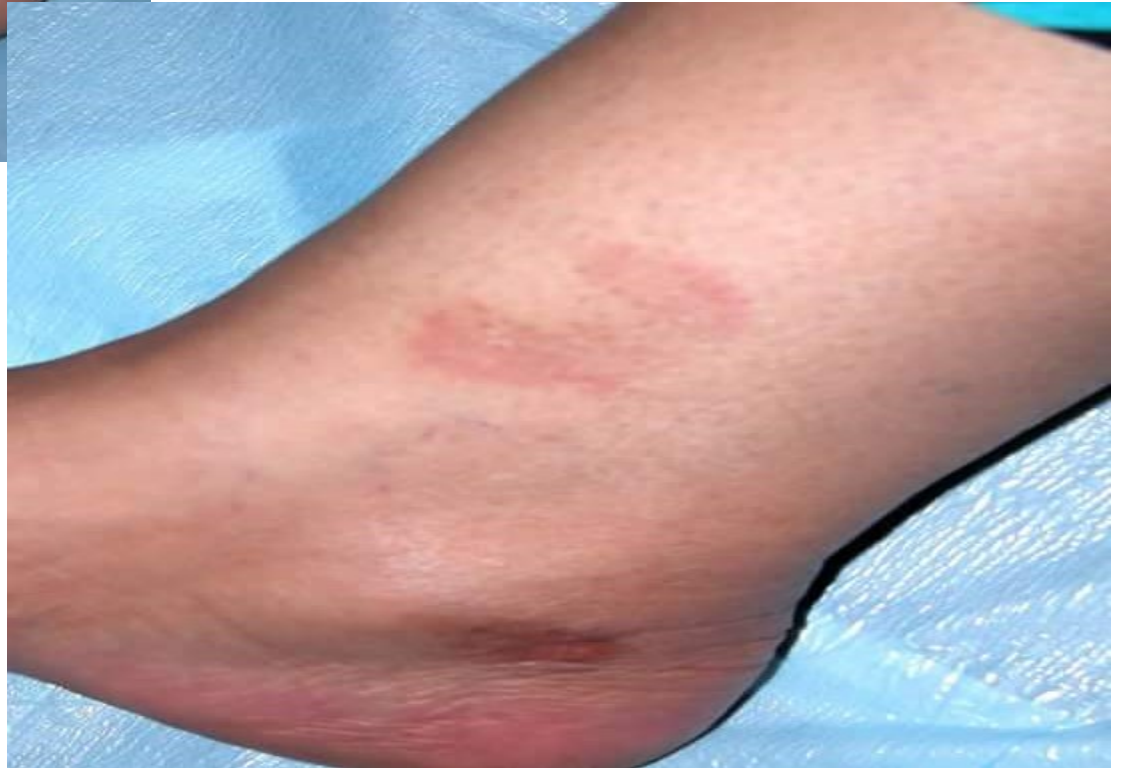

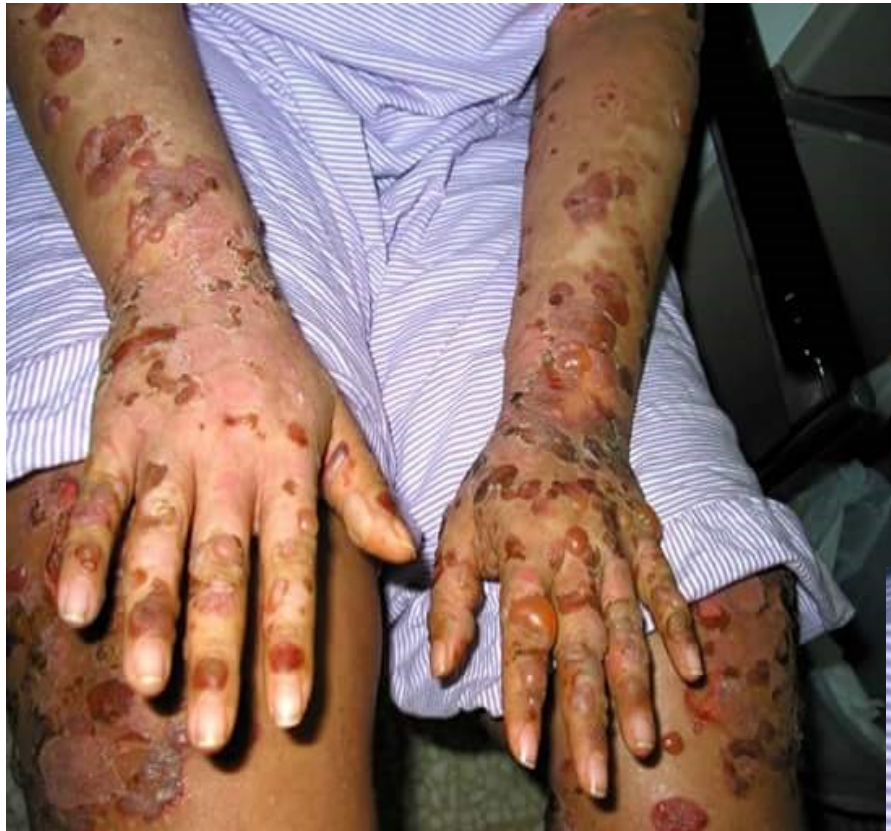

Herpes  
gestationis









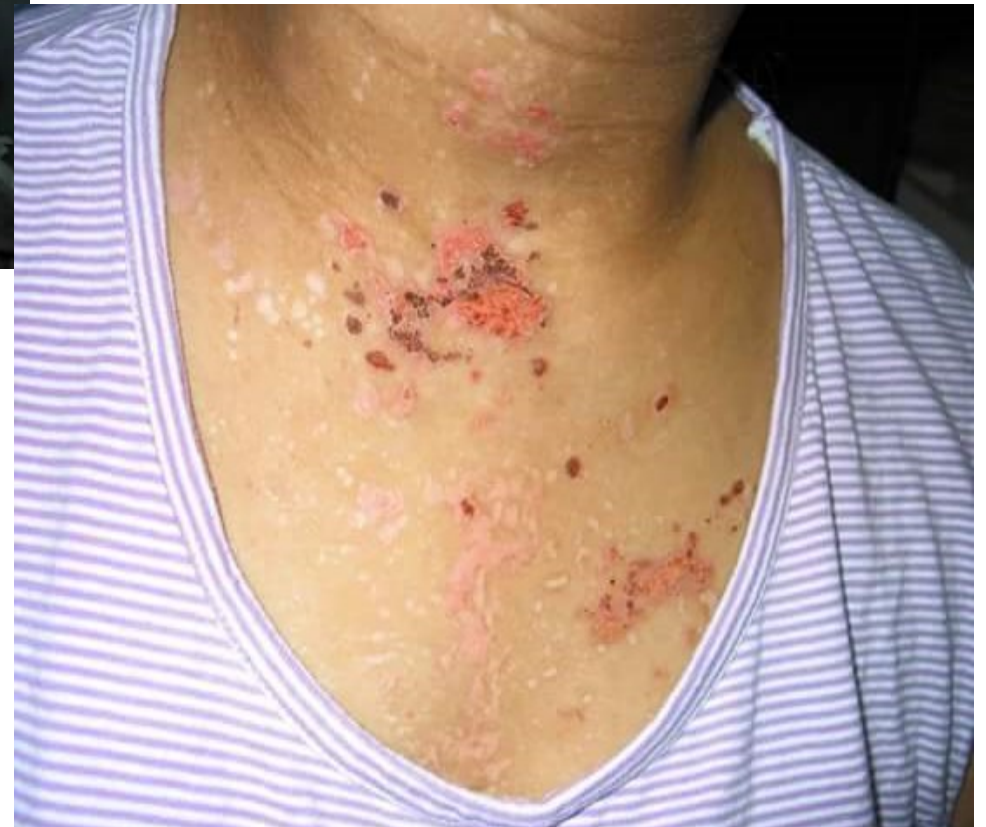

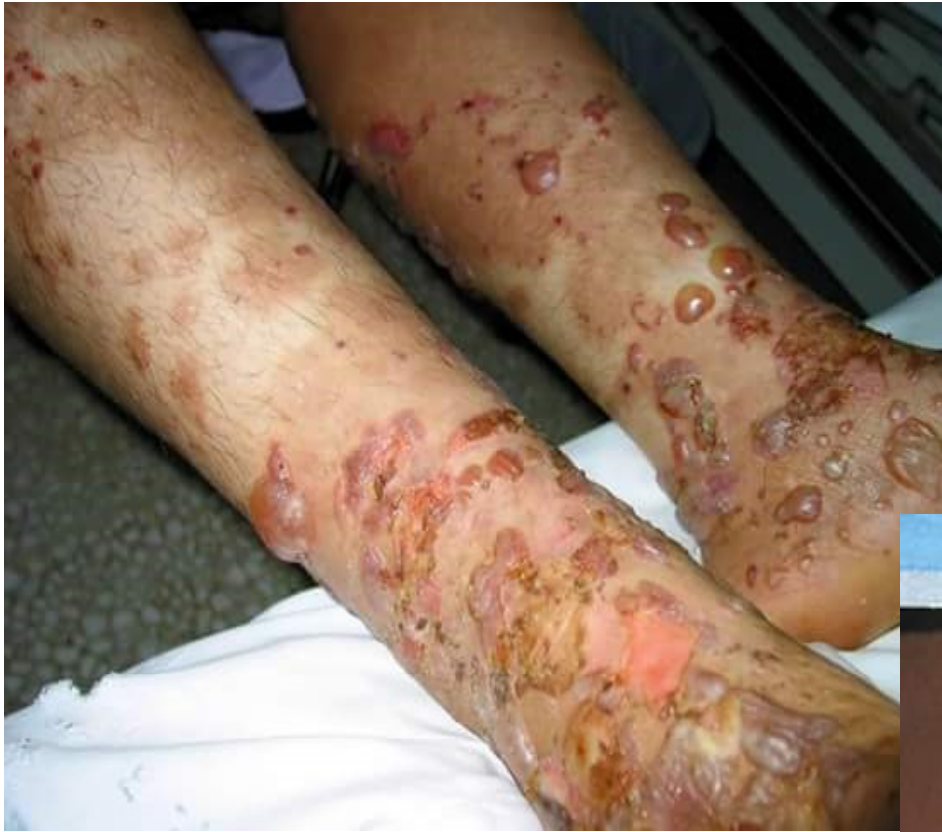

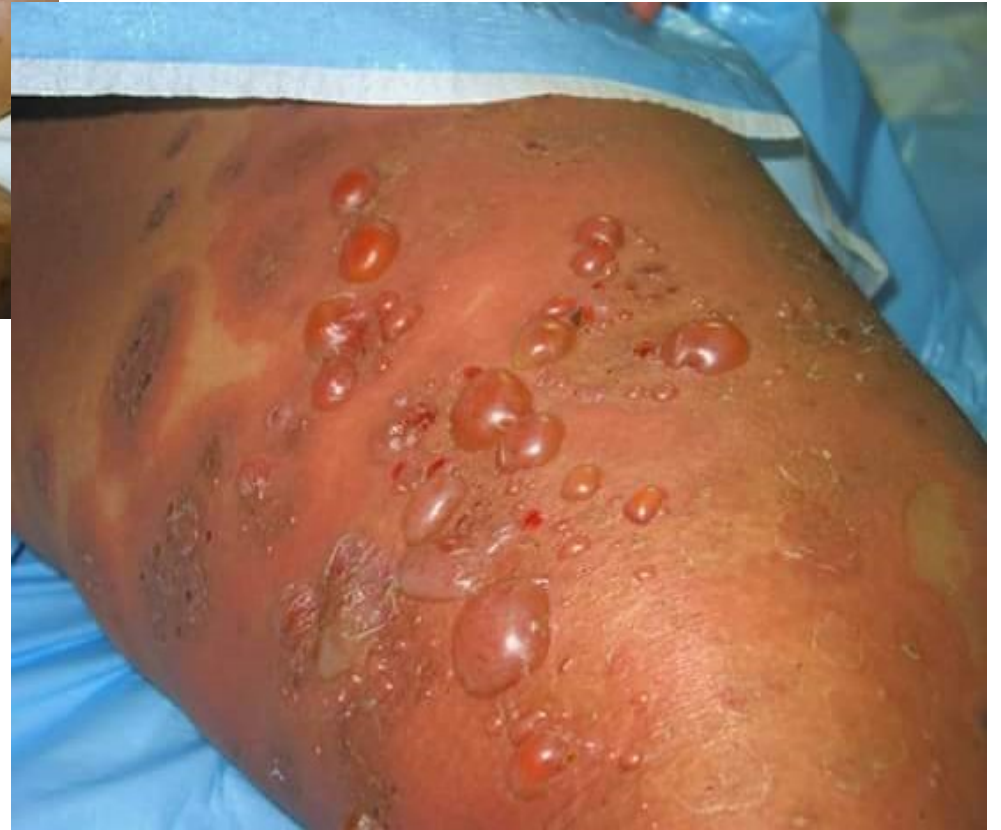

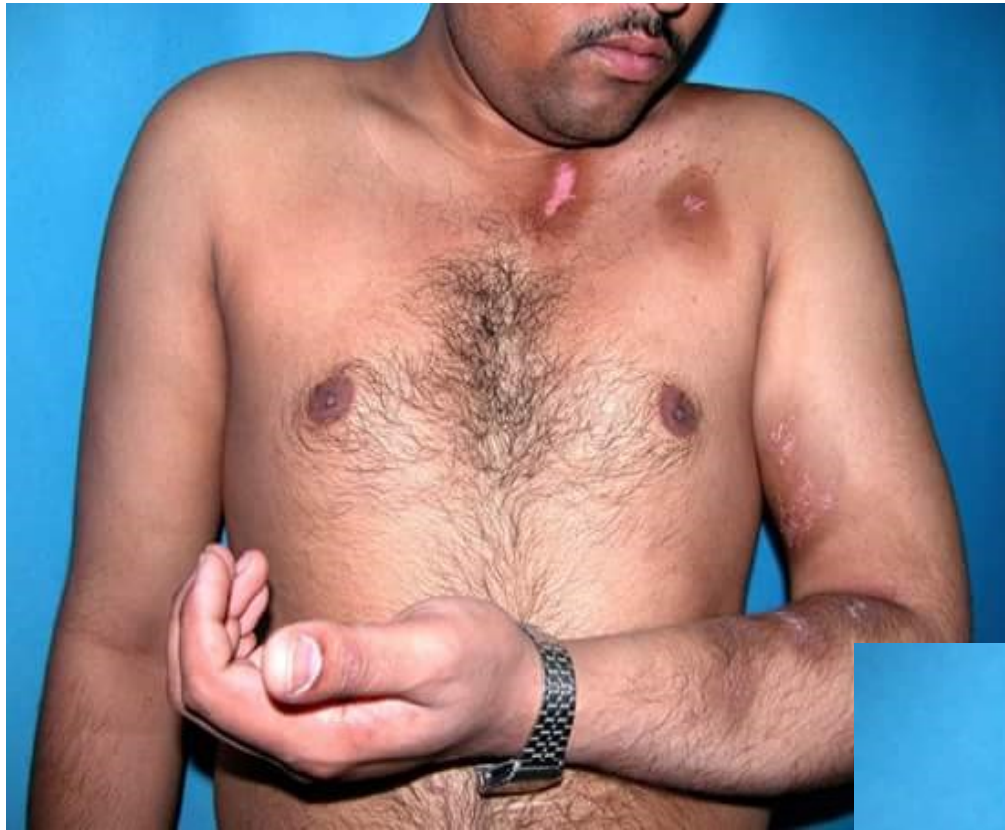

Disseminated  
DLE









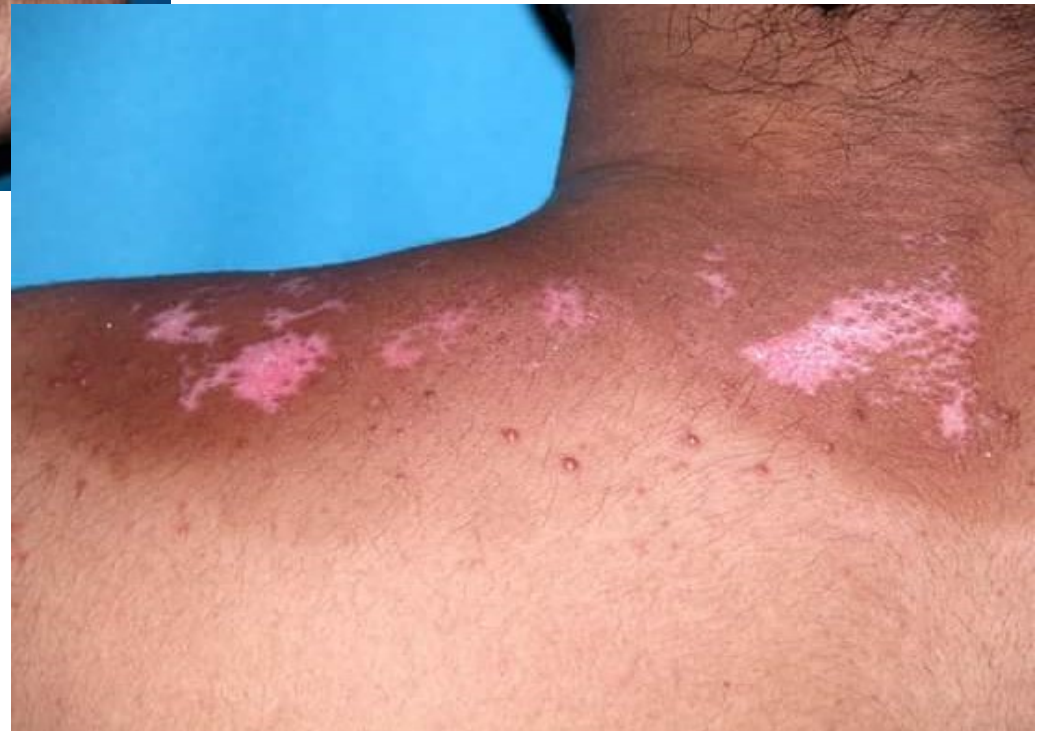

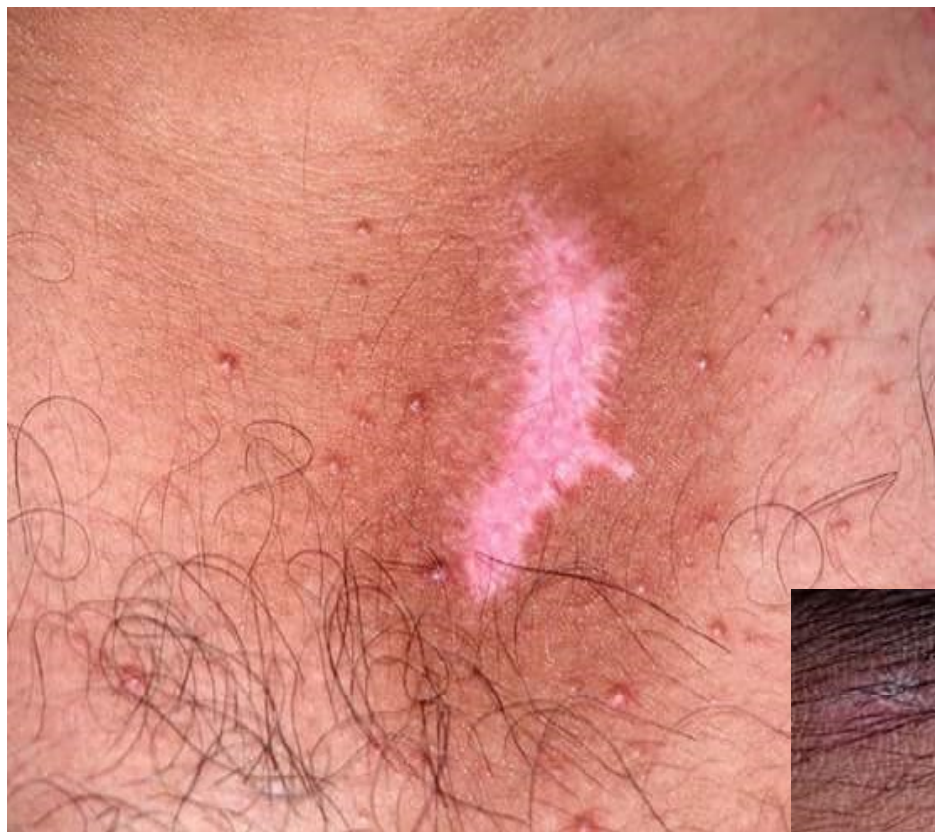

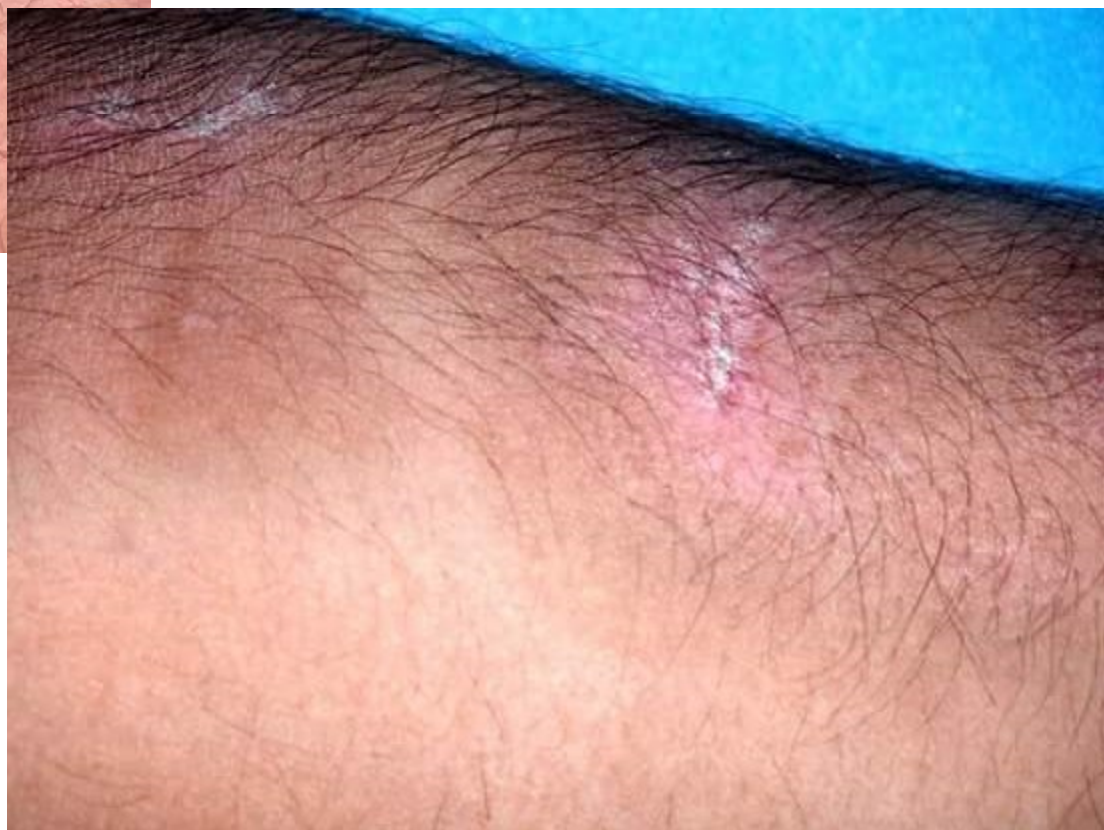

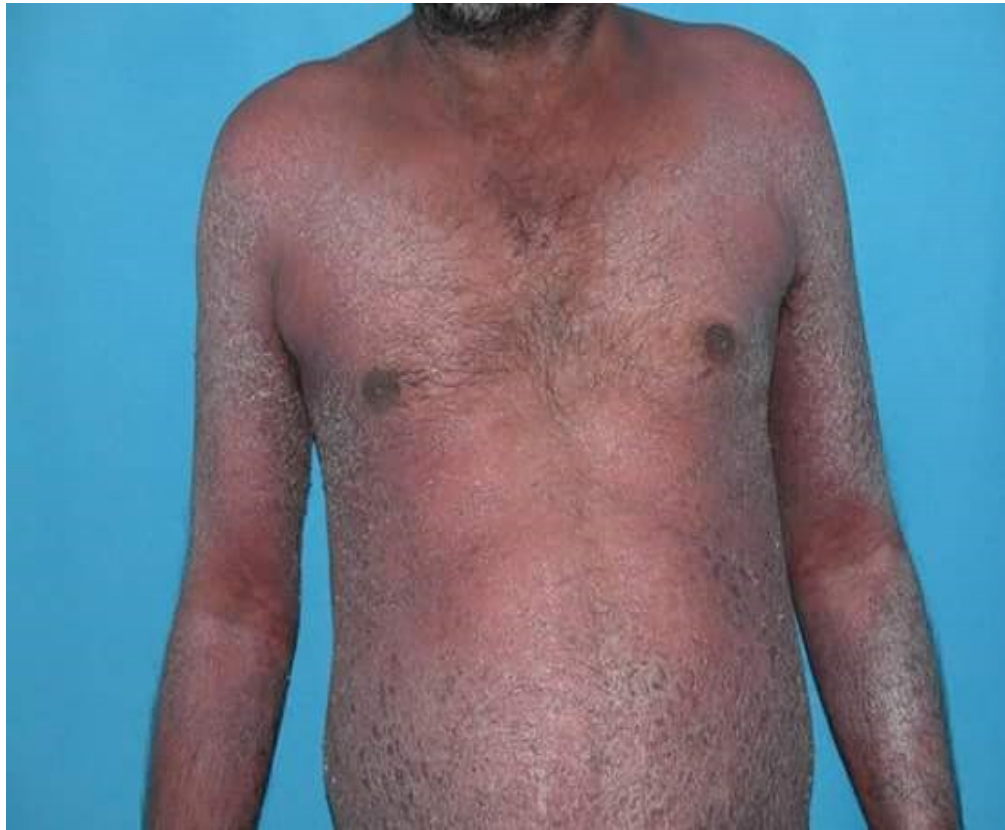

Erythroderma









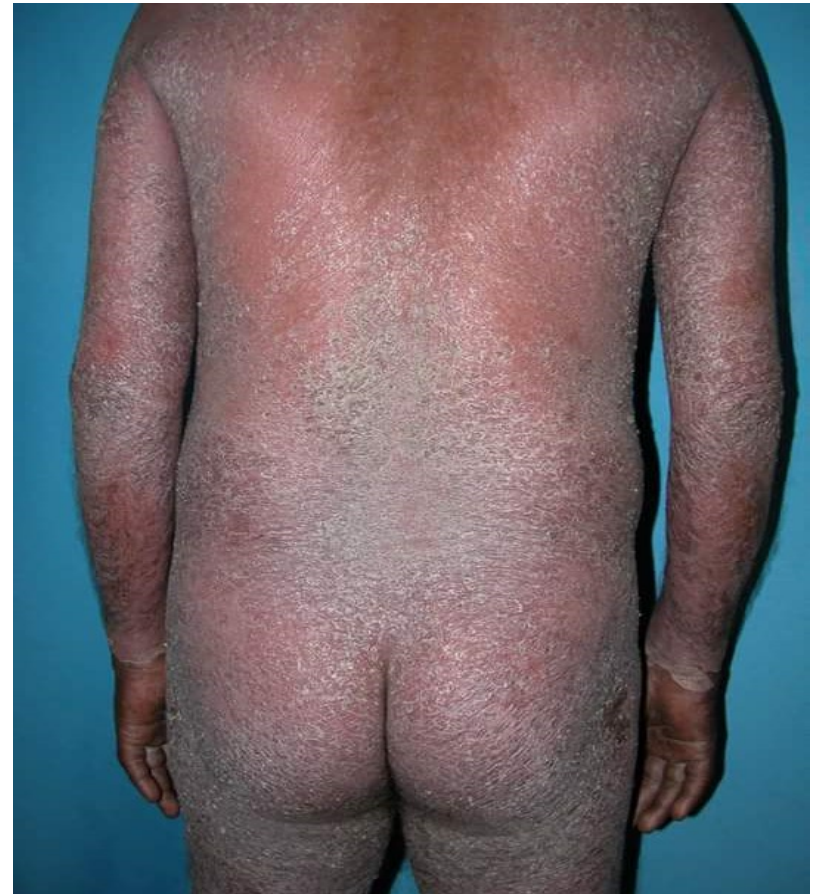

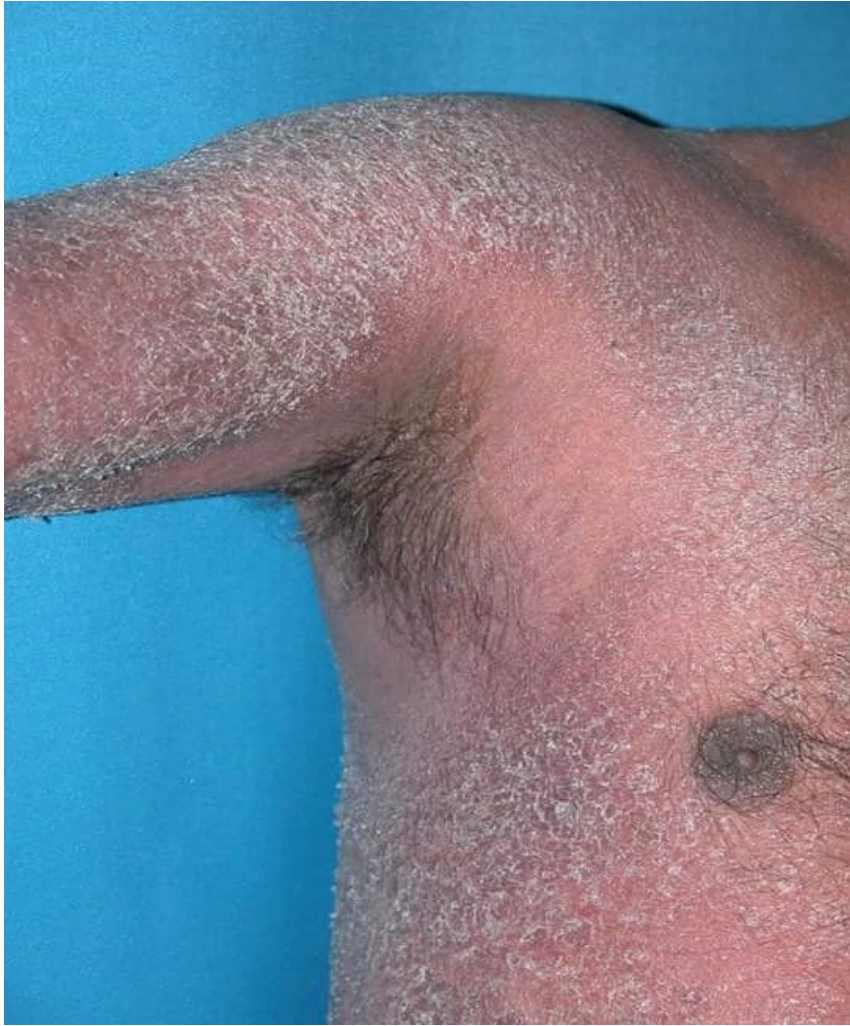

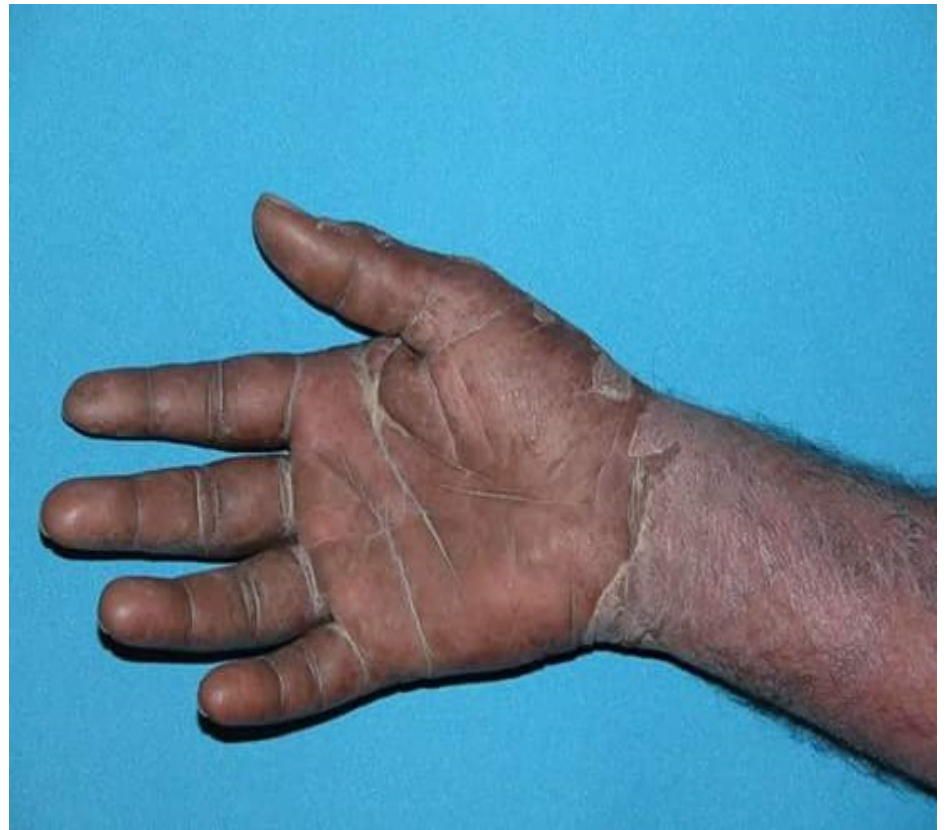

Erythema annulare  
centrifugum  
superficial type





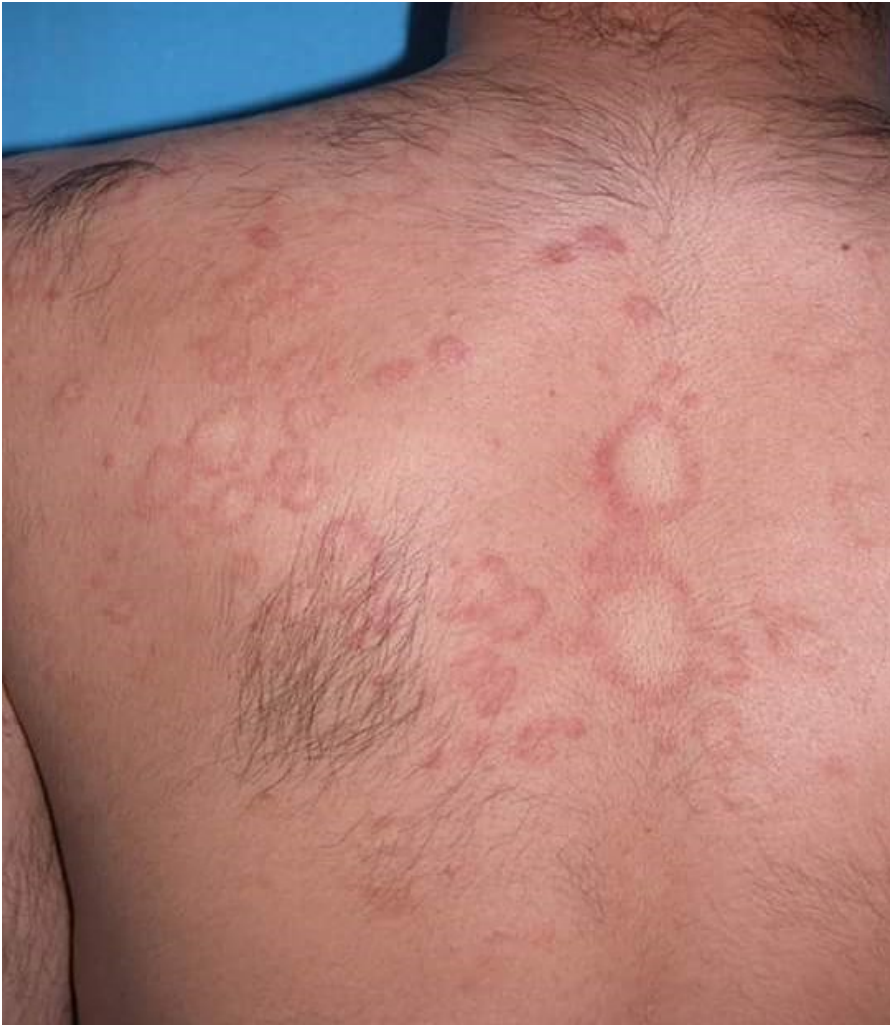

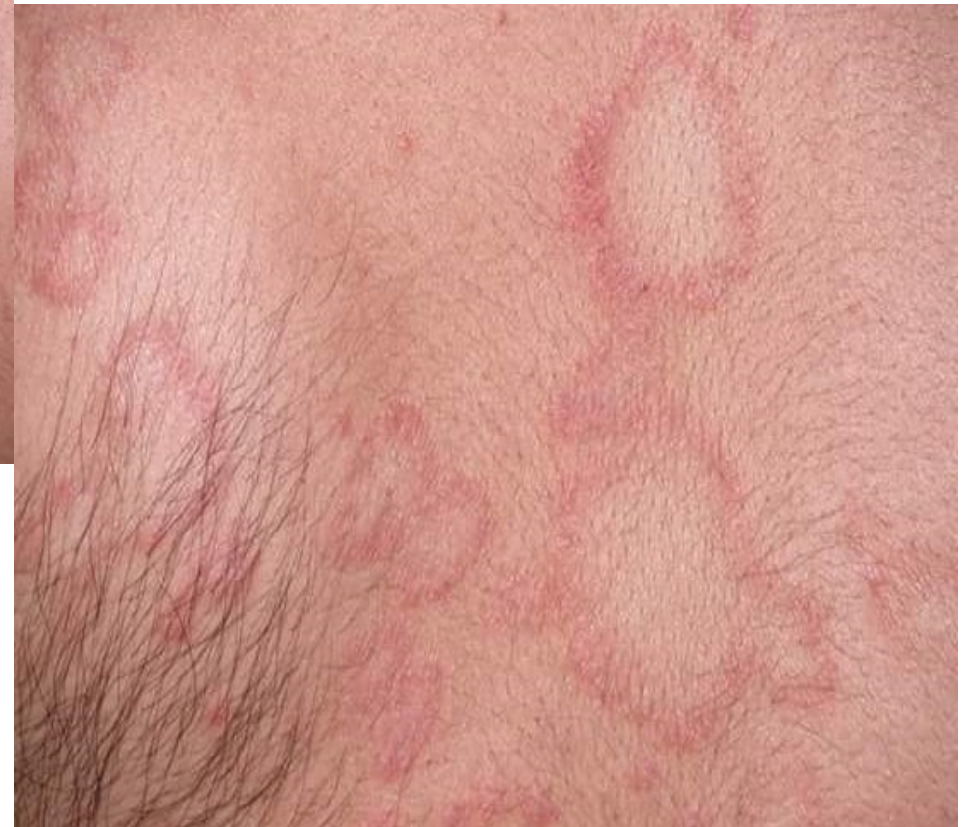

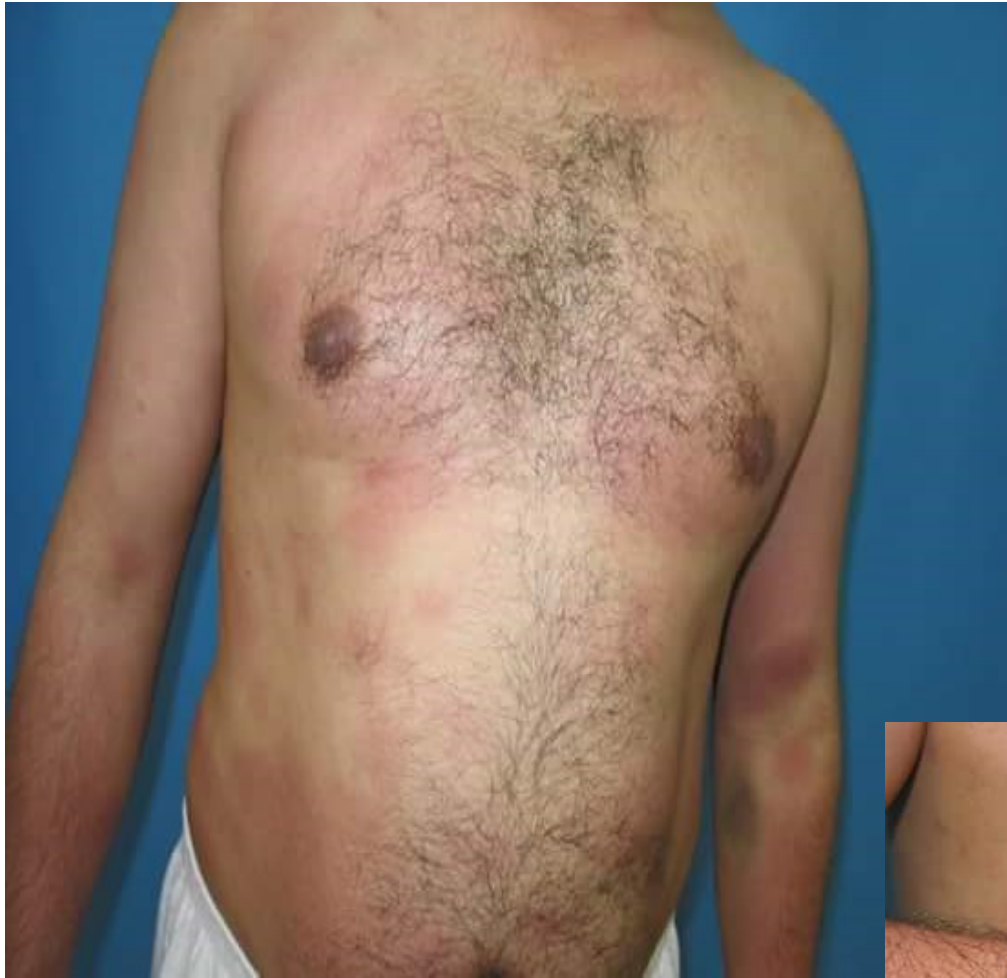

Fixed drug eruption







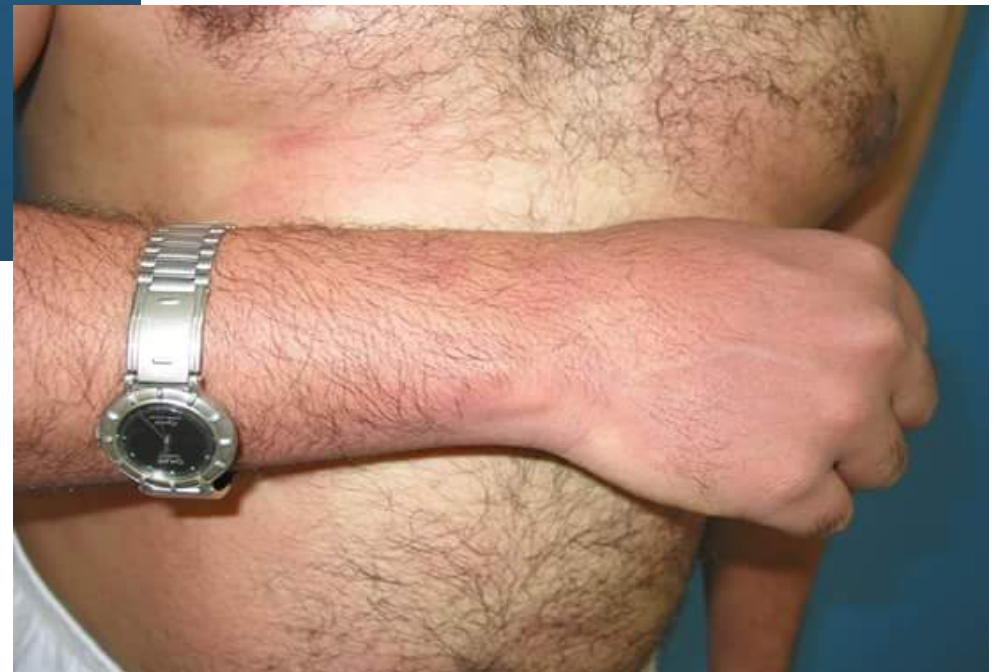

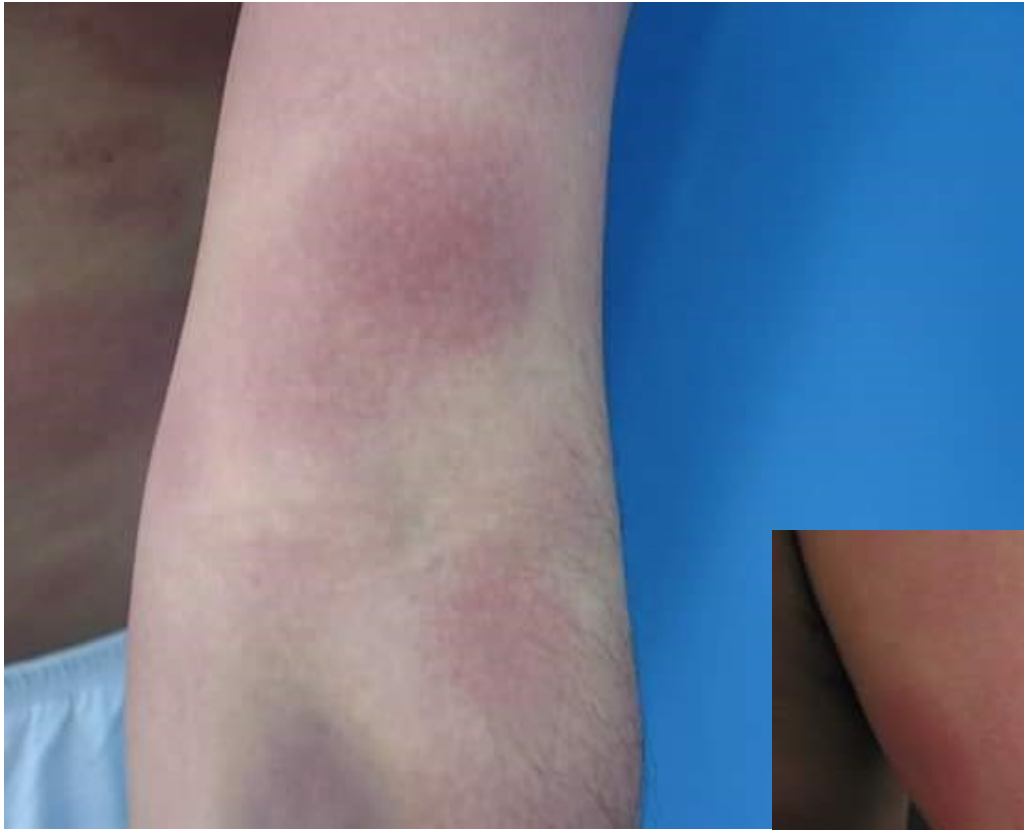

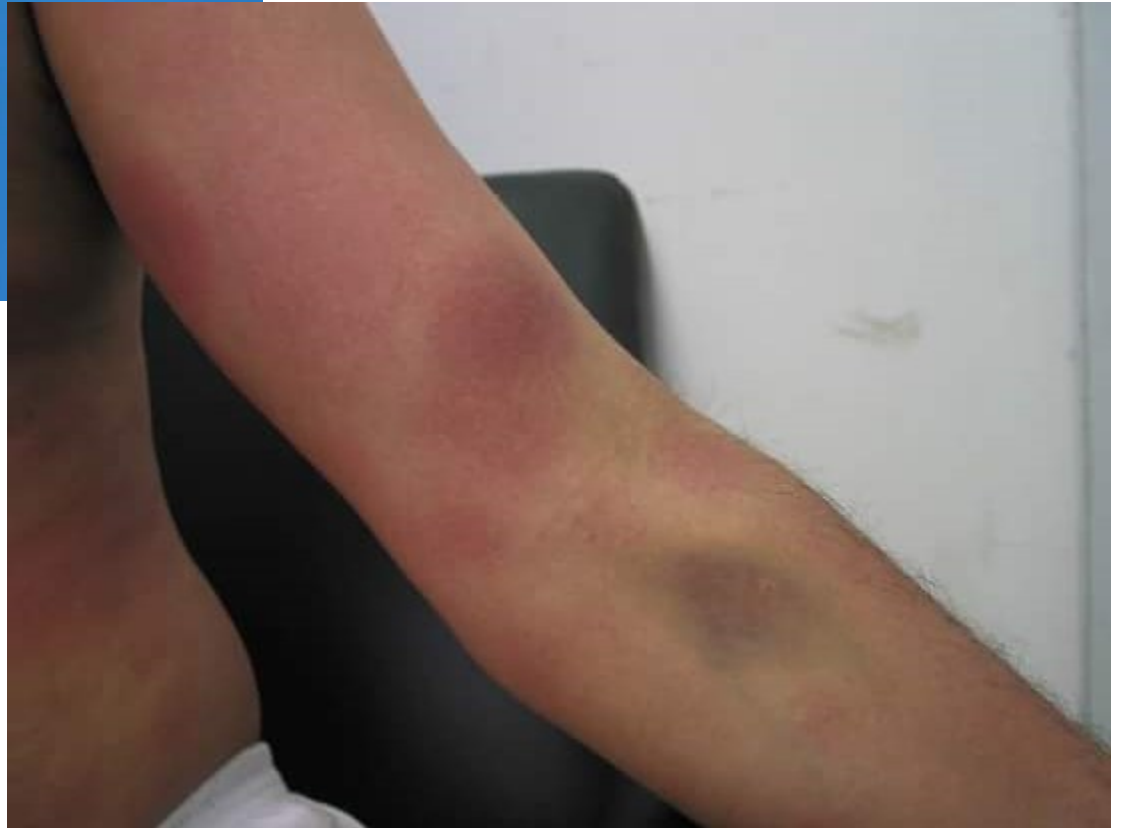

# Prurigo nodularis







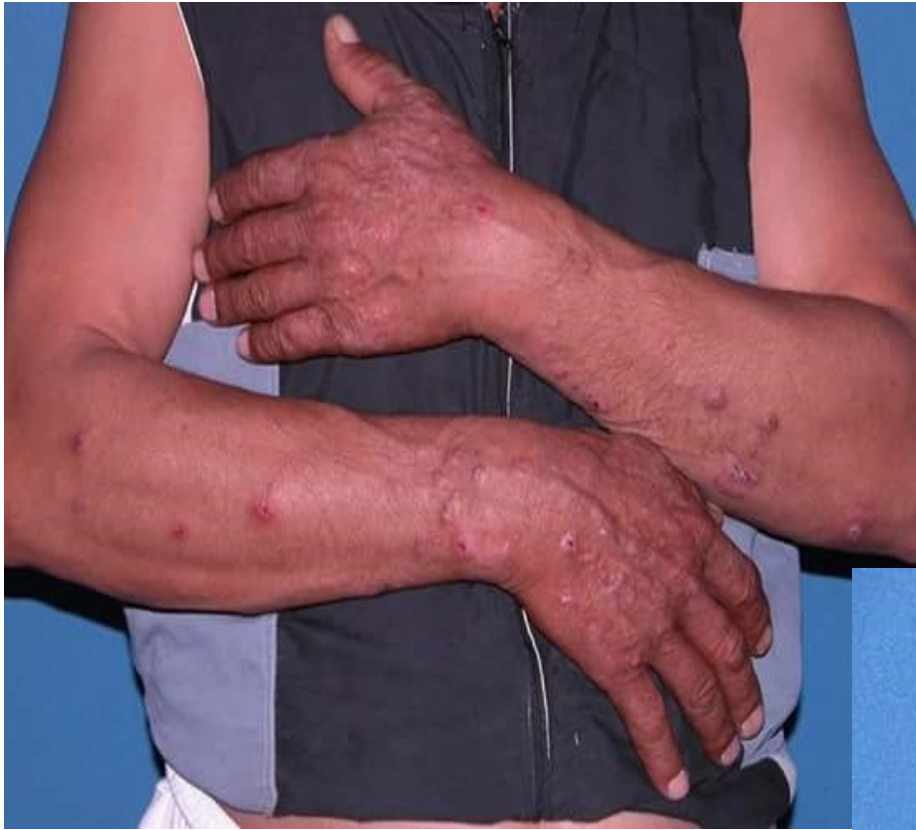

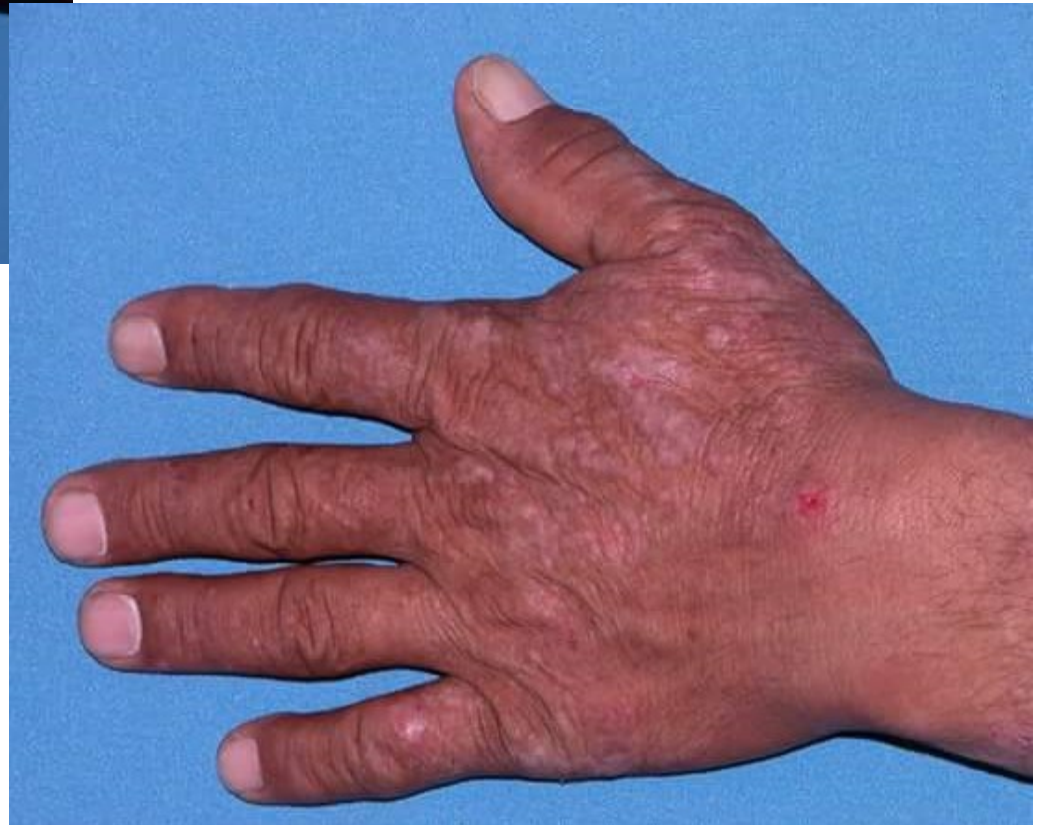

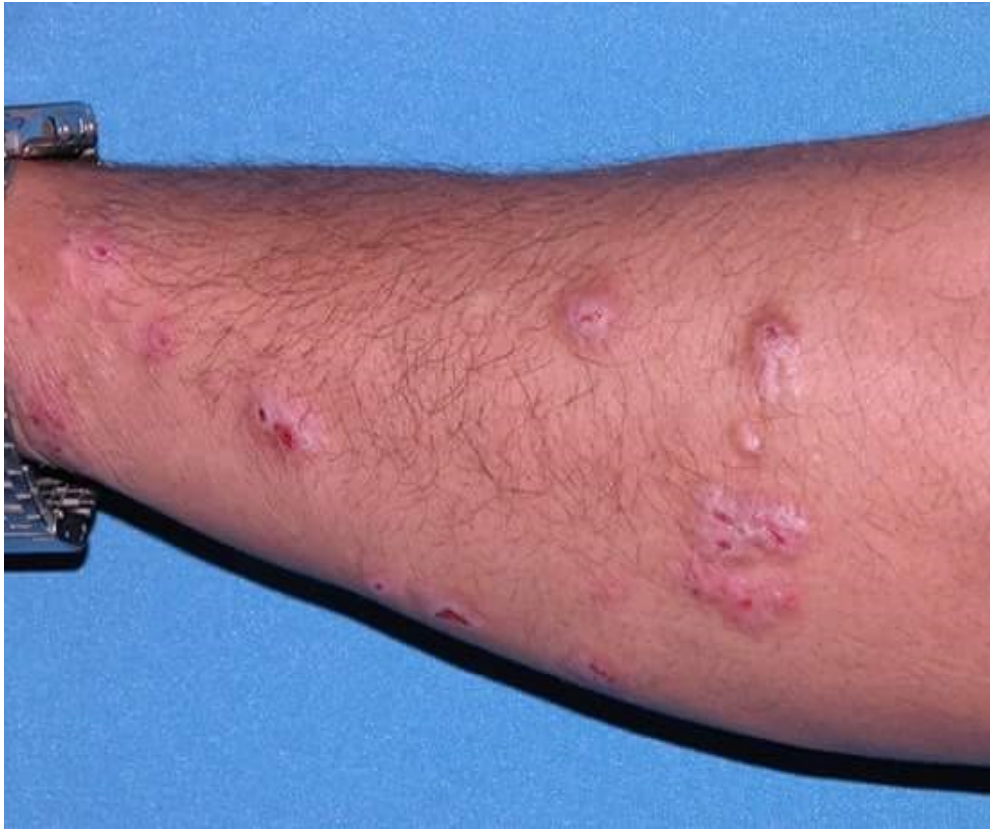

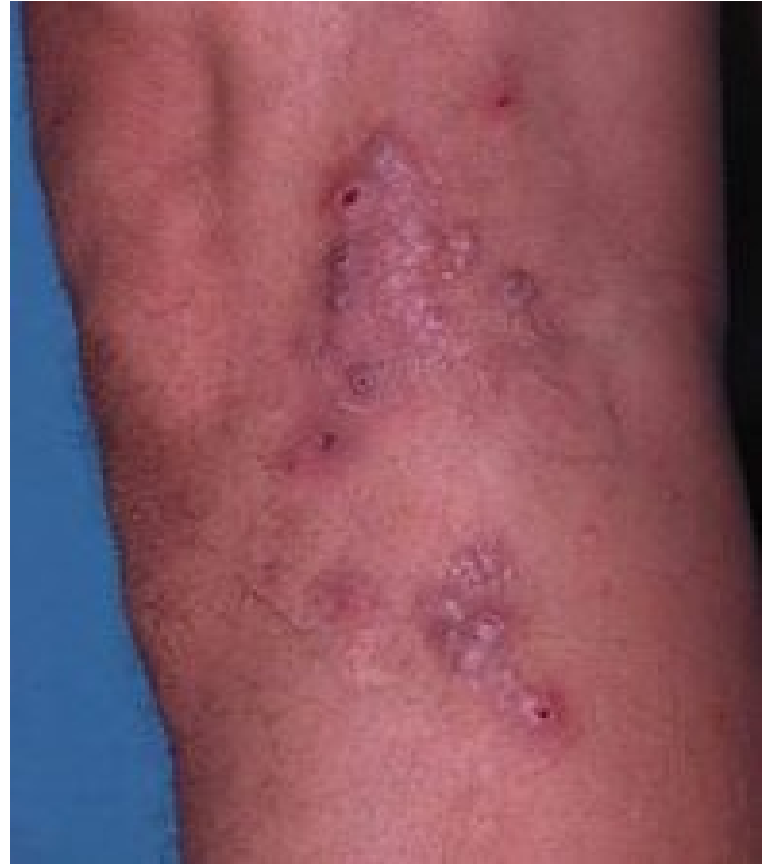

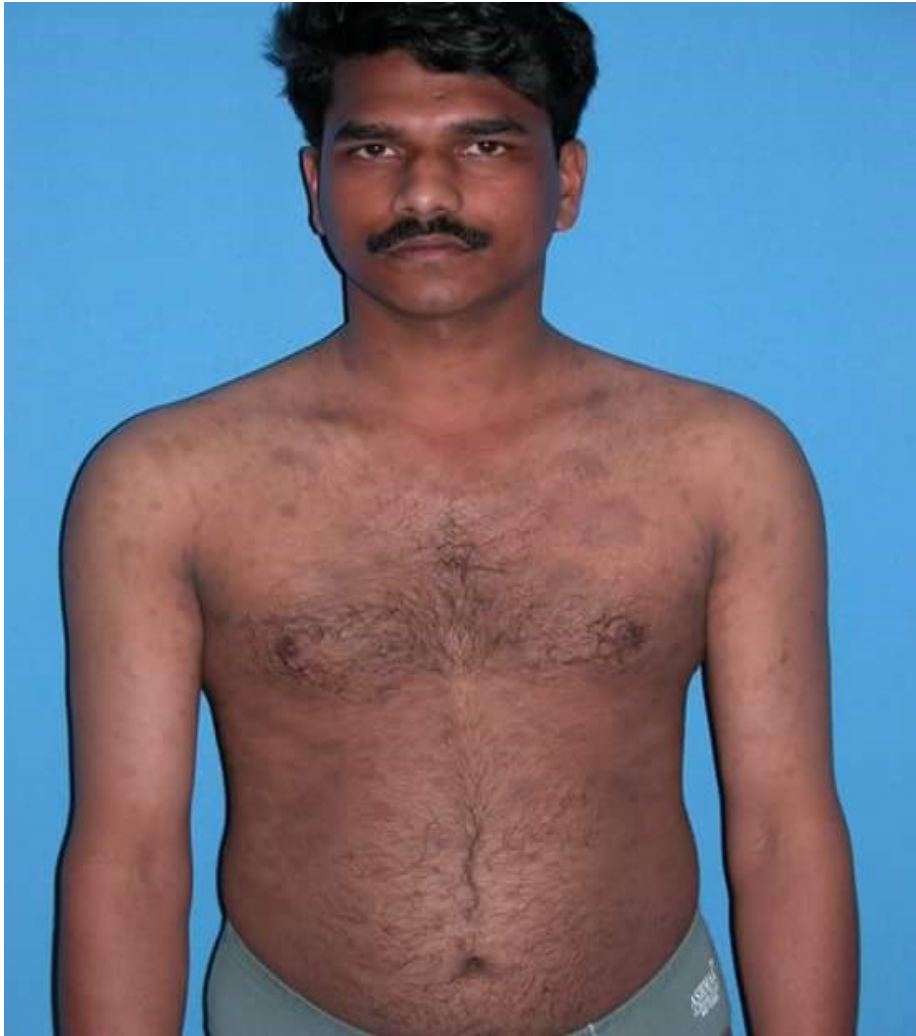

DD

1. Fixed drug eruption
2. Post-inflammatory hyperpigmentation
3. Lichen pigmentosa
4. MF
5. Mastocytosis
6. Ashy dermatosis
7. TVC





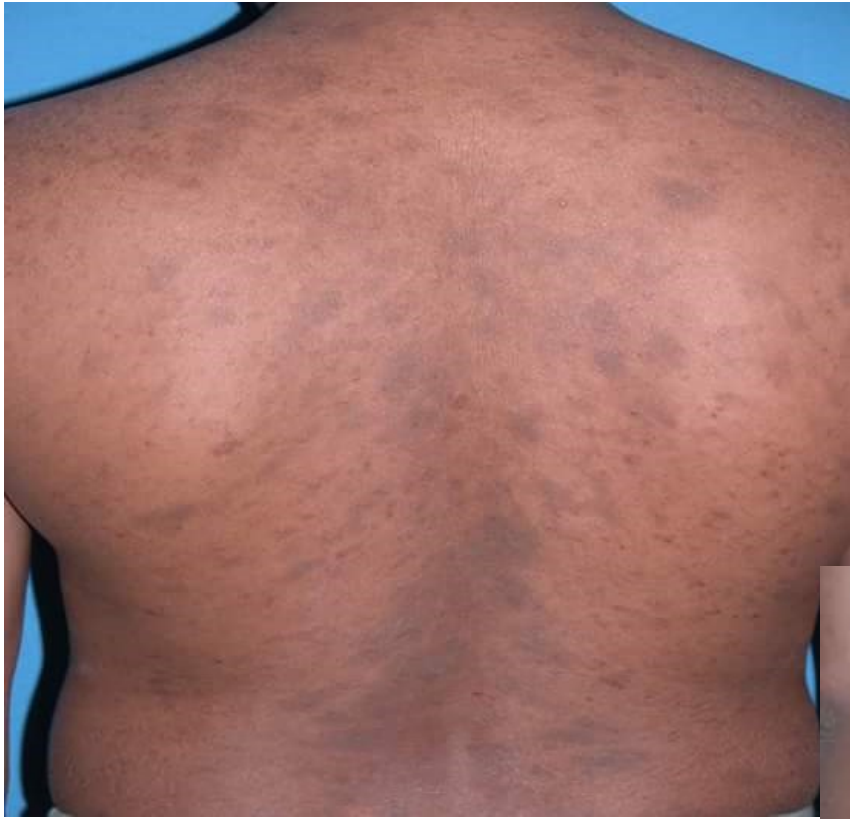

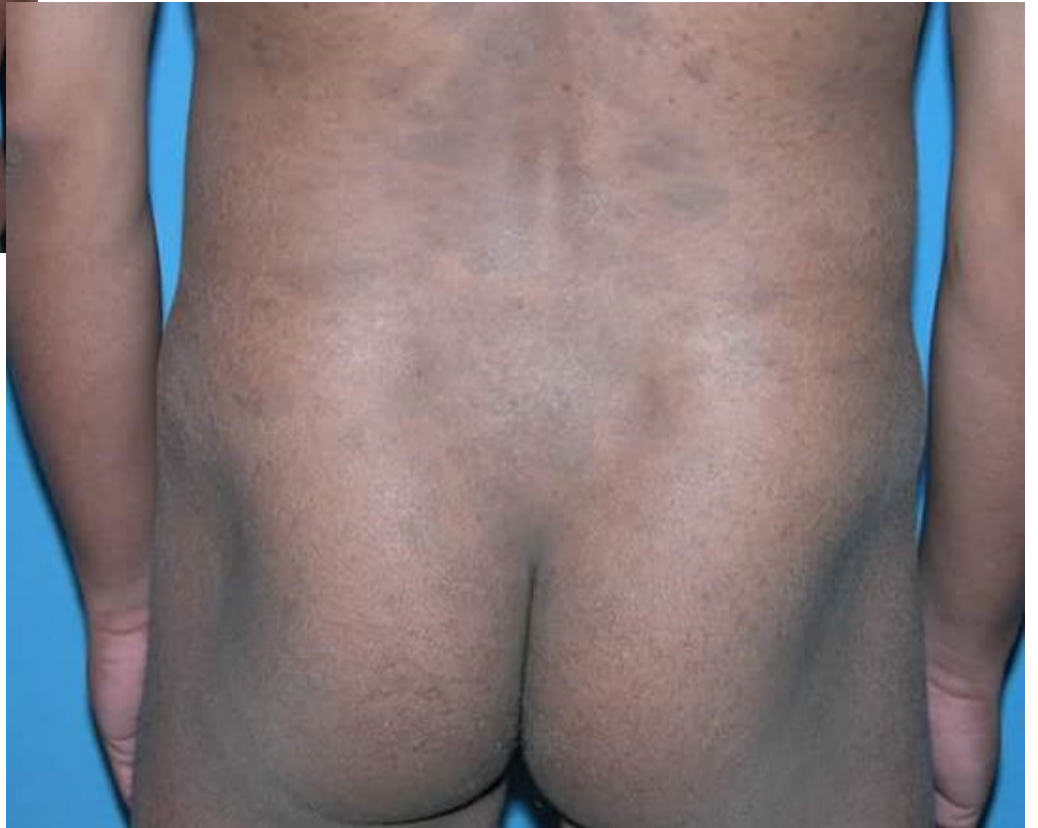

## Necrobiosis lipodica

- A 56 y old male patient complaining of skin lesion affected the shin of the tibia sinse 2 years. Lesion is in the form of asymptomatic red patche & plague slowly increase in size & develop a characteristic yellow colour .border is irregular but well defined.Patient is not diabetic.

- What is your D D ?
- What is the characteristic pathology?
- What are the possible lines of treatment ?



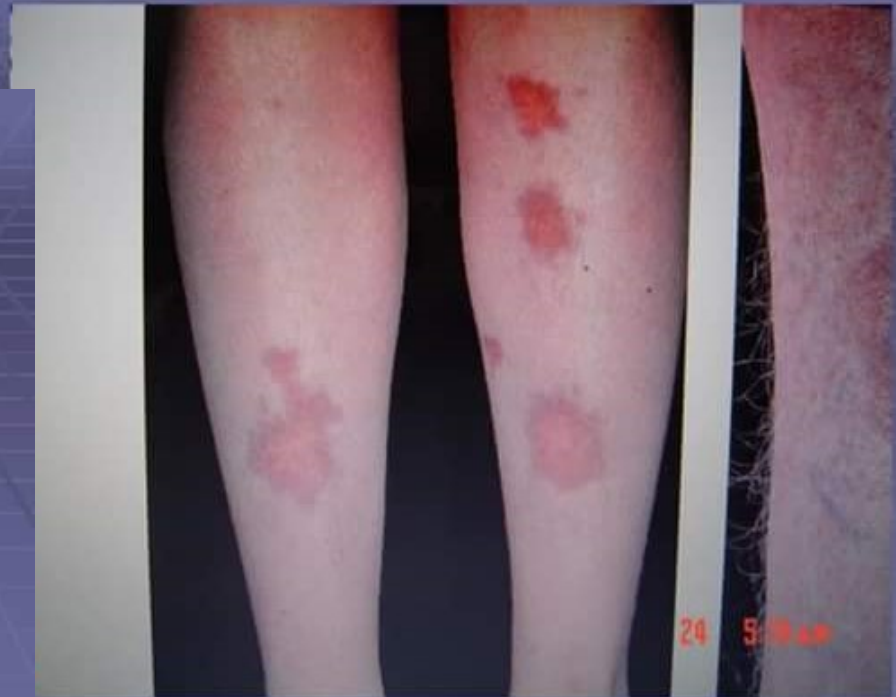

# Nevus lipomatosus superficialis





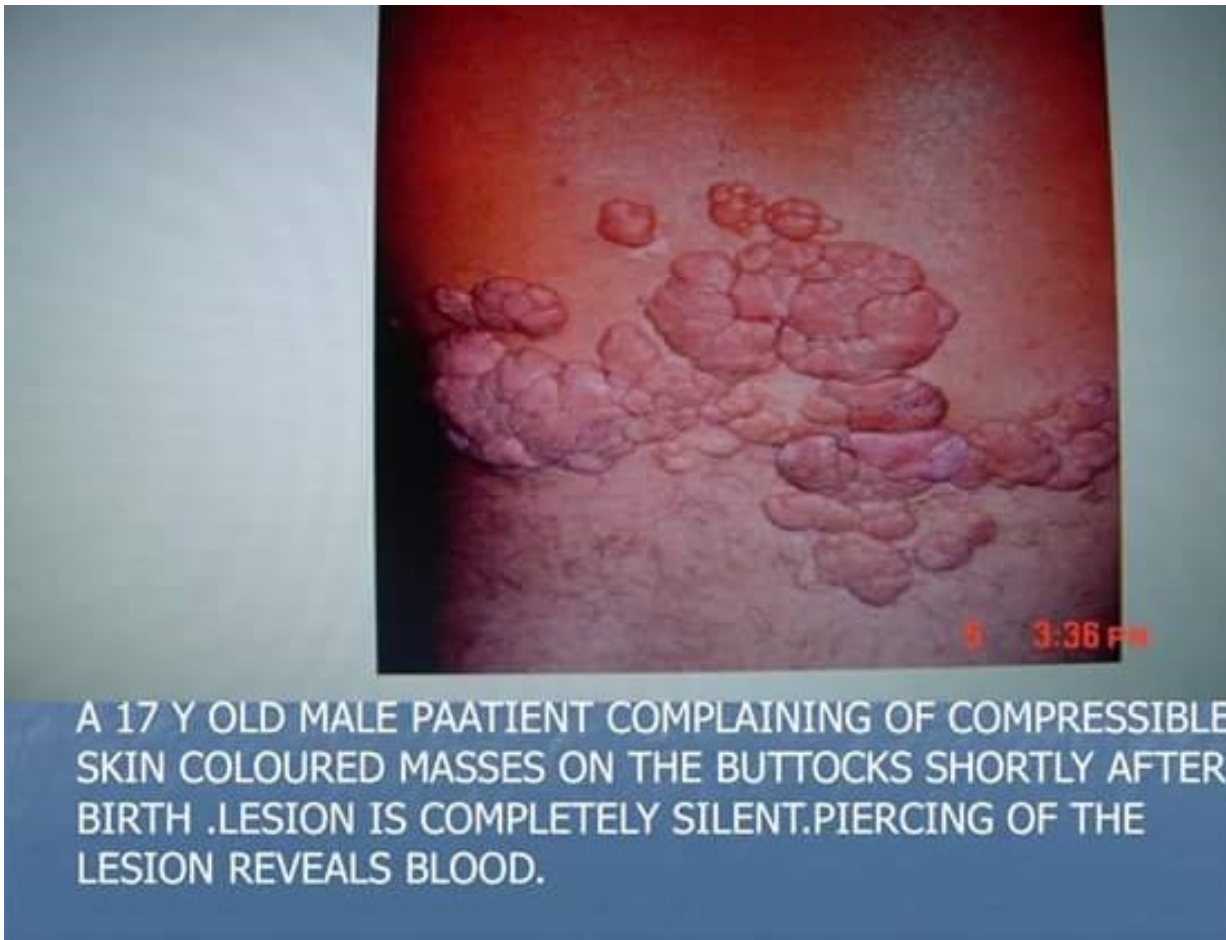

- A 58 year old male patient complaining of hardening of the skin of the chest ,upper back ,nape of the neck since three months.Patient was complain of upper respiratory infection before appareance of the skin lesion.patient is diabetic

## Scleredema adulorum of bushke



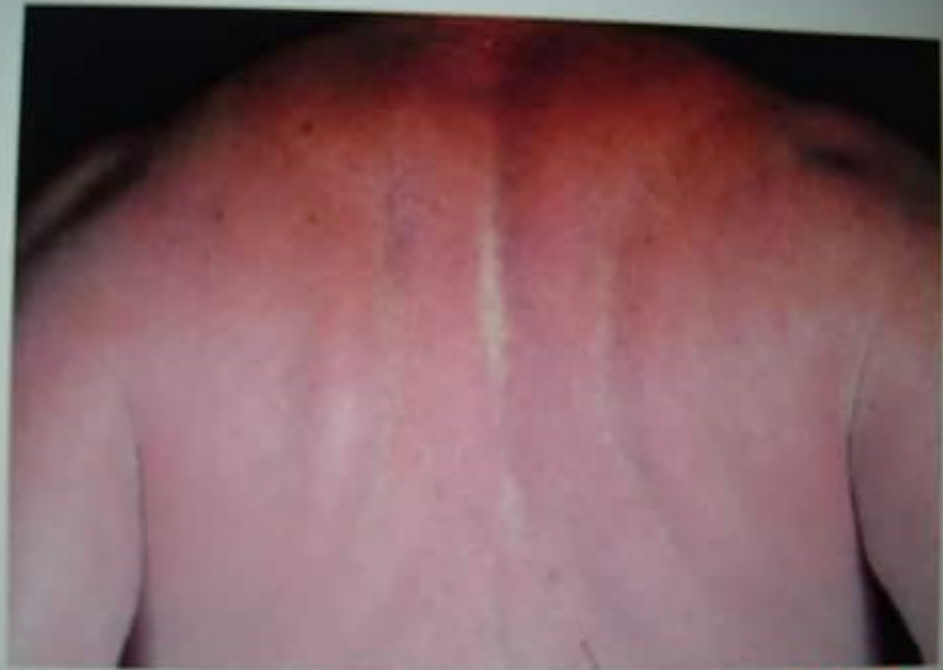

8 11:43 PM

- A 23 year old male complaining of skin lesions affecting the upper back since 4 months, lesion is in the form of hypopigmented shiny patches. Patches are sclerotic & shows some atrophy. The surface of the patches studded with comedons

# LSA



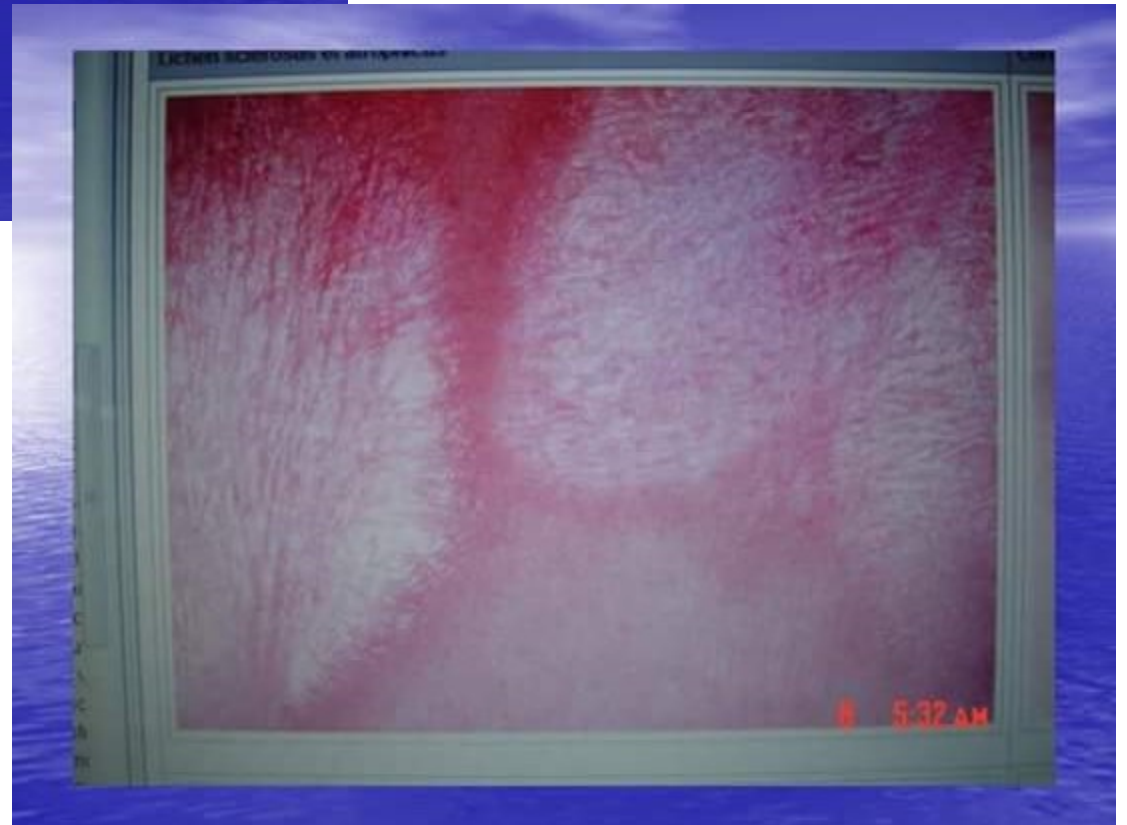

# SCLE

- A 17 y old girl complaining of arthralgia since 1 year .She noticed a skin eruption on the back in the form of non scarring psoriasiform erythematous patches .the lesion taking an annular configuration
- Lab reveals ESR 90.







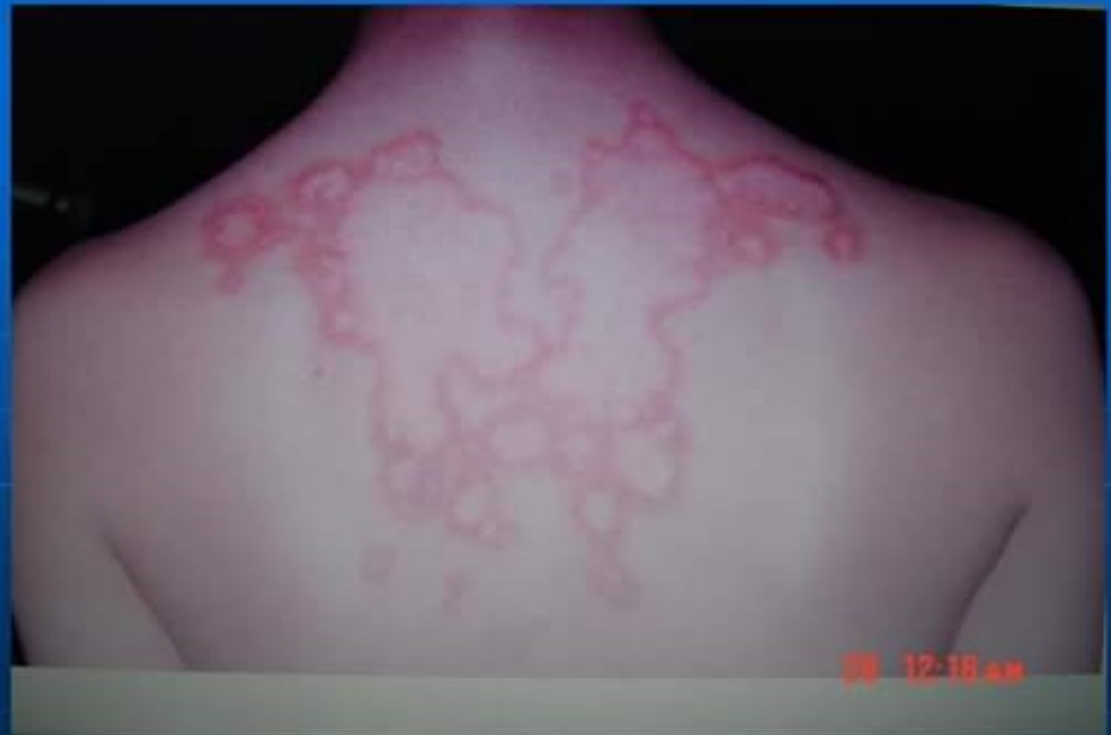

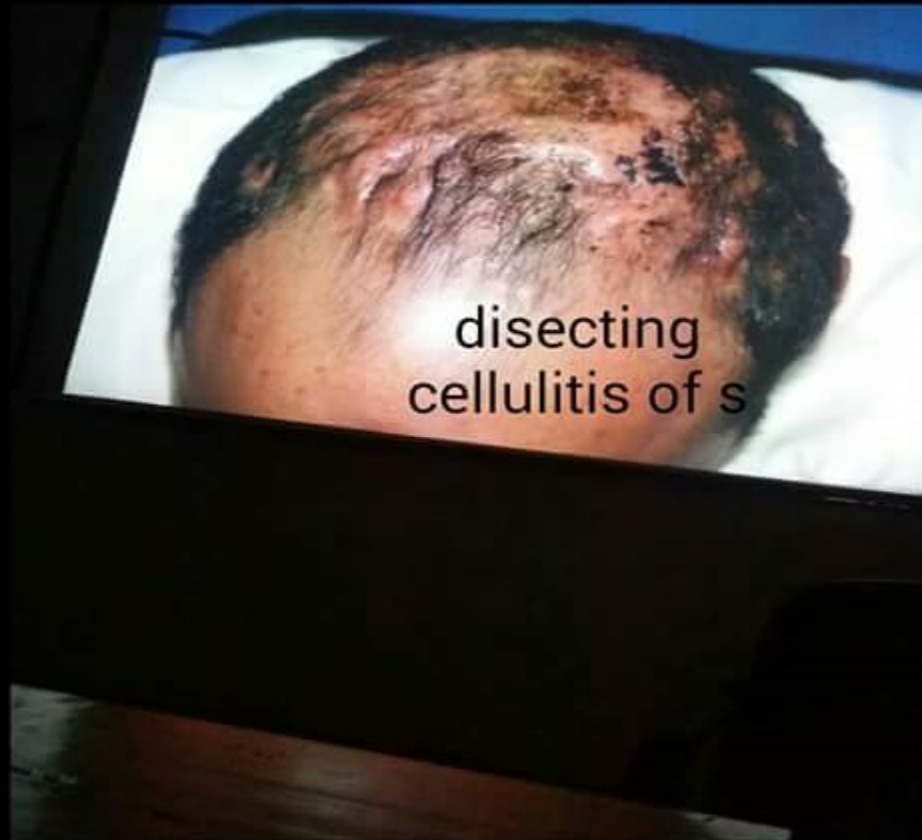

dissecting  
cellulitis of s



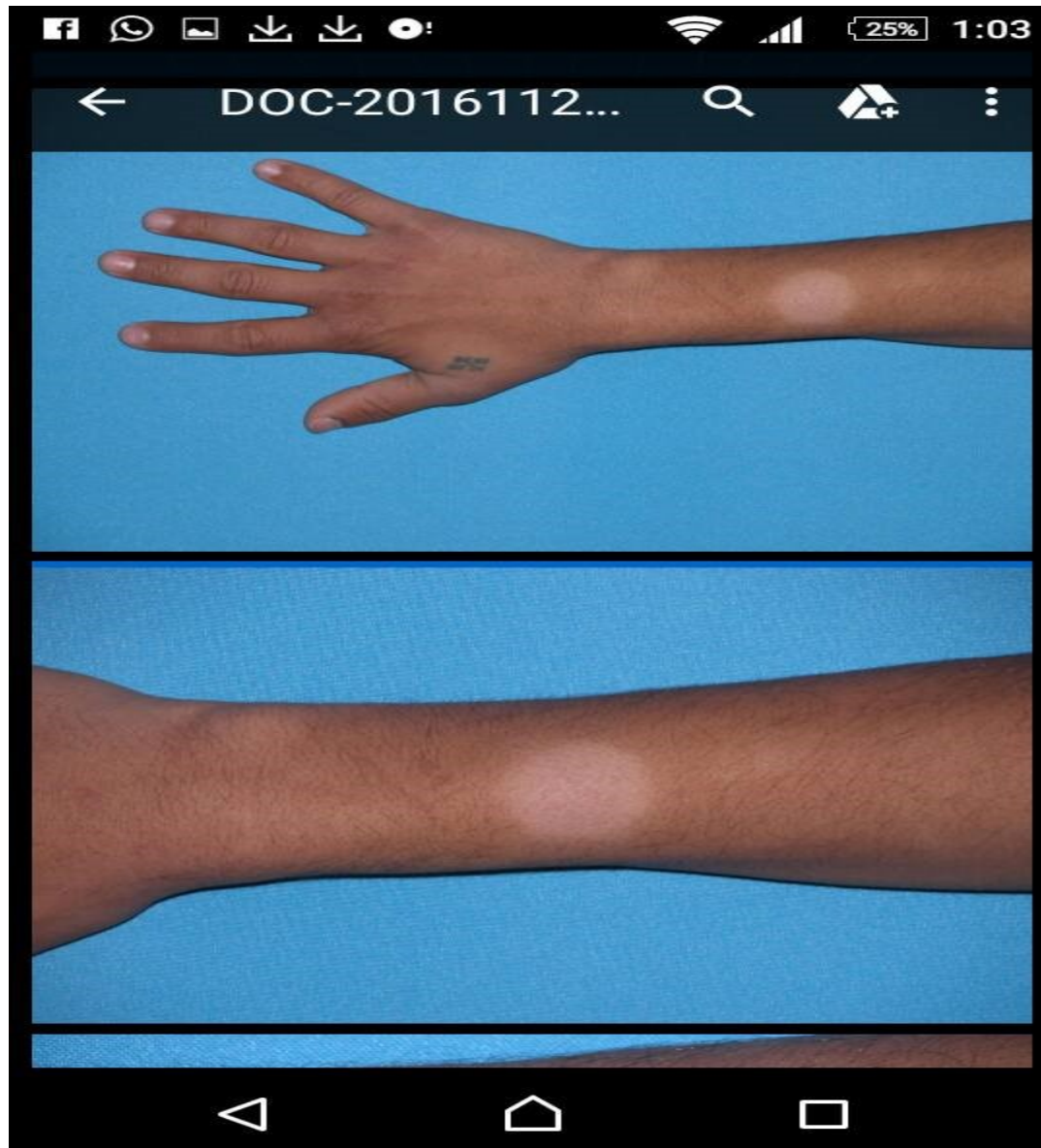

Tuberculoid  
leprosy

124 of 142



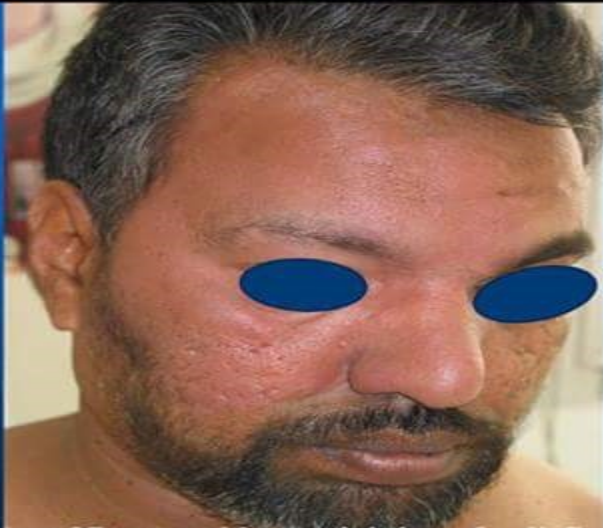

A male patient 37 years old complaining of a disfiguring skin lesions affecting the RT side of the face of 3 months duration



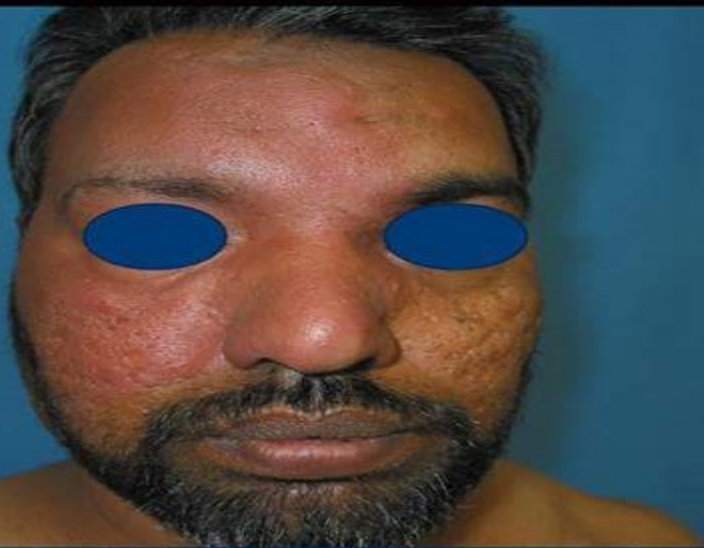

O/E : There are multiple illdefined

Lepromatous  
leprosy



T .circinata



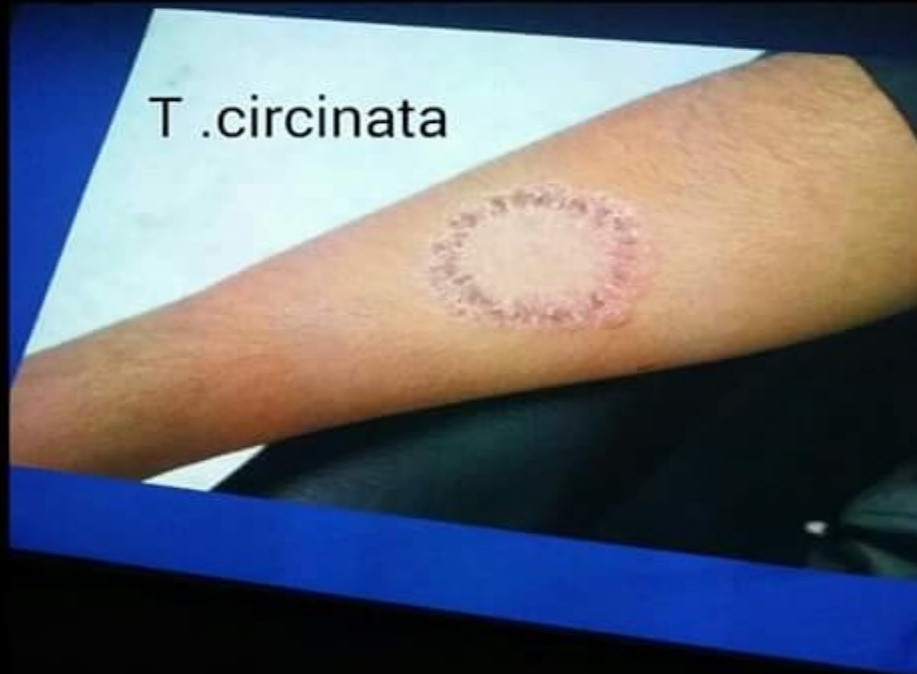

# Lichen nitidus

